

University of Groningen

Behavior and complications of hepatocellular adenoma during pregnancy and puerperium

Haring, Martijn P D; Spijkerboer, Christiaan S; Cuperus, Frans J C; Duiker, Evelien W; de Jong, Koert P; de Haas, Robbert J; de Meijer, Vincent E

Published in:
Hpb

DOI:
[10.1016/j.hpb.2021.04.019](https://doi.org/10.1016/j.hpb.2021.04.019)

IMPORTANT NOTE: You are advised to consult the publisher's version (publisher's PDF) if you wish to cite from it. Please check the document version below.

Document Version
Version created as part of publication process; publisher's layout; not normally made publicly available

Publication date:
2021

[Link to publication in University of Groningen/UMCG research database](#)

Citation for published version (APA):

Haring, M. P. D., Spijkerboer, C. S., Cuperus, F. J. C., Duiker, E. W., de Jong, K. P., de Haas, R. J., & de Meijer, V. E. (2021). Behavior and complications of hepatocellular adenoma during pregnancy and puerperium: a retrospective study and systematic review. *Hpb*, 1-12.
<https://doi.org/10.1016/j.hpb.2021.04.019>

Copyright

Other than for strictly personal use, it is not permitted to download or to forward/distribute the text or part of it without the consent of the author(s) and/or copyright holder(s), unless the work is under an open content license (like Creative Commons).

Take-down policy

If you believe that this document breaches copyright please contact us providing details, and we will remove access to the work immediately and investigate your claim.

Downloaded from the University of Groningen/UMCG research database (Pure): <http://www.rug.nl/research/portal>. For technical reasons the number of authors shown on this cover page is limited to 10 maximum.

REVIEW ARTICLE

Behavior and complications of hepatocellular adenoma during pregnancy and puerperium: a retrospective study and systematic review

Martijn P.D. Haring¹, Christiaan S. Spijkerboer², Frans J.C. Cuperus², Evelien W. Duiker³, Koert P. de Jong¹, Robbert J. de Haas⁴ & Vincent E. de Meijer¹

¹University of Groningen, University Medical Center Groningen, Department of Surgery, ²University of Groningen, University Medical Center Groningen, Department of Hepatology and Gastroenterology, ³University of Groningen, University Medical Center Groningen, Department of Medical Biology and Pathology, and ⁴University of Groningen, University Medical Center Groningen, Department of Radiology, the Netherlands

Abstract

Background: Hepatocellular adenomas (HCA) are benign liver tumors at risk of hemorrhage. The influence of pregnancy on HCA growth and potential bleeding remains unclear. This study investigates HCA-associated behavior and bleeding complications during or shortly after pregnancy.

Methods: (I) Single center retrospective cohort study of HCA during and after pregnancy (II) Systematic literature review.

Results: The retrospective study included 11 patients, of which 4 with HCA ≥ 5 cm. In only two patients HCA showed growth during pregnancy. In this local cohort, no HCA-related hemorrhages occurred during median follow-up of 34 months (interquartile range 19–58 months). The systematic review yielded 33 studies, totaling 90 patients with 99 pregnancies. Of 73 pregnancies without prior HCA-related intervention, 39 HCA remained stable (53.4%), 11 regressed (15.1%), and 23 (31.5%) progressed. Fifteen HCA-related hemorrhages occurred in HCA measuring 6.5–17.0 cm. Eight patients experienced bleeding during pregnancy, two during labor and five postpartum.

Conclusion: Although hemorrhage of HCA during or shortly after pregnancy is rare and only reported in HCA ≥ 6.5 cm, it can be fatal. Pregnancy in women with HCA, regardless of size, warrant a close surveillance strategy. Observational studies on behavior and management of HCA ≥ 5 cm during and immediately after pregnancy are needed.

Received 20 January 2021; accepted 9 April 2021

Correspondence

Vincent E. de Meijer, University of Groningen, University Medical Center Groningen, Department of Surgery, P.O. Box 30.001, 9700, RB, Groningen, the Netherlands. E-mail: v.e.de.meijer@umcg.nl

Introduction

Hepatocellular adenomas (HCA) are rare, benign liver tumors. HCA can be complicated by bleeding (15–20%) and malignant transformation (4–5%). These complications are related to tumor diameter, and typically occur in HCA ≥ 5 cm.^{1–6} HCA growth can be stimulated by estrogen, either of endogenous (i.e. from adipose tissue) or exogenous origin.^{1,6–8} Consequently, obesity or weight loss and chronic use or cessation of oral contraceptive pills (OCP) can either lead to HCA stimulation or regression.^{7,9,10}

HCA are classified into subtypes, diagnosed through either immunohistochemistry or molecular analyses with specific morphological and etiological features, clinical characteristics, and behaviors.^{2,6} Inflammatory HCA (I-HCA; 40–55% of HCA), hepatocyte nuclear factor 1a (HNF1A) inactivated HCA (H-HCA; 30–40% of HCA) rarely bleed or show malignant transformation, beta-catenin activated HCA (b-HCA; 10%) are at risk for malignant transformation to hepatocellular carcinoma (HCC). Importantly, half of b-HCA are hybrid b-catenin/

inflammatory HCA (b-IHCA).⁶ Finally, sonic hedgehog and roof plate spondin 2 HCA have been identified, the former being prone for hemorrhage.^{6,11} U-HCA is diagnosed if analyses cannot identify any subtype. Pregnancy-associated estrogen increase may lead to HCA growth and potentially (lethal) hemorrhage.¹² Risk of gestational HCA hemorrhage, however, is largely unknown. Consequently, diagnostic strategy, follow-up, and management of HCA during pregnancy, remain controversial, especially in HCA ≥ 5 cm.

Current guidelines provide limited recommendations regarding diagnostics, treatment, or mode of delivery on HCA diagnosed prior to or during pregnancy.^{13–16} We reviewed our records to evaluate the behavior, complications, and outcome of HCA during gestation and puerperium at our center. Subsequently, a literature review was performed to compare our data with the current literature.

Methods

This study consists of two sections: (1) a single center retrospective study; and (2) a systematic review of the current literature. This study was approved by the local medical ethical committee (METc2020/064-UMCG/RR2020000071).

Retrospective analysis of HCA during pregnancy and puerperium

Electronic patient files of patients with HCA diagnosed prior to or during pregnancy during January 2010–December 2020 were retrospectively investigated. HCA size and number were extracted from radiology reports. HCA size on either cross-sectional imaging or ultrasound (US) was reported during diagnosis, latest observation before pregnancy, latest observation during pregnancy, and last observation. If no recorded measurement during pregnancy was available, measurements up to two weeks post-partum were used. Response Evaluation Criteria in Solid Tumors (RECIST) version 1.1 were applied.¹⁷ Paraphrased criteria are: “complete regression” defined by disappearance of all tumors, “regression” defined by $\geq 30\%$ regression, “growth” defined by $\geq 20\%$ increase in diameter, and “stable” defined by neither sufficient growth for being classified as “growth” nor sufficient regression for “regression”. Extraction of all measurements was supervised by a radiologist (RJDH). Lastly, HCA related complications, invasive treatments, methods of delivery, and duration of follow-up were extracted.

Statistical analyses

Continuous variables were described using the median with interquartile range (IQR) or range, whereas nominal and ordinal variables were described using totals, frequencies, and percentages. The statistical analyses were performed using IBM SPSS statistics v23.0 (SPSS Inc., Chicago, IL, USA).

Systematic review on HCA during pregnancy and puerperium

A systematic literature search was performed by two investigators using pre-specified search terms (Supplementary file 1) within the electronic bibliographic databases of MEDLINE, EMBASE, and Web of Science, from inception with the latest search on July 10th 2020. Manual reference checks of accepted papers in recent reviews and included papers were performed to supplement the electronic searches. The review protocol was registered at the International Prospective Register of Systematic Reviews; CRD42020181650.¹⁸ Literature search and screening, and data extraction and appraisal were performed in duplicate (MPDH & CSS).

Literature screening

Case reports, case series, and cohort studies from English-language journals were included if they reported on HCA during pregnancy. Reports with missing HCA size were included to reduce publication bias. Bibliographic filters were applied for exclusion of conference abstracts, non-English articles, systematic reviews, and animal studies. Duplicates were excluded manually. Two investigators first independently screened titles and abstracts, and thereafter full texts. Duplicate removal and article screening was performed using the web based, open-access software CADIMA.¹⁹ No blinding strategies were employed. A third investigator (VEDM) resolved discrepancies.

Data extraction and critical appraisal

The retrospective study adhered to Strengthening the Reporting of Observational Studies in Epidemiology (STROBE) guidelines.²⁰ The design, conduct, and reporting of the review were according to Meta-analysis Of Observational Studies in Epidemiology (MOOSE) guidelines.²¹ Data were independently extracted in duplicate from included articles in a standardized form. Surgical interventions and HCA size were quoted if explicit reporting of resected hepatic segments or absolute HCA size was missing. Data were presented on a per pregnancy base. Individual patients from cohort studies were pooled together with case reports and case series if sufficient information was provided, and reported separately if not. Separately reported cases were excluded from data synthesis, but included in the discussion of data. Two independent investigators appraised levels of evidence using the Oxford Centre for Evidence-based Medicine Level of Evidence (OCEBM) scale, the Newcastle–Ottawa Scale (NOS), and the Enhancing the Quality and Transparency of Health Research Network consensus-based Clinical Case Reporting (EQUATOR-CARE) guidelines.^{22–25}

Definitions

HCA size behavior in the included studies was extracted and categorized into growing, stable, or regressing. RECIST v1.1 definitions were applied if possible.¹⁷ Extraction of all measurements was supervised by a radiologist (RJDH).

Results

Retrospective analysis of HCA during pregnancy and puerperium

From a total cohort of 332 HCA patients, 11 patients were identified with HCA diagnosed either prior to or during pregnancy (Table 1). All patients had a history of OCP use. Median (IQR) age of diagnosis was 26 years (25–30). Two patients were diagnosed with hepatic adenomatosis (i.e. ≥ 10 HCA). Five HCA with subtype analysis on histopathology were diagnosed as I-HCA, and one I-HCA was diagnosed on contrast-enhanced magnetic resonance imaging (CE-MRI). Other patients had a median (IQR) of 2 HCA (1–3). Median (IQR) size at diagnosis was 2.7 cm (2.4–6.3), and prior to pregnancy 2.8 cm (1.4–6.3). Four out of 11 patients had HCA > 5 cm (36.4%). Two HCA grew during pregnancy; both HCA < 5 cm. All HCA among the four patients with HCA > 5 cm showed stable behavior during pregnancy. Postpartum, 6 HCA were stable, and 5 regressed (complete regression in two patients). There were 2 Cesarean sections, 1 due to HCA size (6.7 cm), and 1 because of fetal breech position. No HCA induced hemorrhages were observed during the median (IQR) follow-up period of 34 months (19–58). No (minimally) invasive treatments for HCA were performed prior to or during pregnancy. No relation was observed between HCA behavior after pre-pregnancy OCP cessation and HCA behavior during or after pregnancy.

Systematic review of the literature on HCA during pregnancy and puerperium

Quantity and quality of included evidence

Among 311 unique articles identified in the search, 33 fell within the scope of the study (Fig. 1). Twenty-eight case reports and case series were included.^{11,24–51} Five cohort studies were included.^{3,12,54–56} All included cohort studies scored ≥ 6 on the NOS and provided OCEBM level three evidence (Table S1). None of the included case series adhered to CARE guidelines. Data from 28 case reports or series and one cohort study were pooled, resulting in 90 patients during 99 pregnancies (Table 2).^{11,25–52} OCP status was reported in most studies (79%).^{26,28,30,42–45,52} Four cohort studies reported insufficient information on patient characteristics, HCA size, and HCA behavior for reporting and pooling of individual patients.^{3,54–56} One case report and one cohort study reported on hepatocyte nuclear factor 1a maturity onset diabetes of the young (HNF1A-MODY)-associated HCA.^{40,55} One cohort study described glycogen storage disease (GSD)-associated HCA.⁵⁶

Results from pooled data

Response to gestation and puerperium of non-bleeding HCA

Ninety patients during 99 pregnancies with non-bleeding HCA were pooled (Table 2). Besides patients 76 and 88, and five out of

48 patients in a cohort study, all had a history of OCP use (92%).^{12,29,51} HCA was diagnosed prior to pregnancy in 67 patients with 74 pregnancies (75%). HCA was diagnosed during pregnancy in 18 patients, including 11 in the third trimester and two during labor. HCA was diagnosed postpartum in five patients.

HCA behavior without prior intervention was observed during 73 pregnancies. HCA were ultimately treated in four of these pregnancies (Tables 2 and 3, S2; patients 2, 70, 72 and one of patients 14–61). Untreated HCA remained stable in 39 (53.4%) pregnancies. Eleven HCA demonstrated spontaneous regression (15.1%). Twenty-three HCA demonstrated growth (31.5%), seven exceeding 5 cm in size (patients 1, 6–1, 6–2, 9–1, 71, and two of patients 14–61). HCA in patient 71 demonstrated the most remarkable growth, progressing from 5 to 12 cm.³⁹ Postpartum HCA behavior was observed in 18 pregnancies and showed growth in one occasion (patient 1). The remainder of HCA demonstrated either stability or regression.

Fifty-one of the 99 studied pregnancies (patients 14–61) were derived from a prospective cohort study focusing solely on HCA < 5 cm.¹² This observational study investigated 48 women during 51 pregnancies with HCA evaluations by US at 14 (± 3), 20, 26, 32, and 38 weeks of gestation, and 6–12 weeks postpartum. It was the only study applying RECISTv1.1 criteria. Median (IQR) HCA size was 2.3 cm (1.9–3.9) prior to pregnancy. The cohort included 2 H-HCA, 16 I-HCA, 12 U-HCA, and 18 HCA without subtype determination. There were no HCA-related indications for Cesarean section. HCA demonstrated growth in 13 pregnancies (25%), exclusively during the second and third trimester. No bleedings were reported.

HCA induced bleeding during pregnancy and puerperium

Fifteen HCA bleeding episodes were reported in HCA sized 6.5–17 cm (Table 3). Eight bleedings occurred during pregnancy, two during labor, and five postpartum. In all 15 patients the bleeding episode was the presenting symptom of their HCA. Seven out of eight HCA-related hemorrhages during pregnancy occurred in the third trimester. The two bleeding cases occurred during labor in HCA measuring “ $\frac{1}{3}$ to $\frac{1}{2}$ of right hepatic lobe”.^{34,35} HCA subtype could not be related to bleeding. Only one bleeding I-HCA was observed (case 79).⁴² Four out of five HCA induced postpartum bleedings occurred during the first two weeks after delivery.

Three patients deceased before any intervention could be performed. Bleeding treatment was successful in 10 out of 12 remaining cases (Table 3). Four patients underwent primary gauze packing with secondary segment resection ($n = 2$) or secondary liver transplantation ($n = 1$), one patient deceased prior to secondary surgery. Other interventions were primary segment resection ($n = 6$), transarterial embolization (TAE) ($n = 1$), and mattress sutures ($n = 1$). Although the hemorrhage incidence was low in pooled pregnancies, mortality was reported.

Table 1 Overview of baseline, gestational, and postpartum characteristics of patients with HCA during pregnancy

Case ID	Age of diagnosis (years)	No. of HCA	HCA Subtype	Timing of HCA diagnosis	HCA size at diagnosis (cm)	HCA size last observation prior to pregnancy (cm)	HCA size during pregnancy (cm, trimester)	HCA behavior during pregnancy	HCA behavior postpartum	HCA size postpartum (cm)	Follow-up postpartum (months)	HCA bleeding complication	Mode of delivery & indication for CS
A	37	4	I-HCA	Prior to pregnancy	6.3	6.3	6.7, 3rd trimester	Stable	Stable	6.7	34	None	CS, HCA size
B	26	1	I-HCA*	Prior to pregnancy	10.4	8.2	9.1, 3rd trimester	Stable	Stable	6.6	19	None	Vaginal
C	26	2	No subtype analysis	Prior to pregnancy	1.5	1.4	3.6, 3rd trimester	Growth	Stable	1.9	69	None	Vaginal
D	17	1	N/A	Prior to pregnancy	2.7	2.8	Unobservable	N/A	Regression	1.8	24	None	Vaginal
E	31	3	I-HCA	Prior to pregnancy	6.2	6.2	5.7, 3rd trimester	Stable	Stable	5.1	2	None	Vaginal
F	24	>10	I-HCA	Prior to pregnancy	3.6	3.0	3.1, 3rd trimester	Stable	Stable	3.1	67	None	Vaginal
G	26	3	N/A	Prior to pregnancy	2.4	1.1	1.1, 3rd trimester	Stable	Complete regression	0.4	9	None	Vaginal
H	30	>10	I-HCA	Prior to pregnancy	2.4	2.4	3.1, 2 weeks postpartum	Growth	Regression	1.8	58	None	Vaginal
I	26	1	N/A	Prior to pregnancy	2.7	1.6	1.4, 3rd trimester	Stable	Regression	0.9	47	None	CS, breech position
J	28	1	N/A	Prior to pregnancy	1.8	1.0	Unobservable	Complete regression	Complete regression	0	29	None	Vaginal
K	25	2	I-HCA	3rd week gestation	6.3	6.3	7.1, 3rd trimester	Stable	Stable	6.5	58	None	Vaginal

Abbreviations: OCP, oral contraceptive pill; HCA, hepatocellular adenoma; I-HCA, inflammatory hepatocellular adenoma. * HCA subtype diagnosis made on contrast enhanced magnetic resonance imaging.

Fatal outcome was observed in five out of 15 mothers and five out of 15 fetuses, including one abortion in the second trimester. Three pregnancies had fatal outcome for both mother and fetus.

Outcome of invasive interventions during pregnancy

Three reports described percutaneous HCA biopsy during pregnancy. Two were safely performed during 12 weeks of gestation (Table S2; patients 69 & 85).^{37,48} One biopsy (Table S2; patient 3) in a 3.4 cm HCA at 32 weeks of gestation was complicated by severe hepatic hemorrhage.²⁸ Treatment consisted of emergency laparotomy with Cesarean section, and hepatic gauze packing. Shortly after, second look laparotomy was performed with simultaneous HCA resection, followed by short intensive care unit admittance. Both mother and the newborn survived.

Seventeen patients underwent HCA-related invasive procedures prior to, during, or after pregnancy during 18 pregnancies (Table S2). Seven pregnancies featured prior treatment: 3 patients with TAE (one with successive percutaneous electrocauterization), three with hepatic resection, and one with percutaneous radiofrequency ablation (RFA). Six patients underwent hepatic surgery during pregnancy, five of whom during the second trimester. Indications for surgery were HCA size ≥ 5 cm in four patients and HCA growth in two. Postpartum interventions were performed in two patients. Right lobectomy was performed in patient 84 due to postpartum abdominal pain.⁴⁵ TAE was performed in patient 90 resulting in necrosis and infected

hematoma with residual HCA, necessitating partial hepatectomy.⁵³ Patient 84 and 90 account for the observed intervention-related complications: a subphrenic abscess, and an infected hematoma; both were treated by percutaneous drainage.^{45,53}

Safety of vaginal delivery

Ninety-five deliveries were observed in 99 pregnancies. Two pregnancies had fatal outcome for the mother and unborn child due to hemorrhage, and two pregnancies were aborted (one spontaneous). Of full-term pregnancies, 73 (77%) resulted in vaginal delivery (Table S3). There were 19 Cesarean sections for varying indications, with among them eight emergency procedures. Fourteen patients with HCA ≥ 5 cm delivered vaginally. Hepatic hemorrhage during labor occurred twice (patients 66 & 67), resulting in maternal and fetal death in the latter patient.^{34,35} HCA size of these two patients spanned " $\frac{1}{3}$ to $\frac{1}{2}$ of the right liver lobe". Method of delivery was unreported in three pregnancies.^{30,50}

Results from non-pooled data

One single center retrospective study reported surgical interventions and outcomes in 122 HCA patients.³ The report included nine patients with HCA during pregnancy and observed "moderate progression" without reporting actual size.

Another retrospective cohort study on hepatic adenomatosis reported 29 out of 36 included females (81%) with pregnancy

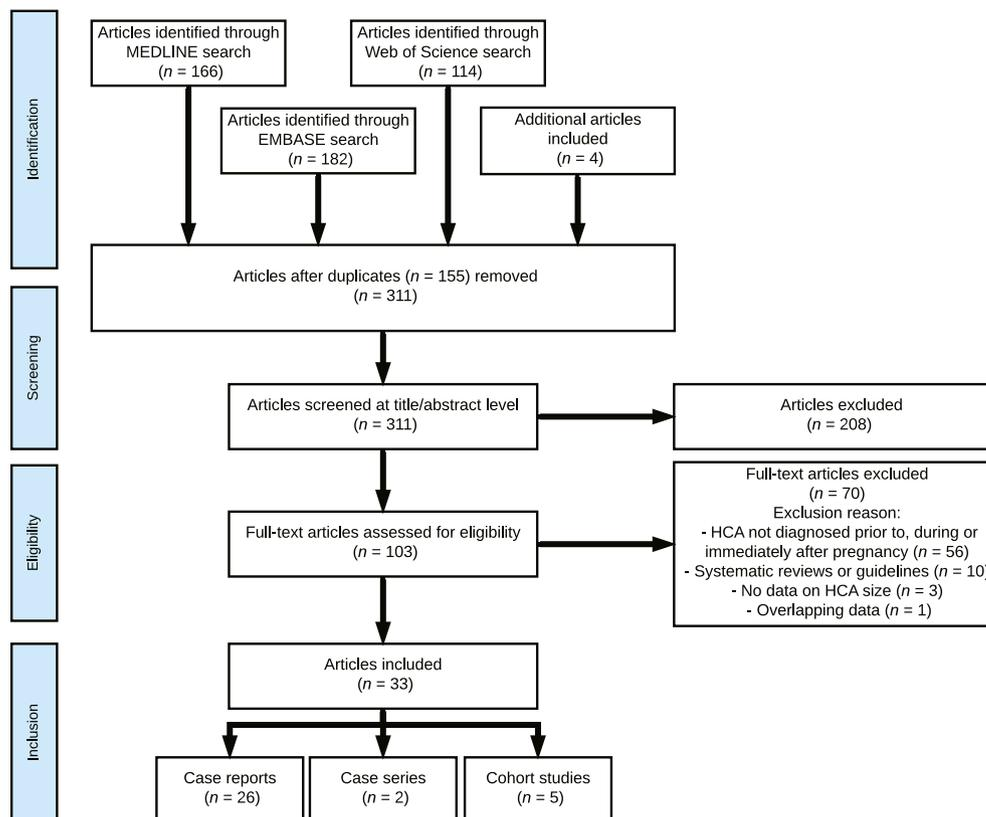

Figure 1 Flowchart of systematic literature search. Abbreviations: HCA, hepatocellular adenoma

prior to HCA diagnosis.⁵⁴ Four patients became pregnant after HCA diagnosis. In one patient, HCA progression was observed after pregnancy. Information on HCA size during pregnancy was not reported. One patient presented with uncontrollable and ultimately lethal hemorrhage in an undiagnosed 15 cm-sized HCA during pregnancy (pregnancy stage and comorbidities were unreported). One patient underwent resection of the largest HCA prior to pregnancy. HCA size, surgical outcomes, and behavior of remnant HCA were missing. It included six HNF1A germline mutated patients, but did not report on pregnancies in this subgroup.

HCA due to metabolic disease

Two studies reported solely on metabolic disease associated HCA. A retrospective study on 24 HNF1A-MODY patients with hepatic adenomatosis reported on fourteen pregnancies in eight women without bleeding complications.⁵⁵ Three patients had imaging available: stable disease was observed twice, and regression once. HCA size was not reported. One patient experienced pre-pregnancy hemorrhage (and regression thereafter) in a 7 cm HCA following ovarian stimulation.

The other report described 32 GSD type I patients during pregnancy and included four HCA cases.⁵⁶ Two patients showed increase in HCA size or number and one patient had stable

disease. Clinical course and HCA size of the latter patient was not reported. There were no HCA related complications.

Discussion

This study aimed to evaluate HCA behavior, bleeding complications, mode of delivery, and outcomes of invasive treatment during pregnancy and puerperium. It concerned both a retrospective cohort study and a systematic review. The retrospective study included 11 patients, of whom 4 had HCA ≥ 5 cm. In two patients, HCA growth was observed during pregnancy; both in HCA < 5 cm. All HCA with available subtype identification were diagnosed as I-HCA. No complications occurred during pregnancy, puerperium, or postpartum follow-up.

A systematic review was performed to compare our data with the current literature, especially regarding HCA size and bleeding risk association, including 29 studies. Ninety patients (99 pregnancies) in whom HCA were diagnosed before, during, or after pregnancy were reported. HCA remained stable in 39/73 treatment-naive pregnancies (53.4%). Eleven HCA demonstrated spontaneous regression (15.1%). Twenty-three HCA demonstrated growth (31.5%), seven exceeding > 5 cm diameter. Fifteen cases of HCA-associated hemorrhage were included, none occurred in the first trimester and all HCA measuring

Table 2 Behavior of HCA during gestation and puerperium of all studies included in the systematic review

Author (year)	Patient ID-pregnancy	Timing of HCA diagnosis	Largest HCA at diagnosis (cm)	No. of HCA	HCA behavior after OCP stop	HCA behavior during pregnancy	HCA diameter at start pregnancy (cm)	HCA diameter at end pregnancy (cm)	Behavior postpartum
<i>HCA < 5 cm</i>									
Cobey (2004) ²⁶	1-1	Prior to pregnancy	–	1	–	–	–	4.0	Stable
	1-2	Prior to pregnancy	4.0	1	–	Growth	4.0	10.7	Growth
Fujita (2006) ²⁷	2	Prior to pregnancy	3.0	2	–	Growth (Surgery + RFA)	3.0	4.0	Regression
Wilson (2011) ²⁸	3	During, 3rd trimester	3.4	3	–	Stable	–	–	Stable
Noels (2011) ²⁹	4	Prior to pregnancy	All <5 cm	3	Stable (Surgery)	Stable	–	–	–
	5-1	Prior to pregnancy	<5 cm	1	Regression	Stable	–	–	Regression
	5-2	Prior to pregnancy	<5 cm	1	Regression	Stable	–	–	Regression
	6-1	Prior to pregnancy	All <5 cm	“Multiple”	–	Growth to ≥5 cm	3.2	7.5	Regression & stable
	6-2	Prior to pregnancy	All <5 cm	“Multiple”	–	Growth to ≥5 cm	4.0	–	Regression & stable
	7	Prior to pregnancy	All <5 cm	“Multiple”	Regression	Stable	–	–	–
	8-1	Prior to pregnancy	All <5 cm	3	–	Growth, <5 cm	–	–	Regression
	8-2	Prior to pregnancy	All <5 cm	3	–	Stable	–	–	–
	9-1	During, unreported	≥5 cm	1	–	Growth to ≥5 cm	–	–	Regression
	9-2	During, unreported	≥5 cm	1	–	N/A (RFA)	–	–	Not visible on US
	10	Prior to pregnancy	All <5 cm	“Multiple”	Stable (Surgery)	Stable	–	–	Regression
11	Prior to pregnancy	<5 cm	1	Regression	–	–	–	Regression	
Klompshouwer (2017) ³⁰	12	Prior to pregnancy	4.6	–	–	Growth	4.6	6.5	Regression
Klompshouwer (2017) ³⁰	13	Prior to pregnancy	3.0	–	–	Stable	3.0	3.0	Stable
Gaspersz (2020) ¹²	14–61	Prior to pregnancy	All <5 cm	–	Regression <i>n</i> = 26 Stable <i>n</i> = 14 N/A <i>n</i> = 11	Regression 22% Stable 53% Growth 25% (TAE <i>n</i> = 1)	2.3 (1.9–3.9) ^e	Growth of 1.4 (0.8–1.9) ^e	All uncomplicated
<i>HCA 5–10 cm</i>									
Antoniades (1975) ³¹	62	Postpartum	6.5	1	–	–	–	–	N/A, resected
Lansing (1976) ³²	63	Postpartum	7.5	1	–	–	–	–	N/A, resected
Hibbard (1976) ³³	64	During, 3rd trimester	“1/3 of right hepatic lobe”	1	–	–	–	–	N/A, death
Kent (1977) ³⁴	65	During, 3rd trimester	7.0	1	–	–	–	–	–
Kent (1977) ³⁴	66	During, labor	“1/2 of right hepatic lobe”	1	–	–	–	–	–
Kent (1978) ³⁵	67	During, labor	“1/3 of right hepatic lobe”	1	–	–	–	–	N/A, death
Monks (1986) ³⁶	68	During, 3rd trimester	8.0	1	–	–	–	–	N/A, resected
Terkivatan (2000) ³⁶	69	During, 1st trimester	9.0	1	–	N/A (Surgery)	9.0	–	N/A, resected
Jabbour (2005) ³⁸	70	Prior to pregnancy	6.0	3	–	Growth (Surgery)	–	–	N/A, resected

Table 2 (continued)

Author (year)	Patient ID-pregnancy	Timing of HCA diagnosis	Largest HCA at diagnosis (cm)	No. of HCA	HCA behavior after OCP stop	HCA behavior during pregnancy	HCA diameter at start pregnancy (cm)	HCA diameter at end pregnancy (cm)	Behavior postpartum
Santambrogio (2009) ³⁹	71	Prior to pregnancy	5.0	1	–	Growth to ≥ 5 cm	5.0	12.0	N/A, LT
Wilson (2011) ²⁸	72	Prior to pregnancy	5.0	“Multiple”	–	Stable (Surgery)	–	–	N/A, resected
Noels (2011) ^{29 a,b}	73	Prior to pregnancy	One ≥ 5 cm	2	Regression	Stable	–	–	–
	74	Prior to pregnancy	One ≥ 5 cm	3	Stable (Surgery)	Stable	–	–	Not visible on US
	75–1	Prior to pregnancy	One ≥ 5 cm	2	Growth (TAE)	Stable	–	–	Regression & stable
	75–2	Prior to pregnancy	One ≥ 5 cm	2	Growth (TAE)	Stable	–	–	–
	76	Prior to pregnancy	One ≥ 5 cm	“Multiple”	No OCP	Stable (RFA)	–	–	Regression (RFA)
Jeannot (2012) ^{40 c}	77	During, 2nd trimester	6.0	>30	–	–	–	–	–
Scheffer (2014) ^{41 d}	78	Prior to pregnancy	5.2	1	Stable (TAE & EP)	Regression	6.9 cm ³	5.2 cm ³	–
Gryspeerd (2017) ⁴²	79	During, 2nd trimester	9.0	1	–	– (Surgery)	9.0	–	N/A, resected
Sanford (2020) ⁴³	80	During, 3rd trimester	6.5	1	–	–	–	–	Regression (TAE)
<i>HCA ≥ 10 cm</i>									
Baird (1971) ⁴⁴	81	During, 3rd trimester	16.0	1	–	–	–	–	N/A, death
Motsay (1972) ⁴⁵	82	Postpartum	10.0	1	–	–	–	–	N/A, resected
Stenwig (1975) ⁴⁶	83	During, 3rd trimester	10.0	1	–	–	–	–	N/A, resected
Hayes (1977) ⁴⁷	84	Postpartum	10.0	1	–	–	–	10.0	N/A, death
Stock (1985) ⁴⁸	85	During, 1st trimester	18.0	1	–	Growth (Abortion)	–	–	Necrosis after abortion, resection
Tsang (1989) ⁴⁹	86	During, 2nd trimester	15.0	3	–	–	–	–	N/A, resected
al-Otaibi (1995) ⁵⁰	87	Postpartum	17.0	1	–	–	–	–	Regression
Hill (1997) ⁵¹	88	During, 2nd trimester	10.0	3	–	Stable (Resection)	–	–	N/A, resected
Stoot (2006) ⁵²	89	During, 3rd trimester	10.0	4	–	–	–	10.0	–
Bernstein (2019) ⁵³	90	During, 3rd trimester	16.1	1	–	–	–	–	Regression (TAE + Resection)

^a TAE procedure prior to pregnancy.

^b RFA during 1st trimester.

^c Co-occurring HNF1A-MODY.

^d Two TAE and one electroporation prior to pregnancy.

^e Median (IQR). Abbreviations: HCA, hepatocellular adenoma; OCP, oral contraceptives; MRI, magnetic resonance imaging; CE-CT, contrast enhanced computed tomography; US, ultrasound; TAE, transarterial embolization; RFA, radiofrequency ablation; EP, electroporation; HNF1A-MODY, hepatocyte nuclear factor 1 alpha maturity onset diabetes of the young; LT, liver transplantation.

≥ 6.5 cm.^{33,34,36,43,44,46,49,52} Eight HCA bled during gestation, seven in the third trimester. The remaining seven bleeding cases occurred during labor ($n = 2$) or postpartum ($n = 5$).

Prior studies have observed HCA regression, especially in large HCA, after OCP cessation or weight loss due to estrogen level reduction.^{7,9} Strong regression after estrogen level reduction might arguably predict HCA behavior during pregnancy. Yet, this

relationship was neither observed in the systematic review, nor in the retrospective study.^{12,29}

The current manuscript concerns the second systematic review on HCA during or after pregnancy. The other review focused on focal nodular hyperplasia, hepatic hemangiomas, HCA, and HCC during and after pregnancy, including literature up to 2004.²⁶ The authors identified 26 reports on HCA and

Table 3 Treatment and outcomes of HCA induced hemorrhage in studies included in the systematic review

Author (year)	Patient ID	Largest HCA at diagnosis (cm)	No. of HCA	Timing of HCA induced hemorrhage	Treatment	Postoperative course	Maternal outcome	Fetal outcome
<i>HCA 5–10 cm</i>								
Antoniades (1975) ³¹	62	6.5	1	5 Weeks postpartum	Segment resection	Uncomplicated	Alive	Alive
Lansing (1976) ³²	63	7.5	3	9 Days postpartum	Lobectomy	Uncomplicated	Alive	Alive
Hibbard (1976) ³³	64	"1/3 of right hepatic lobe"	1	3rd Trimester	None, patient deceased	No surgery performed	Death	Death
Kent (1977) ³⁴	65	7.0	1	3rd Trimester	Tumor shelled out	Uncomplicated	Alive	Alive
Kent (1977) ³⁴	66	"1/2 of right hepatic lobe"	1	During labor	None, patient deceased	No surgery performed	Death	Alive
Kent (1978) ³⁵	67	"1/3 of right hepatic lobe"	1	During labor	None, patient deceased	No surgery performed	Death	Death
Monks (1986) ³⁶	68	8.0	1	3rd Trimester	Segment resection	Postoperative transfusions	Alive	Alive
Santambrogio (2009) ³⁹	89	12.0	1	1 Day postpartum	Primary: gauze packing Secondary: liver transplantation	Uncomplicated	Alive	Alive
Sanford (2020) ⁴³	80	6.5	1	3rd Trimester	Primary: gauze packing, cauterization, TAE Secondary: gauze removal & segment resection Tertiary: segment resection	Uncomplicated Liver abscess, percutaneous drainage (led to pulmonary & right external iliac vein embolism) Uncomplicated	Alive	Alive
<i>HCA ≥ 10 cm</i>								
Baird (1971) ⁴⁴	81	16.0	1	3rd Trimester	Hysterectomy & mattress sutures	Intraoperative death	Death	Death
Stenwig (1975) ⁴⁶	83	10.0	1	3rd Trimester	Segment resection	Uncomplicated	Alive	Death
Hayes (1977) ⁴⁷	84	10.0	1	5 Days postpartum	Gauze packing	Death 7 days postoperative	Death	Alive
Tsang (1989) ⁴⁹	86	15.0	1	2nd Trimester	Primary: gauze packing & arterial ligation Secondary: tumor shelled out	Uncomplicated	Alive	Abortion
al-Otaibi (1995) ⁵⁰	87	17.0	4	2 Weeks postpartum	Segment resection	Unreported	Alive	Alive
Stoot (2006) ⁵²	89	10.0	1	3rd Trimester	TAE postpartum	Uncomplicated	Alive	Alive

Abbreviations: HCA, hepatocellular adenoma; TAE, transarterial embolization.

added one local case, totaling 27 pregnancies. The study already reported six postpartum bleeding HCA – yet this potentially hazardous period remains underexposed in clinical practice.¹³ Postpartum HCA bleeding might result from HCA regression and necrosis by postpartum declining estrogen levels. Larger HCA might regress and necrotize more extensively causing HCA membrane rupture, yet not all postpartum bleeding HCA showed necrosis.³²

Accurate HCA diagnosis is vital for optimal management. HCA are diagnosed best non-invasively through CE-MRI (sensitivity 92–97% and specificity 91–100%).^{57–60} Pregnancy, however, is still considered a contraindication for CE-MRI by most radiologists because fetal exposure to contrast agents may potentially lead to various skin conditions, stillbirth, and neonatal death.⁶¹ MR exposure itself during the first trimester may be safe, but many clinical practice guidelines remain restrictive and await further evidence. Hence, gestational liver tumor diagnosis can be performed through unenhanced MRI in the second or third trimester and thereafter monitored by US (or MRI). Gold standard remains histopathology, although biopsy-associated hepatic hemorrhage may occur (patient 3). Biopsies should therefore only be performed in selected cases with severe treatment implications, and only during early gestation.

Multiple invasive treatment strategies were applied. Elective, uncomplicated, hepatic resections were performed up to the second trimester.^{27,28,37,38,42,51} No minimally invasive strategy was identified as superior due to limited observations. Three patients were treated by US-guided RFA: two during pregnancy (patients 2 & 75) and one prior to the second pregnancy (patient 9–2).^{27,29} TAE proved less effective with more complications. These observations are anecdotal and cannot be extrapolated to definite conclusions. Previous series have demonstrated effectiveness and safety for TAE and RFA in HCA patients.^{62,63}

Several risk factors for symptomatic HCA bleeding, have been identified including diameter ≥ 5 cm, exophytic growth, hemorrhage observed on imaging, presence of central or peripheral arteries on imaging, sonic hedgehog subtype, and hepatic parenchymal steatosis $>30\%$.^{6,64} Especially H-HCA are less likely to bleed.⁶ We suggest not to include HCA subtype into treatment consideration, as this would implicate invasive (biopsy) as well as non-invasive (CE-MRI) diagnostics with its accompanying risk of gestational complications. However, HCA treatment may be considered in selected cases in which one or more risk factors are present. Drafting of a strict treatment algorithm is warranted, but unfortunately not feasible with the currently available data. Nevertheless, several recommendations can be made.

(1) Management and surveillance of HCA in pregnancy should always be individualized and performed by a multidisciplinary team.¹³ A well-performed observational cohort study by Gaspersz et al. prospectively followed 51 pregnancies with HCA <5 cm (median HCA size 2.3 cm) without bleeding

complications.¹² In the current literature review, hemorrhage was only observed in women with HCA ≥ 6.5 cm in size. Although a reasonable estimate of the true risk of HCA hemorrhage in relation to size during pregnancy remains unknown, it seems safe to apply a watchful waiting strategy to women with HCA up to 5–6.5 cm. Close surveillance with US every 6 weeks should be mandatory, however, for any pregnant woman with HCA, regardless of size.

- (2) Treatment of bleeding HCA during pregnancy should be decided by bleeding severity and gestational term. TAE may be preferred over surgery in minor, intra-tumoral bleedings during the first or second trimester. Surgery, however, is indicated when intra-abdominal, and especially third trimester, bleeding occurs. Fetal monitoring during surgery is essential, and an obstetrician/gynecologist should be on standby for emergency delivery when signs of fetal or patient (circulatory) distress are observed. Pre-emptive treatment, for example by TAE or surgery, may be considered in women who wish to become pregnant in case of large HCA (e.g., size ≥ 6.5 –10 cm), but only after evaluating HCA size/behavior for at least six months after OCP cessation and life style changes/weight loss. Management and surveillance should always be individualized and performed by a multidisciplinary team.
- (3) If high diagnostic suspicion for malignancy arises, unenhanced MRI may be performed from the second trimester onwards. Postpartum confirmation by CE-MRI or biopsy of equivocal tumors is recommended.
- (4) Pre-emptive (minimally) invasive treatment of HCA during pregnancy cannot be recommended due to potential risks of teratogenic effects of (anesthesia accompanying) surgery or TAE-associated radiation, and risk of surgery induced (pre-mature) labor without strong evidence for any benefit.

The systematic review is limited by a publication bias of included studies and patients. Substantial underreporting of HCA patients with successful and uncomplicated pregnancies is most likely. Another potential limitation is the inclusion of only retrospective studies, except one report.¹² The quality of included retrospective studies was appraised as moderate to high. The information on HCA behavior only warranted limited conclusions as exact HCA size was only systematically analyzed in the prospective study.¹² None of the included case reports adhered to CARE guidelines, however, all patients were sufficiently described for data pooling.

Concluding, most pregnancies with HCA did not demonstrate HCA-related bleeding complications, and hemorrhage was only observed in HCA ≥ 6.5 cm. Current guidelines provide limited recommendations for pregnant HCA patients.^{13–16} Pregnant HCA patients should be referred to centers with sufficient experience on complex hepatobiliary pathology (radiological) intervention facilities, and adequate supportive care infrastructure. Close surveillance and adequate diagnostic and treatment

escalation decided by a multidisciplinary team is recommended. The current findings warrant a prospective observational cohort study on behavior and treatment strategies of HCA ≥ 5 cm during gestation and puerperium.

Financial support

None to be declared.

Contributions

MPDH & CSS: literature search, data extraction & writing of manuscript VEDM: study design, data interpretation, supervising, writing, critical review FJCC, EWD, RJDH, KPDJ: data interpretation, writing, critical review All authors approved the final draft.

Data integrity

The authors declare that they had full access to all of the data in this study and the authors take complete responsibility for the integrity of the data and the accuracy of the data analysis.

Acknowledgements

The authors would like express their thankfulness to the employees of the University Medical Center Groningen central medical library and especially Mrs. M. Pentinga and Mrs. K.I. Sijtsma for their assistance with search query design and acquiring of literature for screening.

Conflicts of interest

None declared.

References

- Edmondson HA, Henderson B, Benton B. (1976) Liver-cell adenomas associated with use of oral contraceptives. *N Engl J Med* 294:470–472. <https://doi.org/10.1056/NEJM197602262940904>.
- Nault JC, Bioulac-Sage P, Zucman-Rossi J. (2013) Hepatocellular benign tumors—from molecular classification to personalized clinical care. *Gastroenterology* 144:888–902. <https://doi.org/10.1053/j.gastro.2013.02.032>.
- Dokmak S, Paradis V, Vilgrain V, Sauvanet A, Farges O, Valla D *et al.* (2009) A single-center surgical experience of 122 patients with single and multiple hepatocellular adenomas. *Gastroenterology* 137:1698–1705. <https://doi.org/10.1053/j.gastro.2009.07.061>.
- Van Aalten SM, De Man RA, Ijzermans JNM, Terkivatan T. (2012) Systematic review of haemorrhage and rupture of hepatocellular adenomas. *Br J Surg* 99:911–916. <https://doi.org/10.1002/bjs.8762>.
- Stoot JHMB, Coelen RJS, De Jong MC, Dejong CHC. (2010) Malignant transformation of hepatocellular adenomas into hepatocellular carcinomas: a systematic review including more than 1600 adenoma cases. *HPB* 12:509–522. <https://doi.org/10.1111/j.1477-2574.2010.00222.x>.
- Nault JC, Couchy G, Balabaud C, Morcrette G, Caruso S, Blanc JF *et al.* (2017) Molecular classification of hepatocellular adenoma associates with risk factors, bleeding, and malignant transformation. *Gastroenterology* 152:880–894. <https://doi.org/10.1053/j.gastro.2016.11.042>.
- Dokmak S, Belghiti J. (2015) Will weight loss become a future treatment of hepatocellular adenoma in obese patients? *Liver Int* 35:2228–2232. <https://doi.org/10.1111/liv.12925>.
- Rooks JB, Ory HW, Ishak KG, Strauss LT, Greenspan JR, Hill AP *et al.* (1979) Epidemiology of hepatocellular adenoma. The role of oral contraceptive use. *J Am Med Assoc* 242:644–648.
- Haring MPD, Gouw ASH, de Haas RJ, Cuperus FJC, de Jong KP, de Meijer VE. (2019) The effect of oral contraceptive pill cessation on hepatocellular adenoma diameter: a retrospective cohort study. *Liver Int* 39:905–913. <https://doi.org/10.1111/liv.14074>.
- Klompshouwer AJ, Alblas M, van Rosmalen BV, Haring MPD, Venema E, Doukas M *et al.* (2019) Development and validation of a model to predict regression of large size hepatocellular adenoma. *Am J Gastroenterol* 114:1292–1298. <https://doi.org/10.14309/ajg.0000000000000182>.
- Longerich T, Endris V, Neumann O, Rempel E, Kirchner M, Abadi Z *et al.* (2019) RSPO2 gene rearrangement: a powerful driver of β -catenin activation in liver tumours. *Gut* 68:1287–1296. <https://doi.org/10.1136/gutjnl-2018-317632>.
- Gaspersz MP, Klompshouwer AJ, Broker MEE, Thomeer MGJ, van Aalten SM, Steegers E *et al.* (2020) Growth of hepatocellular adenoma during pregnancy: a prospective study. *J Hepatol* 72:119–124. <https://doi.org/10.1016/j.jhep.2019.09.011>.
- Colombo M, Fomer A, Ijzermans J, Paradis V, Reeves H, Vilgrain V *et al.* (2016) EASL clinical practice guidelines on the management of benign liver tumours. *J Hepatol* 65:386–398. <https://doi.org/10.1016/j.jhep.2016.04.001>.
- Tran TT, Ahn J, Reau NS. (2016) ACG clinical guideline: liver disease and pregnancy. *Am J Gastroenterol* 111:176–194. <https://doi.org/10.1038/ajg.2015.430>.
- Strauss E, Ferreira A de SP, França AVC, Lyra AC, Barros Fm do R, Silva I *et al.* (2015) Diagnosis and treatment of benign liver nodules: Brazilian society of hepatology (SBH) recommendations. *Arq Gastroenterol* 52(Suppl 1):47–54. <https://doi.org/10.1590/S0004-28032015000500003>.
- Marrero JA, Ahn J, Reddy RK. (2014) ACG clinical guideline: the diagnosis and management of focal liver lesions. *Am J Gastroenterol* 109:1328–1347. <https://doi.org/10.1038/ajg.2014.213>.
- Eisenhauer EA, Therasse P, Bogaerts J, Schwartz LH, Sargent D, Ford R *et al.* (2009) New response evaluation criteria in Solid tumours: revised RECIST guideline (version 1.1). *Eur J Canc* 45:228–247. <https://doi.org/10.1016/j.ejca.2008.10.026>.
- Haring MPD, Spijkerboer CS, Cuperus FJ, Duiker EW, De Haas RJ, De Meijer VE. (2020) Systematic Review of Behavior and Complications of hepatocellular Adenoma during Pregnancy and puerperium. PROSPERO. CRD42020181650, https://www.crd.york.ac.uk/prospero/display_record.php?ID=CRD42020181650. [Accessed 5 July 2020].
- Kühn-Institut Julius. (2017) Cadima. <https://www.cadima.info/index.php>. [Accessed 23 January 2020].
- Vandenbroucke JP, von Elm E, Altman DG, Gotzsche PC, Mulrow CD, Pocock SJ *et al.* (2007) Strengthening the reporting of observational studies in Epidemiology (STROBE): explanation and elaboration. *Ann Intern Med* 147. <https://doi.org/10.7326/0003-4819-147-8-200710160-00010-w1>. W.
- Stroup DF, Berlin JA, Morton SC, Olkin I, Williamson GD, Rennie D *et al.* (2000) Meta-analysis of observational studies in Epidemiology: a

- proposal for reporting. *J Am Med Assoc* 283:2008–2012. <https://doi.org/10.1001/jama.283.15.2008>.
22. Gagnier JJ, Kienle G, Altman DG, Moher D, Sox H, Riley D *et al.* (2014) The CARE guidelines: consensus-based clinical case report guideline development. *J Clin Epidemiol* 67:46–51. <https://doi.org/10.1016/j.jclinepi.2013.08.003>.
 23. Stang A. (2010) Critical evaluation of the newcastle-ottawa scale for the assessment of the quality of nonrandomized studies in meta-analyses. *Eur J Epidemiol* 25:603–605. <https://doi.org/10.1007/s10654-010-9491-z>.
 24. Wells G, Shea B, O'Connell D, Peterson J, Welch V, Losos M *et al.* The newcastle-ottawa scale (NOS) for assessing the quality of nonrandomised studies in meta-analyses. Available at: http://www.ohri.ca/programs/clinical_epidemiology/oxford.asp. [Accessed 23 January 2020].
 25. OCEBM Levels of Evidence Working Group. (2011) The Oxford levels of evidence 2. *Oxford Cent Evidence-Based Med*. <https://www.cebm.ac.uk/resources/levels-of-evidence/ocebml-levels-of-evidence>. [Accessed 23 January 2020].
 26. Cobey FC, Salem RR. (2004) A review of liver masses in pregnancy and a proposed algorithm for their diagnosis and management. *Am J Surg* 187:181–191. <https://doi.org/10.1016/j.amjsurg.2003.11.016>.
 27. Fujita S, Kushihata F, Herrmann GE, Mergo PJ, Liu C, Nelson D *et al.* (2006) Combined hepatic resection and radiofrequency ablation for multiple hepatic adenomas. *J Gastroenterol Hepatol* 21:1351–1354. <https://doi.org/10.1111/j.1440-1746.2006.03184.x>.
 28. Wilson CH, Manas DM, French JJ. (2011) Laparoscopic liver resection for hepatic adenoma in pregnancy. *J Clin Gastroenterol* 45:828–833. <https://doi.org/10.1097/MCG.0b013e3181f97747>.
 29. Noels JE, Van Aalten SM, Van Der Windt DJ, Kok NFM, De Man RA, Terkivatan T *et al.* (2011) Management of hepatocellular adenoma during pregnancy. *J Hepatol* 54:553–558. <https://doi.org/10.1016/j.jhep.2010.07.022>.
 30. Klompenhouwer AJ, de Man RA, Thomeer MG, Ijzermans JN. (2017) Management and outcome of hepatocellular adenoma with massive bleeding at presentation. *World J Gastroenterol* 23:4579–4586. <https://doi.org/10.3748/wjg.v23.i25.4579>.
 31. Antoniadou K, Brooks CE. (1975) Hemoperitoneum from liver cell adenoma in a patient on oral contraceptives. *Surgery* 77:137–139.
 32. Lansing PB, McQuitty JT, Bradburn DM. (1976) Benign liver tumors: what is their relationship to oral contraceptives? *Am Surg* 42:744–760.
 33. Hibbard LT. (1976) Spontaneous rupture of the liver in pregnancy: a report of eight cases. *Am J Obstet Gynecol* 126:334–338. [https://doi.org/10.1016/0002-9378\(76\)90545-7](https://doi.org/10.1016/0002-9378(76)90545-7).
 34. Kent DR, Nissen ED, Nissen SE. (1977) Liver tumors and oral contraceptives. *Int J Gynaecol Obstet* 15:137–142. <https://doi.org/10.1002/j.1879-3479.1977.tb00663.x>.
 35. Kent DR, Nissen ED, Nissen SE, Ziehm DJ. (1978) Effect of pregnancy on liver tumor associated with oral contraceptives. *Obstet Gynecol* 51:148–151.
 36. Monks PL, Fryar BG, Biggs WW. (1986) Spontaneous rupture of an hepatic adenoma in pregnancy with survival of mother and fetus. *Aust New Zeal J Obstet Gynaecol* 26:155–157. <https://doi.org/10.1111/j.1479-828X.1986.tb01555.x>.
 37. Terkivatan T, de Wilt JH, de Man RA, Ijzermans JN. (2000) Management of hepatocellular adenoma during pregnancy. *Liver* 20:186–187.
 38. Jabbour N, Brenner M, Gagandeep S, Lin A, Genyk Y, Selby R *et al.* (2005) Major hepatobiliary surgery during pregnancy: safety and timing. *Am Surg* 71:354–358.
 39. Santambrogio R, Marconi AM, Ceretti AP, Costa M, Rossi G, Opocher E. (2009) Liver transplantation for spontaneous intrapartum rupture of a hepatic adenoma. *Obstet Gynecol* 113:508–510. <https://doi.org/10.1097/AOG.0b013e318187ff42>.
 40. Jeannot E, Lacape G, Gin H, Couchy G, Saric J, Laumonier H *et al.* (2012) Double heterozygous germline HNF1A mutations in a patient with liver adenomatosis. *Diabetes Care* 35:e35. <https://doi.org/10.2337/dc12-0030>.
 41. Scheffer HJ, Melenhorst MCAM, van Tilborg AAJM, Nielsen K, van Nieuwkerk KM, de Vries RA *et al.* (2015) Percutaneous irreversible electroporation of a large centrally located hepatocellular adenoma in a woman with a pregnancy wish. *Cardiovasc Intervent Radiol* 38:1031–1035. <https://doi.org/10.1007/s00270-014-1041-8>.
 42. Gryspeerdt F, Aerts R. (2018) Laparoscopic liver resection for hemorrhagic hepatocellular adenoma in a pregnant patient. *Acta Chir Belg* 118:322–325. <https://doi.org/10.1080/00015458.2017.1379790>.
 43. Sanford B, Hoepfner C, Ju T, Theisen BK, Buabudd A, Estroff JM. (2020) Multidisciplinary management of the pregnant patient in haemorrhagic shock secondary to an undiagnosed ruptured liver adenoma. *BMJ Case Rep* 13e231995. <https://doi.org/10.1136/bcr-2019-231995>.
 44. Baird JN, Hawley RG. (1971) Spontaneous rupture of the liver during pregnancy. Report of a case. *J Reprod Med* 6:198–200. [https://doi.org/10.1016/0002-9378\(76\)90545-7](https://doi.org/10.1016/0002-9378(76)90545-7).
 45. Motsay GJ, Gamble WG. (1972) Clinical experience with hepatic adenomas. *Surg Gynecol Obstet* 134:415–418.
 46. Stenwig AE, Solgaard T. (1975) Ruptured benign hepatoma associated with an oral contraceptive. A case report. *Virchows Arch A Pathol Anat Histol* 367:337–343.
 47. Hayes D, Lamki H, Hunter IWE. (1977) Hepatic-cell adenoma presenting with intraperitoneal haemorrhage in the puerperium. *Br Med J* 2:1394. <https://doi.org/10.1136/bmj.2.6099.1394>.
 48. Stock RJ, Labudovich M, Ducatman B. (1985) Asymptomatic first-trimester liver cell adenoma: diagnosis by fine-needle aspiration cytology with cytochemical and ultrastructural study. *Obstet Gynecol* 66:287–290. <https://doi.org/10.5555/uri:pii:0039606075900185>.
 49. Tsang V, Halliday AW, Collier N, Benjamin IS, Blumgart LH. (1989) Hepatic cell adenoma: spontaneous rupture during pregnancy. *Dig Surg* 6:86–87. <https://doi.org/10.1159/000171896>.
 50. al-Otaibi L, Whitman GJ, Chew FS. (1995) Hepatocellular adenoma. *AJR Am J Roentgenol* 165:1426. <https://doi.org/10.2214/ajr.165.6.7484578>.
 51. Hill MA, Albert T, Zieske A, Levine EA. (1997) Successful resection of multifocal hepatic adenoma during pregnancy. *South Med J* 90:357–361. <https://doi.org/10.1097/00007611-199703000-00021>.
 52. Stoot JHMB, van Roosmalen J, Terpstra OT, Schaapherder AFM. (2006) Life-threatening hemorrhage from adenomas in the liver during pregnancy. *Dig Surg* 23:155. <https://doi.org/10.1159/000094348>.
 53. Bernstein J, Spitzer Y, Reddy S, Mazur A. (2019) Hepatic adenoma during pregnancy and anesthetic management. *Int J Obstet Anesth* 39:137–140. <https://doi.org/10.1016/j.ijoa.2019.01.007>.
 54. Barbier L, Nault JC, Dujardin F, Scotto B, Besson M, de Muret A *et al.* (2019) Natural history of liver adenomatosis: a long-term observational

- study. *J Hepatol* 71:1184–1192. <https://doi.org/10.1016/j.jhep.2019.08.004>.
55. Haddouche A, Bellanne-Chantelot C, Rod A, Fournier L, Chiche L, Gautier J-F *et al.* (2019) Liver adenomatosis in patients with hepatocyte nuclear factor-1 alpha maturity onset diabetes of the young (HNF1A-MODY): clinical, radiological and pathological characteristics in a French series. *J Diabetes*. <https://doi.org/10.1111/1753-0407.12959>.
56. Sechi A, Deroma L, Lapolla A, Paci S, Melis D, Burlina A *et al.* (2013) Fertility and pregnancy in women affected by glycogen storage disease type I, results of a multicenter Italian study. *J Inherit Metab Dis* 36: 83–89. <https://doi.org/10.1007/s10545-012-9490-1>.
57. Grazioli L, Morana G, Kirchin MA, Schneider G. (2005) Accurate differentiation of focal nodular hyperplasia from hepatic adenoma at gadobenate dimeglumine-enhanced MR imaging: prospective study. *Radiology* 236:166–177. <https://doi.org/10.1148/radiol.2361040338>.
58. Grazioli L, Bondioni MP, Haradome H, Motosugi U, Tinti R, Frittoli B *et al.* (2012) Hepatocellular adenoma and focal nodular hyperplasia: value of gadoxetic acid-enhanced MR imaging in differential diagnosis. *Radiology* 262:520–529. <https://doi.org/10.1148/radiol.11101742>.
59. Suh CH, Kim KW, Kim GY, Shin YM, Kim PN, Park SH. (2015) The diagnostic value of Gd-EOB-DTPA-MRI for the diagnosis of focal nodular hyperplasia: a systematic review and meta-analysis. *Eur Radiol* 25:950–960. <https://doi.org/10.1007/s00330-014-3499-9>.
60. Broker MEE, Taimr P, de Vries M, Braun LMM, de Man RA, Ijzermans JNM *et al.* (2019) Performance of contrast-enhanced sonography versus MRI with a liver-specific contrast agent for diagnosis of hepatocellular adenoma and focal nodular hyperplasia. *AJR Am J Roentgenol*, 1–9. <https://doi.org/10.2214/AJR.19.21251>.
61. Ray JG, Vermeulen MJ, Bharatha A, Montanera WJ, Park AL. (2016) Association between MRI exposure during pregnancy and fetal and childhood outcomes. *JAMA, J Am Med Assoc* 316:952–961. <https://doi.org/10.1001/jama.2016.12126>.
62. van Rosmalen BV, Klompenhouwer AJ, de Graeff JJ, Haring MPD, de Meijer VE, Rifai L *et al.* (2019) Safety and efficacy of transarterial embolization of hepatocellular adenomas. *Br J Surg* 106:1362–1371. <https://doi.org/10.1002/bjs.11213>.
63. Mironov O, Jaber A, Beecroft R, Kachura JR. (2018) Retrospective single-arm cohort study of patients with hepatocellular adenomas treated with percutaneous thermal ablation. *Cardiovasc Intervent Radiol* 41:935–941. <https://doi.org/10.1007/s00270-018-1893-4>.
64. Bieze M, Phoa SSKS, Verheij J, Van Lienden KP, Van Gulik TM. (2014) Risk factors for bleeding in hepatocellular adenoma. *Br J Surg* 101: 847–855. <https://doi.org/10.1002/bjs.9493>.

Appendix A. Supplementary data

Supplementary data to this article can be found online at <https://doi.org/10.1016/j.hpb.2021.04.019>.