

University of Groningen

Renal Trapping in Accidental Metformin Intoxication

Posma, Rene A.; Wessels, A. Mireille A.; Dieperink, Willem; Roggeveld, Jan; Leuvenink, Henri G. D.; Horst, Iwan C. C. van der; Dunnen, Wilfred F. A. den; Nijsten, Maarten W.; Touw, Daan J.

Published in:
Kidney International Reports

DOI:
[10.1016/j.ekir.2020.06.009](https://doi.org/10.1016/j.ekir.2020.06.009)

IMPORTANT NOTE: You are advised to consult the publisher's version (publisher's PDF) if you wish to cite from it. Please check the document version below.

Document Version
Publisher's PDF, also known as Version of record

Publication date:
2020

[Link to publication in University of Groningen/UMCG research database](#)

Citation for published version (APA):

Posma, R. A., Wessels, A. M. A., Dieperink, W., Roggeveld, J., Leuvenink, H. G. D., Horst, I. C. C. V. D., Dunnen, W. F. A. D., Nijsten, M. W., & Touw, D. J. (2020). Renal Trapping in Accidental Metformin Intoxication. *Kidney International Reports*, 5(9), 1525-1528. <https://doi.org/10.1016/j.ekir.2020.06.009>

Copyright

Other than for strictly personal use, it is not permitted to download or to forward/distribute the text or part of it without the consent of the author(s) and/or copyright holder(s), unless the work is under an open content license (like Creative Commons).

The publication may also be distributed here under the terms of Article 25fa of the Dutch Copyright Act, indicated by the "Taverne" license. More information can be found on the University of Groningen website: <https://www.rug.nl/library/open-access/self-archiving-pure/taverne-amendment>.

Take-down policy

If you believe that this document breaches copyright please contact us providing details, and we will remove access to the work immediately and investigate your claim.

Downloaded from the University of Groningen/UMCG research database (Pure): <http://www.rug.nl/research/portal>. For technical reasons the number of authors shown on this cover page is limited to 10 maximum.

ACKNOWLEDGMENTS

Case 3 was presented as a poster “Recurrent FSGS? Maybe Not” by MRD and HA at the 15th Annual Mayo Clinic Update in Nephrology and Transplantation, Scottsdale, AZ, February 10–11, 2017.

SUPPLEMENTARY MATERIAL

Supplementary File (PDF)

Supplementary References.

REFERENCES

1. Haas M, Meehan SM, Karrison TG, et al. Changing etiologies of unexplained adult nephrotic syndrome: a comparison of renal biopsy findings from 1976–1979 and 1995–1997. *Am J Kidney Dis.* 1997;30:621–631.
2. Kitiyakara C, Eggers P, Kopp JB. Twenty-one-year trend in ESRD due to focal segmental glomerulosclerosis in the United States. *Am J Kidney Dis.* 2004;44:815–825.
3. Hommos MS, De Vriese AS, Alexander MP, et al. The incidence of primary vs secondary focal segmental glomerulosclerosis: a clinicopathologic study. *Mayo Clin Proc.* 2017;92:1772–1781.
4. Swaminathan S, Leung N, Lager DJ, et al. Changing incidence of glomerular disease in Olmsted County, Minnesota: a 30-year renal biopsy study. *Clin J Am Soc Nephrol.* 2006;1:483–487.
5. Gallon L, Leventhal J, Skaro A, et al. Resolution of recurrent focal segmental glomerulosclerosis after retransplantation. *N Engl J Med.* 2012;366:1648–1649.
6. Kemper MJ, Wolf G, Muller-Wiefel DE. Transmission of glomerular permeability factor from a mother to her child. *N Engl J Med.* 2001;344:386–387.
7. Sharma M, Sharma R, McCarthy ET, et al. “The FSGS factor”: enrichment and in vivo effect of activity from focal segmental glomerulosclerosis plasma. *J Am Soc Nephrol.* 1999;10:552–561.
8. O’Meara Y, Green A, Carmody M, et al. Recurrent glomerulonephritis in renal transplants: fourteen years’ experience. *Nephrol Dial Transplant.* 1989;4:730–734.
9. Hickson LJ, Gera M, Amer H, et al. Kidney transplantation for primary focal segmental glomerulosclerosis: outcomes and response to therapy for recurrence. *Transplantation.* 2009;87:1232–1239.

Renal Trapping in Accidental Metformin Intoxication



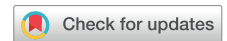

Rene A. Posma¹, A. Mireille A. Wessels², Willem Dieperink¹, Jan Roggeveld², Henri G.D. Leuvenink³, Iwan C.C. van der Horst⁴, Wilfred F.A. den Dunnen⁵, Maarten W. Nijsten¹ and Daan J. Touw²

¹Department of Critical Care, University of Groningen, University Medical Center Groningen, Groningen, The Netherlands; ²Department of Clinical Pharmacy and Pharmacology, University of Groningen, University Medical Center Groningen, Groningen, The Netherlands; ³Department of Surgery, University of Groningen, University Medical Center Groningen, Groningen, The Netherlands; ⁴Department of Intensive Care, Maastricht University Medical Center+, Maastricht University, Maastricht, The Netherlands; and ⁵Department of Pathology, University of Groningen, University Medical Center Groningen, Groningen, The Netherlands

Correspondence: Rene A. Posma, Department of Critical Care, University Medical Center Groningen, Hanzeplein 1, P.O. Box 30.001, HPC TA29, NL-9700 RB, Groningen, The Netherlands. E-mail: r.a.posma@umcg.nl

Received 11 February 2020; revised 3 June 2020; accepted 9 June 2020; published online 18 June 2020

Kidney Int Rep (2020) 5, 1525–1528; <https://doi.org/10.1016/j.ekir.2020.06.009>

© 2020 International Society of Nephrology. Published by Elsevier Inc. This is an open access article under the CC BY license (<http://creativecommons.org/licenses/by/4.0/>).

Metformin is widely used as an antihyperglycemic drug to treat patients with type 2 diabetes. Because metformin is renally excreted and not metabolized, it can accumulate in patients with renal insufficiency and cause lactic acidosis, known as metformin-associated lactic acidosis (MALA).^{1,2} The reported incidence of MALA ranges from 3 to 10 per 100,000 patient-years and is associated with a high mortality rate. However, the full clinical context or metformin blood concentration is often not reported,

making it challenging to distinguish metformin-associated from metformin-induced lactic acidosis (MILA), respectively.¹

Normally, metformin shows 2-compartment pharmacokinetics with a terminal half-life of 20 hours, suggesting the existence of a deeper compartment.² After oral administration to mice, accumulation of metformin was observed in the gut, kidneys, and liver.³ After 6 to 8 weeks of metformin therapy given to drug-naïve patients with type 2 diabetes, the

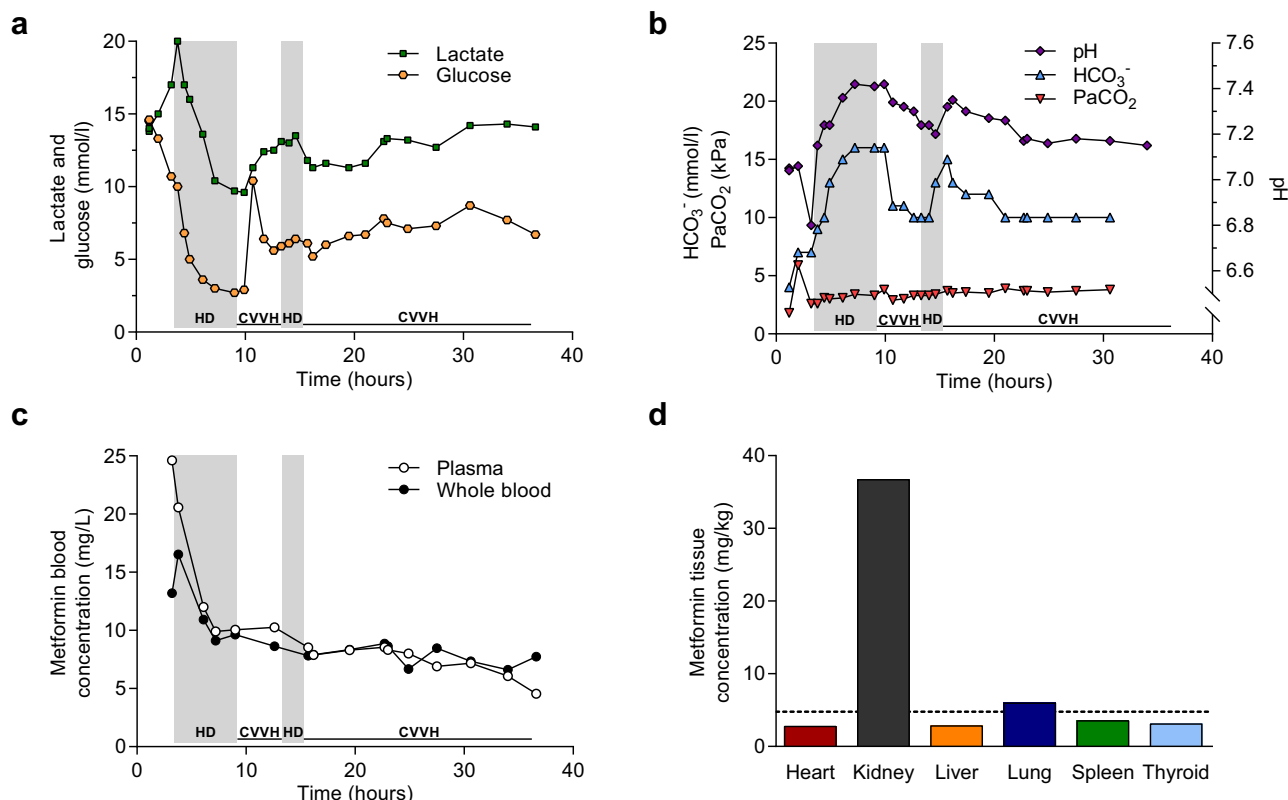

Figure 1. (a) Lactate and glucose levels, and (b) pH, bicarbonate (HCO_3^-), and arterial partial pressure of CO_2 (PaCO_2) measured by blood gas analysis (ABL90 FLEX, Radiometer, Bronshoj, Denmark) during intensive care unit (ICU) admission (to convert PCO_2 to mm Hg, multiply values in kPa by 7.5). The shaded gray area denotes the periods of intermittent hemodialysis (HD); continuous venovenous hemofiltration (CVVH) was performed during the remaining time. (c) Metformin concentration in plasma and whole blood during ICU admission (to convert metformin concentration to $\mu\text{mol/l}$, multiply values in mg/l by 7.74). (d) Metformin level in homogenized tissue samples of several organs that were obtained after an autopsy was performed. The dashed line represents the last plasma metformin concentration; the black bars represent a single value per organ. The patient died within 3 hours after the last blood sample was collected.

metformin level in the jejunum was about 30 to 300 times higher than plasma concentrations.⁴ During MALA, higher metformin concentrations have been measured in erythrocytes compared with plasma, and the drug remains detectable in plasma up to 3 weeks thereafter, suggesting the sustained release of metformin from deeper compartments to the extracellular fluid.⁵ Thirty-seven hours after a patient was admitted because of intentional metformin intoxication, approximately 2 and 20 times the plasma concentration of metformin was found in liver and kidney tissue, respectively.⁶ However, a similar metformin level in liver tissue compared to the plasma concentration after intentional metformin intoxication was also reported.⁷ Metformin tissue levels of patients presenting with accidental metformin intoxication are unknown. Here, we report the clinical course and autopsy of a patient admitted to the intensive care unit (ICU) with accidental metformin intoxication.

Four days after the onset of sharp abdominal pain, nausea and vomiting, and, at times bloody, diarrhea, the patient presented at the emergency department of another hospital. Upon initial assessment, the patient

was anuric, and laboratory tests showed acute renal failure (creatinine $903 \mu\text{mol/l}$) and severe metabolic acidosis (pH 7.04, bicarbonate 4 mmol/l , and lactate 11.5 mmol/l). Sodium bicarbonate 1.4% infusion was initiated, and 4 hours after admission to the referring hospital, the patient was transferred to our hospital in order to start acute dialysis. Subsequently, the patient was admitted to our ICU with acute renal failure and severe lactic acidosis due to suspected metformin intoxication and septic shock (Figure 1a–c). At admission to the ICU, metformin plasma concentration was 24.6 mg/l , which is 5 times the metformin concentration often considered being the toxic threshold (5 mg/l).^{2,8} The plasma concentration was twice the whole blood concentration (Figure 1c). After initiating hemodialysis using a low-flux dialyzer (Polyflux 17L, Baxter, Utrecht, The Netherlands) with a blood flow ranging from 200 to 300 ml/min and a dialysate flow of 500 ml/min, respectively, metformin plasma concentration declined more rapidly than the metformin concentration in whole blood, consistent with previous reports.⁴ After cessation of hemodialysis, continuous venovenous hemofiltration was initiated to prevent

potential drug rebound.^{9,S1} As metformin levels were not readily available, increased metabolic derangement during this period (Figure 1a and b) gave rise to clinical suspicion for a rebound effect. Subsequently, hemodialysis was administered for another 2 hours with similar dialysis settings, followed by 22 hours of continuous renal replacement therapy. Blood and stool cultures were both positive for *Salmonella enterica*. The patient was treated with norepinephrine at a maximum dose of 0.44 µg/kg per minute as vasopressor while remaining anuric throughout ICU admission, and ultimately died of multiorgan failure 39 hours after ICU admission.

In hindsight, we did not observe a rebound in drug levels after cessation of the first hemodialysis session, although lactate levels did increase considerably during this period (Figure 1a). The metformin concentration did not increase after dialysis was stopped, refuting the initial hypothesis of drug rebound. Therefore, the increasing lactate levels probably resulted from pharmacodynamic effects of metformin or metformin-independent causes for increased production or reduced clearance of lactate. As massively elevated aminotransferases (aspartate transaminase >19,000 U/l and alanine transaminase >4,000 U/l, respectively) were also accompanied by marked hypoglycemia (Figure 1a) and emerging coagulopathy, reduced lactate clearance due to acute liver failure seems to be a more likely explanation for the metabolic deterioration during this period.

During the autopsy, hepatic steatosis and signs of ischemic necrosis in zone 3 of the liver as well as renal tubular necrosis were observed. There was no evidence for gastrointestinal perforation or intestinal ischemia. The metformin level in renal tissue was 8-fold higher (36.8 mg/kg, Figure 1c) than the last plasma concentration. The metformin level in other organs, including the liver, approximated the plasma concentration, indicating that metformin equilibrated with the circulating concentration for these organs.

Because the metformin concentration plateaued between hemodialysis sessions, metformin clearance by renal replacement therapy has to be within the same range as the sum of potential redistribution from a deeper compartment and absorption from the gut, considering negligible renal clearance under anuria. As it has been previously reported that metformin clearance by continuous renal replacement therapy ranges from 9 to 71 to ml/min,^{9,S1} the corresponding influx should be at a similar rate. Based on the findings of the current study, however, we cannot distinguish to what extent redistribution or absorption contributed to the influx of metformin.

Metformin transport within the kidney indirectly requires energy. Metformin is transported into proximal tubule cells by organic cation transporter 2 and is primarily excreted into the urine by the proton-antiporter multidrug and extrusion transporter (MATE) 2.² MATE-1 dysfunction in mice, a species in which MATE-2 is not expressed, caused accumulation of metformin in liver and kidney tissue and led to lactic acidosis.^{S2} Likewise, inhibition of MATE-1 by atenolol increased metformin levels in rat kidneys.^{S3}

As the metformin level was elevated in kidney tissue, the efflux of metformin from the proximal tubules into urine or back into the circulation could be hampered in our patient. Renal secretory and subsequent drainage mechanisms were then thus overwhelmed and were neither able to sufficiently eliminate metformin into urine nor able to redistribute metformin to other compartments despite the presence of a concentration gradient after removal of metformin from the circulation by dialysis. Being a mild but specific mitochondrial inhibitor,^{S4–S7} it is unknown whether metformin in itself plays a role in this process.

Our study has some limitations that have to be pointed out. As it concerns a case report presenting a finding that has not been reported previously, it is unknown whether our results are generalizable to patients using metformin as regular treatment and, specifically, to patients with MALA or MILA. Moreover, we measured tissue metformin levels at only one timepoint, and therefore we cannot report longitudinal data of metformin distribution for each organ. Based on the respective causal roles of underlying systemic diseases and of metformin regarding the development of lactic acidosis, different definitions have been proposed to describe this phenomenon.¹ Depending on the presence of other pathophysiological conditions and the blood metformin concentration, lactic acidosis is regarded as being not related to, associated with, or induced by metformin therapy.¹ As this patient previously had a normal renal function and was admitted with an advanced stage of sepsis with renal and liver failure, we cannot ascertain conclusively the contribution of metformin toxicity to the degree of lactic acidosis or cause of death.

In conclusion, our study shows that, in contrast with the metformin level in other tissues and plasma, metformin markedly accumulated in renal tissue. We hypothesize that metformin did not redistribute from the kidneys into the extracellular fluid, while its concentration in blood declined due to prolonged renal replacement therapy. Because tissue of other organs had metformin levels comparable with the last plasma concentration, we believe that metformin equilibrated with the circulating concentration for these organs,

whereas this does not happen for the kidney, which thus can play a role in the development of accidental metformin intoxication.

DISCLOSURE

All the authors declared no competing interests.

SUPPLEMENTARY MATERIAL

Supplementary File (PDF)

Supplementary Methods.

Supplementary References.

CARE Checklist.

REFERENCES

1. Lalau JD, Kajbaf F, Protti A, et al. Metformin-associated lactic acidosis (MALA): moving towards a new paradigm. *Diabetes Obes Metab*. 2017;19:1502–1512.
2. Graham GG, Punt J, Arora M, et al. Clinical pharmacokinetics of metformin. *Clin Pharmacokinet*. 2011;50:81–98.
3. Wilcock C, Bailey CJ. Accumulation of metformin by tissues of the normal and diabetic mouse. *Xenobiotica*. 1994;24:49–57.
4. Bailey CJ, Wilcock C, Scarpello JHB. Metformin and the intestine. *Diabetologia*. 2008;51:1552–1553.
5. Kajbaf F, Bennis Y, Hurtel-Lemaire AS, et al. Unexpectedly long half-life of metformin elimination in cases of metformin accumulation. *Diabet Med*. 2016;33:105–110.
6. Moore KA, Levine B, Titus JM, et al. Analysis of metformin in antemortem serum and postmortem specimens by a novel HPLC method and application to an intoxication case. *J Anal Toxicol*. 2003;27:592–594.
7. Cantrell LF, Nelson CL, Gary RD, et al. Fatal metformin intoxication with markedly elevated blood and liver concentrations. *J Anal Toxicol*. 2012;36:657–659.
8. Kajbaf F, De Broe ME, Lalau JD. Therapeutic concentrations of metformin: a systematic review. *Clin Pharmacokinet*. 2016;55:439–459.
9. Ayoub P, Héto PO, Cormier M, et al. Toxicokinetics of metformin during hemodialysis. *Kidney Int Rep*. 2017;2:759–762.

Serum Calcification Propensity in Children on Chronic Hemodialysis



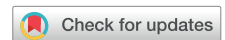

Aadil Kakajiwala¹, Andreas Pasch^{2,3,4}, Rachel Rogers⁵, Andrew Hoofnagle⁶, Sherin Meloni⁷, Susan L. Furth^{7,8}, Mary B. Leonard⁹, Lawrence Copelovitch^{7,8} and Michelle R. Denburg^{7,8}

¹Division of Critical Care Medicine, Children's National Medical Center, Washington, District of Columbia, USA; ²Calciscon AG, Nidau, Switzerland; ³Institute for Physiology and Pathophysiology, Johannes Kepler University Linz, Linz, Austria; ⁴Department of Internal Medicine and Nephrology, Lindenhofspital Bern, Bern, Switzerland; ⁵Biostatistics and Data Management Core, Children's Hospital of Philadelphia, Philadelphia, Pennsylvania, USA; ⁶Department of Laboratory Medicine, The University of Washington, Seattle, Washington, USA; ⁷Division of Nephrology, Children's Hospital of Philadelphia, Philadelphia, Pennsylvania, USA; ⁸Department of Pediatrics, Perelman School of Medicine at the University of Pennsylvania, Philadelphia, Pennsylvania, USA; and ⁹Division of Nephrology, Lucile Packard Children's Hospital, Stanford University School of Medicine, Palo Alto, California, USA

Correspondence: Aadil Kakajiwala, Division of Critical Care Medicine, Children's National Medical Center, 111 Michigan Ave NW, Washington District of Columbia 20010, USA. E-mail: akakajiwala@childrensnational.org

Received 13 April 2020; revised 9 June 2020; accepted 23 June 2020; published online 2 July 2020

Kidney Int Rep (2020) 5, 1528–1531; <https://doi.org/10.1016/j.ekir.2020.06.022>

© 2020 International Society of Nephrology. Published by Elsevier Inc. This is an open access article under the CC BY-NC-ND license (<http://creativecommons.org/licenses/by-nc-nd/4.0/>).

Disturbances in mineral metabolism, including elevations in parathyroid hormone (PTH), phosphate, and calcium × phosphate product, occur in patients with end-stage kidney disease (ESKD) and likely play an important role in cardiovascular morbidity and mortality.¹ In patients with chronic kidney disease (CKD), serum calcium and phosphate can precipitate in the vascular smooth muscle cell of the arteries, causing vascular calcification and vessel stiffening.^{S1} Serum calcification is a tightly regulated process inhibited by small molecules (such as magnesium, bicarbonate,

and pyrophosphate) and acidic plasma proteins (including albumin and fetuin-A).^{2–4} Dystrophic calcification of soft tissues and vascular walls can occur when these homeostatic defenses are overwhelmed.

Pasch *et al.* developed a functional nanoparticle based *in vitro* test (T50 test) that time-dependently assesses the *ex vivo* calcification propensity of serum. In the presence of serum proteins, supersaturated calcium and phosphate solutions form amorphous primary calciprotein particles (CPPs). These undergo a transition in shape and size into crystalline secondary CPPs (which