

University of Groningen

Undifferentiated round cell sarcoma with BCOR internal tandem duplications (ITD) or YWHAE fusions

Antonescu, Cristina R.; Kao, Yu-Chien; Xu, Bin; Fujisawa, Yumi; Chung, Catherine; Fletcher, Christopher D. M.; Graf, Nicole; Suurmeijer, Albert J.; Zin, Angelica; Wexler, Leonard H.

Published in:
Modern Pathology

DOI:
[10.1038/s41379-020-0557-5](https://doi.org/10.1038/s41379-020-0557-5)

IMPORTANT NOTE: You are advised to consult the publisher's version (publisher's PDF) if you wish to cite from it. Please check the document version below.

Document Version
Publisher's PDF, also known as Version of record

Publication date:
2020

[Link to publication in University of Groningen/UMCG research database](#)

Citation for published version (APA):

Antonescu, C. R., Kao, Y.-C., Xu, B., Fujisawa, Y., Chung, C., Fletcher, C. D. M., Graf, N., Suurmeijer, A. J., Zin, A., Wexler, L. H., Ferrari, A., Bisogno, G., & Alaggio, R. (2020). Undifferentiated round cell sarcoma with BCOR internal tandem duplications (ITD) or YWHAE fusions: a clinicopathologic and molecular study. *Modern Pathology*, 33(9), 1669-1677. <https://doi.org/10.1038/s41379-020-0557-5>

Copyright

Other than for strictly personal use, it is not permitted to download or to forward/distribute the text or part of it without the consent of the author(s) and/or copyright holder(s), unless the work is under an open content license (like Creative Commons).

The publication may also be distributed here under the terms of Article 25fa of the Dutch Copyright Act, indicated by the "Taverne" license. More information can be found on the University of Groningen website: <https://www.rug.nl/library/open-access/self-archiving-pure/taverne-amendment>.

Take-down policy

If you believe that this document breaches copyright please contact us providing details, and we will remove access to the work immediately and investigate your claim.

Downloaded from the University of Groningen/UMCG research database (Pure): <http://www.rug.nl/research/portal>. For technical reasons the number of authors shown on this cover page is limited to 10 maximum.



Undifferentiated round cell sarcoma with *BCOR* internal tandem duplications (ITD) or *YWHAE* fusions: a clinicopathologic and molecular study

Cristina R. Antonescu¹ · Yu-Chien Kao² · Bin Xu¹ · Yumi Fujisawa¹ · Catherine Chung³ · Christopher D. M. Fletcher⁴ · Nicole Graf⁵ · Albert J. Suurmeijer⁶ · Angelica Zin⁷ · Leonard H. Wexler⁸ · Andrea Ferrari⁹ · Gianni Bisogno¹⁰ · Rita Alaggio¹¹

Received: 13 February 2020 / Revised: 16 April 2020 / Accepted: 20 April 2020
© The Author(s), under exclusive licence to United States & Canadian Academy of Pathology 2020

Abstract

Until recently, undifferentiated round cell sarcomas (URCS) in infants have been considered a wastebasket diagnosis, composed of various pathologic entities and lacking consistent genetic alterations. The recent identification of recurrent *BCOR* internal tandem duplications (ITD) and less common alternative *YWHAE–NUTM2B/E* fusions in half of infantile URCS and the majority of so-called primitive myxoid mesenchymal tumors of infancy (PMMTI) suggests a common pathogenesis with clear cell sarcoma of the kidney which also harbors the same genetic alterations. These tumors also share a similar morphology and immunoprofile, including positivity for *BCOR*, cyclin D1, and *SATB2*. In this study, we investigate the largest cohort to date of genetically confirmed URCS and PMMTI with *BCOR* ITD or *YWHAE* fusions to better define their morphologic spectrum and clinical behavior. Twenty-eight cases harbored *BCOR* ITD and five *YWHAE* fusions, occurring in 29 infants and 4 children, 19 males and 14 females. Microscopically, 20 were classified as URCS and 13 as PMMTI. Follow-up was available in 25 patients, with 14 (56%) succumbing to their diseases at a mean duration of 18-months follow-up (range: 2–62). Six patients remained with no evidence of disease at a mean follow-up of 63 months (range: 4–192), four patients were still alive with disease (mean follow-up: 46 months, range: 4–120), and one died of other causes. Local recurrence and distant metastasis were each observed in 11/25 (44%) of the patients. The overall survival was 42% at 3 years and 34% at 5 years (median survival: 26 months). There was no statistically significant survival difference between cases diagnosed as URCS and PMMTI and between those with *BCOR* ITD and *YWHAE* fusions.

✉ Cristina R. Antonescu
antonesc@mskcc.org

¹ Department of Pathology, Memorial Sloan Kettering Cancer Center, New York, NY, USA

² Department of Pathology, Shuang Ho Hospital, Taipei Medical University, Taipei, Taiwan, ROC

³ Department of Pediatric Laboratory Medicine, The Hospital for Sick Children, Toronto, ON, Canada

⁴ Department of Pathology, Brigham and Women's Hospital, Boston, MA, USA

⁵ Department of Histopathology, University of Sydney, The Children's Hospital at Westmead, Sydney, NSW, Australia

⁶ Department of Pathology and Medical Biology, University Medical Center Groningen, University of Groningen, Groningen, The Netherlands

⁷ Institute of Pediatric Research Città della Speranza, Padova, Italy

⁸ Department of Pediatrics, Memorial Sloan Kettering Cancer Center, New York, NY, USA

⁹ Pediatric Oncology Unit, Fondazione IRCCS Istituto Nazionale dei Tumori, Milan, Italy

¹⁰ Department of Pediatric Hematology-Oncology, University of Padova, Padova, Italy

¹¹ Department of Pathology, Hospital Bambino Gesù, Rome, Italy

Introduction

The *BCOR* family of tumors includes a number of different entities, including soft tissue undifferentiated round cell sarcomas (URCS), primitive myxoid mesenchymal tumors of infancy (PMMTI), clear cell sarcoma of kidney (CCSK), and certain uterine sarcomas and intracranial tumors, having in common an undifferentiated round to spindle cell phenotype and overexpression of *BCOR* at both mRNA and protein levels. The *BCOR* genetic abnormalities include either ITD or various *BCOR* fusions, more often involving the *CCNB3* gene and less commonly other partners [1–3]. In a small subset of cases, alternative *YWHAE–NUTM2B/E* fusions may substitute for *BCOR* ITD as the driver oncogenic event [4]. Despite their significant morphologic and immunohistochemical overlap, the *BCOR* family of tumors comprise pathologic entities showing distinctive clinical presentations. For example, *BCOR* ITD-positive URCS and PMMTI are often limited to infants and truncal or intra-abdominal soft tissue sites, while CCSK involves the kidney of young children (2–4 years old), and tumors harboring *BCOR–CCNB3* fusions occur with predilection in the skeleton of adolescents [1, 2]. While the clinical behavior of CCSKs and *BCOR–CCNB3*-positive sarcomas have been studied in larger series [1, 5], the prognosis of *BCOR* ITD-positive URCS/PMMTI has not yet been established. Furthermore, it remains unclear if any morphologic or genotypic parameters are predictive of patient outcome. In this study, we investigate the pathologic features and clinical behavior of a large cohort of genetically confirmed *BCOR* ITD/*YWHAE–NUTM2B/E*-positive URCS and PMMTI.

Materials and methods

Patient selection and histologic diagnosis

Archival material from pediatric patients with diagnosis of either URCS or PMMTI, with confirmed molecular abnormalities of either *BCOR* ITD or *YWHAE–NUTM2B/E* fusions, was retrieved from the pathology files and personal consultations of the senior authors (CRA, CDF, RA) covering almost two decades (2001–19). All cases were reviewed centrally at MSKCC, by two sarcoma pathologists CRA and YCK. The cases were identified mainly by morphology and patient age, and subsequently confirmed by molecular testing. Thirty-three cases were collected. Hematoxylin and eosin-stained tissue sections and immunohistochemical stains (*BCOR*, *SATB2*) were available for re-review on all the cases selected for the study. Seventeen cases were previously included in the study by Kao et al., which reported follow-up data of only seven cases available at that time [4]. In this study, we collected follow-up

information of 14 of the 17 prior cases and also 11 of 16 subsequent cases. A diagnosis of PMMTI was designated if a sizable portion of the lesion was myxoid, arbitrarily designated as 30%, as no cutoff value was used in the initial description of PMMTI. However, most of the cases diagnosed as PMMTI in this series showed predominantly low cellularity, with the myxoid component often in the range of >80–90% of the material reviewed (Table 1). In all except two cases, the material available for review was from the surgical resection. Clinical follow-up and detailed treatment information were obtained by reviewing the patients' charts. The study was approved by the Institutional Review Board at participating institutions.

Molecular testing methods

Molecular tests were performed either retrospectively during our previous study (17 reported cases) or as part of the diagnostic workup (the remaining 16 cases). *BCOR* ITD was detected primarily by polymerase chain reaction (PCR), and in some cases also by whole transcriptome sequencing, and/or targeted sequencing methods, whereas *YWHAE* fusions were identified by fluorescence in situ hybridization (FISH) in all five cases, with some of them also detected by conventional cytogenetics, whole transcriptome sequencing, and/or reverse transcription-PCR (RT-PCR).

Whole transcriptome sequencing was performed in seven cases using frozen tissue material, as previously reported [4]. Targeted sequencing was performed in three additional cases using one of the following panels: Archer DX, targeted exome and Foundation One (one case each). PCR and Sanger sequencing for *BCOR* ITD were performed using genomic DNA isolated either from fresh-frozen or archival paraffin tissue in 25 samples. The sequencing results of the PCR products were analyzed by comparing to the NCBI human *BCOR* gene sequences. FISH for *YWHAE* and *NUTM2B/E* break-apart gene abnormalities was performed using custom design bacterial artificial chromosome (BAC) probes. Two cases were further confirmed by RT-PCR for *YWHAE–NUTM2B* fusion. Conventional karyotyping was performed in two cases. The whole transcriptome sequencing method, PCR and RT-PCR primers and protocols, and BAC clones for FISH have been described previously [4].

Statistical analysis

Statistical analysis was performed on SPSS software 22.0 (IBM Corporation, New York, NY, U.S.). The associations between the clinical variables and matched groups were evaluated by Fisher's exact test. The overall survival time was measured in months from the date of diagnosis to the date of death. Kaplan–Meier estimate was used to calculate the overall survival. The statistical significance of different

Table 1 Clinicopathologic and molecular findings of *YWHAE-NUTM2BE* and *BCOR*-ITD positive URCS and PMMTI.

#	Age/gender	Site	Diagnosis (% myxoid)	Genetics	Follow up	LR	Mets	Treatment (Surgery—S/chemotherapy—Ch)/ Response
1 ^{abdf}	5 mo/F	Back	URCS (0%)	<i>YWHAE-NUTM2BE</i>	NED (55 mo)	N	N	S + adjuvant Ch (IVA)
2 ^{abef}	4 mo/M	Pelvic	URCS (0%)	<i>YWHAE-NUTM2BE</i>	DOD (3 mo)	N	Y (cerebellum)	S + adjuvant Ch
3 ^{ac}	10 mo/M	Flank	URCS (0%)	<i>YWHAE-NUTM2BE</i>	NED (192 mo)	N	Y	Neoadjuvant Ch (VACA)/>50% necrosis on resection path response
4 ^a	0 mo/M	Buttock/sacral-coccygeal	URCS (0%)	<i>YWHAE-NUTM2BE</i>	DOD (12 mo)	N	Y	Ch
5 ^a	2 mo/F	Abd wall	URCS (0%)	<i>YWHAE</i>	N/A	N/A	N/A	Ch (VAIA)/ No response to Ch
6 ^{abf}	0 mo/M	Back	URCS (0%)	<i>BCOR</i> ITD (66 bp)	DOD (2 mo)	N	N	Ch (IVA/IVE/IVADo/cisplatin) + S
7 ^{abf}	0 mo/F	Pelvic	URCS (0%)	<i>BCOR</i> ITD (66 bp)	DOD (26 mo)	Y	Y	Ch (VAC) + RT + S
8 ^{abf}	3 mo/F	Jaw	URCS (0%)	<i>BCOR</i> ITD (66 bp)	DOD (8 mo)	N	N	S + Ch (VAIA)
9 ^{af}	11 mo/M	Chest wall	URCS (0%)	<i>BCOR</i> ITD (96 bp)	NED (54 mo)	N	N	S + Ch (VA, then ID)
10 ^{abf}	5 mo/M	Larynx	URCS (5%)	<i>BCOR</i> ITD (99 bp)	DOD (62 mo)	Y	Y	S + Ch (IVADo) + S
11 ^{af}	5 mo/M	RP/pelvis	URCS (5%)	<i>BCOR</i> ITD (n/a)	DOD (30 mo)	Y	N	S + Ch (IVADo/IVE) + RT
12 ^{af}	10 mo/M	Para-vertebral	URCS (0%)	<i>BCOR</i> ITD (99 bp)	DOD (7 mo)	N	N	Ch (VAC/IE) + S + brachytherapy/response to Ch: 90% reduction in tumor size
13 ^b	11 mo/F	Pre-sacral	URCS (0%)	<i>BCOR</i> ITD (129 bp)	DOD (13 mo)	N	Y (multiple brain mets)	S + Ch (VAC)
14 ^b	6 mo/F	Intra-abd	URCS (0%)	<i>BCOR</i> ITD (n/a)	DOD (53 mo)	Y	N	Ch
15 ^b	6 mo/F	Abd wall	URCS (10%)	<i>BCOR</i> ITD (93 bp)	DOD (6 mo)	N	Y (B, ST, Lung)	S + Ch (VAC)
16 ^b	2/M	Abd/pelvic	URCS (0%)	<i>BCOR</i> ITD (93 bp)	N/A	N/A	N/A	Ch
17 ^b	19 mo/M	Brain, CPA/post fossa	URCS (0%)	<i>BCOR</i> ITD (126 bp)	AWD (56 mo)	Y	N	S + Ch + RT
18 ^{abf}	0 mo/F	Chest wall post med	URCS (10%)	<i>BCOR</i> ITD (93 bp)	N/A	N/A	N/A	S + Ch (MAP)
19 ^c	16/M	Scapula	URCS (0%)	<i>BCOR</i> ITD (n/a)	N/A	N/A	N/A	S + Ch (MAP)
20 ^c	17/M	Paraspinal	URCS (10%)	<i>BCOR</i> ITD (n/a)	NED (4 mo)	N	N	S + Ch (MAP)
21 ^b	11 mo/F	Intracranial extra-axial	PMMTI (90%)	<i>BCOR</i> ITD (n/a)	N/A	N/A	N/A	Ch (VA, then IVA) + S
22 ^{abf}	2 mo/M	Para-spinal	PMMTI (90%)	<i>BCOR</i> ITD (96 bp)	NED (46 mo)	Y	Y	S + Ch (VA, the IVA)
23 ^{abf}	4 mo/F	Para-vertebral	PMMTI (30%)	<i>BCOR</i> ITD (120 bp)	AWD (120 mo)	Y	Y	N/A
24 ^{af}	9 mo/F	Abd wall	PMMTI (90%)	<i>BCOR</i> ITD (96 bp)	AWD (5 mo)	Y	N	S: Ch (ICE) + hyperthermia for recurrence/no path response
25 ^b	10 mo/M	Intra-thoracic	PMMTI (90%)	<i>BCOR</i> ITD (96 bp)	DOD (16 mo)	Y	Y	S + adjuvant Ch
26 ^b	12 mo/F	Ankle	PMMTI (90%)	<i>BCOR</i> ITD (96 bp)	DOC (11 mo)	Y	Y (tibia, inguinal LN)	Ch (IVA, VACA, irinotecan, temozolomide)/progress on treatment
27 ^{af}	0 mo/M	Neck	PMMTI (80%)	<i>BCOR</i> ITD (66 bp)	AWD (4 mo)	Y	N	Ch (IVADo)
28 ^c	12 mo/M	RP/intra-abd	PMMTI (90%)	<i>BCOR</i> ITD (n/a)	DOD (12 mo)	N	Y	S + Ch
29 ^{af}	3 mo/M	RP	PMMTI (90%)	<i>BCOR</i> ITD (96 bp)	DOD (3 mo)	N	N	Ch (IVA, VACA, irinotecan, temozolomide)/progress on treatment
30 ^b	12 mo/M	Intraspinal L1-L5	PMMTI (90%)	<i>BCOR</i> ITD (96 bp)	NED (24 mo)	N	N	Ch (IVADo)
31 ^b	11 mo/F	Orbit	PMMTI (80%)	<i>BCOR</i> ITD (96 bp)	N/A	N/A	N/A	S + Ch
32 ^{af}	6 mo/M	RP/para-vertebral	PMMTI (40%)	<i>BCOR</i> ITD (n/a)	N/A	N/A	N/A	
33 ^{af}	10 mo/F	Abd mass	PMMTI (40%)	<i>BCOR</i> ITD (63 bp)	N/A	N/A	N/A	

N/A not available, RP retroperitoneum, F female, M male, mo months, abd abdominal, CPA cerebellopontine angle, med mediastinum, NED no evidence of disease, DOD died of disease, AWD alive with disease, DOC died of other causes, LR local recurrence, Mets metastasis, Ch chemotherapy, S surgery, RT radiotherapy, VA vincristine-actinomycin-D, IVA ifosfamide-vincristine-actinomycin-D, IVE ifosfamide-vincristine, etoposide, VAIA vincristine-actinomycin-D-ifosfamide-adriamycin, IVADo ifosfamide-doxorubicin, IE ifosfamide-etoposide, ICE ifosfamide-carboplatin-etoposide.

^aBy FISH.

^bBy PCR.

^cBy conventional karyotype.

^dBy whole transcriptome sequencing.

^eTargeted NGS sequencing.

^f17 cases previously reported [4].

pathologic and molecular variables, such as type of genetic alterations and the morphologic patterns, were assessed in relation to survival by log-rank analysis. A $p < 0.05$ was considered as significant for all statistical analyses.

Results

Clinical features

The clinicopathologic features are summarized in Table 1. All except four patients were infants (<1 year of age), with four being diagnosed within the first month after birth, in keeping with congenital tumors. Two patients were diagnosed before age of 2, one of them presenting with a brain tumor. The remaining two patients were male teenagers, a 16 and a 17 year-old, both presenting with bone lesions, initially diagnosed as a small cell osteosarcoma due to the presence of tumoral mineralization observed radiographically. The entire cohort included 14 females and 19 males. Most tumors were located in the axial soft tissue, including trunk (back, paraspinal, intraspinal L1–5, flank, abdominal wall, chest wall; $n = 14$), abdomen/retroperitoneum/pelvis ($n = 10$) and intra-thoracic ($n = 2$). Less frequent sites of involvement included four in the head and neck (larynx, jaw, neck, orbit), two central nervous system (one intra-cranial/extra-axial, one posterior fossa) and one in the lower limb (ankle). Tumor size was available in seven patients and varied from 2.5–13 cm (mean 7 cm).

Follow-up and survival analysis

Follow-up information and treatment modalities were available in all except eight patients, which were either very recent cases or lost during follow-up. Eleven patients (44%) each developed local recurrences and distant metastases (locoregional lymph nodes, brain and bone). At last follow-up, 14 patients died of the disease (56%). Eight of them died within the first year after diagnosis, and 5 of them between 2 and 5 years after diagnosis (mean: 18 months, range: 2–62 months). Another patient (case 26) with a primary ankle tumor, metastatic to the ipsilateral tibia and inguinal lymph node, was treated with amputation and chemotherapy, and succumbed to an episode of adenovirus hepatitis. The remaining ten patients were still alive. Six of them had no evidence of disease (follow-up duration: 4–192 months, mean: 63 months), and four patients were alive with local or metastatic diseases (follow-up duration: 4–120 months, mean: 46 months).

All patients with primary tumors in the abdominal/pelvic cavity or retroperitoneum and with available follow-up information died of disease (100%, $n = 6$), compared with 4

of 11 (36%) patients with tumors localized in the trunk. Most of the patients with no evidence of disease had the primary tumor located in the trunk (two paraspinal, and one each in back, flank, chest wall and intraspinal L1–5).

All patients with information available received chemotherapy in either the neoadjuvant or adjuvant setting (Table 1). Various chemotherapy regimens were administered. First-line chemotherapy consisted of the vincristine–actinomycin-D (VA) combination, as given for infantile fibrosarcoma, in three cases, subsequently followed by ifosfamide-based chemotherapy, i.e., ifosfamide–doxorubicin (ID) or ifosfamide–vincristine–actinomycin-D (IVA). One case received methotrexate, adriamycin and cisplatin (MAP). In all other cases, first-line chemotherapy included an alkylating agent— ifosfamide or cyclophosphamide—plus other drugs such as vincristine, actinomycin-D, doxorubicin, etoposide, or carboplatin, according to different regimens.

Treatment response to chemotherapy was available in five cases. Objective response was observed in two cases: one case with a flank tumor had >50% necrosis on histologic evaluation of the resection, performed after ifosfamide-based chemotherapy (case 3); the patient was alive and disease free at the time of the analysis, 16 years after diagnosis. The second responding patient had a 90% size reduction of a pre-sacral tumor after neoadjuvant multi-agent chemotherapy (case 13); however, the patient developed multiple brain metastases shortly after surgery and died of disease. Two other patients did not show any response to neoadjuvant chemotherapy (cases 6 and 25), while another (case 28) with a retroperitoneal/intra-abdominal tumor progressed on treatment.

The median follow-up time for survivors was 50 months (range 4–192 months). Overall survival for the entire cohort was 42% at 3 years and 34% at 5 years, respectively, with a median survival of 26 months. Of tumors with URCS histology, 11/16 (69%) patients died of the disease, while 3 of 9 (33%) PMMTI patients succumbed to the disease. The mortality rates were similar between patients with *YWHAE–NUTM2B/E* fusions (2/4, 50%) and those with *BCOR* ITD (12/21, 57%). Patients classified as PMMTI had a 5 year-survival rate of 45%, while those with URCS 32%, however, the difference was not statistically significant ($p = 0.694$; Fig. 1a). Similarly, patients with *YWHAE*-positive tumors had a better outcome with a 5-year overall survival of 50%, compared to patients with *BCOR* ITD tumors, but was also not statistically significant ($p = 0.533$; Fig. 1b).

Pathologic findings

Microscopic features revealed that 20 cases were predominantly solid and composed of sheets of primitive small

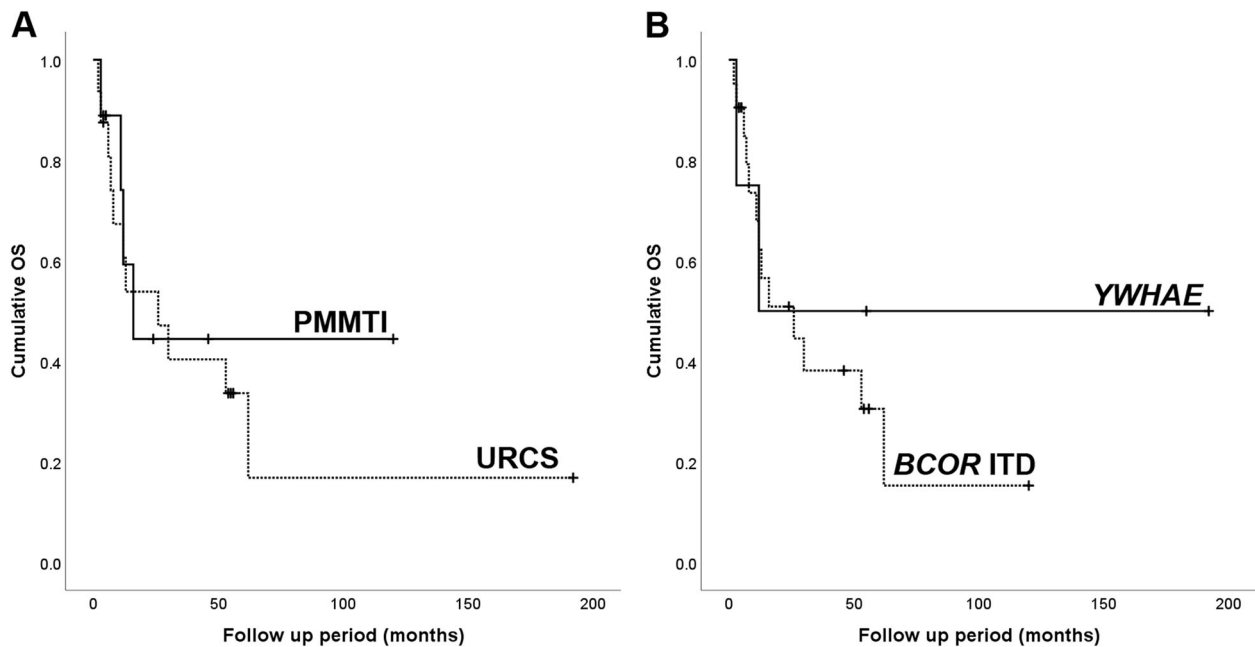

Fig. 1 Kaplan–Meier survival curves showing overall survival of different subgroups of patients. The differences were not statistically significant for **a** the two histologic types, URCS and PMMTI; and **b** the two genetic abnormalities, *YWHAE* fusions and *BCOR* ITD.

blue round to ovoid cells arranged in vague nests separated by thin fibrous stroma (Fig. 2). Lesional cells typically showed scant pale eosinophilic cytoplasm and uniform round nuclei with fine chromatin. Except for two cases, all tumors showed high mitotic activity (>10 MF/10 HPFs) and often large areas of geographic necrosis. Most tumors showed a primitive round, ovoid or short spindle cell phenotype, while other patterns such as epithelioid with moderate to abundant cytoplasm or marked nuclear pleomorphism were typically absent. Some tumors showed perivascular condensation of the tumor cells and vague marbling, reminiscent of a high-grade malignant peripheral nerve sheath tumor (Fig. 2). Two cases occurring in the skeleton were associated with bone matrix, mostly in the form of reactive new bone formation and focally suggestive of osteoid deposition, leading to a misdiagnosis of osteosarcoma (Fig. 2). No morphologic differences were observed between tumors harboring *YWHAE* fusion or *BCOR* ITD.

Thirteen cases showed primitive round to ovoid cells embedded within an abundant myxoid stroma, in keeping with a diagnosis of PMMTI (Fig. 3). Predominantly myxoid tumors had a deceptively bland and hypocellular appearance suggesting benign or low-grade diagnoses. A delicate vascular network was often noted. At higher magnification, the tumor cells showed round to ovoid nuclei, with mild to moderate atypia and diffuse hyperchromasia. Necrosis was present in a subset of cases, typically as a focal finding. Mitotic activity in this subset of cases was quite variable, ranging from 1–10 MF/10 HPFs.

All tumors showed diffuse and strong immunoreactivity for *BCOR* and *SATB2*, as previously reported (Figs. 2, 3) [6]. A smaller subset (30%) of cases was also tested with cyclin D1, which showed nuclear positivity. No other consistent marker expression was noted, most tumors being negative for desmin, myogenin, S100, SOX10, CK, etc. One case showed *TLE1* strong positivity, while all cases tested with *H3K27me3* showed retained expression.

Molecular abnormalities

Five cases showed the presence of *YWHAE* gene rearrangements, with four cases being confirmed to have *YWHAE–NUTM2B/E* fusions (Table 1). In two of these cases, karyotype analysis was performed showing a balanced $t(10;17)$ translocation in one case and a three-way translocation $t(10;14;17)$ in the second. One case was studied by whole transcriptome analysis. The fusions were confirmed by FISH and/or RT-PCR. The other two were detected by FISH to have *YWHAE* gene rearrangements, including one with also *NUTM2B/E* rearrangement by FISH.

In the remaining 28 cases the presence of a *BCOR* ITD was confirmed by one or two different platforms as follows: genomic PCR and Sanger sequencing in 25 cases, whole transcriptome in 6 cases and various targeted RNA or DNA sequencing approaches in three cases (Table 1). The exact length of the ITD was determined in 21 cases, ranging from 63 to 129 base-pairs (bp), with the two most prevalent sizes being 66 and 96 bp.

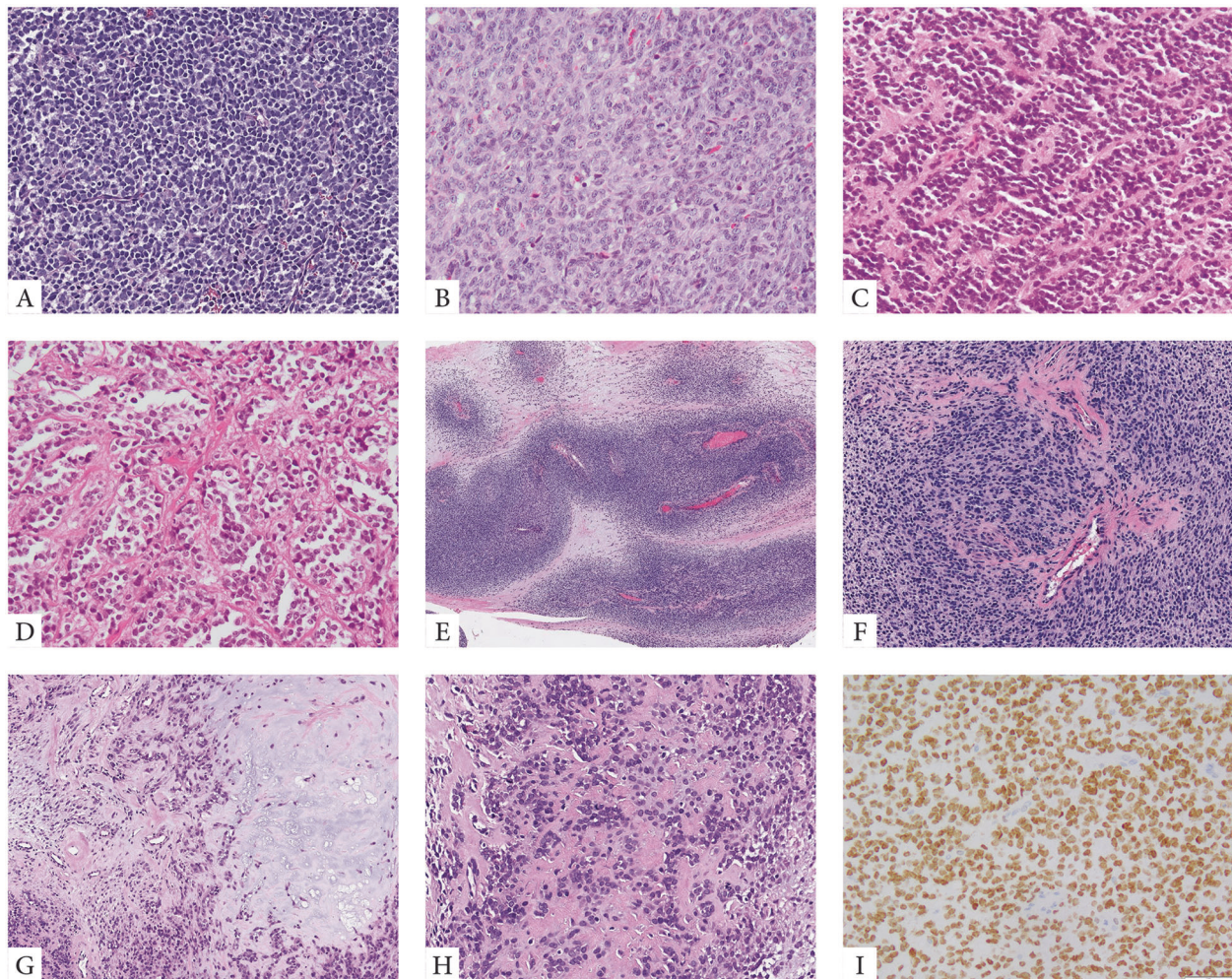

Fig. 2 Morphologic spectrum of URCS with *YWHAE* and *BCOR* ITD genetic alterations. *YWHAE-NUTM2B/E* positive congenital tumor composed of primitive round cells arranged in solid sheets and vague nests (a, case 4). *BCOR*-ITD infantile URCS showing a solid growth of undifferentiated round to ovoid cells with scant eosinophilic cytoplasm and vesicular nuclei with small nucleoli, mitotic activity is brisk (b, case 9). Alternative growth patterns included rosette formation and alveolar growth (c, d, case 12). Two cases occurred in adolescents both showing matrix formation radiographically and focally microscopically, being misinterpreted as small cell osteosarcomas

(e–h, cases 19&20). The scapular bone lesion in a 16 year-old male showed a marbled appearance on low power with alternating hyper and hypocellular areas (e, case 19); at high power the primitive round cells showed a vague nesting growth and focal hyalinized stroma which in the context of SATB2 positivity was interpreted as osteoid production (f). Similarly, the paraspinal lesion showing vertebral bone involvement and marked sclerosis on radiology, was composed of primitive round cells embedded in a myxochondroid and fibrotic matrix (g, h, case 20). Strong and diffuse *BCOR* expression is typically seen in all cases (i).

Discussion

Several groups of primitive round cell sarcomas are characterized by recurrent *BCOR* genetic alterations, resulting in oncogenic activation of *BCOR*. Although these pathologic entities show distinctive clinical presentations, they share significant overlap with regards to morphology, immunoprofile and molecular findings, suggesting a shared pathogenesis. The most common abnormality is a paracentric Xp11.4 inversion resulting in *BCOR-CCNB3* gene fusion, while less frequent examples harbor inter-chromosomal fusions between *BCOR* and various partners such as *MAML3*, *ZC3H7B*, *KMT2D*, *CHD9*, etc [1–3, 7]. Although

the *BCOR* breakpoints in the more prevalent *BCOR-CCNB3* and *BCOR-MAML3* fusions are consistently located in the last *BCOR* exon 15, encoding for the PUF domain, the remaining *BCOR* fusion variants have variable breakpoints outside the PUF domain [7]. In some of these fusions, *BCOR* has been reported as both the 5' and 3' partners; in the latter variants often lacking the typical *BCOR* overexpression [3, 7]. Similar to *BCOR-CCNB3* fusions, ITD alterations occur consistently within the last exon of *BCOR* [4, 5]. *BCOR* ITD have been described in half of the infantile URCS and in most PMMTI [4]. Rare cases of URCS harbor alternative *YWHAE-NUTM2B/E* fusions resulting in a similar *BCOR* activation program [4].

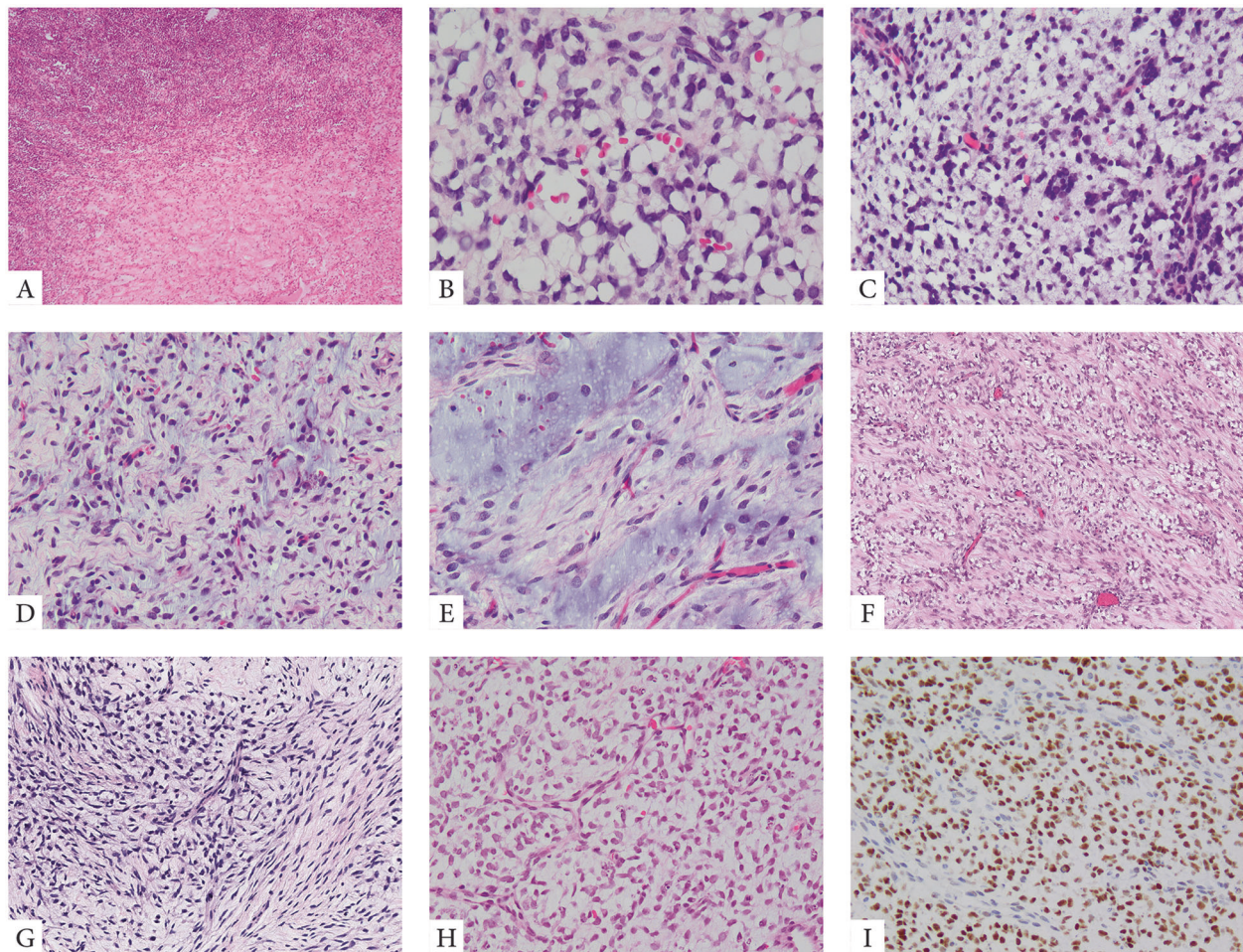

Fig. 3 Morphologic spectrum of PMMTI with *BCOR* ITD abnormalities. A small number of PMMTI cases showed areas of a solid round cell component limited to <30% of the mass (**a**, case 32). Most tumors however were diffusely myxoid with primitive round, ovoid or spindle cells floating within the extracellular matrix and associated with a delicate capillary network (**b–e**, cases 22,24,29).

Despite low cellularity, the mitotic activity was often increased (**b**, case 29). Focal areas of spindling within a fibromyxoid stroma was also noted in some cases (**f**, **g**, cases 28,31). Focal PMMTI-like areas were noted in a subset of URCS (**h**, case 18). Similar to URCS, PMMTI consistently showed strong immunoreactivity for *BCOR* (**i**).

Of interest, similar exon 15 *BCOR* ITD have also been described in a group of central nervous system primitive neuroectodermal tumors, similarly occurring in very young children [8], as well as in a rare subset of high grade endometrial stromal sarcomas with predominantly round cell morphology [9].

PMMTI was initially described as a new category of pediatric fibroblastic–myofibroblastic tumors, distinct from congenital/infantile fibrosarcoma [10]. PMMTIs are characterized by variable cellularity ranging from hypocellular myxoid areas to sheets of primitive cells with spindle, polygonal, or round cytomorphology, within a myxoid matrix with delicate vasculature. However, no myxoid component cutoff was used by the authors to define this entity. In this initial report, all six PMMTI occurred in infants, three of whom had congenital presentation of a soft tissue mass. Due to the overlapping clinical presentation in

infants with the *BCOR* URCS, our first study has investigated seven such PMMTI cases, including two patients from the initial publication, and confirmed that all except one case harbor similar *BCOR* ITD genetic alterations as demonstrated either by whole transcriptome or by genomic PCR [4]. In the current study, the 13 PMMTI cases were defined by the presence of a sizable myxoid component, arbitrarily, using a $\geq 30\%$ myxoid component cut-off, although most cases were predominantly myxoid (>90%), with the primitive round to ovoid cells being embedded in a copious myxoid matrix. Of note, a small subset of URCS also showed focal areas of myxoid change, suggesting a likely morphologic spectrum. Moreover, there was no difference in the size of *BCOR* ITD alterations between URCS and PMMTI. Sixty-nine percent (11/16) of patients with tumors displaying URCS histology died of disease, in contrast to 33% (3/9) PMMTI patients. Although both

PMMTI histology and *YWHAE* fusions were associated with a better overall survival compared to URCS and *BCOR* ITD genetic abnormalities, the difference was not statistically significant, suggesting that these tumors belong to a single clinicopathologic entity and PMMTI likely represents a morphologic variant of URCS with *BCOR* ITD, similar to the wide histologic spectrum observed in CCSK.

Additional multi-institutional, larger studies are needed to evaluate the impact of these various histologic subtypes and their myxoid component with survival. Due to its rare incidence, most of the cases included in this current analysis represent outside consults, with the inherent limitation that not all the material was available for review, and thus the estimate of the myxoid component might be inaccurate due to sampling variability. Based on the experience learned from CCSK, no significant difference in their clinical outcome has been established based on histologic patterns [11]. Thus, the mere presence or absence of myxoid stroma may not justify subclassification of an entity, which otherwise shares similar clinical and genetic features, although interestingly, all 13 PMMTI harbored *BCOR* ITD, and none of the *YWHAE* fusion positive tumors were classified as PMMTI.

This is the first study evaluating the clinical behavior and the therapeutic strategies applied in these patients with either *BCOR* ITD or *YWHAE* fusions. Overall, among the 25 patients with available follow-up, 14 (56%) succumbed to their disease at a mean of 18 months follow-up, regardless of their morphologic appearance or genotype. Six patients remained with no evidence of disease at a mean follow-up of 63 months, two of them harbored a *YWHAE-NUTM2B/E* fusion and two displayed PMMTI histology. Our results demonstrated that patients followed a highly aggressive clinical course, with a 3-year overall survival of 42% and 5-year overall survival of 34% (median survival: 26 months). As a retrospective study of an extremely rare disease entity and a predominantly consultation-based case cohort, this study was bound to significant limitations, including small case number, lack of complete data on certain parameters, such as tumor size, disease stage at presentation, and margin status of surgical resection, and uniform therapy protocols. Further multi-institutional investigations or prospectively-driven case registry studies are needed to provide stronger correlations between pathologic findings and survival, and therefore to better guide treatments for these patients.

As previously documented, most of the patients were infants and presented with large, bulky tumors often involving the trunk or abdominal/pelvic cavity. Two outlier cases presented in older children (both male teenagers) as destructive and sclerotic bone tumors (vertebral body and scapula). Due to their radiographic appearance, focal bone matrix deposition and SATB2

diffuse reactivity, both cases were misinterpreted as small cell osteosarcomas and treated as such. The clinical features of these two cases (skeletal lesions in male children) is highly reminiscent of the common presentation of *BCOR-CCNB3* fusion positive sarcomas [1, 2]. In fact, focal osteoid matrix deposition has been reported in rare cases of *BCOR-CCNB3* positive tumors, further highlighting diagnostic challenges [2].

In conclusion, this study investigated the clinicopathologic features of 33 patients with URCS harboring *BCOR* ITD or *YWHAE* fusion, with follow-up information in 25 of the cases, highlighting their aggressive clinical behavior. There was no significant survival difference between different genotypes (*BCOR* ITD vs *YWHAE* fusion) and between those classified microscopically as URCS and PMMTI, suggesting a single pathologic entity.

Acknowledgements Dr. Matthew Drake, Canterbury Health Laboratories, Christchurch, New Zealand (Case 13).

Funding P50 CA140146-01 (CRA), P30 CA008748 (CRA), P50 CA217694 (CRA), Cycle for Survival (LW, CRA), St Baldrick Foundation (CRA), Kristen Ann Carr Foundation (CRA).

Conflict of interest The authors declare no conflicts of interest.

Publisher's note Springer Nature remains neutral with regard to jurisdictional claims in published maps and institutional affiliations.

References

- Pierron G, Tirode F, Lucchesi C, Reynaud S, Ballet S, Cohen-Gogo S, et al. A new subtype of bone sarcoma defined by *BCOR-CCNB3* gene fusion. *Nat Genet.* 2012;44:461–6.
- Kao YC, Owosho AA, Sung YS, Zhang L, Fujisawa Y, Lee JC, et al. *BCOR-CCNB3* fusion positive sarcomas: a clinicopathologic and molecular analysis of 36 cases with comparison to morphologic spectrum and clinical behavior of other round cell sarcomas. *Am J Surg Pathol.* 2018;42:604–15.
- Specht K, Zhang L, Sung YS, Nucci M, Dry S, Vaiyapuri S, et al. Novel *BCOR-MAML3* and *ZC3H7B-BCOR* gene fusions in undifferentiated small blue round cell sarcomas. *Am J Surg Pathol.* 2016;40:433–42.
- Kao YC, Sung YS, Zhang L, Huang SC, Argani P, Chung CT, et al. Recurrent *BCOR* internal tandem duplication and *YWHAE-NUTM2B* fusions in soft tissue undifferentiated round cell sarcoma of infancy: overlapping genetic features with clear cell sarcoma of kidney. *Am J Surg Pathol.* 2016;40:1009–20.
- Roy A, Kumar V, Zorman B, Fang E, Haines KM, Doddapaneni H, et al. Recurrent internal tandem duplications of *BCOR* in clear cell sarcoma of the kidney. *Nat Commun.* 2015;6:8891.
- Kao YC, Sung YS, Zhang L, Jungbluth AA, Huang SC, Argani P, et al. *BCOR* overexpression is a highly sensitive marker in round cell sarcomas with *BCOR* genetic abnormalities. *Am J Surg Pathol.* 2016;40:1670–8.
- Kao Y, Sung YS, Argani P, Swanson D, Alaggio R, Tap W, et al. *NTRK3* overexpression in undifferentiated sarcomas with *YWHAE* and *BCOR* genetic alterations. *Mod Pathol.* 2020. <https://doi.org/10.1038/s41379-020-0495-2>.

8. Sturm D, Orr BA, Toprak UH, Hovestadt V, Jones DTW, Capper D, et al. New brain tumor entities emerge from molecular classification of CNS-PNETs. *Cell*. 2016;164:1060–72.
9. Marino-Enriquez A, Lauria A, Przybyl J, Ng TL, Kowalewska M, Debiec-Rychter M, et al. *BCOR* internal tandem duplication in high-grade uterine sarcomas. *Am J Surg Pathol*. 2018;42:335–41.
10. Alaggio R, Ninfo V, Rosolen A, Coffin CM. Primitive myxoid mesenchymal tumor of infancy: a clinicopathologic report of 6 cases. *Am J Surg Pathol*. 2006;30:388–94.
11. Argani P, Perlman EJ, Breslow NE, Browning NG, Green DM, D'Angio GJ, et al. Clear cell sarcoma of the kidney: a review of 351 cases from the National Wilms Tumor Study Group Pathology Center. *Am J Surg Pathol*. 2000;24:4–18.