

University of Groningen

18 F-FDG PET/CT for response evaluation of regional lymph nodes in 97 head and neck squamous cell carcinoma patients

Hanemaaijer, Saskia H; Fazzi, Maran; Steenbakkers, Roel J H M; Dorgelo, Bart; van der Vegt, Bert; Witjes, Max J H; van der Laan, Bernard F A M; Oosting, Sjoukje F; Stormezand, Gilles N; Plaat, Boudewijn E C

Published in:
Clinical Otolaryngology

DOI:
[10.1111/coa.13566](https://doi.org/10.1111/coa.13566)

IMPORTANT NOTE: You are advised to consult the publisher's version (publisher's PDF) if you wish to cite from it. Please check the document version below.

Document Version
Publisher's PDF, also known as Version of record

Publication date:
2020

[Link to publication in University of Groningen/UMCG research database](#)

Citation for published version (APA):

Hanemaaijer, S. H., Fazzi, M., Steenbakkers, R. J. H. M., Dorgelo, B., van der Vegt, B., Witjes, M. J. H., van der Laan, B. F. A. M., Oosting, S. F., Stormezand, G. N., & Plaat, B. E. C. (2020). 18 F-FDG PET/CT for response evaluation of regional lymph nodes in 97 head and neck squamous cell carcinoma patients: Differences in the predictive value of residual disease after radiotherapy and chemoradiotherapy. *Clinical Otolaryngology*, 45(5), 805-810. <https://doi.org/10.1111/coa.13566>

Copyright

Other than for strictly personal use, it is not permitted to download or to forward/distribute the text or part of it without the consent of the author(s) and/or copyright holder(s), unless the work is under an open content license (like Creative Commons).

Take-down policy

If you believe that this document breaches copyright please contact us providing details, and we will remove access to the work immediately and investigate your claim.

Downloaded from the University of Groningen/UMCG research database (Pure): <http://www.rug.nl/research/portal>. For technical reasons the number of authors shown on this cover page is limited to 10 maximum.



¹⁸F-FDG PET/CT for response evaluation of regional lymph nodes in 97 head and neck squamous cell carcinoma patients: Differences in the predictive value of residual disease after radiotherapy and chemoradiotherapy

1 | BACKGROUND

Patients with unresectable locally advanced head and neck squamous cell carcinoma (HNSCC) are generally treated with chemoradiotherapy or radiotherapy alone.¹ After primary (chemo) radiotherapy, treatment response evaluation is performed around 12 weeks. Because salvage surgery in a previously irradiated neck is associated with a risk of complication and poor long-term outcome, salvage neck dissection is only performed in case of suspected residual lymph node metastasis.² However, treatment response evaluation after (chemo) radiotherapy is challenging because of the difficulties in differentiating residual disease from post-treatment tissue changes influencing CT and MRI imaging appearances.^{3,4} Besides CT and MRI, ¹⁸F-fluorodeoxyglucose positron emission tomography combined with computed tomography (¹⁸F-FDG PET/CT) has become an important modality for treatment response evaluation. The integration of ¹⁸F-FDG PET/CT in the international NCCN guidelines has ensured patients with FDG PET negative lymph nodes, who otherwise might have undergone salvage neck dissection, to be monitored with clinical follow-up and periodic imaging instead.⁵ Yet, for FDG PET positive lymph nodes smaller than 1 cm or FDG PET negative lymph nodes larger than 1 cm, there is insufficient evidence whether a salvage neck dissection should be performed; thereby leaving the difficult decision of a potentially unnecessary neck dissection to clinicians, the multidisciplinary team and the patient.⁶ Moreover, patient characteristics, primary treatment and HPV status could influence the identification of residual disease and might impact the diagnostic performance of ¹⁸F-FDG PET/CT.

We hypothesise that the predictive value of FDG PET positive lymph nodes for residual disease is lower after chemoradiotherapy compared with radiotherapy alone due to difference in therapy-induced changes. In addition, we hypothesise that p16 status, patient and tumour characteristics have influence on the diagnostic performance of ¹⁸F-FDG PET/CT. Therefore the aim of our study was to assess the accuracy of ¹⁸F-FDG PET/CT imaging in response evaluation of the neck in HNSCC patients, while differentiating between primary treatment, p16 status, patient and tumour characteristics.

2 | MATERIAL AND METHODS

2.1 | Data selection

Patients who received an ¹⁸F-FDG PET/CT after primary treatment with (chemo)radiotherapy for HNSCC between February 2013 and November 2018 at the University Medical Center Groningen (UMCG) were included. Exclusion criteria were as follows: patients who underwent ¹⁸F-FDG PET/CT scan for another reason than evaluation of treatment response, patients who were treated with surgery between initial treatment and ¹⁸F-FDG PET/CT evaluation as well as patients with nasopharyngeal cancer. Patients with NO disease were not excluded in order to resemble clinical practice and because previously undetectable regional metastasis can progress during treatment leading to regional detectable metastatic lymph nodes. However, a subgroup analysis omitting NO disease was performed. Patients with less than 1 year follow-up after treatment or who were treated in a palliative setting were also excluded from analysis. As advised by the NCCN guidelines, response evaluation was undertaken by CT or MRI at 8 weeks. In case of suspected partial response, an ¹⁸F-FDG PET/CT was performed 1 month after the initial treatment response. A total of 97 ¹⁸F-FDG PET/CT scans were performed.

All included patients were treated with curatively intended intensity-modulated radiotherapy, using a simultaneous integrated boost technique. Most patients received bilateral elective irradiation of the neck to a total dose of 54.25 Gy, in fractions of 1.55 Gy. The primary tumour and pathological lymph node metastases were treated to a total dose of 70 Gy, in 2 Gy fractions. Patients treated with concomitant chemoradiotherapy were irradiated five times per week. Patients not eligible for chemoradiotherapy but <70 years old were treated with an accelerated schedule of six fractions per week up to a total dose of 70 Gy. Patients ≥70 years old were treated five times a week. Chemotherapy consisted of either weekly cisplatin 40 mg/m² for 7 weeks or three cycles carboplatin 300-350 mg/m² at day 1 in combination with 5-FU 600 mg/m² as continuous infusion

This is an open access article under the terms of the Creative Commons Attribution-NonCommercial License, which permits use, distribution and reproduction in any medium, provided the original work is properly cited and is not used for commercial purposes.

© 2020 The Authors. *Clinical Otolaryngology* published by John Wiley & Sons Ltd.

on day 1-4 in 3-week cycles. Patient and clinical characteristics were retrospectively retrieved from electronic patient files and are presented in Table 1.

The presence of regional lymph node metastases was retrospectively assessed by analysis of the histopathology reports: lymph nodes were considered positive if viable tumour cells were detected on histological or cytological examination. Additionally, histopathological specimens of true positive, false positive and false negative ^{18}F -FDG PET/CT cases were revised without knowledge of the PET results by a head and neck pathologist. Negative lymph nodes were defined as the absence of malignant cells on histopathological

TABLE 1 Patient and tumour characteristics

	CRT	RT	Total
Patients N (%)	42 (44%)	55 (56%)	97 (100%)
Age at initial treatment^a			
Median	59	67	63
Range	45-70	41-88	41-88
Time interval^b			
Median	3.1	3.0	3.0
Range	2.5-3.9	2.4-3.8	2.4-3.9
Gender			
Male	29 (69.0)	43 (78.2)	72 (74.2)
Female	13 (31.0)	12 (21.8)	25 (25.8)
Tumour site			
Oropharynx	28 (66.7)	30 (54.5)	58 (59.8)
Larynx	9 (21.4)	14 (25.5)	23 (23.7)
Hypopharynx	3 (7.1)	7 (12.7)	10 (10.3)
Oral cavity	2 (4.8)	4 (1.8)	6 (6.2)
T classification^c			
T1	7 (16.7)	6 (10.9)	13 (13.4)
T2	5 (11.9)	17 (30.9)	22 (22.7)
T3	13 (31.0)	18 (32.7)	31 (32.0)
T4	17 (40.5)	14 (25.5)	31 (32.0)
N classification^c			
N0	4 (9.5)	19 (34.5)	23 (23.7)
N1	4 (9.5)	10 (18.2)	14 (14.4)
N2	32 (76.2)	22 (40.0)	54 (55.7)
N3	2 (4.8)	4 (7.3)	76 (6.2)
p16 status oropharyngeal carcinomas			
Positive	19 (67.9)	13 (44.8)	32 (55.1)
Negative	9 (32.1)	13 (44.8)	22 (37.9)
Unknown	0 (0.0)	3 (10.4)	3 (5.0)

Abbreviations: CRT, chemoradiotherapy; RT, radiotherapy; Total, total study cohort.

^a Age at last day of primary treatment.

^b Time between last primary treatment and ^{18}F -FDG PET/CT imaging, in months.

^c Based on the 7th edition of the American Joint Committee on Cancer.

Key points

- The authors describe their experience in evaluating treatment response scans using ^{18}F -FDG PET/CT to detect residual lymph node metastases in a homogenous group of 97HNSCC patients while differentiating between radiotherapy and chemoradiotherapy as primary treatment modality and P16 status.
- A significantly higher rate of false positives (14.3%) and a lower sensitivity (66.7%) was observed after chemoradiotherapy compared with radiotherapy as primary treatment modality (respectively, 1.8% and 100%).
- A lower positive predictive value (25.0%) was observed after chemoradiotherapy compared with radiotherapy as initial treatment (87.5%).
- A lower positive predictive value (37.5%) was observed in p16 positive oropharyngeal cancers compared with p16 negative cancers (75.0%).
- Studies evaluating ^{18}F -FDG PET/CT for assessment of treatment response should stratify for primary treatment modality and HPV status.

examination or in the course of clinical follow-up. During follow-up, all patients underwent clinical consultation including physical examination of the neck every three months in the first 2 years. In case of detectable lymph nodes, an additional echo graphic evaluation was performed. The definition used for the absence of enlarged lymph nodes was undetectable lymph nodes during physical examination and/or imaging. P16 was used as surrogate marker for HPV status. P16 immunohistochemistry (clone E6H4, Roche Ventana, pre-diluted by supplier) was performed on oropharyngeal carcinomas.

Before ^{18}F -FDG PET/CT (Biograph mCT-64 PET/CT; Siemens, Knoxville, Tenn) scans patients were instructed to fast, except for the consumption of water, for at least 6 hours before administration of 3 MBq/kg ^{18}F -FDG. Serum glucose levels were evaluated before tracer injection. PET images were obtained with 2-3 minutes per bed position in three-dimensional setting. Images were reconstructed according to the European Association of Nuclear Medicine guidelines by using a time-of-flight iterative reconstruction method (three iterations; 21 subsets; and voxel size, $3.1819 \times 3.1819 \times 2$ mm) with point-spread-function correction. Images were corrected for random coincidences, scatter and attenuation, and were smoothed with a Gaussian filter of 6.5 mm in full-width at half-maximum. The scintigraphic assessment of lymph nodes on the ^{18}F -FDG PET/CT was done visually in which the nodal FDG uptake was graded as positive or negative. For this assessment, the FDG avidity of the lymph node and of the primary tumour, as well as the site of uptake, was taken into account. No definite criteria were used based on SUVs. In case of doubt, consensus was achieved in a multidisciplinary meeting or additional echo graphic evaluation was performed. If this was unclear to the nuclear radiologist, the decision was made in a multidisciplinary meeting.

2.2 | Statistical analysis

Statistical analysis was performed using SPSS (version 23 for Windows, Armonk, NY: IBM Corp.) to compute frequency tables, to calculate median, ranges and to perform the Pearson Chi-Square test. Univariate logistic regression analysis was used to analyse the association between false positives (FP), false negatives (FN), true positives (TP) and true negatives (TN) and other variables. Accordingly, the sensitivity, specificity, PPV, NPV, accuracy and p-values were derived. A *P*-value <.05 was considered statistically significant.

3 | RESULTS

A total of 97 patients were retrospectively included of which 55 patients were treated with radiotherapy and 42 with chemoradiotherapy. Patient and tumour characteristics are presented in Table 1. In the 58 oropharyngeal carcinomas tested for p16, there were 22 p16 negative tumours and 32 p16 positive tumours. HPV was confirmed in 25 (78.1%) of all p16 positive oropharyngeal carcinomas. In the remaining 7 (21.9%) p16 positive tumours, HPV status could not be assessed due to insufficient amount and/or quality of tumour tissue.

An ¹⁸F-FDG PET/CT positive imaging scan was seen in 16 out of 97 patients (16.5%) at initial response evaluation. Negative imaging scans were seen in 81 out of 97 patients (83.5%). Using histopathological examination and a clinical follow-up of at least 1 year, seven out of sixteen (43.8%) positive scans were FP and one out of 81 (1.2%) negative scans was FN (Table 2). Examples of true and false positive lymph nodes on ¹⁸F-FDG PET/CT scans are shown in Figure 1. Histopathological review of the FP lymph node specimens either showed reactive hyperplasia, fibrosis or necrosis. Sensitivity, specificity, PPV, NPV and accuracy were calculated accordingly and respectively 90% (95% CI, 55 - 99), 92% (95% CI, 84-96), 56% (95% CI, 38-72), 99% (95% CI, 92-99) and 92% (95% CI, 84-96).

Stratifying the group for primary treatment, a significantly higher percentage of FP ¹⁸F-FDG PET/CT lymph nodes was observed in patients treated with chemoradiotherapy compared with radiotherapy alone, respectively 14.3% and 1.8% (*P* = .019). No significant differences between FN, TN and TP were observed between primary

treatment regimens. Sensitivity, specificity, NPV, PPV and accuracy of ¹⁸F-FDG PET/CT were all lower after primary treatment with chemoradiotherapy compared with radiotherapy alone (Table 2). Omitting patients with NO disease from this analysis did not change the NPV of PPV, and comparable results were found for sensitivity, specificity and accuracy. More detailed information on this subgroup analysis can be found in supplementary Table S1.

Additionally, the group was stratified for p16 status; p16 positive oropharyngeal cancers and p16 negative cancers. A significantly higher percentage of FP ¹⁸F-FDG PET/CT lymph nodes was seen in p16 positive oropharyngeal cancers compared with p16 negative cancers, respectively 3.1% and 1.6% (*P* = .025). Sensitivity, specificity, NPV, PPV and accuracy of ¹⁸F-FDG PET/CT were all lower p16 positive oropharyngeal cancers compared with p16 negative cancers (Table 3).

Using univariate logistic regression analysis, FP was associated with chemoradiotherapy (HR 3.0, 95% CI 1.0-8.8) and positive p16 status (HR 5.8, 95% CI 1.07-32.0). No association was found between FP and patient or tumour characteristics; gender, age, tumour site and T-, N- or M-stage. No relation between TP, TN, FN and patient characteristics, tumour characteristics, primary treatment or p16 status was found.

4 | DISCUSSION

Our experience in a consecutive, homogenous group of 97 mucosal HNSCC patients shows that the percentage of FP and subsequently the PPV of ¹⁸F-FDG PET/CT in treatment response evaluation of regional lymph nodes is influenced by the primary therapeutic treatment regimen, that is a PPV of 25.0% after chemoradiotherapy compared with 87.5% after radiotherapy without systemic treatment.

Additionally, p16 positivity is associated with a lower PPV compared with p16 negative tumour (37.5% versus 75.0%) and significantly higher percentage of false positives (5 vs 2, *P* = .025). The NPV of ¹⁸F-FDG PET/CT evaluation for residual lymph node metastasis in response assessment is high regardless of primary treatment and/or p16 status. A possible explanation for the lower diagnostic performance after chemotherapy compared with radiotherapy alone

TABLE 2 True and false positive/negative ¹⁸F-FDG PET/CT imaging scans with sensitivity, specificity, PPV, NPV and accuracy in relation to initial treatment

	Total scans	TP (%)	FP (%)	FN (%)	TN (%)
RT	55	7 (12.7)	1 (1.8)	0	47 (85.4)
CRT	42	2 (4.8)	6 (14.3)	1 (2.4)	33 (78.6)
Total	97	9 (9.3)	7 (7.2)	1 (1.0)	80 (82.5)
	Sensitivity (95% CI)	Specificity (95% CI)	PPV (95% CI)	NPV (95% CI)	Accuracy (95% CI)
RT	100 (5.9-100)	97.9 (88.9-99.5)	87.5 (50.2-97.9)	100 (100-100)	98.1 (90.3-99.9)
CRT	66.7 (9.4-99.2)	84.6 (69.5-94.1)	25.0 (10.1-49.7)	97.1 (86.9-99.4)	83.3 (68.6-93.03)
Total	90.0 (55.5-99.75)	92.0 (84.1-96.7)	56.3 (38.0-72.9)	98.7 (92.6-99.8)	91.8 (84.4-96.4)

Abbreviations: CRT, chemoradiotherapy; FN, false negatives; FP, false positives; NPV, negative predictive value; PPV, positive predictive value; RT, radiotherapy; TN, true negatives; Total, total study cohort; TP, true positives.

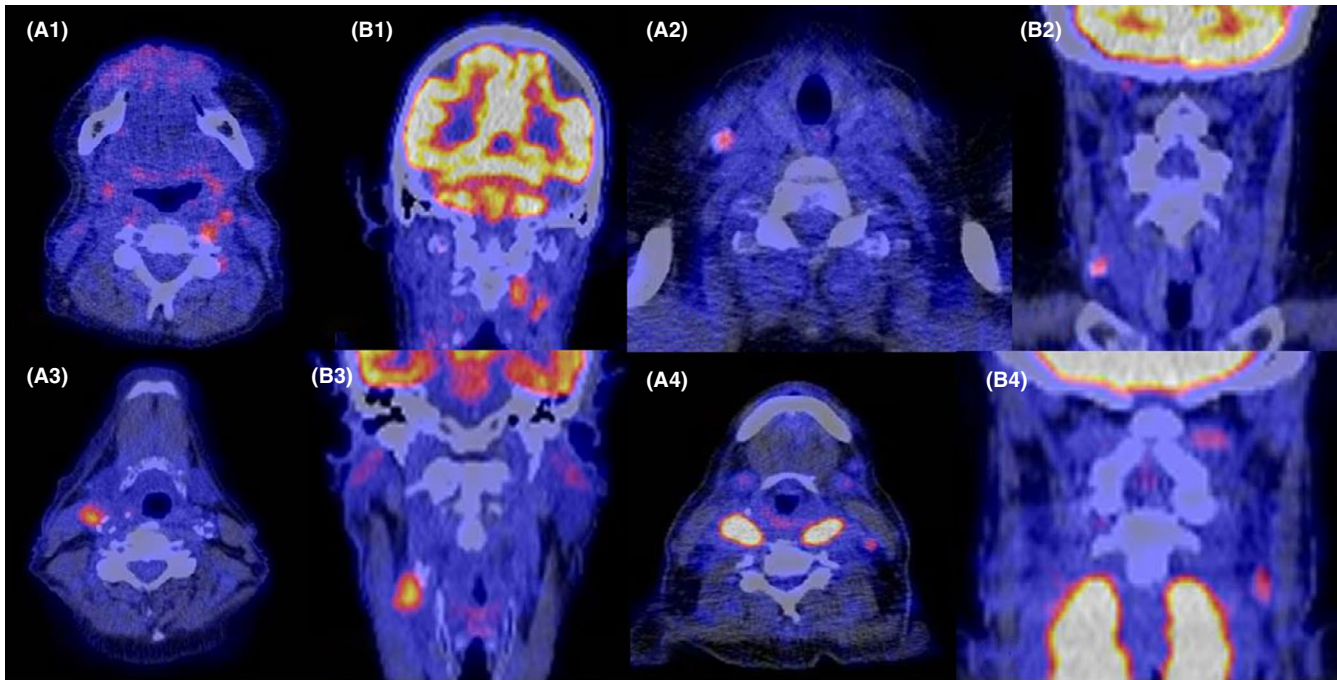

FIGURE 1 ^{18}F -FDG PET/CT images of true positive and false positive lymph nodes. Each number reflects a different case. Of all cases transversal images (A) and coronal images (B) are displayed. 1ab: response scan after chemoradiotherapy: false positive (no tumor) 2ab: response scan after chemoradiotherapy: true positive (tumor) 3ab: response scan after radiotherapy: true positive (tumor) 4ab: response scan after radiotherapy: false positive (no tumor); please note FDG-positive large goiter

TABLE 3 True and false positive/negative ^{18}F -FDG PET/CT imaging scans with sensitivity, specificity, PPV, NPV and accuracy in relation to p16 status

	Total scans	TP (%)	FP (%)	FN (%)	TN (%)
All p16 -	65	6 (9.2)	2 (3.1)	0	57 (87.7)
p16 +	32	3 (9.4)	5 (1.6)	1 (3.1)	23 (71.8)
	Sensitivity (95% CI)	Specificity (95% CI)	PPV (95% CI)	NPV (95% CI)	Accuracy (95% CI)
All p16 -	100 (54-100)	96.6 (88.3-99.6)	75.0 (43.2-92.1)	100 (100-100)	96.9 (89.3-99.6)
p16 +	75 (19.4-99.4)	82.1 (63.1-93.9)	37.5 (18.5-61.4)	95.8 (80.7-99.2)	81.3 (63.6-92.8)

Abbreviations: FN, false negatives; FP, false positives; NPV, negative predictive value; PPV, positive predictive value; TN, true negatives; TP, true positives.

could be a higher and/or prolonged level of tissue inflammation after concomitant chemoradiotherapy. This could result in an increased FDG uptake which confounded the interpretation of the PET images resulting in a false-positive interpretations. Repeating the scan at 16 weeks could potentially diminish the false-positive interpretations in patient treated with chemoradiotherapy, as suggested by Liu et al.⁷

The lower specificity in p16 positive tumours could be explained by the increased T-cell-based immune response reported in HPV positive tumours, resulting in the presence of inflammatory response in lymph nodes that takes longer to involute.⁸ To our knowledge, this is the first study that investigated the effect of different treatment modalities on the diagnostic performance of ^{18}F -FDG PET/CT in treatment response evaluation. Also, most earlier studies investigating FDG PET did not distinguish between treatment response scans and scans made on clinical suspicion during follow-up.⁹

Yet, consideration should be given to some particular aspect of the study. First, although histopathological findings were used as gold standard for calculating the NPV, not all patients underwent a salvage neck dissection, and in some cases, a salvage neck dissection did not include a neck levels according to international guidelines. Therefore, clinical follow-up was additionally used as a reference for the absence of (developed) suspicious lymph nodes. A follow-up time of ≥ 1 year was used which is important because Van den Wyngaert et al demonstrated that residual disease can be detected up to one year after initial treatment.¹⁰ Second, p16 was used as surrogate marker for HPV status, this includes the risk for misclassification of HPV negative tumours as HPV positive. Furthermore, daily clinical practice and following NCCN guidelines could result in pre-selection, in which a ^{18}F -FDG PET/CT is only made based on suspicion of residual primary, persistent disease or progression at CT or MRI imaging after 8 weeks.

4.1 | Comparison with other studies

The NPV in this study is comparable with that of a recent meta-analysis reporting 98%.¹¹ Likewise, our histopathological re-assessment confirmed the earlier suggestion by Schröder et al, that reactive changes due to primary treatment with chemotherapy might cause false-positive lymph nodes on ¹⁸F-FDG PET/CT.⁹ Moreover, previous studies have shown a lower PPV for residual disease of ¹⁸F-FDG PET/CT in p16 positive tumours compared with p16 negative tumours.^{10,12}

Rulach et al compared PPV of PET in both p16 positive and p16 negative post-treatment tumours for tumours residual disease and found a lower PPV (30.0%) in p16 positive tumours compared with p16 negative tumours (81.8%).¹² In this study, we also observed a lower PPV for lymph node evaluation of p16 positive oropharyngeal cancers (37.5%) compared with (75.0%) in p16 negative tumours.

5 | CONCLUSION

The results of our institutional experience promote the use of ¹⁸F-FDG PET/CT in treatment response evaluation. We suggest future studies analysing ¹⁸F-FDG PET/CT for evaluation of treatment response should include initial treatment modality and HPV status as a potential confounder for predicting residual disease. Future research is necessary to assess whether a different approach in treatment response evaluation is required after chemoradiotherapy, especially in HPV positive tumours. This may lead to subsequent imaging surveillance strategies in the current algorithms and to an improvement of the accuracy of ¹⁸F-FDG PET/CT imaging.

CONFLICT OF INTEREST

None to declare.

DATA AVAILABILITY STATEMENT

The data that support the findings of this study are available from the corresponding author upon reasonable request.

Saskia H. Hanemaaijer¹ 


Maran Fazzi¹

Roel J. H. M. Steenbakkers²

Bart Dorgelo^{3,4}

Bert van der Vegt⁵ 

Max J. H. Witjes⁶

Bernard F. A. M. van der Laan¹ 

Sjoukje F. Oosting⁷

Gilles N. Stormezand⁸

Boudewijn E. C. Plaat¹

¹Department of Otorhinolaryngology, Head and Neck Surgery, University Medical Center Groningen, University of Groningen, Groningen, The Netherlands

²Department of Radiotherapy, University Medical Center Groningen, University of Groningen, Groningen, The Netherlands

³Department of Radiology, University Medical Center Groningen, University of Groningen, Groningen, The Netherlands

⁴Department of Radiology, Martini Hospital, Groningen, The Netherlands

⁵Department of Pathology, University Medical Center Groningen, University of Groningen, Groningen, The Netherlands

⁶Section of Oncology, Department of Oral and Maxillofacial Surgery, University Medical Center Groningen, University of Groningen, Groningen, The Netherlands

⁷Department of Medical Oncology, University Medical Center Groningen, University of Groningen, Groningen, The Netherlands

⁸Department of Nuclear Medicine, University Medical Center Groningen, University of Groningen, Groningen, The Netherlands

Correspondence


Saskia H. Hanemaaijer, Department of Otorhinolaryngology, University Medical Center Groningen; University of Groningen, Hanzeplein 1, 9713 GZ Groningen, The Netherlands.

Email: s.h.hanemaaijer@umcg.nl

ORCID

Saskia H. Hanemaaijer  <https://orcid.org/0000-0002-1319-1788>

Bert van der Vegt  <https://orcid.org/0000-0002-2613-1506>

Bernard F. A. M. van der Laan  <https://orcid.org/0000-0002-5016-2871>

REFERENCES

- Petrelli F, Coinu A, Riboldi V, et al. Concomitant platinum-based chemotherapy or cetuximab with radiotherapy for locally advanced head and neck cancer: a systematic review and meta-analysis of published studies. *Oral Oncol.* 2014;50:1041-1048.
- Sassier AM, Esclamado RM, Wolf GT. Surgery after organ preservation therapy. Analysis of wound complications. *Arch Otolaryngol Head Neck Surg.* 1995;121:162-165.
- van den Bovenkamp K, Dorgelo B, Noordhuis MG, et al. Viable tumor in salvage neck dissections in head and neck cancer: Relation with initial treatment, change of lymph node size and human papillomavirus. *Oral Oncol.* 2018;77:131-136.
- Offiah C, Hall E. Post-treatment imaging appearances in head and neck cancer patients. *ClinRadiol.* 2011;66:13-24.
- National Comprehensive Cancer Network. Head and Neck Cancers NCCN Guidelines (Version 2.2018); 2018
- Mehanna H, Wong WL, McConkey CC, et al. PET-CT surveillance versus neck dissection in advanced head and neck. *Cancer N Engl J Med.* 2016;15:1444-1454.
- Liu HY, Milne R, Lock G, et al. Utility of a repeat PET/CT scan in HPV-associated Oropharyngeal Cancer following incomplete nodal response from (chemo)radiotherapy. *Oral Oncol.* 2019;88:153-159.
- Huang SH, O'Sullivan BO, Xu W, et al. Temporal nodal regression and regional control after primary radiation therapy for N2-N3 head-and-neck cancer stratified by HPV status. *Radiat Oncol Biol.* 2013;87:1078-1085.
- Schröder H, Fury M, Lee N, Kraus D. PET monitoring of therapy response in head and neck squamous cell carcinoma. *J. Nucl. Med.* 2009;74S-88S.

10. Van den Wyngaert T, Helsen N, Carp L, et al. Fluorodeoxyglucose-positron emission tomography/computed tomography after concurrent chemoradiotherapy in locally advanced head-and-neck squamous cell cancer: The ECLYPS Study. *J ClinOncol*. 2017;20:3458-3464.
11. Helsen N, Wyngaert T, Carp L, Stroobants S. FDG-PET/CT for treatment response assessment in head and neck squamous cell carcinoma: a systematic review and meta-analysis of diagnostic performance. *Eur J Nucl Med Mol Imaging*. 2018;45:1063-1071.
12. Rulach R, Zhou S, Hendry F, et al. 12 week PET-CT has low positive predictive value for nodal residual disease in human papillomavirus-positive oropharyngeal cancers. *Oral Oncol*. 2019;97:76-81.

SUPPORTING INFORMATION

Additional supporting information may be found online in the Supporting Information section.