

University of Groningen

New Fissure-Attached Nodules in Lung Cancer Screening

Han, Daiwei; Heuvelmans, Marjolein A; van der Aalst, Carlijn M; van Smoorenburg, Lisa H; Dorrius, Monique D; Rook, Mienieke; Nackaerts, Kristiaan; Walter, Joan E; Groen, Harry J M; Vliegenthart, Rozemarijn

Published in:
Journal of Thoracic Oncology

DOI:
[10.1016/j.jtho.2019.09.193](https://doi.org/10.1016/j.jtho.2019.09.193)

IMPORTANT NOTE: You are advised to consult the publisher's version (publisher's PDF) if you wish to cite from it. Please check the document version below.

Document Version
Final author's version (accepted by publisher, after peer review)

Publication date:
2020

[Link to publication in University of Groningen/UMCG research database](#)

Citation for published version (APA):

Han, D., Heuvelmans, M. A., van der Aalst, C. M., van Smoorenburg, L. H., Dorrius, M. D., Rook, M., Nackaerts, K., Walter, J. E., Groen, H. J. M., Vliegenthart, R., de Koning, H. J., & Oudkerke, M. (2020). New Fissure-Attached Nodules in Lung Cancer Screening: A Brief Report From The NELSON Study. *Journal of Thoracic Oncology*, 15(1), 125-129. <https://doi.org/10.1016/j.jtho.2019.09.193>

Copyright

Other than for strictly personal use, it is not permitted to download or to forward/distribute the text or part of it without the consent of the author(s) and/or copyright holder(s), unless the work is under an open content license (like Creative Commons).

The publication may also be distributed here under the terms of Article 25fa of the Dutch Copyright Act, indicated by the "Taverne" license. More information can be found on the University of Groningen website: <https://www.rug.nl/library/open-access/self-archiving-pure/taverne-amendment>.

Take-down policy

If you believe that this document breaches copyright please contact us providing details, and we will remove access to the work immediately and investigate your claim.

Downloaded from the University of Groningen/UMCG research database (Pure): <http://www.rug.nl/research/portal>. For technical reasons the number of authors shown on this cover page is limited to 10 maximum.

1 New **Fissure-attached** Nodules in Lung Cancer Screening: A Brief Report from The
2 NELSON Study

3

4

5 Daiwei Han^a
6 Marjolein A Heuvelmans^{b,c}
7 Carlijn M van der Aalst^d
8 Lisa H van Smoorenburg^e
9 Monique D Dorrius^a
10 Mienke Rook^{a, f}
11 Kristiaan Nackaerts^g
12 Joan E Walter^b
13 Harry J M Groen^h
14 Rozemarijn Vliegenthart^a
15 Harry J de Koning^d
16 Matthijs Oudkerke^{e,i}

17

18

19

20

21

22

23

24

25

26

27

28

29

30

31

32

33

34

35

36

37

38

39

40

41

42

- ^a University of Groningen, University Medical Center Groningen, Department of Radiology, Groningen, The Netherlands
- ^b University of Groningen, University Medical Center Groningen, Department of Epidemiology, Groningen, The Netherlands
- ^c Medisch Spectrum Twente, Department of Pulmonology, Enschede, The Netherlands
- ^d Erasmus MC - University Medical Center Rotterdam, Department of Public Health, Rotterdam, The Netherlands
- ^e University of Groningen, Faculty of Medical Sciences, Groningen the Netherlands
- ^f Martini Hospital, Department of Radiology, Groningen, The Netherlands
- ^g KU Leuven, University Hospitals Leuven, Department of Pulmonary Medicine, Leuven, Belgium
- ^h University of Groningen, University Medical Center Groningen, Department of Pulmonology, Groningen, The Netherlands
- ⁱ iDNA B.V., Groningen, the Netherlands

43

44

45 Disclosures:

46

47 Prof. Oudkerk discloses that he holds a financial interest in iDNA B.V..

48

49 **Abstract**

50 **Introduction**

51 In incidence lung cancer screening rounds, new pulmonary nodules are regular findings. They
52 have a higher lung cancer probability than baseline nodules. Previous studies showed that
53 baseline perifissural nodules (PFNs) represent benign lesions. Whether this is also the case for
54 incident PFNs is unknown. This study evaluated newly detected nodules in the Dutch-Belgian
55 randomized-controlled NELSON study with respect to incidence of fissure-attached nodules,
56 their classification, and lung cancer probability.

57 **Method**

58 Within the NELSON trial, 7,557 participants underwent baseline screening between April
59 2004 and December 2006. Participants with new nodules detected after baseline were
60 included. Nodules were classified based on location and attachment. Fissure-attached nodules
61 were re-evaluated to be classified as typical, atypical or non-PFN by two radiologists without
62 knowledge of participant lung cancer status.

63 **Result**

64 1,484 new nodules were detected in 949 participants (77.4% male, median age 59
65 [interquartile range: 55-63]) in the second, third and final NELSON screening round. Based
66 on 2-year follow-up or pathology, 1,393 nodules (93.8%) were benign. In total, 97 (6.5%)
67 were fissure-attached, including 10 malignant nodules. None of the new fissure-attached
68 malignant nodules was classified as a typical or atypical PFN.

69 **Conclusion**

70 In the NELSON study, 6.5% of incident lung nodules were fissure-attached. None of the lung
71 cancers that originated from a new fissure-attached nodule in the incidence lung cancer
72 screening rounds was classified as a typical or atypical PFN. Our results suggest that also in
73 the case of a new PFN, it is highly unlikely that these PFNs will be diagnosed as lung cancer.

74
75
76
77
78
79
80
81
82
83
84
85
86
87
88
89
90

INTRODUCTION (max 200 words)

Pulmonary nodules are common findings in lung cancer screening and in clinical settings (1–3). To increase the efficiency of lung cancer screening, it is key to timely and adequately identify high-risk nodules while preventing overdiagnosis and overtreatment. Nodule follow-up and management are mainly determined based on nodule size and growth rate (4-6). Recently, it was shown that new solid pulmonary nodules detected in incidence lung cancer screening rounds comprise a higher lung cancer probability compared with baseline nodules , and require more stringent follow-up of smaller nodules (4).

Twenty to thirty percent of screen-detected nodules from baseline is classified as perifissural nodule (PFN) (5–7). Previous studies showed that baseline PFNs and PFNs in clinical settings represent non-malignant lesions such as intrapulmonary lymph nodes (8–10). Whether this also applies for new incident PFNs is unknown. To investigate this, we evaluated newly detected nodules in the Dutch-Belgian randomized-controlled NELSON study with respect to incidence of perifissural nodules, their classification and lung cancer probability.

MATERIAL AND METHODS (max 350 words)

The NELSON trial (trial registration number, ISRCTN63545820) was authorized by the Dutch Health Care Committee and approved by Ethics Committees of all participating centers in the Netherlands and Belgium. Written informed consent was obtained from all participants. The study protocol has been published before (11,12). In brief, 15,792 participants between 50 and 75 years of age, who had daily smoked >15 cigarettes for >25 years or >10 cigarettes for >30 years, and were still smoking or had stopped smoking less than 10 years previously were randomized (1:1). The 'screen' group (N=7,900) received low-dose CT scans in year 1 (baseline), 2, 4 and 6.5.

For the current analyses, all participants with a new nodule $\geq 15\text{mm}^3$ in one of the three incidence screening rounds were included. Confirmation of malignancy was based on histology. In case it was not possible to obtain histology, but a nodule was highly suspicious for malignancy because of the combination of suspicious CT appearance, fast growth rate, and positive PET-CT result, the nodule was considered malignant and was treated with stereotactic radiotherapy. Details regarding imaging acquisition/analysis and nodule measurements are provided in the Supplementary Methods section, and Supplementary References.

Based on attachment, nodules were classified as vessel-attached, fissure-attached or intraparenchymal by the NELSON radiologists. All screening CT scans of participants with newly detected lung cancer were re-evaluated in retrospect by two radiologists (4 and 6 years of experience) to assess fissural attachment. Furthermore, benign and malignant fissure-attached nodules were re-evaluated by classifying them as typical, atypical or non-PFN. The definition of these nodule classifications were previously given by de Hoop et al. Typical

PFNs were defined as fissure-attached, homogeneous, solid nodules with smooth margins and lentiform triangular shape. Atypical PFNs were nodules that either met all features but were not attached to a visible fissure or were fissure-attached nodules that were convex on one side and round on the other side. All other fissure-attached nodules with a shape that did not appear to be influenced by the fissure were defined as non-PFN-(13). -During the evaluation, the radiologists were blinded with regards to outcome of the nodules (either based on histology, or stability in nodule size during two-year follow-up). In case of disagreement, a third radiologist (13 years of experience) arbitrated.

Statistical analysis

Normally distributed variables are described as mean and standard deviation. Otherwise, the median and interquartile range are presented. Mann-Whitney U test was used to analyze continuous, non-parametric independent data. Chi-Square test was used for the analysis of categorical data. Statistical significance was considered for $p < 0.05$ and all tests were 2-tailed. For the statistical analysis, SPSS version 25 was used.

132 **RESULTS (max 350 words)**

133 In the three NELSON incidence screening rounds, 1,484 new solid nodules were detected in
134 949 participants. Of these, 107 (7%) nodules in 104 participants were registered as fissure-
135 attached by the NELSON radiologists, and these were selected for re-evaluation. Because CT
136 images from four participants were not retrievable, and six nodules were rated as not fissure-
137 attached in the re-evaluation, the final number of re-evaluated fissure-attached nodules was
138 97, from 95 participants (Figure 1).

139



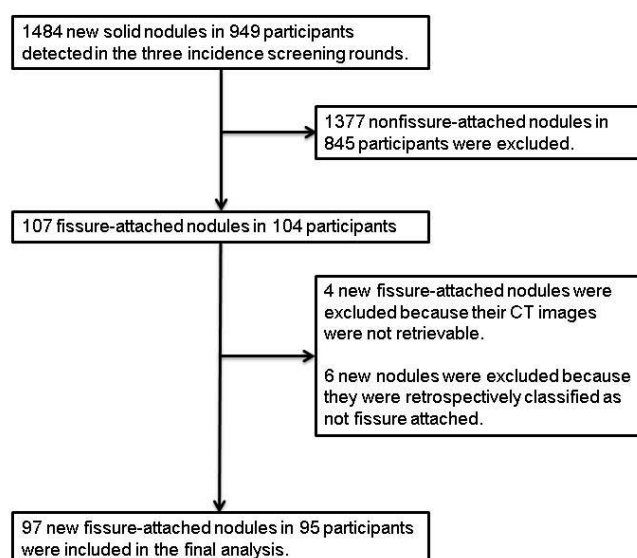

140

141 **Figure 1.** Flowchart of new fissure-attached nodules in the NELSON trial

142

143 Median age of the participants with new fissure-attached nodules was 58 years (IQR, 63-55)
144 and 67 (71%) were male. Overall, 55 (58%) participants were current smoker with a median
145 of 38 pack-years (IQR: 49-28). Of the new fissure-attached nodules, 32 (33%) were detected

in the second screening round, 44 (45%) were detected in the third screening round and 21 (22%) nodules were detected in the final screening round. No significant difference was found in age ($p = 0.45$), gender ($p = 0.08$), and pack years ($p = 0.44$) between the study cohort and the larger study population of screenees with new solid lung nodules at incidence screening rounds (949 participants).

Formatted: Font: (Default) Times New Roman

Table 1. Size, location, and appearance of fissure-attached nodules

	PFNs (all benign)	Benign non-PFNs	Malignant non-PFNs	P value ^a
Total (n)	58 (60%)	29 (30%)	10 (10%)	
Nodule size ^b				
Volume (IQR)	19 mm ³ (14)	51 mm ³ (250)	108 mm ³ (1128)	< 0.03
Mean diameter (IQR)	4 mm (1)	5 mm (5)	6 mm (9)	< 0.01
Location (n)				
Right oblique	16 (28%)	11 (38%)	5 (50%)	0.423
Horizontal	13 (22%)	6 (21%)	1 (10%)	
Left oblique	26 (45%)	10 (34%)	3 (30%)	
Accessory	3 (5%)	2 (7%)	1 (10%)	
Appearance (n)				
Lentiform	12 (21%)	0	0	< 0.01
Triangular	30 (52%)	0	0	
Other	16 (27%)	29 (100%)	10 (100%)	

n, number of nodules; IQR, interquartile range; PFN, perifissural nodule (including both typical and atypical perifissural nodules).

^a Comparison between PFNs and Malignant non-PFNs

^b Missing values were excluded from the analysis

In the 97 fissure-attached nodules that were re-evaluated, 42 (43%) were typical PFNs and 16 (17%) were atypical PFNs. Thirty-nine (40%) nodules were classified as non-PFN. Among

the non-PFNs, 10 (10%) were malignant (Table 1). Malignant non-PFNs were significantly larger than PFNs and benign non-PFNs ($p < 0.03$), while location did not differ ($p = 0.423$). In contrast to malignant and benign non-PFNs, PFNs were lentiform or triangular in appearance. There was no malignant nodule classified as PFN (Figure 2).

Of the 10 malignant fissure-attached nodules, seven were located in the right lung. Four malignant nodules were located in the upper lobe, one in the middle lobe, and five were located in the lower lobe. The median volume was 108 mm^3 (IQR, 1183-55; range, 37-2793) and median diameter was 6 mm (IQR, 14-5; range, 5-20). Two of the malignant nodules were large cell carcinomas, four were adenocarcinomas and one was small cell carcinoma, the malignancy of the other three nodules did not have histological diagnosis, but were regarded malignant based on their suspicious appearance, fast growth and positive PET-CT.

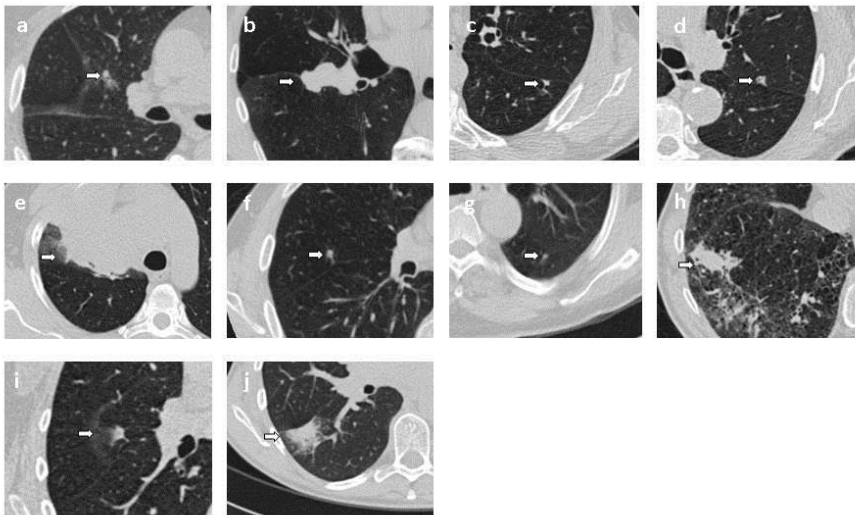

Figure 2. Transverse images of new malignant fissure-attached nodules. Nodule (a) and (g) were large cell carcinomas. Nodule (d), (f), (i), and (j) were adenocarcinomas. Nodule (e) was

177 a small cell carcinoma. (b), (c), and (h) were treated as lung cancers (without histological
178 diagnosis) with stereotactic radiotherapy because of suspicious appearance, fast growth and
179 positive PET-CT.

180
181 **DISCUSSION (max 450 words)**

182 To the best of our knowledge, this is the first study focusing on new perifissural nodules
183 detected in CT lung cancer screening. A total of 97 new solid fissure-attached nodules were
184 identified, 6.5% of all incident screen-detected lung nodules. Sixty percent of all new fissure-
185 attached nodules met the criteria of PFN. None of the malignant nodules were classified as
186 PFN. This suggests that PFNs, even in the case of newly developed nodules, are benign
187 findings.

188
189 The prevalence of PFN nodules from the total number of new solid nodules in the NELSON
190 study was 4% (58/1484). This percentage is considerably lower compared to the previously
191 reported prevalence of baseline PFNs detected in a lung cancer screening setting. De Hoop et
192 al. reported that 20% of all baseline nodules were typical PFNs and 3% were atypical, Ahn et
193 al. reported that 28% of non-calcified nodules (NCN) were PFNs (5), and more recently Mets
194 et al. reported that outside a lung cancer screening setting, PFNs represent 21% of the non-
195 calcified nodules (7). All these studies showed a 0% risk of malignancy in PFNs. Since PFNs
196 are likely to be intrapulmonary lymph nodes, they may appear less frequently as new nodule
197 in incidence screening rounds than in the baseline round.

198
199 Although in our study none of the nodules classified as PFNs turned out to be lung cancer,
200 Scheurder et al. have reported that 0.9% of nodules (five of 533) classified as typical PFNs
201 were lung cancers. Moreover, 4.8% of atypical PFNs (16 of 332) were lung cancers (14). The
202 difference with our result may be explained by the fact that their dataset from the NLST was

203 enriched with malignant nodules (70 cancers and 246 benign nodules) therefore the true
204 misclassification rate could be far lower than the reported values. Moreover, the difference in
205 the study designs, as they did not limit their study to only fissure attached nodules, could have
206 further contributed to the misclassification of malignant nodules as PFN. Finally, in the
207 NELSON study, the first MDCT systems with isotropic volume reconstruction were used,
208 which could also explain the superior display of nodule morphology and location.

209
210 A limitation of our study is the relatively small number of new fissure-attached nodules
211 detected, although our study represents one of the largest lung cancer screening trials
212 worldwide. Furthermore, although all malignant new nodules have been re-evaluated, a small
213 number of benign perifissural nodules could not be re-classified into typical, atypical or non-
214 PFN since the CT scans were not retrievable.

215
216 In conclusion, in the NELSON study, none of the lung cancers originating from a new nodule
217 was classified as a typical or atypical PFN. Our results suggest that also in the case of a new
218 PFN, it is highly unlikely that it will be diagnosed as lung cancer. This implies that short-term
219 follow-up for these nodules might be superfluous.

220

221

222 **Acknowledgements**

223 The NELSON study is funded by the Dutch Organisation for Health Research and
224 Development (ZonMw); Dutch Cancer Society Koningin Wilhemina Fonds (KWF); Stichting
225 Centraal Fonds Reserves van Voormalig Vrijwillige Ziekenfondsverzekeringen (RvvZ);
226 Siemens Germany; Rotterdam Oncologic Thoracic Steering committee (ROTS);
227 G.Ph.Verhagen Trust, Flemish League Against Cancer, Foundation Against Cancer, and the

Erasmus Trust Fund. The funders had no role in study design, data collection and analysis,
decision to publish, or preparation of the manuscript.

230

231 References

232

- 233 1. National Lung Screening Trial Research Team, Aberle DR, Adams AM, Berg CD, Black
234 WC, Clapp JD, et al. Reduced lung-cancer mortality with low-dose computed
235 tomographic screening. *N Engl J Med*. 2011 Aug 4;365(5):395–409.
- 236 2. Horeweg N, van Rosmalen J, Heuvelmans MA, van der Aalst CM, Vliegenthart R,
237 Scholten ET, et al. Lung cancer probability in patients with CT-detected pulmonary
238 nodules: a prespecified analysis of data from the NELSON trial of low-dose CT
239 screening. *Lancet Oncol*. 2014 Nov;15(12):1332–41.
- 240 3. Zhao YR, Xie X, de Koning HJ, Mali WP, Vliegenthart R, Oudkerk M. NELSON lung
241 cancer screening study. *Cancer Imaging*. 2011 Oct 3;11(1A):S79–84.
- 242 4. Walter JE, Heuvelmans MA, Jong PA de, Vliegenthart R, Ooijen PMA van, Peters RB,
243 et al. Occurrence and lung cancer probability of new solid nodules at incidence
244 screening with low-dose CT: analysis of data from the randomised, controlled NELSON
245 trial. *The Lancet Oncology*. 2016 Jul 1;17(7):907–16.
- 246 5. Ahn MI, Gleeson TG, Chan IH, McWilliams AM, MacDonald SL, Lam S, et al.
247 Perifissural Nodules Seen at CT Screening for Lung Cancer. *Radiology*. 2010 Feb
248 8;254(3):949–56.
- 249 6. de Hoop B, van Ginneken B, Gietema H, Prokop M. Pulmonary Perifissural Nodules on
250 CT Scans: Rapid Growth Is Not a Predictor of Malignancy. *Radiology*. 2012 Nov
251 1;265(2):611–6.
- 252 7. Mets OM, Chung K, Scholten ETh, Veldhuis WB, Prokop M, van Ginneken B, et al.
253 Incidental perifissural nodules on routine chest computed tomography: lung cancer or
254 not? *Eur Radiol*. 2018 Mar 1;28(3):1095–101.
- 255 8. Ishikawa H, Koizumi N, Morita T, Tsuchida M, Umezu H, Sasai K. Ultrasmall
256 Intrapulmonary Lymph Node: Usual High-resolution Computed Tomographic Findings
257 With Histopathologic Correlation. *Journal of Computer Assisted Tomography*. 2007
258 May 1;31(3):409–13.
- 259 9. Honma K, Nelson G, Murray J. Intrapulmonary lymph nodes in South African miners—
260 an autopsy survey. *American Journal of Industrial Medicine*. 2007 Apr 1;50(4):261–4.
- 261 10. Wang C-W, Teng Y-H, Huang C-C, Wu Y-C, Chao Y-K, Wu C-T. Intrapulmonary
262 lymph nodes: computed tomography findings with histopathologic correlations. *Clinical*
263 *Imaging*. 2013 May 1;37(3):487–92.

- 264 11. van Klaveren RJ, Oudkerk M, Prokop M, Scholten ET, Nackaerts K, Vernhout R, et al.
265 Management of Lung Nodules Detected by Volume CT Scanning. *New England Journal*
266 *of Medicine*. 2009 Dec 3;361(23):2221–9.
- 267 12. Iersel CA van, Koning HJ de, Draisma G, Mali WPTM, Scholten ET, Nackaerts K, et al.
268 Risk-based selection from the general population in a screening trial: Selection criteria,
269 recruitment and power for the Dutch-Belgian randomised lung cancer multi-slice CT
270 screening trial (NELSON). *International Journal of Cancer*. 2007;120(4):868–74.
- 271 13. de Hoop B, van Ginneken B, Gietema H, Prokop M. Pulmonary Perifissural Nodules on
272 CT Scans: Rapid Growth Is Not a Predictor of Malignancy. *Radiology*. 2012 Nov
273 1;265(2):611–6.
- 274 14. Schreuder A, van Ginneken B, Scholten ET, Jacobs C, Prokop M, Sverzellati N, et al.
275 Classification of CT Pulmonary Opacities as Perifissural Nodules: Reader Variability.
276 *Radiology*. 2018 Jul 3;288(3):867–75.

277