

University of Groningen

Safety and efficacy of transarterial embolization of hepatocellular adenomas

Dutch Benign Liver Tumour Grp; van Rosmaleni, B.; Klompenhouwer, A. J.; de Graeff, J. Jaap; Haring, M. P. D.; de Meijer, V. E.; Rifai, L.; Dokmak, S.; Rawashdeh, A.; Abu Hilal, M.

Published in:
British Journal of Surgery

DOI:
[10.1002/bjs.11213](https://doi.org/10.1002/bjs.11213)

IMPORTANT NOTE: You are advised to consult the publisher's version (publisher's PDF) if you wish to cite from it. Please check the document version below.

Document Version
Publisher's PDF, also known as Version of record

Publication date:
2019

[Link to publication in University of Groningen/UMCG research database](#)

Citation for published version (APA):

Dutch Benign Liver Tumour Grp, van Rosmaleni, B., Klompenhouwer, A. J., de Graeff, J. J., Haring, M. P. D., de Meijer, V. E., Rifai, L., Dokmak, S., Rawashdeh, A., Abu Hilal, M., de Jong, M. C., Dejong, C. H. C., Doukas, M., de Man, R. A., IJzermans, J. N. M., van Delden, O. M., Verheij, J., & van Gulik, T. M. (2019). Safety and efficacy of transarterial embolization of hepatocellular adenomas. *British Journal of Surgery*. <https://doi.org/10.1002/bjs.11213>

Copyright

Other than for strictly personal use, it is not permitted to download or to forward/distribute the text or part of it without the consent of the author(s) and/or copyright holder(s), unless the work is under an open content license (like Creative Commons).

The publication may also be distributed here under the terms of Article 25fa of the Dutch Copyright Act, indicated by the "Taverne" license. More information can be found on the University of Groningen website: <https://www.rug.nl/library/open-access/self-archiving-pure/taverne-amendment>.

Take-down policy

If you believe that this document breaches copyright please contact us providing details, and we will remove access to the work immediately and investigate your claim.

Downloaded from the University of Groningen/UMCG research database (Pure): <http://www.rug.nl/research/portal>. For technical reasons the number of authors shown on this cover page is limited to 10 maximum.



EUROPEAN COLORECTAL CONGRESS

Spotlight on the colon

1 – 5 December 2019, St.Gallen, Switzerland

Sunday, 1 Dec. 2019

MASTERCLASS

09.00
When the appendix plays nasty: intraoperative surprises, immediate solutions, and long-term treatment options
Justin Davies, Cambridge, UK

09.40
All the secrets of the pelvic floor - common disorders and proven solutions
Julie Cornish, Cardiff, UK

10.20
taTME in 2020 – when the dust settles: current and innovative indications, implementation, and practical advices
Roel Hompes, Amsterdam, NL

11.30
Complete mesocolic excision: indications, surgical approaches, and pitfalls
Paris Tekkis, London, UK

12.10
The views of an Editor and the wisdom of an Expert: contemporary publications with the potential to change and improve practice
Neil Mortensen, Oxford, UK

14.00
To ostomize or not and when? The value and downside of a diverting stoma versus virtual ileostomy versus no stoma
Gabriela Möselein, Wuppertal, DE

14.40
Extended lymph node dissection: indications, surgical anatomy, and technical approaches
Peter Sagar, Leeds, UK

15.20
Is the longer the new better - how to safely extend the interval after neoadjuvant chemoradiotherapy prior to surgery for rectal cancer
Ronan O'Connell, Dublin, IE

16.30
The colorectal anastomosis: time-proven wisdom, innovative configurations, and salvage techniques
André d'Hoore, Leuven BE

17.10
All you need to know about stomas but never dared to ask
Willem Bemelman, Amsterdam, NL

17.50
The EBSQ Coloproctology Examination
Michel Adamina, Winterthur, CH

18.00
Wrap-up
Michel Adamina, Winterthur, CH

Monday, 2 Dec. 2019

SCIENTIFIC PROGRAMME

09.45
Opening and welcome
Jochen Lange, St.Gallen, CH

10.00
Pathophysiology and non-operative management of symptomatic uncomplicated diverticular disease
Robin Spiller, Nottingham, UK

10.30
Surgery of acute diverticulitis – evidence, eminence and real life
Willem Bemelman, Amsterdam, NL

11.00
Management of atypical diverticulitis
Dieter Hahnloser, Lausanne, CH

11.30
Hartmann reversal: open, laparoscopic or transanal?
Roel Hompes, Amsterdam, NL

13.30
The surgeon personality – influence on decision making, risk-taking and outcomes
Desmond Winter, Dublin, IE

14.00
SATELLITE SYMPOSIUM
Medtronic

15.00
Clinical applications of image-guided cancer surgery
Cornelis van de Velde, Leiden, NL

16.00
Volvulus of the colon – a treatment algorithm
Peter Sagar, Leeds, UK

16.30
Hereditary colorectal cancer syndromes: tailored surgical treatment
Gabriela Möselein, Wuppertal, DE

17.00
Lars Pahlman and Herand Abcarian (2015)
Herand Abcarian, Chicago, US



17.20
Lars Pahlman Lecture
Steven Wexner, Weston, US

Tuesday, 3 Dec. 2019

09.00
Robotic-assisted versus conventional laparoscopic surgery for rectal cancer
Amjad Parvaiz, Poole, UK

09.30
Robotic multivisceral resection
Paris Tekkis, London, UK

10.00
SATELLITE SYMPOSIUM
Karl Storz

11.30
Neoadjuvant chemotherapy for advanced colon cancer: clinical and pathological Results
Dion Morton, Birmingham, UK
Philip Quirke, Leeds, UK

12.30
Cyto-reductive surgery and hyperthermic intraoperative chemotherapy for intestinal and ovarian cancers: lessons learned from 2 decades of clinical trials
Vic Verwaal, Aarhus, DK

14.30
Mechanical bowel obstruction: rush to the OR or stent and dine
Neil Mortensen, Oxford, UK

15.00
Controversies in IBD surgery
André d'Hoore, Leuven, BE

16.00
How to deal with IBD and dysplasia
Janindra Warusavitarne, London, UK

16.30
Perianal Crohn – avoiding delay and best surgical practice
Justin Davies, Cambridge, UK

17.00
Perianal Crohn – stem cells therapy and current medical approach
Gerhard Rogler, Zürich, CH

Wednesday, 4 Dec. 2019

09.00
Is anastomotic leak an infectious disease
Ronan O'Connell, Dublin, IE

09.30
Is it time to invest in robotic surgery?
Antonino Spinelli, Milan, IT

10.00
SATELLITE SYMPOSIUM
Intuitive

11.00
New developments in robotic systems
Alberto Arezzo, Torino, IT

12.00
Posterior component separation for abdominal wall reconstruction: evolution from open to minimal invasive using the robotic platform
Filip Muysoms, Gent, BE

14.00
Coloproctology 4.0 – the networked surgeon
Richard Brady, Newcastle upon Tyne, UK

14.30
SATELLITE SYMPOSIUM
Olympus

15.30
The elderly colorectal patient – functional outcomes and patient reported outcomes
Isacco Montroni, Faenza, IT

16.30
The microbiome and colorectal cancer
Philip Quirke, Leeds, UK

17.00
Surgical management of rectal endometriosis
Eric Rullier, Bordeaux, FR



17.30
EAES Presidential Lecture 3D printing for the general surgeon
Andrea Pietrabissa, Pavia, IT

Thursday, 5 Dec. 2019

09.00
Management of locoregionally advanced colon cancer
Torbjörn Holm, Stockholm, SE

09.30
ROUNDTABLE
Herand Abcarian, Chicago, US
Bill Heald, Basingstoke, UK

10.30
Artificial intelligence in colorectal surgery
Michele Diana, Strasbourg, FR

11.30
The mesentery in colonic diseases
Calvin Coffey, Luimneach, IE

12.00
Technical pearls and typical mistakes in minimal invasive colectomy
Antonio Lacy, Barcelona, ES

12.30
Choosing the right anastomotic technique in colon surgery
Roberto Persiani, Rom, IT

13.00
Precision surgery: past, present and future
Brendan Moran, Basingstoke, UK




13.30
Poster award
Michel Adamina, Winterthur, CH

Information & Registration

www.colorectalsurgery.eu

The publication of this advertisement does not constitute endorsement by the society, publisher, or Editors, and is unrelated to the content that follows

Safety and efficacy of transarterial embolization of hepatocellular adenomas

B. V. van Rosmalen¹ , A. J. Klompenhouwer⁴ , J. Jaap de Graeff¹, M. P. D. Haring⁷ , V. E. de Meijer⁷, L. Rifai¹⁰, S. Dokmak¹⁰, A. Rawashdeh¹¹, M. Abu Hilal¹¹, M. C. de Jong⁸, C. H. C. Dejong^{9,12}, M. Doukas⁵, R. A. de Man⁶, J. N. M. IJzermans⁴, O. M. van Delden², J. Verheij³, T. M. van Gulik¹ and on behalf of the Dutch Benign Liver Tumour Group

Departments of ¹Surgery, ²Interventional Radiology and ³Pathology, Amsterdam University Medical Centres, location AMC, Amsterdam, Departments of ⁴Surgery, ⁵Pathology and ⁶Gastroenterology and Hepatology, Erasmus MC University Medical Centre, Rotterdam, ⁷Division of Hepatopancreatobiliary Surgery and Liver Transplantation, University Medical Centre Groningen, University of Groningen, and ⁸Division of Hepatopancreatobiliary Surgery, and ⁹Department of Surgery and School of Nutrition and Translational Research in Metabolism, Maastricht University Medical Centre, Maastricht, the Netherlands, ¹⁰Division of Hepatopancreatobiliary Surgery, Beaujon Hospital, University of Paris, Clichy, France, ¹¹Division of Hepatopancreatobiliary Surgery, Southampton General Hospital, Southampton, UK, and ¹²Department of Surgery, Universitätsklinikum Aachen, Aachen, Germany

Correspondence to: Ms B. V. van Rosmalen, Department of Surgery, IWO A-1 132, Amsterdam University Medical Centres, location AMC, Meibergdreef 9, 1100 DD Amsterdam, The Netherlands (e-mail: b.v.vanrosmalen@amc.uva.nl)

Background: Hepatocellular adenoma (HCA) larger than 5 cm in diameter has an increased risk of haemorrhage and malignant transformation, and is considered an indication for resection. As an alternative to resection, transarterial embolization (TAE) may play a role in prevention of complications of HCA, but its safety and efficacy are largely unknown. The aim of this study was to assess outcomes and postembolization effects of selective TAE in the management of HCA.

Methods: This retrospective, multicentre cohort study included patients aged at least 18 years, diagnosed with HCA and treated with TAE. Patient characteristics, 30-day complications, tumour size before and after TAE, symptoms before and after TAE, and need for secondary interventions were analysed.

Results: Overall, 59 patients with a median age of 33.5 years were included from six centres; 57 of the 59 patients were women. Median tumour size at time of TAE was 76 mm. Six of 59 patients (10 per cent) had a major complication (cyst formation or sepsis), which could be resolved with minimal therapy, but prolonged hospital stay. Thirty-four patients (58 per cent) were symptomatic at presentation. There were no significant differences in symptoms before TAE and symptoms evaluated in the short term (within 3 months) after TAE ($P = 0.134$). First follow-up imaging was performed a median of 5.5 months after TAE and showed a reduction in size to a median of 48 mm ($P < 0.001$).

Conclusion: TAE is safe, can lead to adequate size reduction of HCA and, offers an alternative to resection in selected patients.

Paper accepted 25 March 2019

Published online in Wiley Online Library (www.bjs.co.uk). DOI: 10.1002/bjs.11213

Introduction

Hepatocellular adenoma (HCA) is an uncommon benign tumour of the liver that mostly occurs in middle-aged women^{1,2}. Over the past few decades, its rising incidence has been associated with the widespread use of oral contraceptives and the obesity pandemic^{1–6}. Other less common aetiologies include use of anabolic androgens, a history of maturity-onset diabetes of the young and glycogen storage disease^{7–11}.

HCA is a hypervascular lesion with an exclusively arterial blood supply, resulting in increased intratumoral pressure,

rendering these tumours susceptible to life-threatening bleeding^{3,5,12}. The reported risk of spontaneous bleeding ranges from 20 to 40 per cent^{13–15}. The risk of bleeding is increased in larger-diameter tumours, in tumours showing exophytic growth, and an increased risk has also been reported in the sonic hedgehog (sh-HCA) and inflammatory (I-HCA) subtypes^{16–24}. Malignant transformation into hepatocellular carcinoma (HCC) has been documented in 4.3 per cent of patients with HCA²⁵. An established risk factor for malignant transformation is an HCA diameter larger than 5 cm^{12,18,26}. Another important

risk factor for malignant transformation is a β -catenin (exon 3) mutation^{27–29}. MRI, as a non-invasive technique, has become a useful diagnostic tool in identifying HCA subtypes^{30,31}.

Patients with HCA may experience complaints such as nausea, pain and tiredness. Although correlation of these symptoms with the presence of HCA remains difficult, they may severely influence patients' quality of life³². Persistence of these complaints, even when the tumour diameter does not exceed 5 cm, may be an indication for resection in selected patients to achieve symptom relief^{12,16,19,21,33}. To date, elective resection remains the standard treatment for patients with HCA larger than 5 cm, to prevent potential bleeding and malignant transformation^{18,20,21,23}. However, elective liver resection for non-ruptured benign tumours is associated with a reported major morbidity rate of up to 7.2 per cent³⁴. Transarterial embolization (TAE) offers an attractive minimally invasive alternative treatment for non-bleeding HCA^{35–37}. As the majority of patients with HCA are young, otherwise healthy women, cosmetic outcomes can be considered important. TAE could be used in an elective setting to avoid unnecessary resection, in an open or laparoscopic approach.

Conceptually, tumour regression with a potential reduction in the risk of bleeding supports the use of TAE as an elective treatment for HCAs with a diameter of at least 5 cm. The aim of this study was to assess the safety and efficacy of TAE in the management of HCAs, and to describe its postembolization effects in a multicentre retrospective cohort study.

Methods

Approval was obtained from the medical ethics committee of each participating centre. The medical ethics committee declared this a non-WMO study, which is the Dutch term for a study that does not directly involve human subjects through intervention and thus was exempt from formal ethics approval.

Study design and inclusion

This international retrospective multicentre cohort study included patients diagnosed with HCA who underwent TAE between 2001 and 2018 in a collaboration of four centres participating in the Dutch Benign Liver Tumour Group (DBLTG). In addition, international data were accrued from Beaujon Hospital in Paris (France) and Southampton General Hospital (UK). All participating centres collected data from patients' (electronic) records and charts. All data were processed and stored anonymously. Patients were excluded if essential data on the

TAE procedure or outcomes were lacking. The STROBE guidelines³⁸ were adhered to in this study. Details of data storage and ethical approval are available in the study protocol (*Appendix S1*, supporting information).

Definitions and outcomes

Data on the following patient characteristics were collected: age, sex, BMI, oral contraceptive or steroid use, co-morbidities associated with HCA, hepatitis B and C viral status, presence of solitary or multiple tumours, and the liver segments involved. In addition, information on the type of imaging used for diagnosis was documented (contrast-enhanced (CE) MRI, MRI without contrast, CE-CT, CT without contrast, and regular ultrasound examination). Data on subtype of HCA based on imaging, subtype based on assessment of biopsy or resection specimen, and molecular subtype based on molecular diagnostics were collected. Subtypes were noted as a baseline characteristic, but not used in subgroup analyses owing to the limited number of patients available for this study. When no material for pathology was present, HCA subtype was determined based on CE-MRI. Subtypes were classified as steatotic (H-HCA), inflammatory (I-HCA), β -catenin-activated (β -HCA), and combined inflammatory and β -catenin-activated HCA (β -IHCA)^{39,40}; sh-HCA could not be identified because molecular diagnostics for this subtype had not yet been implemented at time of diagnosis of most patients. Unclassified adenomas were adenomas for which no subtype could be determined. Data on the presence of bleeding (clinical, subclinical, bleeding after biopsy), indication for TAE (elective because of size, elective because of symptoms, elective because of (impending) bleeding, acute because of bleeding or poor surgical candidate) and management (TAE, surgery after TAE, radiofrequency ablation (RFA) and TAE combined, TAE and RFA combined followed by surgery) were collected. The type of embolization agent used was also recorded.

Primary outcomes

The primary outcome measures were safety, defined as procedure-related morbidity consisting of postembolization syndrome (right upper quadrant pain, fever, nausea/vomiting)⁴¹, decrease in renal function⁴², sepsis (life-threatening organ dysfunction caused by a dysregulated host response to infection)⁴³, and adverse events (abscess formation, bleeding, malignant transformation). Complications were graded according to the Society of Interventional Radiology Classification System for Complications by Outcome (SIR)⁴⁴. Minor complications were

classified as: A, no therapy, no consequence; and B, nominal therapy, no consequence, including overnight admission for observation only. Major complications were classified as: C, requiring therapy, minor hospital admission (less than 48 h); D, requiring major therapy, unplanned increase in level of care, prolonged hospital stay (48 h or more); E, permanent adverse sequelae; and F, death. Duration of hospital stay was also recorded.

Secondary outcomes

The secondary outcomes related to efficacy: the short-term effects of TAE on symptoms and size of both bleeding and non-bleeding HCAs. To this end, data on symptoms before and within 3 months after TAE were obtained. In addition, any decrease in tumour size was registered; tumour size was defined as the diameter of the largest tumour present. Tumour size was measured at diagnostic imaging, last imaging before TAE, first follow-up after TAE and last follow-up. Tumour growth or regression was assessed using the Response Evaluation Criteria in Solid Tumours (RECIST)⁴⁵. Large (intra)tumoral haematomas were not included in total tumour size. If adenomatous tissue was not visible in the HCA because of haematoma, the patient was not included in this study. The overall success rate was based on how often surgery was prevented by TAE. The following data were recorded for patients who subsequently underwent surgery: indication for surgery, symptoms before and after surgery, type of surgery, perioperative and postoperative complications, duration of hospital stay and the occurrence of incisional hernias. All outcomes were analysed in two categories: for bleeding (confirmed on imaging, being the indication for TAE) and non-bleeding HCAs.

Statistical analysis

Outcomes were reported for the complete cohort, and stratified according to whether the tumour was bleeding. Categorical data are presented as proportions; continuous data are reported as mean(s.d.) if normally distributed, and as median (i.q.r.) if not. Normality was assessed using both Kolmogorov–Smirnov and Shapiro–Wilk tests for normality. Values for asymmetry and kurtosis of between -2 and $+2$ were considered acceptable as proof of normal univariable distribution⁴⁶. The Wilcoxon signed-rank test was used for analysis of data without a normal distribution (tumour size), and McNemar's test for paired nominal data (symptoms before and after surgery). Two-tailed $P < 0.050$ was considered statistically significant. SPSS® for Windows® version 24.0 (IBM, Armonk, New York, USA) was used.

Results

Overall, 60 patients were identified, of whom 59 met the inclusion criteria (Table 1). Twenty-three patients underwent TAE to treat a bleeding HCA, and 36 had elective TAE for a non-bleeding HCA. One patient was excluded because portal vein embolization was reported and not TAE. Overall, median age was 33.5 years and 57 of 59 patients (97 per cent) were women. Median tumour size at the time of diagnosis was 84 mm, 85 mm for bleeding HCAs and 83 mm for non-bleeding HCAs. Median tumour size measured just before TAE was 76 mm overall, 82 mm for bleeding HCAs and 70 mm for non-bleeding lesions (Fig. 1); these measurements were made 5.7 months after diagnosis, and were not significantly different from those obtained at the time of diagnosis. The most frequently used embolization agent was polyvinyl alcohol in the bleeding group (9 of 23), whereas microspheres were most commonly used in the non-bleeding group (14 of 36).

Safety of transarterial embolization

Seven of 59 patients (12 per cent) had complications, of whom six (10 per cent) had an SIR D complication (Table S1, supporting information). Of these, two patients developed an intrahepatic cyst, which required drainage because of infection. Two other patients developed sepsis, which was treated successfully with supportive care including antibiotics. One patient died 3 months after TAE; this patient underwent emergency TAE for a bleeding HCA because of haemorrhagic shock. After TAE, the patient was transferred to the ICU of another hospital, but subsequently developed aspiration pneumonia and died. Further details of this patient were not available owing to anonymous data collection and lack of consent to obtain individual data from the other hospital. During follow-up after TAE, no patient experienced clinically overt bleeding or rebleeding of a treated HCA. Postembolization syndrome (right upper quadrant pain, fever, nausea/vomiting) was observed in one patient, which resolved without intervention. No clinically relevant disturbances of liver function tests were reported. Short-term pain occurred after TAE in ten patients (17 per cent).

Symptoms before and after transarterial embolization

There were no significant differences in the overall incidence of symptoms before TAE compared with short-term evaluation within 3 months of TAE (58 versus 37 per cent; $P = 0.134$). Nor were any significant differences noted before and after TAE in the bleeding and non-bleeding

Table 1 Baseline characteristics in patients with bleeding and non-bleeding hepatocellular adenomas

	Overall (n = 59)	Bleeding (n = 23)	Non-bleeding (n = 36)
Age (years)*	33.5 (26.1–41.2)	34.4 (25.0–42.7)	32.7 (26.7–39.9)
BMI (kg/m²)*	29.8 (25.3–37.9)	30.1 (26.3–32.0)	28.7 (24.3–39.5)
Tumour size at diagnosis (mm)*	84 (59–100)	85 (58–100)	83 (57–106)
Sex ratio (F : M)	57 : 2	23 : 0	34 : 2
Oral contraceptive			
Stopped at time of diagnosis	43 (73)	18 (78)	25 (69)
Stopped before diagnosis	10 (17)	4 (17)	6 (17)
Unknown	4 (7)	1 (4)	3 (8)
Anabolic steroids	1 (2)	0 (0)	1 (3)
Never used	1 (2)	0 (0)	1 (3)
Co-morbidities			
Diabetes mellitus type I	3 (5)	2 (9)	1 (3)
Diabetes mellitus type II	2 (3)	1 (4)	1 (3)
MODY 3	1 (2)	0 (0)	1 (3)
Glycogen storage disease	1 (2)	0 (0)	1 (3)
Insulin resistance and PCOS	1 (2)	0 (0)	1 (3)
None	51 (86)	20 (87)	31 (86)
Viral status			
Hepatitis B-positive†	2 (3)	1 (4)	1 (3)
Hepatitis C-positive	0 (0)	0 (0)	0 (0)
Tumour pattern			
Solitary	24 (41)	8 (35)	16 (44)
Multiple	35 (59)	15 (65)	20 (56)
Tumour location			
Both	30 (51)	14 (61)	16 (44)
Right	19 (32)	6 (26)	13 (36)
Left	9 (15)	2 (9)	7 (19)
Unknown	1 (2)	1 (4)	0 (0)
Imaging			
CE-MRI	50 (85)	18 (78)	32 (89)
CE-CT	4 (7)	3 (13)	1 (3)
Ultrasound imaging and CE-CT	4 (7)	1 (4)	3 (8)
Ultrasound imaging	1 (2)	1 (4)	0 (0)
Molecular subtype‡			
HCA – subtype not specified	33 (56)	18 (78)	15 (42)
I-HCA	15 (25)	4 (17)	11 (31)
H-HCA	5 (8)	0 (0)	5 (14)
β-IHCA	3 (5)	0 (0)	3 (8)
U-HCA	1 (2)	1 (4)	0 (0)
Uncertain diagnosis	1 (2)	0 (0)	1 (3)
I-HCA + HCC	1 (2)	0 (0)	1 (3)
Bleeding			
No bleeding	28 (47)	0 (0)	28 (78)
Clinical bleeding	20 (34)	20 (87)	0 (0)
Subclinical bleeding	6 (10)	1 (4)	5 (14)
Bleeding after biopsy	5 (8)	2 (9)	3 (8)
Indication for TAE§			
Size, elective	31 (53)	0 (0)	31 (86)
Haemorrhage, acute	19 (32)	19 (83)	0 (0)
Haemorrhage, elective	4 (7)	4 (17)	0 (0)

Table 1 continued

	Overall (n = 59)	Bleeding (n = 23)	Non-bleeding (n = 36)
Symptoms	4 (7)	0 (0)	4 (11)
Poor surgical candidate	1 (2)	0 (0)	1 (3)
Management			
TAE	36 (61)	14 (61)	22 (61)
TAE then surgery	19 (32)	6 (26)	13 (36)
TAE and RFA	3 (5)	2 (9)	1 (3)
TAE and RFA then surgery	1 (2)	1 (4)	0 (0)
Embolic agent			
PVA	22 (37)	9 (39)	13 (36)
Microspheres	16 (27)	2 (9)	14 (39)
(Platinum) coils	6 (10)	5 (22)	1 (3)
Gelatine sponge/foam	3 (5)	2 (9)	1 (3)
Foam + PVA	3 (5)	2 (9)	1 (3)
Coils + microspheres	1 (2)	1 (4)	0 (0)
Unknown	8 (14)	2 (9)	6 (17)

Values in parentheses are percentages unless indicated otherwise; *values are median (i.q.r.). †One hepatitis B-positive patient had suspicion of hepatocellular carcinoma (HCC). ‡Based on histopathological analysis, and, if unavailable, on MRI. §Thirty-five of 36 patients in the non-bleeding group had tumours larger than 5 cm. MODY, maturity-onset diabetes of the young; PCOS, polycystic ovary syndrome; CE, contrast-enhanced; HCA, hepatocellular adenoma; I-HCA, inflammatory HCA; H-HCA, steatotic HCA; β -IHCA, combined inflammatory and β -catenin-activated inflammatory HCA; U-HCA, unclassified HCA; TAE, transarterial embolization; RFA, radiofrequency ablation; PVA, polyvinyl alcohol.

Fig. 1 Median tumour size before and after transarterial embolization



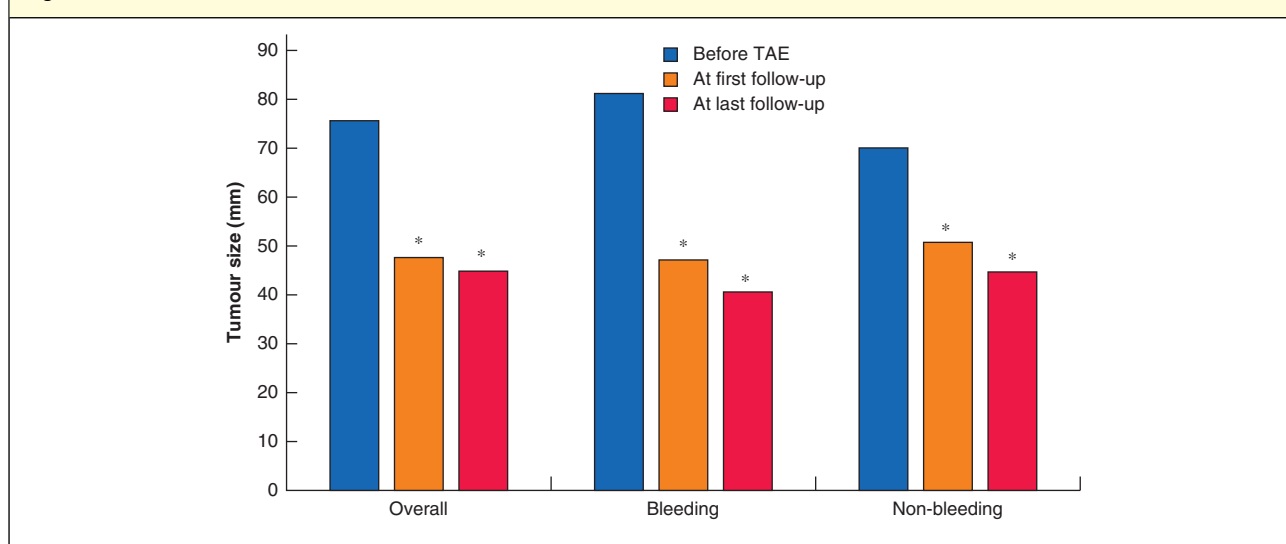

* $P < 0.001$ versus before transarterial embolization (TAE) (Wilcoxon signed-rank test).

groups (Table 2). A flow chart summarizing the relief of pre-procedural complaints and development of new complaints is shown in Fig. 2.

Outcomes of transarterial embolization and surgery

Data on TAE and surgical intervention are presented in Table 3. Most patients received only a single session of TAE

(36 of 59, 61 per cent). Median overall duration of hospital stay after TAE was 3 days; patients with a bleeding HCA had a significantly longer hospital stay than those with a non-bleeding tumour (median 12 versus 2 days; $P = 0.013$).

One-third of patients (20 of 59) required resection following initial TAE. Sixteen of these patients had received one session of TAE, whereas three patients had undergone multiple sessions; the number of TAE sessions was not reported for one patient.

Table 2 Symptoms before and after transarterial embolization

	Overall (n = 59)			Bleeding (n = 23)			Non-bleeding (n = 36)		
	Before TAE	After TAE	P*	Before TAE	After TAE	P*	Before TAE	After TAE	P*
Short-term symptoms	34 (58)	22 (37)	0.134	17 (74)	8 (35)	0.109	17 (47)	14 (39)	0.774
Pain	27 (46)	15 (25)		15 (65)	3 (13)		12 (33)	12 (33)	
None	16 (27)	24 (41)		5 (22)	9 (39)		11 (31)	15 (42)	
Multiple	5 (9)	1 (2)		1 (4)	0 (0)		4 (11)	1 (3)	
Nausea	1 (2)	2 (3)		1 (4)	2 (9)		0 (0)	0 (0)	
Tiredness	0 (0)	4 (7)		0 (0)	3 (13)		0 (0)	1 (3)	
Missing	10 (17)	13 (22)		1 (4)	6 (26)		9 (25)	7 (19)	

Values in parentheses are percentages. TAE, transarterial embolization. *McNemar's test for paired nominal data.

Fig. 2 Patients with symptoms before and after transarterial embolization

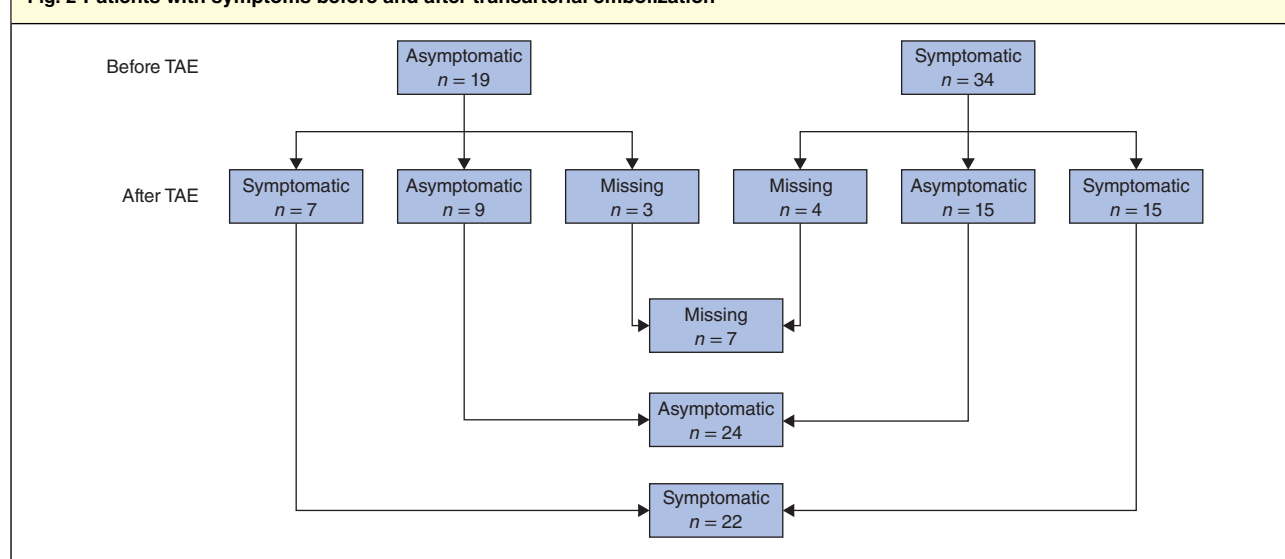

The newly developed complaints among seven patients who were asymptomatic before transarterial embolization (TAE) lasted for only a short time. In 15 patients who were symptomatic before TAE, complaints either persisted or were replaced by short-term complaints; five of these 15 patients had short-term complaints only.

Efficacy of transarterial embolization

Changes in tumour size during follow-up are reported in Fig. 1, and Fig. S1 and Table S2 (supporting information). Overall median tumour size at the time of TAE was 76 mm. First follow-up imaging a median of 5.5 months after TAE (Table S3, supporting information) showed a reduction in tumour size of 37 per cent, to a median of 48 mm ($P < 0.001$). At last follow-up imaging, a median of 27.4 months after TAE, tumour size had reduced by 41 per cent to a median of 45 mm ($P < 0.001$). Diagnosis and subtypes are summarized in Table S4 (supporting information).

In the subgroup analyses, bleeding HCAs showed similar regression, from 82 mm at the time of TAE, to 47 mm (43 per cent reduction) at first follow-up (18 patients)

($P < 0.001$), and 41 mm (50 per cent reduction) at the end of follow-up (12 patients) ($P < 0.001$). A similar pattern was observed in the subgroup of non-bleeding HCAs; median size was 70 mm at the time of TAE, decreasing to 51 mm (27 per cent reduction) at first follow-up (35 patients) ($P < 0.001$), and 45 mm (36 per cent reduction) at last follow-up (21 patients) ($P < 0.001$).

Of 36 patients (61 per cent) who had no procedure other than TAE during the study interval, 28 had a tumour of 5 cm or larger before embolization. The tumour had decreased to smaller than 5 cm in 17 of the 36 patients after 6 months, and in 27 patients by last follow-up. No significant differences were found regarding size reduction and regrowth after TAE for the different embolization agents (Table S5, supporting information).

Table 3 Outcomes of transarterial embolization and surgery

	Overall (n = 59)	Bleeding (n = 23)	Non-bleeding (n = 36)
TAE			
No. of sessions required			
1	36 (61)	13 (57)	23 (64)
2	6 (10)	2 (9)	4 (11)
3	5 (8)	2 (9)	3 (8)
4	1 (2)	0 (0)	1 (3)
Not reported	11 (19)	6 (26)	5 (14)
Duration of hospital stay (days)*	3.0 (1.0–10.5)	12.0 (4.8–18.3)	2.0 (1.0–5.0)
Surgery			
Indication for surgery			
Persisting size	9 (45)	1 (14)	8 (62)
Bleeding	4 (20)	4 (57)	0 (0)
HCC suspected	3 (15)	1 (14)	2 (15)
Growth	2 (10)	0 (0)	2 (15)
Persisting symptoms	1 (5)	0 (0)	1 (8)
Pregnancy wish	1 (5)	1 (14)	0 (0)
Type of surgery			
Open segment resection	9 (45)	4 (57)	5 (38)
Open hemihepatectomy	6 (30)	2 (29)	4 (31)
Laparoscopic hemihepatectomy	5 (25)	1 (14)	4 (31)
Perioperative complications			
None	18 (90)	6 (86)	12 (92)
Bleeding	2 (10)	1 (14)	1 (8)
Postoperative complications			
None	14 (70)	3 (43)	11 (85)
Bleeding (Clavien–Dindo I)	2 (10)	2 (29)	0 (0)
Abscess (Clavien–Dindo III)	2 (10)	2 (29)	0 (0)
Thrombosis (Clavien–Dindo II)	1 (5)	0 (0)	1 (8)
Thrombosis and sepsis (Clavien–Dindo II)	1 (5)	0 (0)	1 (8)
Duration of hospital stay (days)*	10.0 (7.5–11.0)	10.0 (10.0–41.0)	8.0 (4.0–10.0)
Incisional hernia†	2 (10)	1 (14)	1 (8)

Values in parentheses are percentages unless indicated otherwise; *values are median (i.q.r.). †All symptomatic. TAE, transarterial embolization.

Malignant transformation

Two patients had an uncertain diagnosis on histopathological assessment. The histopathology report stated that a lesion resected before TAE was an I-HCA/highly differentiated HCC in one patient. This patient had multiple tumours in both liver lobes, and underwent embolization of the remaining lesions, which could not be removed during surgery. No material was available for pathological analysis of these tumours. Although the previous pathology report suggested the presence of I-HCA/HCC, the clinical course of this patient was uneventful after TAE. The remaining lesions regressed after TAE, no metastasis developed, there were no paraneoplastic signs or raised tumour marker levels, and the patient was still alive after a follow-up of 4 years with no signs of disease. In the other patient, an uncertain diagnosis of HCA or HCC was

based on indistinctive pathological features after hemihepatectomy. This patient was a male body builder and anabolic steroid user, who received TAE for treatment of an HCA in the other liver lobe. Two other patients with biopsy-proven β -HCA underwent TAE and showed no signs of malignant transformation or regrowth during follow-up, after 40 and 39 months respectively.

Discussion

This study has shown that TAE for large HCA is relatively safe and potentially effective in decreasing tumour size, as tumours decreased to approximately half their size after treatment. This decrease was also clinically relevant, as the tumour was smaller than 5 cm in diameter after embolization in the majority of patients, so did not require resection. The results warrant a prospective study

to compare outcomes of TAE with those of (minimally invasive) surgery in the management of HCA.

A systematic review⁴² comprising 151 patients (95 with non-bleeding tumours) who underwent TAE for the treatment of HCA identified no deaths. Complete regression on imaging of the tumour was observed in 10 per cent of patients, and a decrease of more than 30 per cent of the tumour diameter in 75 per cent. The review, however, could not distinguish size reduction between bleeding and non-bleeding tumours⁴². The authors of a small study⁴⁷ proposed that bleeding of an HCA leads to size reduction, possibly because of tumour disruption and subsequent destruction of the adenomatous tissue. This may imply that the effect of TAE on regression is merely based on the bleeding event. Therefore, to assess the overall effect of TAE on size reduction, bleeding and non-bleeding HCAs were compared in the present study. A similar size reduction was seen in both groups.

Whether the decrease in size also reduces the risk of malignant transformation is subject to speculation. Suspicion of malignancy was the reason for resection in some patients in this study, but malignancy could not be excluded in only one male patient. No malignant transformation was observed in two patients with β -HCA after TAE who were followed up for 40 and 39 months respectively. However, as these patients represent the only cases of β -HCA treated with TAE to be reported in the literature so far, the implications of positive β -catenin status after biopsy in regard with treatment with TAE are unknown.

The question remains whether biopsy should be performed routinely preceding TAE to identify β -HCA, especially as molecular diagnostics are now available. However, there are also disadvantages to routine biopsy, such as bleeding, needle-track tumour seeding (both of which carry a small risk) and sampling error.

Whether TAE helps to relieve complaints in symptomatic patients remains uncertain. No differences in symptoms before TAE and within 3 months after embolization were found in this study. This is surprising, especially considering that patients with an acute bleeding HCA usually present with severe pain. Although it might be assumed that stopping the bleeding would relieve complaints, a counterargument could be that the haematoma remains in patients with intracapsular bleeding. However, there was a trend suggesting relief of symptoms in the bleeding subgroup in the present study, although differences were not statistically significant.

A limitation of this study is that no validated questionnaire was used and only symptoms developing within 3 months of TAE were evaluated. Newly developed complaints could therefore not be distinguished from

pre-existing ones as some patients crossed over from the asymptomatic to the symptomatic group after final treatment (Fig. 2). Moreover, it is unclear whether any new complaints were transient or not. Pain developing after TAE was most likely caused by intratumoral ischaemia induced by TAE. This should subside after necrosis of the tumour is complete. Follow-up of at least 1 year is necessary to assess the long-term impact of TAE on relief of symptoms, using a validated quality-of-life questionnaire.

An alternative to both surgery and TAE could be local ablation of the HCA. Percutaneous image-guided ablation is less invasive than open or laparoscopic surgery. Benefits and harms of percutaneous ablation in patients with HCA have never been assessed in a prospective cohort study, and the largest retrospective study⁴⁸ included only 18 patients. The complications that occurred in the latter study were mainly formation of cysts because of necrosis. These complications were resolved readily using routine therapeutic interventions. Moreover, percutaneous ablation is typically performed in tumours smaller than 4 cm because of the risk of incomplete ablation^{49,50}. The majority of HCAs with an indication for intervention exceed 5 cm, but it is uncertain whether incomplete ablation of HCA is an issue. An advantage of TAE is that application is not limited by tumour size or location.

Another limitation of the present study is the lack of a control group. Ideally, patients should be randomized between TAE and sham TAE to assess the true effect of TAE on relief of complaints. To assess the effect on tumour size, however, randomization is not strictly necessary, as a placebo effect will not influence tumour size after TAE. The control group in the study by Klompenhouwer and colleagues⁵¹ could be used as a surrogate group when considering tumour size; these authors reported regression of HCA during conservative management. However, in the present series, HCA treated with TAE showed a larger decrease in size than the conservatively managed HCA reported by Klompenhouwer *et al.*⁵¹.

A strength of the present study is the national and international collaboration between centres participating in the DBLTG. This collaboration resulted in an increase in volume and in the number of specialized centres involved in the field of benign liver tumours, increasing the quality of the study. A further strength of this study is its clinical relevance; TAE as primary treatment of HCA has the potential to be considered in future guidelines.

Acknowledgements

B.V.v.R. and A.J.K. are joint first authors, and J.V. and T.M.v.G. are joint senior authors, of this article. All data

materials and analytical methods are available from the corresponding author on request.

Disclosure: The authors declare no conflict of interest.

References

- Grazioli L, Federle MP, Brancatelli G, Ichikawa T, Olivetti L, Blachar A. Hepatic adenomas: imaging and pathologic findings. *Radiographics* 2001; **21**: 877–892.
- Reddy KR, Schiff ER. Approach to a liver mass. *Semin Liver Dis* 1993; **13**: 423–435.
- Contostavlos DL. Letter: benign hepatomas and oral contraceptives. *Lancet* 1973; **2**: 1200.
- Klatskin G. Hepatic tumors: possible relationship to use of oral contraceptives. *Gastroenterology* 1977; **73**: 386–394.
- Rooks JB, Ory HW, Ishak KG, Strauss LT, Greenspan JR, Hill AP et al. Epidemiology of hepatocellular adenoma. The role of oral contraceptive use. *JAMA* 1979; **242**: 644–648.
- Rooks JB, Ory HW, Ishak KG, Strauss LT, Greenspan JR, Tyler CW Jr. The association between oral contraception and hepatocellular adenoma – a preliminary report. *Int J Gynaecol Obstet* 1977; **15**: 143–144.
- Alshak NS, Cocjin J, Podesta L, van de Velde R, Makowka L, Rosenthal P et al. Hepatocellular adenoma in glycogen storage disease type IV. *Arch Pathol Lab Med* 1994; **118**: 88–91.
- Labrune P, Trioche P, Duvaltier I, Chevalier P, Odièvre M. Hepatocellular adenomas in glycogen storage disease type I and III: a series of 43 patients and review of the literature. *J Pediatr Gastroenterol Nutr* 1997; **24**: 276–279.
- Reddy BS, Rao CV, Rivenson A, Kelloff G. Inhibitory effect of aspirin on azoxymethane-induced colon carcinogenesis in F344 rats. *Carcinogenesis* 1993; **14**: 1493–1497.
- Socas L, Zumbado M, Pérez-Luzardo O, Ramos A, Pérez C, Hernández JR et al. Hepatocellular adenomas associated with anabolic androgenic steroid abuse in bodybuilders: a report of two cases and a review of the literature. *Br J Sports Med* 2005; **39**: e27.
- Søe KL, Søe M, Gluud C. Liver pathology associated with the use of anabolic–androgenic steroids. *Liver* 1992; **12**: 73–79.
- Leese T, Farges O, Bismuth H. Liver cell adenomas. A 12-year surgical experience from a specialist hepato-biliary unit. *Ann Surg* 1988; **208**: 558–564.
- Herman P, Pugliese V, Machado MA, Montagnini AL, Salem MZ, Bacchella T et al. Hepatic adenoma and focal nodular hyperplasia: differential diagnosis and treatment. *World J Surg* 2000; **24**: 372–376.
- Kerlin P, Davis GL, McGill DB, Weiland LH, Adson MA, Sheedy PF II. Hepatic adenoma and focal nodular hyperplasia: clinical, pathologic, and radiologic features. *Gastroenterology* 1983; **84**: 994–1002.
- Nagorney DM. Benign hepatic tumors: focal nodular hyperplasia and hepatocellular adenoma. *World J Surg* 1995; **19**: 13–18.
- Barthelmes L, Tait IS. Liver cell adenoma and liver cell adenomatosis. *HPB (Oxford)* 2005; **7**: 186–196.
- Charny CK, Jarnagin WR, Schwartz LH, Frommeyer HS, DeMatteo RP, Fong Y et al. Management of 155 patients with benign liver tumours. *Br J Surg* 2001; **88**: 808–813.
- Ault GT, Wren SM, Ralls PW, Reynolds TB, Stain SC. Selective management of hepatic adenomas. *Am Surg* 1996; **62**: 825–829.
- Chiche L, Dao T, Salamé E, Galais MP, Bouvard N, Schmutz G et al. Liver adenomatosis: reappraisal, diagnosis, and surgical management: eight new cases and review of the literature. *Ann Surg* 2000; **231**: 74–81.
- Terkivatan T, de Wilt JH, de Man RA, van Rijn RR, Zondervan PE, Tilanus HW et al. Indications and long-term outcome of treatment for benign hepatic tumors: a critical appraisal. *Arch Surg* 2001; **136**: 1033–1038.
- van der Windt DJ, Kok NF, Hussain SM, Zondervan PE, Alwayn IP, de Man RA et al. Case-orientated approach to the management of hepatocellular adenoma. *Br J Surg* 2006; **93**: 1495–1502.
- Veteläinen R, Erdogan D, de Graaf W, ten Kate F, Jansen PL, Gouma DJ et al. Liver adenomatosis: re-evaluation of aetiology and management. *Liver Int* 2008; **28**: 499–508.
- Deneve JL, Pawlik TM, Cunningham S, Clary B, Reddy S, Scoggins CR et al. Liver cell adenoma: a multicenter analysis of risk factors for rupture and malignancy. *Ann Surg Oncol* 2009; **16**: 640–648.
- Bieze M, Phoa SS, Verheij J, van Lienden KP, van Gulik TM. Risk factors for bleeding in hepatocellular adenoma. *Br J Surg* 2014; **101**: 847–855.
- Stoot JH, Coelen RJ, De Jong MC, Dejong CH. Malignant transformation of hepatocellular adenomas into hepatocellular carcinomas: a systematic review including more than 1600 adenoma cases. *HPB (Oxford)* 2010; **12**: 509–522.
- Weimann A, Ringe B, Klempnauer J, Lamesch P, Gratz KF, Prokop M et al. Benign liver tumors: differential diagnosis and indications for surgery. *World J Surg* 1997; **21**: 983–990.
- Bioulac-Sage P, Balabaud C, Bedossa P, Scoazec JY, Chiche L, Dhillon AP et al.; Laennec and Elves groups. Pathological diagnosis of liver cell adenoma and focal nodular hyperplasia: Bordeaux update. *J Hepatol* 2007; **46**: 521–527.
- Thompson MD, Monga SP. WNT/beta-catenin signaling in liver health and disease. *Hepatology* 2007; **45**: 1298–1305.
- Zucman-Rossi J, Jeannot E, Nhieu JT, Scoazec JY, Guettier C, Rebouissou S et al. Genotype–phenotype correlation in hepatocellular adenoma: new classification and relationship with HCC. *Hepatology* 2006; **43**: 515–524.
- Laumonier H, Bioulac-Sage P, Laurent C, Zucman-Rossi J, Balabaud C, Trillaud H. Hepatocellular adenomas: magnetic resonance imaging features as a function of molecular pathological classification. *Hepatology* 2008; **48**: 808–818.
- van Aalten SM, Thomeer MG, Terkivatan T, Dwarkasing RS, Verheij J, de Man RA et al. Hepatocellular adenomas:

- correlation of MR imaging findings with pathologic subtype classification. *Radiology* 2011; **261**: 172–181.
- 32 Terkivatan T, de Wilt JH, de Man RA, van Rijn RR, Zondervan PE, Tilanus HW *et al.* Indications and long-term outcome of treatment for benign hepatic tumors: a critical appraisal. *Arch Surg* 2001; **136**: 1033–1038.
 - 33 van Rosmalen BV, Bieze M, Besselink MG, Tanis P, Verheij J, Phoa SS *et al.* Long-term outcomes of resection in patients with symptomatic benign liver tumours. *HPB (Oxford)* 2016; **18**: 908–914.
 - 34 van Rosmalen BV, de Graeff JJ, van der Poel MJ, de Man IE, Besselink M, Abu Hilal M *et al.*; Dutch Benign Liver Tumour Group. Impact of open and minimally invasive resection of symptomatic solid benign liver tumours on symptoms and quality of life: a systematic review. *HPB (Oxford)* 2019; doi: 10.1016/j.hpb.2019.02.022 [Epub ahead of print].
 - 35 Stoot JH, van der Linden E, Terpstra OT, Schaapherder AF. Life-saving therapy for haemorrhaging liver adenomas using selective arterial embolization. *Br J Surg* 2007; **94**: 1249–1253.
 - 36 Erdogan D, van Delden OM, Busch OR, Gouma DJ, van Gulik TM. Selective transcatheter arterial embolization for treatment of bleeding complications or reduction of tumor mass of hepatocellular adenomas. *Cardiovasc Intervent Radiol* 2007; **30**: 1252–1258.
 - 37 Deodhar A, Brody LA, Covey AM, Brown KT, Getrajdman GI. Bland embolization in the treatment of hepatic adenomas: preliminary experience. *J Vasc Interv Radiol* 2011; **22**: 795–799.
 - 38 von Elm E, Altman DG, Egger M, Pocock SJ, Gøtzsche PC, Vandenbroucke JP; STROBE Initiative. The Strengthening the Reporting of Observational Studies in Epidemiology (STROBE) statement: guidelines for reporting observational studies. *PLoS Med* 2007; **4**: e296.
 - 39 Nault JC, Bioulac-Sage P, Zucman-Rossi J. Hepatocellular benign tumors – from molecular classification to personalized clinical care. *Gastroenterology* 2013; **144**: 888–902.
 - 40 Nault JC, Couchy G, Balabaud C, Morcrette G, Caruso S, Blanc JF *et al.* Molecular classification of hepatocellular adenoma associates with risk factors, bleeding, and malignant transformation. *Gastroenterology* 2017; **152**: 880–894.e6.
 - 41 Blackburn H, West S. Management of postembolization syndrome following hepatic transarterial chemoembolization for primary or metastatic liver cancer. *Cancer Nurs* 2016; **39**: E1–E18.
 - 42 van Rosmalen BV, Coelen RJS, Bieze M, van Delden OM, Verheij J, Dejong CHC *et al.* Systematic review of transarterial embolization for hepatocellular adenomas. *Br J Surg* 2017; **104**: 823–835.
 - 43 Singer M, Deutschman CS, Seymour CW, Shankar-Hari M, Annane D, Bauer M *et al.* The Third International Consensus Definitions for Sepsis and Septic Shock (Sepsis-3). *JAMA* 2016; **315**: 801–810.
 - 44 Khalilzadeh O, Baerlocher MO, Shyn PB, Connolly BL, Devane AM, Morris CS *et al.* Proposal of a new adverse event classification by the society of interventional radiology standards of practice committee. *J Vasc Interv Radiol* 2017; **28**: 1432–1437.e3.
 - 45 Eisenhauer EA, Therasse P, Bogaerts J, Schwartz LH, Sargent D, Ford R *et al.* New response evaluation criteria in solid tumours: revised RECIST guideline (version 1.1). *Eur J Cancer* 2009; **45**: 228–247.
 - 46 George D, Mallery P. *SPSS for Windows Step By Step: A Simple Study Guide and Reference, 17.0 Update*, 10th edn. Pearson: Boston, 2010.
 - 47 Klompenhouwer AJ, de Man RA, Thomeer MG, Ijzermans JN. Management and outcome of hepatocellular adenoma with massive bleeding at presentation. *World J Gastroenterol* 2017; **23**: 4579–4586.
 - 48 van Vledder MG, van Aalten SM, Terkivatan T, de Man RA, Leertouwer T, Ijzermans JN. Safety and efficacy of radiofrequency ablation for hepatocellular adenoma. *J Vasc Interv Radiol* 2011; **22**: 787–793.
 - 49 Solbiati L, Ierace T, Tonolini M, Osti V, Cova L. Radiofrequency thermal ablation of hepatic metastases. *Eur J Ultrasound* 2001; **13**: 149–158.
 - 50 Künzli BM, Abitabile P, Maurer CA. Radiofrequency ablation of liver tumors: actual limitations and potential solutions in the future. *World J Hepatol* 2011; **3**: 8–14.
 - 51 Klompenhouwer AJ, Alblas M, van Rosmalen BV, Haring MPD, Venema E, Doukas M *et al.* Development and validation of a model to predict regression of large size hepatocellular adenoma. *Am J Gastroenterol* 2019; doi: 10.14309/ajg.0000000000000182 [Epub ahead of print].

Supporting information

Additional supporting information can be found online in the Supporting Information section at the end of the article.