

University of Groningen

SSTR-2 as a potential tumour-specific marker for fluorescence-guided meningioma surgery

Dijkstra, B M; Motekallemini, A; den Dunnen, W F A; Jeltema, J R; van Dam, G M; Kruyt, F A E; Groen, R J M

Published in:
Acta Neurochirurgica

DOI:
[10.1007/s00701-018-3575-z](https://doi.org/10.1007/s00701-018-3575-z)

IMPORTANT NOTE: You are advised to consult the publisher's version (publisher's PDF) if you wish to cite from it. Please check the document version below.

Document Version
Publisher's PDF, also known as Version of record

Publication date:
2018

[Link to publication in University of Groningen/UMCG research database](#)

Citation for published version (APA):

Dijkstra, B. M., Motekallemini, A., den Dunnen, W. F. A., Jeltema, J. R., van Dam, G. M., Kruyt, F. A. E., & Groen, R. J. M. (2018). SSTR-2 as a potential tumour-specific marker for fluorescence-guided meningioma surgery. *Acta Neurochirurgica*, 160(8), 1539-1546. <https://doi.org/10.1007/s00701-018-3575-z>

Copyright

Other than for strictly personal use, it is not permitted to download or to forward/distribute the text or part of it without the consent of the author(s) and/or copyright holder(s), unless the work is under an open content license (like Creative Commons).

The publication may also be distributed here under the terms of Article 25fa of the Dutch Copyright Act, indicated by the "Taverne" license. More information can be found on the University of Groningen website: <https://www.rug.nl/library/open-access/self-archiving-pure/taverne-amendment>.

Take-down policy

If you believe that this document breaches copyright please contact us providing details, and we will remove access to the work immediately and investigate your claim.

Downloaded from the University of Groningen/UMCG research database (Pure): <http://www.rug.nl/research/portal>. For technical reasons the number of authors shown on this cover page is limited to 10 maximum.



SSTR-2 as a potential tumour-specific marker for fluorescence-guided meningioma surgery

B. M. Dijkstra¹ · A. Motekallemi² · W. F. A. den Dunnen³ · J. R. Jeltima¹ · G. M. van Dam⁴ · F. A. E. Kruijs⁵ · R. J. M. Groen¹

Received: 28 March 2018 / Accepted: 23 May 2018 / Published online: 1 June 2018
© The Author(s) 2018

Abstract

Background Meningiomas are the most frequently occurring primary intracranial tumours in adults. Surgical removal can only be curative by complete resection; however surgical access can be challenging due to anatomical localization and local invasion of bone and soft tissues. Several intraoperative techniques have been tried to improve surgical resection, including intraoperative fluorescence guided imaging; however, no meningioma-specific (fluorescent) targeting has been developed yet. Here, we aimed to identify the most promising biomarkers for targeted intra-operative fluorescence guided meningioma surgery.

Methods One hundred forty-eight meningioma specimens representing all meningioma grades were analysed using immunohistochemistry (IHC) on tissue microarrays (TMAs) to determine expression patterns of meningioma biomarkers epithelial membrane antigen (EMA), platelet-derived growth factor β (PDGF- β), vascular endothelial growth factor α (VEGF- α), and somatostatin receptor type 2 (SSTR-2). Subsequently, the most promising biomarker was selected based on Target Selection Criteria (TASC). Marker expression was examined by IHC in 3D cell culture models generated from freshly resected tumour material.

Results TMA-IHC showed strongest staining for SSTR-2. All cases were positive, with 51.4% strong/diffuse, 30.4% moderate/diffuse and only 18.2% focal/weak staining patterns. All tested biomarkers showed at least weak positivity in all meningiomas, regardless of WHO grade. TASC analysis showed that SSTR-2 was the most promising target for fluorescence guided imaging, with a total score of 21 (out of 22). SSTR-2 expression was determined on original patient tumours and 3D cultures of three established cultures.

Conclusions SSTR-2 expression was highly sensitive and specific in all 148 meningiomas, regardless of WHO grade. According to TASC analysis, SSTR-2 is the most promising receptor for meningioma targeting. After establishing in vitro meningioma models, SSTR-2 cell membrane expression was confirmed in two of three meningioma cultures as well. This indicates that specific fluorescence in an experimental setting can be performed for the further development of targeted fluorescence guided

B. M. Dijkstra and A. Motekallemi contributed equally to this work.

✉ R. J. M. Groen
r.j.m.groen@umcg.nl

¹ Department of Neurosurgery, University Medical Center Groningen, University of Groningen, Hanzeplein 1, P.O. Box 30.001, 9700 RB Groningen, The Netherlands

² Department of Neurosurgery, University Medical Center Münster, Münster, Germany

³ Department of Pathology, University Medical Center Groningen, University of Groningen, Groningen, The Netherlands

⁴ Department of Surgery, Nuclear Medicine and Molecular Imaging and Intensive Care, University Medical Center Groningen, University of Groningen, Groningen, The Netherlands

⁵ Department of Medical Oncology, University Medical Center Groningen, University of Groningen, Groningen, The Netherlands

meningioma surgery and near-infrared fluorescent tracers targeting SSTR-2.

Keywords Intracranial meningioma · Fluorescence guided surgery · Intraoperative imaging · Somatostatin receptor subtype 2 · Biomarker

Abbreviations

EMA	Epithelial membrane antigen
IHC	Immunohistochemistry
PDGFR- β	Platelet-derived growth factor receptor beta
SSTR-2	Somatostatin receptor type 2
T/N	Tumour-to-normal tissue ratio
TASC	Target Selection Criteria
TMA	Tissue microarray
VEGF- α	Vascular endothelial growth factor A

Introduction

Meningiomas are the most frequently occurring intracranial tumours in adults, accounting for approximately one third of cases [37]. They are classified by the World Health Organization (WHO) into three malignancy grades with 15 histologic subtypes [26]. Treatment is usually only curative with complete surgical resection [6, 50] and aims for both complete tumour removal and preservation of neurological function [29, 55]. Although mostly benign and slow growing, all meningiomas can pose surgical challenges due to anatomical localization and local invasion of bone and soft tissues, leading to residual tumour tissue. Incomplete resection is one of the risk factors for recurrence [6].

One of the proposed techniques to facilitate resection is intraoperative fluorescence-guided imaging. Several fluorescent dyes (5-aminolevulinic acid, fluorescein, and indocyanine green) have been tried [1, 10, 14, 25, 33]; however, evidence regarding the benefit of applying these dyes is unavailable. Furthermore, fluorescent dyes currently lack specificity. The concept of targeted fluorescence is appealing, due to high sensitivity and specificity rates. Identification of meningioma-specific biomarkers is a first and essential step in this concept. Comparable targeted fluorescent techniques have been established in other tumour types, e.g. in ovarian carcinoma [17, 53] and peritoneal metastases of colorectal carcinomas [18] targeting $\alpha v \beta 3$ -integrin or folate receptor α and VEGF- α , respectively. For the development of a similar approach in meningioma surgery, various biomarkers have been suggested, including epithelial membrane antigen (EMA), platelet-derived growth factor beta (PDGF- β), vascular endothelial growth factor A (VEGF- α), and somatostatin receptor type 2 (SSTR-2) [3, 5, 9, 11, 12, 16, 19, 21, 28, 30, 32, 38, 39, 43–45, 48, 52, 56]. However, the suitability of these markers for fluorescence-guided imaging meningioma surgery has not yet been investigated.

In this study, we aimed to make a step-wise approach: (1) identifying meningioma-specific candidate biomarkers (EMA, PDGF- β , VEGF- α and SSTR-2); (2) selecting the most promising tumour-specific marker; and (3) confirming its expression in *in vitro* cultures derived from fresh meningioma specimens.

Methods and materials

Part 1: identifying meningioma-specific candidate biomarkers

Specimens of previously untreated, primary intracranial meningiomas resected between January 2006 and December 2010 were retrospectively analysed for the expression of four potential biomarkers (i.e. EMA, PDGF- β , VEGF- α and SSTR-2). A total number of 148 meningioma specimens were

available for analysis. All patient data were anonymized according to the regulations of the Medical Ethical Research Committee of the University Medical Center Groningen.

Meningioma samples were examined using tissue microarrays (TMAs). TMA sections were deparaffinised with xylene, rehydrated in ethanol, and rinsed in distilled water. After antigen retrieval with a Tris-EDTA or Tris-HCl buffer, endogenous peroxidase was blocked for 30 min using a 0.1% H_2O_2 PBS solution. Respective antibody staining was performed at room temperature. The selected primary antibodies of interest were anti-EMA (mouse monoclonal, Dako), anti-PDGFR- β (rabbit polyclonal, Santa Cruz), anti-VEGF- α (rabbit polyclonal, Santa Cruz) and anti-SSTR-2 (rabbit monoclonal, Epitomics). We used normal cerebellar and anterior pituitary tissue as positive controls. Additionally, we omitted the primary antibody and used IgG controls. Secondary and tertiary antibody staining was performed for 30 min. All sections were subjected to a 3,3'-diaminobenzidine solution for 10 min and finally counterstained with haematoxylin for 2 min, dehydrated in ethanol, cleared, mounted and cover slipped.

For immunohistochemical (IHC) evaluation, TMA sections were scanned with an ultra-resolution digital scanner ScanScope CS®, Aperio® with $\times 20$ image magnification and evaluated with Aperio ImageScope® software. Each tissue core of the TMA section was scored using the following scoring method: negative, (0); weak/focal staining, (1); moderate/diffuse staining, (2); strong/diffuse staining, (3). Two authors (AM and WFD) independently evaluated tissue cores and in case of discrepant scores, consensus was reached by way of discussion between both evaluators. Cores were regarded as non-informative and consequently dismissed when $> 50\%$ tissue was lost or presented inappropriate amounts of collagen staining. Tumour specimens which were represented by less than two complete cores were excluded. A mean score was calculated for each specimen and specimens with an average score of 1 were considered positive, whereas specimens with a mean score of ≥ 2 were summarized as “high score”.

Statistical analysis

All statistical analyses were performed using IBM® SPSS® Statistics 20. Spearman rank-order correlation was used to find correlation between targets and WHO classifications. All reported *P* values were two sided and a value of $P \leq 0.05$ was considered as statistically significant.

Part 2: selecting the most promising tumour-specific marker

To investigate the usefulness of these markers for intraoperative fluorescence-guided imaging, the TARGET Selection Criteria (TASC) [54] were utilized for the selection of the most promising targets, as depicted in Table 1.

Table 1 TASC scoring system

Criteria	Characteristics	Score
I	Extracellular protein localization	Bound to cell surface (receptor) 5
		In close proximity of tumour cell 3
II	Diffuse upregulation through tumour tissue	4
III	Tumour-to-normal ratio > 10	3
IV	Percentage upregulation in patients	> 90% 6
		70–89% 5
		50–69% 3
		10–49% 0
V	Previously successfully imaged in vivo	2
VI	Enzymatic activity	1
VII	Internalization	1
Maximum: 22		
Potential target ≥ 18		

Part 3: confirming expression in in vitro cultures

Meningioma 3D cell culture models were established to provide an accurate model for the disease [13, 24]. Surgical left-over fresh tumour tissue was washed with ice-cold PBS and mechanically dissociated. After adding 15 to 20 ml accutase, tissue incubated for 30 min at room temperature. The suspension was passed through a 70- μ m cell strainer to procure single cells and pelleted. Cells were seeded in T75 flasks with medium containing DMEM/F12 supplemented with 2% B27, 20 ng/ml EGF, 20 ng/ml bFGF [22], and 2% pen/strep.

For IHC analyses, 3D cultures were dissociated with accutase and cytopun. Subsequently, cells were fixated with 4% formaldehyde, washed with PBS and underwent a blocking step with 1% H₂O₂ in PBS for 10 min. Cells were then incubated with anti-SSTR-2 (1:100; MAB4224, R&D systems) for 1 h, followed by incubation of the corresponding secondary and tertiary antibodies diluted at 1:50 in PBS with 1% BSA and 1% AB serum for 30 min. Lastly, cells were incubated with 5% 3-amino-9-ethylcarbazole diluted in acetate buffer with 0.1% hydrogen peroxide for 10 min, counterstained with haematoxylin for 2 min, and mounted with

Kaiser's glycerin for microscopic examination using a Leica DM 3000 microscope.

Results

Part 1: identifying meningioma-specific candidate biomarkers

Patient characteristics

Patient and tumour characteristics are summarized in Table 2. The age at surgery ranged from 4 to 79 years. Tumour specimens were obtained from 52 male and 96 female patients. Our study revealed 124 WHO I (83.8%), 22 WHO II (14.9%) and 2 WHO III (1.4%) meningiomas. All tested biomarkers showed at least weak positivity in all meningiomas, regardless of WHO grade. No association was found between WHO grade and the expression rates of the potential targets using Spearman rank order correlation (Table 3).

Table 2 Patient and tumour specimen characteristics

	Men	Women
Percent (<i>n</i> (%))	52 (35.1)	96 (64.9)
Age (years) (mean (range))	47.2 (4.4–79.8)	52.4 (4.2–77.5)
Meningioma grade (<i>n</i> (%*))		
WHO I	38 (25.7)	86 (58.1)
WHO II	12 (8.1)	10 (6.8)
WHO III	2 (1.4)	0 (0.0)

*Percentage of all meningiomas

Table 3 Correlation between target expression and WHO grades

Target	Spearman correlation (<i>p</i> value)
EMA	.498
VEGF- α	.909
PDGFR- β	.255
SSTR-2	.647

Table 4 Summary of IHC results

Target	Valid cores	Weak/focal (%)	Moderate/ diffuse (%)	Strong/diffuse (%)	High score* (%)
EMA	148	16 (10.8)	113 (76.4)	19 (12.8)	132 (89.2)
VEGF- α	145	45 (31.0)	93 (64.1)	7 (4.8)	100 (69.0)
PDGFR- β	147	34 (23.1)	107 (72.8)	6 (4.1)	113 (76.9)
SSTR-2	148	27 (18.2)	45 (30.4)	76 (51.4)	121 (81.8)

Shown percentages are valid ratios for the respective target

*Defined as moderate/diffuse or strong/diffuse staining

Target expression in TMA sections

Both cerebellar and anterior pituitary tissue showed SSTR-2-positivity. Additionally, white matter in the cerebellar tissue was SSTR-2 negative, as expected. Omission of the primary antibody revealed no SSTR-2 staining and aspecific binding with IgG was not observed.

TMA-IHC results are summarized in Table 4. Of all TMA meningioma specimens (588), 99.8% was IHC-positive for the investigated targets with at least two or more valid tissue cores. The number of non-informative/invalid cores was low for PDGFR- β (0.7%) and VEGF- α (2.0%) and all cores for EMA and SSTR-2 were valid. The IHC staining score for SSTR-2 was the most robust, resulting in positivity for SSTR-2 in all specimen: moderate/diffuse or strong/diffuse positivity in 81.8% (“high score”) and focal/weak positivity in only 18.2% of all cases. Representative examples illustrating SSTR-2 expression are shown in Fig. 1.

Part 2: selecting the most promising tumour-specific marker

The selected markers were evaluated using TASC based on IHC-TMA results (Table 5). Using these criteria, SSTR-2 is the most promising target for intra-operative use with a total TASC score of 21. In addition, EMA, PDGFR- β and

VEGF- α seem to be high potential targets with TASC scores of 20, 20 and 18, respectively.

Part 3: confirming expression in in vitro cultures

Generating meningioma cultures

In vitro cultures were established to further explore the potential of SSTR-2 as a meningioma-specific marker in a translational model. After processing the freshly resected material, 11 of 22 cultures (50%) generated 3D cultures after 7 days (Fig. 2, top panel). However, growth decreased after three to four passages. A selection of three cultures named MgG24, MgG26 and MgG27 was characterized in more detail. These cultures originated from three female patients with a mean age of 65.7 years (range 60–77; SD 9.8). All meningiomas were WHO grade I, with one transitional and two meningothelial meningiomas (Fig. 2, middle panel). Two meningiomas were located at the convexity and one at the skull base (Fig. 2, bottom panel).

SSTR-2 expression in in vitro meningioma cultures

SSTR-2 expression was determined on original patient tumours and 3D cultures of the three established cultures. All patient tumours were strongly positive for SSTR-2 at the cell

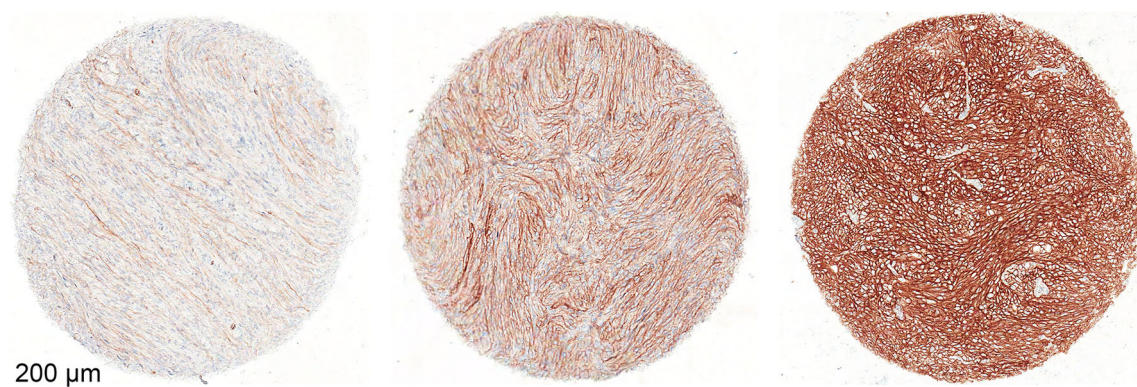

Fig. 1 Representative images of SSTR-2 stained TMA-IHC cores and scoring approach. Shown are weak/focal (left), moderate/diffuse (middle), and strong/diffuse (right) staining patterns

Table 5 Target selection by applying TASC

TASC item Target	I Localization	II Expression pattern* ‡	III T/N ratio	IV Upregulation in patients* (%)	V In vivo imaging	VI Enzymatic activity	VII Internalization	Score
EMA	Transmembrane	Diffuse	High	100	Yes [34, 49]	ND	ND	20
VEGF- α	Secreted	Diffuse	High	100	Yes [35, 36, 47]	ND	ND	18
PDGFR- β	Transmembrane	Diffuse	High	100	Yes [15]	ND	ND	20
SSTR-2	Transmembrane	Diffuse	High	100	Yes [21, 23, 52]	Yes [46]	ND	21

ND, not described; T/N ratio, tumour-to-normal tissue ratio

*Results based on this study

‡ Expression patterns are considered “diffuse”, if moderate/diffuse or strong/diffuse staining is present in more than 66% of included cases

membrane (Fig. 3, top panel). However, of the dissociated 3D cultures, only MgG24 and MgG26 are SSTR-2 positive with a cell membranous staining. It should be noted that not all cells

are (equally) positive in both cultures: some cells show no or weak SSTR-2 positivity, whereas in other cells, the staining is strongly positive (Fig. 3, bottom panel).

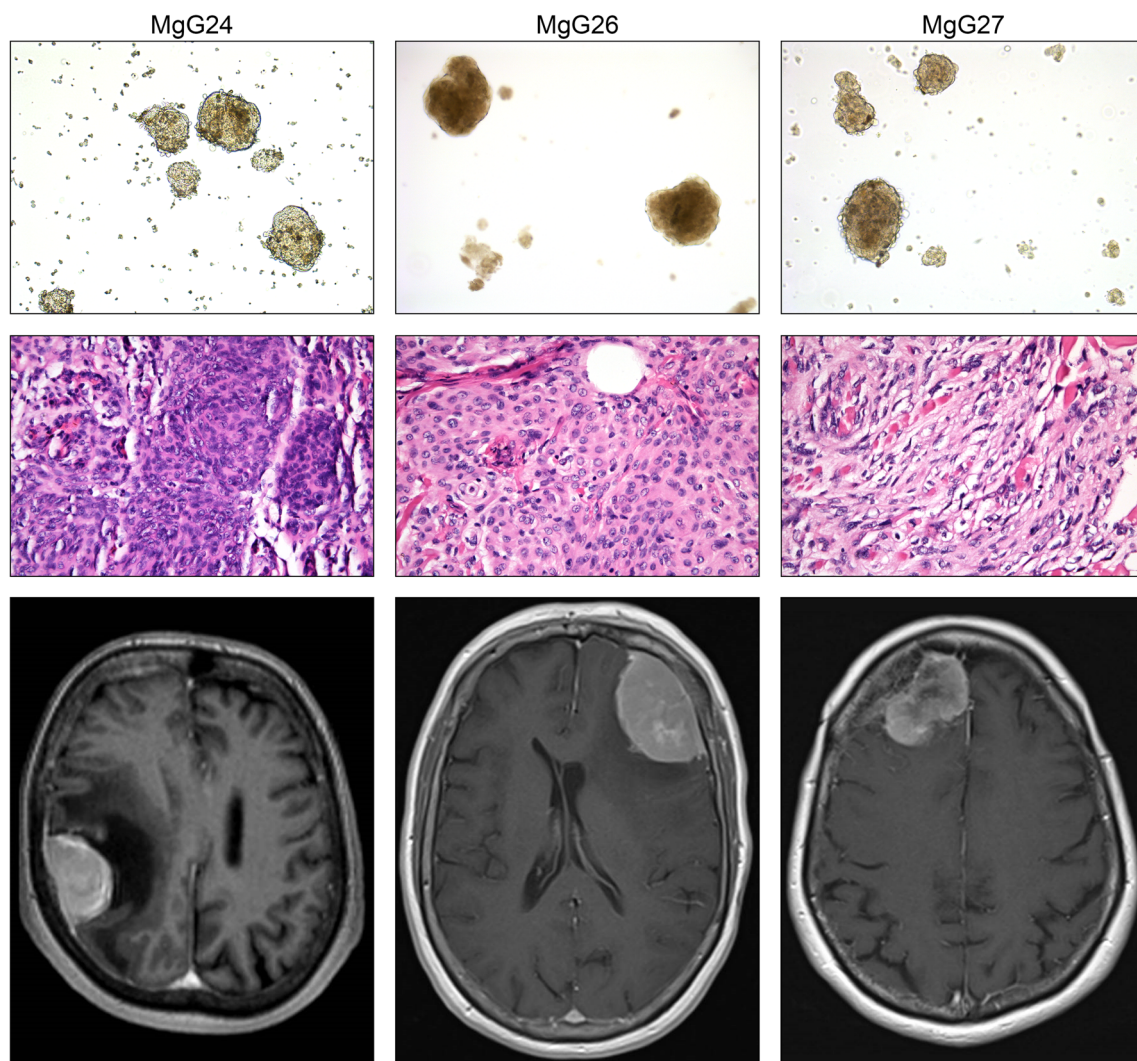

Fig. 2 Top panel shows micrographs of 3D meningeoma cultures with $\times 10$ magnification. Middle panel depicts micrographs of H&E stained original patient tumour at $\times 40$ magnification. Bottom panel are gadolinium-enhanced MRI scans. 3D cultures showed aggregated cell

formation into a sphere. H&E stained tumour samples confirmed the diagnosis of meningeoma in all three cases. MRI scans revealed meningeomas at the convexity and skull base

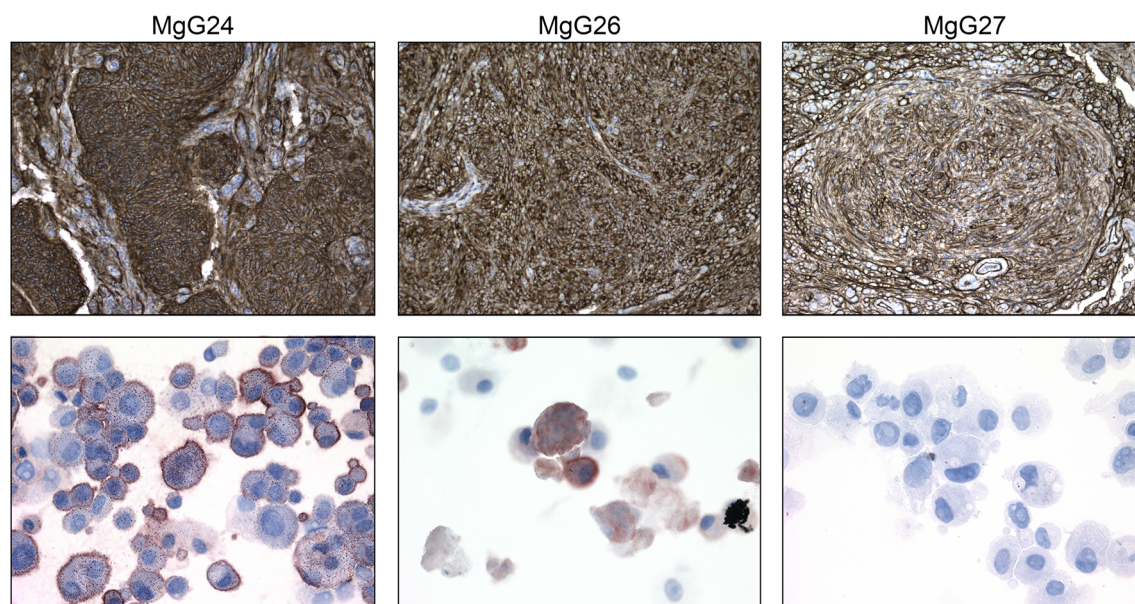

Fig. 3 Top panel depicts micrographs from primary tumour stained for SSTR2 at $\times 10$ magnification. Bottom panel shows micrographs of dissociated cells cultured as 3D and stained for SSTR2 at $\times 40$

magnification. Patient material showed SSTR-2 membrane staining in all tumours. Two of three dissociated 3D cultures revealed SSTR-2 positive membranous staining in a fraction of cells

Discussion

The first aim of this study was to identify the expression pattern of a series of preselected markers (EMA, PDGF- β , VEGF- α and SSTR-2) in meningiomas using TMA-IHC, which resulted in the analysis of a large collection of tested meningioma samples. We confirmed previous findings regarding meningioma biomarkers [3, 5, 9, 11, 12, 16, 19, 21, 28, 30, 32, 38, 39, 43–45, 48, 52, 56]. All investigated markers tested positive in all meningiomas, regardless of WHO grade. However, SSTR-2 expression was especially robust with a “high score” in 81.8% of all cases. SSTR-2 was also highly specific and sensitive. These findings are in line with previous studies [12, 30, 48]. Subsequently we focused on the second aim of this study, namely, identifying the most promising tumour-specific marker for intraoperative application. Applying TASC, SSTR-2 was found to be superior when compared to the other three biomarkers. Although TASC was initially developed for target selection in colorectal cancer and has not yet been validated in other tumours, the principle is also applicable to other tumour types as it is based on biomarker characteristics and not on a specific tumour type. This tool (TASC) is the first structured method to determine the suitability of a biomarker for intraoperative imaging. As a major advantage, TASC provides an objective score by considering available evidence.

The potential of SSTR-2 was analysed in a translational model using newly generated patient-derived 3D meningioma cultures. In two of three tested cultures, SSTR-2 expression was present at the cell membrane, emphasizing the possibility of SSTR-2 as a potential target for fluorescence guided

imaging. One culture was SSTR-2 negative, which may be due to a technical issue with reduced culture viability. Indeed, the original patient tumour was SSTR-2 positive. Further research is warranted to investigate this issue further. As far as we know, this is the first time that the expression SSTR-2 has been determined in in vitro meningioma cultures using IHC. Several limitations became apparent when using this model. The cultures could be subcultured for a limited number of passages: cell growth decreased after three to four passages, similar to a previous report [51]. Moreover, the generated in vitro models are all originating from WHO grade I meningiomas. Although patients with high grade lesions may benefit the most from intraoperative imaging, WHO I meningiomas are still a representable model as SSTR-2 is expressed in all meningiomas, regardless the grade [30, 48].

The present study is an essential first step towards the development of meningioma-specific intraoperative fluorescence-guided imaging. Future steps should consist of binding studies with fluorescent dyes (preferably near-infrared dyes, such as IRDye 800CW) with SSTR-2 analogues (e.g. octreotate). These have already been used in targeted therapy for recurrent meningiomas [2, 8, 42] and their application in theranostics and PET-scanning has been demonstrated [19, 21, 52]. IRDye 800 CW has undergone a microdosing study [27] and has been applied in various clinical trials [57]. Further validation is needed by testing a target-directed imaging tool in vitro for proof of concept, and subsequently in in vivo animal models using xenograft mouse models. Animal models have been successfully applied previously, using fresh patient-derived material [20, 31, 41, 51] or immortalized meningioma cell lines [4, 7, 40, 41], with higher grade meningiomas yielding a higher success rate.

Such models are needed for translational research to assess SSSTR-2 guided intra-operative meningioma surgery.

Conclusions

The present results highlight the potential of SSSTR-2 as a high potential target for fluorescence-guided imaging. We identified SSSTR-2 as the most suitable biomarker for targeted fluorescence-guided meningioma surgery by applying TMA-IHC and TASC. SSSTR-2 was highly sensitive and specific and was expressed in all meningiomas in our large patient sample cohort, regardless of WHO grade. Furthermore, we established freshly generated in vitro meningioma models closely reflecting the original patient tumour and confirmed SSSTR-2 expression in three meningioma cultures, which marks the first and essential step towards future in vitro experiments (tumour-cell imaging with fluorescently labelled SSSTR-2 receptor markers) and in vivo experiments (meningioma identification in a mouse model). Further preclinical studies need to be performed to further develop the concept for targeted fluorescence-guided meningioma surgery.

Compliance with ethical standards

Conflict of interest The authors declare that they have no conflict of interest.

Ethical approval For this type of study formal consent is not required.

Animal experiments This article does not contain any studies with human participants or animals performed by any of the authors.

Open Access This article is distributed under the terms of the Creative Commons Attribution 4.0 International License (<http://creativecommons.org/licenses/by/4.0/>), which permits unrestricted use, distribution, and reproduction in any medium, provided you give appropriate credit to the original author(s) and the source, provide a link to the Creative Commons license, and indicate if changes were made.

References

- Akçakaya MO, Göker B, Kasımcıan MÖ, Hamamcıoğlu MK, Kırış T (2017) Use of sodium fluorescein in meningioma surgery performed under the YELLOW-560 nm surgical microscope filter: feasibility and preliminary results. *World Neurosurg* S1878-8750(17):31203–31202
- Albers AR, O'Dorisio MS (1996) Clinical use of somatostatin analogues in paediatric oncology. *Digestion* 57(Suppl 1):38–41
- Andrae N, Kirches E, Hartig R, Haase D, Keilhoff G, Kalinski T, Mawrin C (2012) Sunitinib targets PDGF-receptor and Flt3 and reduces survival and migration of human meningioma cells. *Eur J Cancer* 48(12):1831–1841
- Baia G, Slocum A, Hyer J, Misra A, Sehati N, VandenBerg S, Feuerstein B, Deen D, McDermott M, Lal A (2006) A genetic strategy to overcome the senescence of primary meningioma cell cultures. *J Neuro-Oncol* 78(2):113–121
- Barresi V (2011) Angiogenesis in meningiomas. *Brain Tumor Pathol* 28(2):99–106
- Campbell BA, Jhamb A, Maguire JA, Toyota B, Ma R (2009) Meningiomas in 2009: controversies and future challenges. *Am J Clin Oncol* 32(1):73–85
- Cargioli TG, Ugur HC, Ramakrishna N, Chan J, Black PM, Carroll RS (2007) Establishment of an in vivo meningioma model with human telomerase reverse transcriptase. *Neurosurgery* 60(4):750–760
- Collamati F, Pepe A, Bellini F et al (2015) Toward radioguided surgery with β -decays: uptake of a somatostatin analogue, DOTATOC, in meningioma and high-grade glioma. *J Nucl Med* 56(1):3–8
- Commins DL, Atkinson RD, Burnett ME (2007) Review of meningioma histopathology. *Neurosurg Focus* 23(4):E3
- Da Silva CE, Duval V, da Silva CE, Braga JL, da Silva VD, da Silva JLB (2014) Skull Base Meningiomas and cranial nerves contrast using sodium fluorescein: a new application of an old tool. *J Neurol Surg B Skull Base* 75(4):255–260
- De Menis E, Tulipano G, Villa S, Billeci D, Bonfanti C, Pollara P, Pauletto P, Giustina A (2003) Development of a meningioma in a patient with acromegaly during octreotide treatment: are there any causal relationships? *J Endocrinol Invest* 26(4):359–363
- Dutour A, Kumar U, Panetta R, Ouafik L, Fina F, Sasi R, Patel YC (1998) Expression of somatostatin receptor subtypes in human brain tumors. *Int J Cancer* 76(5):620–627
- Edmondson R, Broglie JJ, Adcock AF, Yang L (2014) Three-dimensional cell culture systems and their applications in drug discovery and cell-based biosensors. *Assay Drug Dev Technol* 12(4):207–218
- Foster N, Eljamel S (2016) ALA-induced fluorescence image guided surgery of meningiomas: a meta-analysis. *Photodiagn Photodyn Ther* 15:73–78
- Glekas AP, Pillarsetty NK, Punzalan B, Khan N, Smith-Jones P, Larson SM (2011) In vivo imaging of Bcr-Abl overexpressing tumors with a radiolabeled imatinib analog as an imaging surrogate for imatinib. *J Nucl Med* 52(8):1301–1307
- Hanft S, Canoll P, Bruce JN (2010) A review of malignant meningiomas: diagnosis, characteristics, and treatment. *J Neuro-Oncol* 99(3):433–443
- Harlaar NJ, Kelder W, Sarantopoulos A, Bart J, Themelis G, van Dam GM, Ntzachristos V (2013) Real-time near infrared fluorescence (NIRF) intra-operative imaging in ovarian cancer using an $\alpha\beta$ 3-integrin targeted agent. *Gynecol Oncol* 128(3):590–595
- Harlaar NJ, Koller M, de Jongh SJ et al (2016) Molecular fluorescence-guided surgery of peritoneal carcinomatosis of colorectal origin: a single-centre feasibility study. *Lancet Gastroenterol Hepatol* 1(4):283–290
- Henze M, Schuhmacher J, Hipp P, Kowalski J, Becker DW, Doll J, Mäcke HR, Hofman MS, Debus J, Haberkorn U (2001) PET imaging of somatostatin receptors using [68GA]DOTA-D-Phe1-Tyr3-octreotide: first results in patients with meningiomas. *J Nucl Med* 42(7):1053–1056
- Hueng D-Y, Sytwu H-K, Huang S-M, Chang C, Ma H-I (2011) Isolation and characterization of tumor stem-like cells from human meningiomas. *J Neuro-Oncol* 104(1):45–53
- Hurst RD, Modlin IM (1993) Use of radiolabeled somatostatin analogs in the identification and treatment of somatostatin receptor-bearing tumors. *Digestion* 54(Suppl 1):88–91
- Joseph JV, Conroy S, Tomar T et al (2014) TGF- β is an inducer of ZEB1-dependent mesenchymal transdifferentiation in glioblastoma that is associated with tumor invasion. *Cell Death Dis* 5:e1443
- Körner M, Waser B, Schonbrunn A, Perren A, Reubi JC (2012) Somatostatin receptor subtype 2A immunohistochemistry using a

- new monoclonal antibody selects tumors suitable for in vivo somatostatin receptor targeting. *Am J Surg Pathol* 36(2):242–252
24. Lee J, Kotliarova S, Kotliarov Y et al (2006) Tumor stem cells derived from glioblastomas cultured in bFGF and EGF more closely mirror the phenotype and genotype of primary tumors than do serum-cultured cell lines. *Cancer Cell* 9(5):391–403
 25. Lee JYK, Pierce JT, Thawani JP, Zeh R, Nie S, Martinez-Lage M, Singhal S (2017) Near-infrared fluorescent image-guided surgery for intracranial meningioma. *J Neurosurg*:1–11
 26. Louis DN, Perry A, Reifenberger G, von Deimling A, Figarella-Branger D, Caveness WK, Ohgaki H, Wiestler OD, Kleihues P, Ellison DW (2016) The 2016 World Health Organization classification of tumors of the central nervous system: a summary. *Acta Neuropathol* 131(6):803–820
 27. Marshall MV, Draney D, Sevcik-Muraca EM, Olive DM (2010) Single-dose intravenous toxicity study of IRDye 800CW in Sprague-Dawley rats. *Mol Imaging Biol* 12(6):583–594
 28. Mauro A, Di Sapio A, Mocellini C, Schiffer D (1995) Control of meningioma cell growth by platelet-derived growth factor (PDGF). *J Neurol Sci* 131(2):135–143
 29. McMullen KP, Stieber VW (2004) Meningioma: current treatment options and future directions. *Curr Treat Options in Oncol* 5(6):499–509
 30. Menke JR, Raleigh DR, Gown AM, Thomas S, Perry A, Tihan T (2015) Somatostatin receptor 2a is a more sensitive diagnostic marker of meningioma than epithelial membrane antigen. *Acta Neuropathol* 130(3):441–443
 31. Michelhaugh SK, Guastella AR, Varadarajan K et al (2015) Development of patient-derived xenograft models from a spontaneously immortal low-grade meningioma cell line, KCI-MENG1. *J Health Serv Res Policy* 16(1):62–64
 32. Miller R, DeCandia ML, Dixon-Mah Y, Giglio P, Vandergrift WA, Banik NL, Patel SJ, Varma AK, Das A (2014) Molecular targets and treatment of meningioma. *J Neurol Neurosurg* 1(1):1000101
 33. Motekallemini A, Jeltima H-R, Metzemaekers JDM, van Dam GM, Crane LMA, Groen RJM (2015) The current status of 5-ALA fluorescence-guided resection of intracranial meningiomas—a critical review. *Neurosurg Rev* 38(4):619–628
 34. Muguruma N, Ito S (2008) Labeled anti-mucin antibody detectable by infrared-fluorescence endoscopy. *Cancer Biomark* 4(6):321–328
 35. Nagengast WB, Hooze MNL, van Straten EME et al (2011) VEGF-SPECT with ¹¹¹In-bevacizumab in stage III/IV melanoma patients. *Eur J Cancer* 47(10):1595–1602
 36. Nagengast WB, de Vries EGE, Hospers GAP, Mulder NH, de Jong JR, Hollema H, Brouwers AH, van Dongen GA, Perk LR, Lub-de Hooze MN (2007) In vivo VEGF imaging with radiolabeled bevacizumab in a human ovarian tumor xenograft. *J Nucl Med* 48(8):1313–1319
 37. Ostrom QT, Gittleman H, Fulop J, Liu M, Blanda R, Kromer C, Wolinsky Y, Kruchko C, Barnholtz-Sloan JS (2015) CBTRUS statistical report: primary brain and central nervous system tumors diagnosed in the United States in 2008–2012. *Neuro-Oncology* 17(Suppl 4):iv62
 38. Panagopoulos AT, Lancellotti CLP, Veiga JCE, de Aguiar PHP, Colquhoun A (2008) Expression of cell adhesion proteins and proteins related to angiogenesis and fatty acid metabolism in benign, atypical, and anaplastic meningiomas. *J Neuro-Oncol* 89(1):73–87
 39. Pfister C, Pfrommer H, Tatagiba MS, Roser F (2012) Vascular endothelial growth factor signals through platelet-derived growth factor receptor β in meningiomas in vitro. *Br J Cancer* 107(10):1702–1713
 40. Püttmann S, Senner V, Braune S, Hillmann B, Exeler R, Rickert CH, Paulus W (2005) Establishment of a benign meningioma cell line by hTERT-mediated immortalization. *Lab Invest* 85(9):1163–1171
 41. Ragel BT, Couldwell WT, Gillespie DL, Wendl MM, Whang K, Jensen RL (2008) A comparison of the cell lines used in meningioma research. *Surg Neurol* 70(3):295–307
 42. Rammo R, Rock A, Transou A, Raghunathan A, Rock J (2016) Anaplastic meningioma: octreotide therapy for a case of recurrent and progressive intracranial disease. *J Neurosurg* 124(2):496–500
 43. Reubi JC, Laissue JA (1995) Multiple actions of somatostatin in neoplastic disease. *Trends Pharmacol Sci* 16(3):110–115
 44. Reubi JC, Maurer R, Klijn JG, Stefanko SZ, Foekens JA, Blauw G, Blankenstein MA, Lamberts SWJ (1986) High incidence of somatostatin receptors in human meningiomas: biochemical characterization. *J Clin Endocrinol Metab* 63(2):433–438
 45. Reubi JC, Schaer JC, Waser B, Mengod G (1994) Expression and localization of somatostatin receptor SSTR1, SSTR2, and SSTR3 messenger RNAs in primary human tumors using in situ hybridization. *Cancer Res* 54(13):3455–3459
 46. Rinne P, Hellberg S, Kiugel M et al (2016) Comparison of somatostatin receptor 2-targeting PET tracers in the detection of mouse atherosclerotic plaques. *Mol Imaging Biol* 18(1):99–108
 47. Scheer MGW, Stollman TH, Boerman OC, Verrijp K, Sweep FCGJ, Leenders WPJ, Ruers TJM, Oyen WJG (2008) Imaging liver metastases of colorectal cancer patients with radiolabeled bevacizumab: lack of correlation with VEGF-A expression. *Eur J Cancer* 44(13):1835–1840
 48. Schulz S, Pauli SU, Schulz S, Händel M, Dietzmann K, Firsching R, Höllt V (2000) Immunohistochemical determination of five somatostatin receptors in meningioma reveals frequent overexpression of somatostatin receptor subtype sst2A. *Clin Cancer Res* 6(5):1865–1874
 49. Shahbazi-Gahrouei D (2009) Novel MR imaging contrast agents for cancer detection. *J Res Med Sci* 14(3):141–147
 50. Simpson D (1957) The recurrence of intracranial meningiomas after surgical treatment. *J Neurol Neurosurg Psychiatry* 20(1):22–39
 51. Tang H, Gong Y, Mao Y et al (2012) CD133-positive cells might be responsible for efficient proliferation of human meningioma cells. *Int J Mol Sci* 13(5):6424–6439
 52. Ullrich M, Bergmann R, Peitzsch M et al (2016) Multimodal somatostatin receptor theranostics using [(64)Cu]Cu-[(177)Lu]Lu-DOTA-(Tyr(3))octreotate and AN-238 in a mouse pheochromocytoma model. *Theranostics* 6(5):650–665
 53. Van Dam GM, Themelis G, Crane LMA et al (2011) Intraoperative tumor-specific fluorescence imaging in ovarian cancer by folate receptor- α targeting: first in-human results. *Nat Med* 17(10):1315–1319
 54. Van Oosten M, Crane LMA, Bart J, van Leeuwen FW, van Dam GM (2011) Selecting potential targetable biomarkers for imaging purposes in colorectal cancer using TArget Selection Criteria (TASC): a novel target identification tool. *Transl Oncol* 4(2):71–82
 55. Whittle IR, Smith C, Navoo P, Collie D (2004) Meningiomas. *Lancet* 363(9420):1535–1543
 56. Yamasaki F, Yoshioka H, Hama S, Sugiyama K, Arita K, Kurisu K (2000) Recurrence of meningiomas. *Cancer* 89(5):1102–1110
 57. Zhang RR, Schroeder AB, Grudzinski JJ, Rosenthal EL, Warram JM, Pinchuk AN, Eliceiri KW, Kuo JS, Weichert JP (2017) Beyond the margins: real-time detection of cancer using targeted fluorophores. *Nat Rev Clin Oncol* 14(6):347–364