

University of Groningen

Tracking Down the Cause of Necrotizing Fasciitis in a Patient with Negative Cultures

Vierhout, Bastiaan; van Zanten, Evert; Wisselink , Guido ; Kooistra-Smid, Anna M. D.; Ott, Alewijn

Published in:
Clinics in Surgery

IMPORTANT NOTE: You are advised to consult the publisher's version (publisher's PDF) if you wish to cite from it. Please check the document version below.

Document Version
Publisher's PDF, also known as Version of record

Publication date:
2018

[Link to publication in University of Groningen/UMCG research database](#)

Citation for published version (APA):

Vierhout, B., van Zanten, E., Wisselink , G., Kooistra-Smid, A. M. D., & Ott, A. (2018). Tracking Down the Cause of Necrotizing Fasciitis in a Patient with Negative Cultures. *Clinics in Surgery*, 3, [2011].
<http://www.clinicsinsurgery.com/full-text/cis-v3-id2011.php>

Copyright

Other than for strictly personal use, it is not permitted to download or to forward/distribute the text or part of it without the consent of the author(s) and/or copyright holder(s), unless the work is under an open content license (like Creative Commons).

The publication may also be distributed here under the terms of Article 25fa of the Dutch Copyright Act, indicated by the "Taverne" license. More information can be found on the University of Groningen website: <https://www.rug.nl/library/open-access/self-archiving-pure/taverne-amendment>.

Take-down policy

If you believe that this document breaches copyright please contact us providing details, and we will remove access to the work immediately and investigate your claim.

Downloaded from the University of Groningen/UMCG research database (Pure): <http://www.rug.nl/research/portal>. For technical reasons the number of authors shown on this cover page is limited to 10 maximum.



Tracking Down the Cause of Necrotizing Fasciitis in a Patient with Negative Cultures

Bas P Vierhout¹, Evert van Zanten², Guido Wisselink², Mirjam AMD Kooistra-Smid^{2,3} and Alewijn Ott^{2*}

¹Department of Surgery, Wilhelmina Ziekenhuis, Assen, Netherlands

²Department of Medical Microbiology, Certe, Groningen, Netherlands

³Department of Medical Microbiology, University of Groningen, University Medical Center Groningen, Groningen, Netherlands

Abstract

In a patient suspected of lower abdominal necrotizing fasciitis cultures remained negative, possibly because broad spectrum antibiotics had already been given before tissue for culture was obtained. 16S-23S rDNANext Generation Sequencing showed that 99.7% of bacterial DNA was of *Streptococcus pyogenes*. 16S-23S rDNA can replace culture for identification of bacteria, also in polymicrobial infection.

Background

Necrotizing Fasciitis (NF) is a severe disease of sudden onset that spreads rapidly [1]. Symptoms include red skin, severe pain and fever. Risk factors include poor immune function and a break in the skin, for instance a wound. But also healthy persons may suffer from NF, without a visible entrance through the skin, mostly in the perineal region or the limbs.

The disease is feared because of its high mortality and subsequent morbidity. The infection spreads rapidly over the fascia of the muscles and open surgical drainage is the only treatment option: Infected tissue must be removed without delay, in combination with intravenous antibiotics.

Most often, the causative agent is a *Streptococcus* from Lancefield group A (*S. pyogenes*). If *S. pyogenes* is involved antibiotic treatment with a high dose of penicillin suffices. But combinations of antibiotics with a broader spectrum are required in infections in the perineal area, because these may be polymicrobial.

OPEN ACCESS

*Correspondence:

Alewijn Ott, Department of Medical Microbiology, Certe, Groningen, Netherlands,
E-mail: a.ott@certe.nl

Received Date: 25 Jun 2018

Accepted Date: 09 Jul 2018

Published Date: 12 Jul 2018

Citation:

Vierhout BP, van Zanten E, Wisselink G, Kooistra-Smid MAMD, Ott A. Tracking Down the Cause of Necrotizing Fasciitis in a Patient with Negative Cultures. Clin Surg. 2018; 3: 2011.

Copyright © 2018 Alewijn Ott. This is an open access article distributed under the Creative Commons Attribution License, which permits unrestricted use, distribution, and reproduction in any medium, provided the original work is properly cited.

Case Presentation

A 68-year-old female patient complained of severe pain and localized redness since a few hours, spreading over the lower abdomen. Four days before, she had some localized pain on the right side of the abdomen, which gradually shifted to the left. Mobilizing aggravated the pain and made her nauseous, and as a result, she ate and drank less. She had no abdominal surgery or relevant infectious medical history in the past. Only bad teeth had been removed 6 years earlier, to replace them by prosthesis.

At the emergency room she had a fever of 39.2°C, with a pulse of 107 per minute and a tension of 111/63 mmHg. The abdominal redness was moderately delimited and there was no swelling (Figure 1). Some bowel sounds were heard and the redness felt firmer than the surrounding tissue.

Laboratory tests showed a leukocytosis of 44,000*10⁶ per liter, with a left upper shift. A hyponatremia was accompanied by elevated urea and creatinine level of 23.3 mmol/l and 272 µmol/l, respectively. C-reactive protein was 639 mg/l. An emergency CT-scan did not show intra-abdominal disorder: no abnormal air or fluid collection in the abdominal cavity and normal intra abdominal organs. But the subcutaneous fat of the anterior abdominal wall showed signs of inflammation without gas.

The patient was started on piperacillin with tazobactam in combination with clindamycin and surgical exploration was performed on suspicion of NF. During the operation the fascia seemed intact, but the subcutaneous tissue, adjacent to the fascia had a discolored, greyish, avital aspect. Biopsies for cultures and histology of the tissue were taken and the wound was left open.



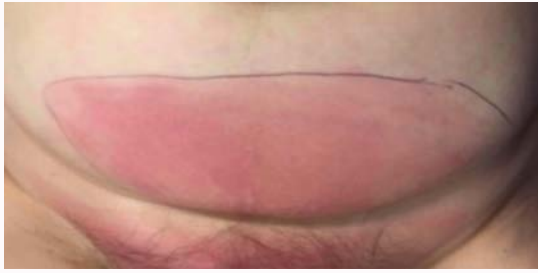

Figure 1: Redness of the lower abdomen of the patient before surgery. The line around the redness was drawn in the emergency department in order to indicate any increase.

Microbiology

Blood cultures taken on admission and culture of the tissue taken during surgery unfortunately remained negative. No bacteria were seen in the Gram stain of the tissue. Because of these negative findings and uncertainty about the best choice of antibiotics to continue the treatment we additionally examined the tissue with 16S-23S rDNA Next Generation Sequencing [2]. This method is based on a PCR amplification of the 16S-23S rRNA region followed by amplicon sequencing on the MiSeq (Illumina, Inc., San Diego, CA). The resulting reads are *denovo* assembled into contigs. Species identification is based on an alignment of the contig sequences with the sequences deposited in the reference databases. This resulted in identification of *Streptococcus pyogenes* only, with a Relative Abundance (RA) of 99.7%. The RA indicates the relative percentage of reads that represents the same species in a sample.

Discussion

The best remedy for NF is early recognition, followed by surgery and antibiotic treatment focused upon the causative agent(s). Unfortunately, in some cases, these agents cannot be identified, as was the case in this patient. Most likely this was due to the high dose of intravenous antibiotic that was already given at the emergency department. The infection was in an early stage and therefore tissue circulation was still intact. *Streptococcus pyogenes* is usually highly sensitive to the penicillin class antibiotics.

Knowing the causative bacteria enabled us to finish the treatment with oral amoxicillin after the patient recovered. 16S-23S rDNA NGS could exclude the alternative diagnosis in this patient of the polybacterial Fournier NF, which requires a broader spectrum of antibiotics [3]. 16S-23S rDNA NGS can therefore contribute to rational antibiotic use.

References

1. Stevens DL, Bryant AE. Necrotizing Soft-Tissue Infections. *N Engl J Med*. 2017;377:2253-65.
2. Sabat AJ, van Zanten E, Akkerboom V, Wisselink G, van Slochteren K, de Boer RF, et al. Targeted next-generation sequencing of the 16S-23S rRNA region for culture-independent bacterial identification - increased discrimination of closely related species. *Sci Rep*. 2017;7(1):3434.
3. Mallikarjuna MN, Vijayakumar A, Patil VS, Shivswamy BS. Fournier's Gangrene: Current Practices. *ISRN Surg*. 2012:942437.