

University of Groningen

High sensitivity and negative predictive value of sentinel lymph node biopsy in a retrospective early stage oral cavity cancer cohort in the Northern Netherlands

Boeve, K.; Schepman, K. P.; Schuurin, E.; Roodenburg, J. L. N.; Halmos, G. B.; van Dijk, B. A. C.; Boorsma, R. A. C.; de Visscher, J. G. A. M.; Brouwers, A. H.; van der Vegt, B.

Published in:
Clinical Otolaryngology

DOI:
[10.1111/coa.13107](https://doi.org/10.1111/coa.13107)

IMPORTANT NOTE: You are advised to consult the publisher's version (publisher's PDF) if you wish to cite from it. Please check the document version below.

Document Version
Publisher's PDF, also known as Version of record

Publication date:
2018

[Link to publication in University of Groningen/UMCG research database](#)

Citation for published version (APA):

Boeve, K., Schepman, K. P., Schuurin, E., Roodenburg, J. L. N., Halmos, G. B., van Dijk, B. A. C., Boorsma, R. A. C., de Visscher, J. G. A. M., Brouwers, A. H., van der Vegt, B., & Witjes, M. J. H. (2018). High sensitivity and negative predictive value of sentinel lymph node biopsy in a retrospective early stage oral cavity cancer cohort in the Northern Netherlands. *Clinical Otolaryngology*, 43(4), 1080-1087. <https://doi.org/10.1111/coa.13107>

Copyright

Other than for strictly personal use, it is not permitted to download or to forward/distribute the text or part of it without the consent of the author(s) and/or copyright holder(s), unless the work is under an open content license (like Creative Commons).

The publication may also be distributed here under the terms of Article 25fa of the Dutch Copyright Act, indicated by the "Taverne" license. More information can be found on the University of Groningen website: <https://www.rug.nl/library/open-access/self-archiving-pure/taverne-amendment>.



Take-down policy

If you believe that this document breaches copyright please contact us providing details, and we will remove access to the work immediately and investigate your claim.

Downloaded from the University of Groningen/UMCG research database (Pure): <http://www.rug.nl/research/portal>. For technical reasons the number of authors shown on this cover page is limited to 10 maximum.

ORIGINAL ARTICLE

High sensitivity and negative predictive value of sentinel lymph node biopsy in a retrospective early stage oral cavity cancer cohort in the Northern Netherlands

K. Boeve^{1,2}  | K.P. Schepman¹ | E. Schuurings² | J.L.N. Roodenburg¹ |
G.B. Halmos³  | B.A.C. van Dijk^{4,5} | R.A.C. Boorsma⁶ | J.G.A.M. de Visscher⁷ |
A.H. Brouwers⁸ | B. van der Vegt² | M.J.H. Witjes¹

¹Department of Oral and Maxillofacial Surgery, University of Groningen, University Medical Center Groningen, Groningen, The Netherlands

²Department of Pathology & Medical Biology, University of Groningen, University Medical Center Groningen, Groningen, The Netherlands

³Department of Otorhinolaryngology/Head & Neck Surgery, University of Groningen, University Medical Center Groningen, Groningen, The Netherlands

⁴Department of Epidemiology, University of Groningen, University Medical Center Groningen, Groningen, The Netherlands

⁵Department of Research, Comprehensive Cancer Organization The Netherlands (IKNL), Utrecht, The Netherlands

⁶Pathologie Friesland, Leeuwarden, The Netherlands

⁷Department of Oral and Maxillofacial Surgery, Medical Center Leeuwarden, Leeuwarden, The Netherlands

⁸Department of Nuclear Medicine & Molecular Imaging, University of Groningen, University Medical Center Groningen, Groningen, The Netherlands

Correspondence

K. Boeve, Department of Oral & Maxillofacial Surgery (HPC BB70) and Department of Pathology & Medical Biology, University Medical Center Groningen, Groningen, The Netherlands.
Email: j.boeve@umcg.nl

Objectives: In cT1-2N0, oral squamous cell carcinoma (OSCC) occult metastases are detected in 23%-37% of cases. Sentinel lymph node biopsy (SLNB) was introduced in head and neck cancer as a minimally invasive alternative for an elective neck dissection in neck staging. Meta-analyses of SLNB accuracy show heterogeneity in the existing studies for reference standards, imaging techniques and pathological examination. The aim of this study was to assess the sensitivity and negative predictive value (NPV) of the SLNB in detecting occult metastases in cT1-2N0 OSCC in a well-defined cohort.

Design: Retrospective study. The SLNB procedure consisted of lymphoscintigraphy, SPECT/CT-scanning and gamma probe detection. Routine follow-up was the reference standard for the SLNB negative neck. Histopathological examination of sentinel lymph nodes (SLN) consisted of step serial sectioning, haematoxylin-eosin and cytokeratin AE1/3 staining.

Setting: Two comprehensive oncology centres.

Participants: A total of 91 consecutive patients with primary cT1-2N0 OSCC treated by primary resection and neck staging by SLNB procedure between 2008 and 2016.

Main outcome measures: Sensitivity and negative predictive value.

Results: In all cases, SLNs were harvested. A total of 25 (27%) patients had tumour-positive SLNs. The median follow-up was 32 months (range 2-104). Four patients were diagnosed with an isolated regional recurrence in the SLNB negative neck side resulting in an 85% sensitivity and a 94% NPV.

Conclusion: In our cohort, the SLNB detected occult metastases in early OSCC with 85% sensitivity and 94% NPV. This supports that SLNB is a reliable procedure for surgical staging of the neck in case of oral cT1-2N0 SCC.

1 | INTRODUCTION

Regional metastases occur in 23%-37% of the early stage (cT1-2N0) oral squamous cell carcinomas (OSCC).¹⁻³ Lymph node status is an important prognostic factor for outcome and treatment decision-making of head and neck cancer.¹⁻⁸ However, not all metastases are clinically detectable with the current diagnostic modalities.⁹⁻¹¹ Occult metastases are conventionally treated by removal of the lymph nodes by elective neck dissection (END) after research showed higher rates of overall and disease-specific survival compared to a watchful waiting strategy.¹² However, an END has disadvantages: it leads to overtreatment in 63%-77% of the cases and has a risk of postoperative comorbidity (eg shoulder pain, reduced limb movement).¹³ Therefore, there is a need for a better neck staging modality.

The sentinel lymph node biopsy (SLNB) was introduced in oral cavity cancer as a less invasive lymph node staging technique after successful implementation in melanoma and breast cancer.⁵ The limited number of lymph nodes (LN) with the SLNB enables a more meticulous pathological examination incorporating step serial sectioning (SSS) and additional immunohistochemistry (IHC).¹⁴ Recently, Liu and Wang reported a meta-analysis of 3566 early stage OSCC patients from 66 studies with a pooled sensitivity of 87% and negative predictive value (NPV) of 94% for SLNB in detecting occult metastasis.¹⁵ However, many of these studies consist of small cohorts and differ in reference treatment, SLNB localisation technique (eg use of gamma probe, blue dye or single photon emission CT (SPECT-CT)) and pathological work-up (with or without IHC or SSS). Furthermore, several studies provide incomplete clinico-pathological information. This heterogeneity and lack of complete data underline the need for more studies using complete and homogeneous cohorts. The aim of this study was to determine the sensitivity and NPV of the SLNB in detecting occult metastases in a large, well-defined cohort. For this purpose, we used a retrospective cT1-2N0 OSCC cohort of 91 patients all treated by primary surgical resection, neck staging with the SLNB procedure and routine follow-up as reference standard for the SLNB negative neck.

2 | PATIENTS AND METHODS

2.1 | Ethical consideration

Sentinel lymph node biopsy was part of standard treatment and data were retrospectively gathered from existing data sources; therefore, no approval from the hospital research ethics board was required according to the Dutch ethical regulations.^{16,17}

2.2 | Patients and setting

Patients treated at the Oral & Maxillofacial Surgery or Otorhinolaryngology/Head & Neck Surgery departments of the University Medical Center Groningen (UMCG) (n = 83) or the Oral & Maxillofacial

Keypoints

- The sentinel lymph node biopsy detected occult metastases in our cN0 cohort with an 85% sensitivity and a 94% negative predictive value.
- No additional metastases were seen in the neck dissection lymph nodes of patients with micrometastases or isolated tumor cells in the sentinel lymph nodes.
- The sentinel lymph node biopsy reveals unexpected lymphatic drainage patterns and therefore prevents patients for undertreatment of the neck.

Surgery department of the Medical Center Leeuwarden (MCL) (n = 8) between October 2008 and December 2016 were used for analysis. Detailed information about the patient selection and the SLNB procedure are added to this manuscript as Appendix S1.

Briefly, inclusion criteria were as follows: clinically T1-2 and N0 staged OSCC (7th TNM classification); primary treatment by surgical resection and neck staging by SLNB. Clinico-pathological data of the 91 (100%) patients were retrospectively collected from the digital patients files (Table 1). Cases with a positive SNLB underwent a modified radical neck dissection (MRND) during a second surgery. Routine follow-up of the neck was used as reference standard in the SLNB negative patients and consisted of physical examination that was followed by ultrasound fine needle aspiration cytology (USFNAC) in case of enlarged (>1 cm) or otherwise suspicious lymph nodes.

2.3 | Study procedure

The SLNB procedure was described in detail before and was mostly the same in both centres.¹⁸ Lymphoscintigraphy and SPECT/CT scans were made 1 day before surgery. Intraoperatively, SLNs were harvested after gamma probe assisted localisation.¹⁸ SLNs were histopathologically examined by SSS with an interval of 500 μ m and additional pan-cytokeratin antibody (AE 1/3) immunohistochemistry staining. Additional lymph nodes (non-SLNs) were harvested if they blocked the SLN or formed a conglomerate with the SLN.

2.4 | Statistical analysis

IBM SPSS Statistics 23 (Statistical Package for the Social Sciences, Inc., Chicago, IL, USA) was used for analysis. Categorical data are presented as number (n) and their percentages (%). Associations between categorical data were tested with the Fisher's exact or Chi-squared test. Continuous data were tested using the Student's *t* test or the Mann-Whitney *U* test for normally or skewed distributed data, respectively. False negative SLNB patients were defined as patients with isolated regional recurrence in the SLNB negative neck side and were used to calculate the sensitivity and negative predictive value. Significant differences were defined as a *P*-value ≤ 0.05 .

TABLE 1 Patient and tumour demographic characteristics

Demographic characteristics	Overall, n (%)	Histopathological status of SLNB		P value
		pN0, n (%)	pN+, n (%)	
Total	91 (100)	66 (100)	25 (100)	NA
Sex				
Male	43 (48)	32 (48)	11 (44)	.815
Female	48 (52)	34 (52)	14 (56)	
Age at first treatment, y				
Median (IQR)	62 (56-70)	61 (56-71)	64 (57-69)	.996
Tumour location n (%)				
Tongue	52 (57)	35 (53)	17 (68)	.111 ^a
FOM	27 (30)	23 (35)	4 (16)	
Cheek mucosa	8 (9)	5 (8)	3 (12)	
Upper gum	3 (3)	2 (3)	1 (4)	
Lower gum	1 (1)	1 (2)	0 (0)	
cT classification				
cT1	66 (73)	51 (77)	15 (60)	.119
cT2	25 (27)	15 (23)	10 (40)	
pT classification				
pT1	73 (80)	57 (86)	16 (64)	.036
pT2	18 (20)	9 (14)	9 (36)	
SLNB side				
Ipsilateral	57 (63)	40 (61)	17 (68)	.701
Contralateral	1 (1)	1 (2)	0 (0)	
Both sides	33 (36)	25 (38)	8 (32)	
Number of SLNs per patient				
Median (IQR)	3 (2-4)	3 (2-4)	3 (2-4)	.585
Tumour infiltration depth				
<4.59 mm	59 (65)	46 (70)	13 (52)	.142
≥4.59 mm	32 (35)	20 (30)	12 (48)	
Perineural invasion				
Yes	6 (7)	3 (5)	3 (12)	.340
No	85 (93)	63 (95)	22 (88)	
Lymphovascular invasion				
Yes	9 (10)	6 (9)	3 (12)	.702
No	82 (90)	60 (91)	22 (88)	
Tumour border configuration				
Pushing	54 (59)	45 (68)	9 (36)	.008
Infiltrative	37 (41)	21 (32)	16 (64)	
Differentiation grade				
Well	29 (32)	21 (32)	8 (32)	1.000
Moderate	62 (68)	45 (68)	17 (68)	
Follow-up data				
Time in months median (IQR)	32 (21-47)	37 (22-49)	25 (19-33)	.014
Total range	2-104			

(Continues)

TABLE 1 (Continued)

Demographic characteristics	Overall, n (%)	Histopathological status of SLNB		P value
		pN0, n (%)	pN+, n (%)	
Recurrence				
Local/2nd primary	9 (10)	5 (8)	4 (16)	b
Isolated regional rec.	5 (5)	2 (3)	3 (12)	
Dead				
Dead of disease	3 (3)	0 (0)	3 (12)	b
Dead not of disease	7 (8)	6 (9)	1 (4)	

FOM, floor of mouth; IQR, interquartile range; NA, not applicable; pN0, SLNs negative for metastases; pN+, SLNs positive for metastases; Rec, recurrence; SLNB, sentinel lymph node biopsy.

^aTongue vs floor of mouth, other subgroups too small to analyse.

^bGroup too small to analyse.

3 | RESULTS

Sentinel lymph nodes were identified in all 91 cases (100%). In total, 274 SLNs were harvested with a median of 3 (range 1-11) per patient. The results of the SLN procedures are summarised in Table 1. In all patients, at least one SLN was intraoperatively detected. However, in 4 patients (4%), additional hotspots were noticed besides the harvested SLNs on the SPECT-CT without intra-operative detectable radioactive LNs. In 1 of these 4 patients, the harvested SLN was positive and the neck was treated by MRND in a second operation. The other 3 patients were isolated regional recurrence (IRR) free after 10, 11 and 47 months of routine follow-up. In 1 patient with a ventral floor of mouth tumour, only a contralateral SLN was identified. The other patients had ipsilateral (n = 57, 63%) or bilateral (n = 33, 36%) located SLNs.

Positive SLNs were found in 25 (27%) patients. In 1 patient with a 1 mm metastasis in the SLN routine follow-up was chosen instead of a MRND. This patient was still recurrence free after 23 months. In none of the patients with micrometastases or ITCs in the SLN, additional metastases were found in the MRND specimen (Figure 1, Table 2, $P = .024$). Also, none of the 57 non-SLNs harvested during the SLNB were positive. Finally, skip metastases were not seen: all patients with positive SLNs had at least one positive SLN in level I-III. Infiltrative tumour border configuration ($P = .008$) and pT2 tumour stage ($P = .036$) showed an association with lymph node status (Table 1).

3.1 | Follow-up and regional recurrence

Overall the median FU was 32 months (IQR 21-47, Range 2-104, Table 1). All patients with a follow-up <10 months died. In total, 8 (9%) patients of this cohort died. Three patients died of disease, two 10 months and one 21 months after the initial treatment.

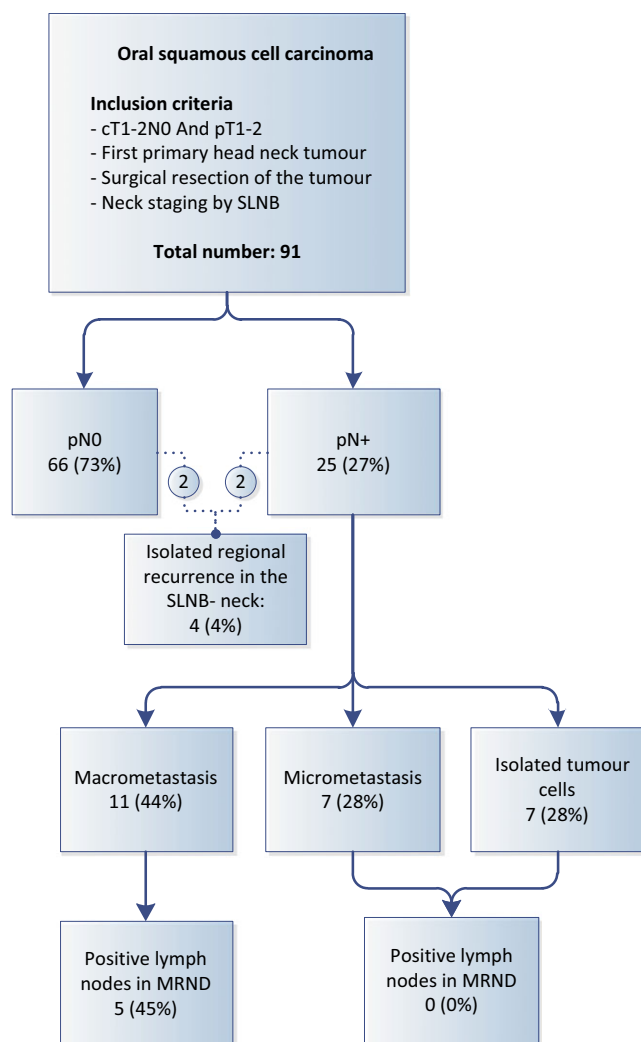

FIGURE 1 Flow chart of the UMCG and MCL cT1-2N0 oral squamous cell carcinoma cohort. In total, 91 patients were used for analysis. A total of 25 patients had metastasis positive SLNB. Two patients with pN0 and 2 patients with pN+ SLNB neck status were diagnosed with isolated regional recurrence in the SLNB negative neck side. MRND, modified radical neck dissection; pN0, All SLNs negative for metastasis; pN+, at least one SLN positive for metastasis; SLNB, sentinel lymph node biopsy

TABLE 2 Association between SLN metastasis size and additional metastases in modified radical neck dissection lymph nodes

SLN status	n (%)	HKD lymph node status		P value
		pN-, n (%)	pN+, n (%)	
Isolated tumour cells	7 (29)	7 (37)	0 (0)	.024
Micrometastases	6 (25)	6 (32)	0 (0)	
Macrometastases	11 (46)	6 (32)	5 (100)	

MRND, modified radical neck dissection; pN0, SLNs negative for metastases; pN+, SLNs positive for metastases; SLN, sentinel lymph node.

Local recurrence and second primary tumours, with or without regional recurrence, were seen in 9 (10%) cases. Isolated regional recurrence was detected in 5 (5%) patients. One of these patients had IRR after a positive SLN and subsequent neck dissection at that

neck side. The other 4 patients were diagnosed with IRR after 4, 6, 9 and 19 months. Their tumour, treatment and recurrence characteristics are shown in Table 3. The first patient had a positive ipsilateral SLN and was 4 months later diagnosed with level I and level II IRRs at the contralateral side. Revision of the SPECT-CT images and the conventional CT images of the IRR did not reveal new insights. The second patient had ipsilateral negative SLNs and was diagnosed with level Ib and level IV IRRs after 9 months. Revision of the SPECT-CT images of this patient showed a lymph node with a diameter of 7 mm without radioactivity just at the inside of the mandibular angle in level Ib. This lymph node was most likely not resected during the SLNB procedure and could be the same as the IRR lymph node. The third patient had a positive contralateral SLN. IRR occurred on the ipsilateral side, which was SLNB negative and was therefore not treated by MRND. Revision of the lymphoscintigraphy images revealed a low signal in level Ib at the ipsilateral side, what might be a missed SLN. The fourth patient had a negative SLN in level II and was diagnosed with IRR in level Ib, both ipsilateral. Revision of the SPECT/CT scan showed a LN within the radioactive hotspot of the floor of mouth tumour of this patient. Most likely, this is the same LN in which the IRR was diagnosed (Figure 2).

Due to the four IRRs, the SLNB detected occult metastases with 85% sensitivity and 94% NPV.

4 | DISCUSSION

4.1 | Synopsis of key findings

In our retrospective cohort of 91 patients treated for cT1-2N0 OSCC, 4 patients developed isolated regional recurrence on the side of a negative SLNB. This resulted in 85% sensitivity and 94% negative predictive value.

4.2 | Comparison to previous studies

The sensitivity and NPV are in agreement with the results of other studies with routine follow-up as a reference: sensitivity range 80%-94% and NPV range 88%-97.5% (number of patients 59-415).^{1,6-8,19} A recent meta-analysis also showed comparable results: sensitivity 87%, NPV 94%.¹⁵ The slightly higher NPV of this cohort compared to these meta-analyses can be explained by the relative short follow-up of some patients in our cohort. Two of the 66 patients (3%) with routine follow-up after a negative SLNB were diagnosed with IRR. This percentage is much lower than the conventional 20% change of having IRR from Weis et al²⁰, which is generally used in literature as threshold to choose between watchful waiting and END. The low percentage IRR indicates the accurate selection of cT1-2N0 patients for neck dissection or routine follow-up by performing a SLNB.

False negativity was defined as patients with IRR in an earlier SLNB negative neck side, regardless of a positive SLNB on the other side of the neck. Four (4%) patients in our cohort were diagnosed with IRR in a SLNB negative side of the neck, which is comparable

TABLE 3 Characteristics of the 4 patients with isolated regional recurrence

Variables	Patients with isolated regional recurrence			
	1	2	3	4
Tumour	Tongue	Cheek mucosa	Tongue	FOM
pT classification	1	1	2	2
Infiltration depth (mm)	8	5.0	3.7	2.7
Border growth	Pushing	Infiltrative	Infiltrative	Infiltrative
Resection margins	Free	Free	Free	Free
Perineural growth or Lympho-/angioinvasion	Yes, both	No	No	No
Differentiation grade	Good	Moderate	Moderate	Moderate
Reresection	Yes	No	No	No
Postoperative radiotherapy	Tumour & Neck	No	No	No
SLNB side	Ipsilateral	Ipsilateral	Both	Both
Positive SLN side	Ipsilateral	NA	Contralateral	NA
MRND side	Ipsilateral	NA	Contralateral	NA
Regional recurrence side	Contralateral	Ipsilateral	Ipsilateral	Ipsilateral
Number of SLNs recurrence side	NA	3	1	1
Number of positive SLNs recurrence side	NA	0	0	0
SLN level recurrence side	NA	Level II	Level II	Level II
Recurrence level	Level I + II	Level Ib + IV	Level Ib, II, IV	Level Ib
Number of LNs (positive/total)	2/44 (ENE+)	6/41	4/46	NA ^a
Maximum diameter regional recurrence metastasis (mm)	25	12	15	13 ^a
Time between 1st treatment and rec. (mo)	4	9.2	5.5	19
Total follow-up (mo)	27	36	9	25
Dead of disease	NA	NA	Yes	NA

ENE, extranodal extension; MRND, modified radical neck dissection; NA, not applicable; SLNB, sentinel lymph node biopsy.

^aThe isolated regional recurrence of patient 4 was not operatively removed; therefore, only clinical data were available.

with other studies.^{6,8} Retrospectively, the reason for missing these regional metastases remains unclear; shine-through phenomenon and aberrant lymphatic drainage due to metastatic tumour in the SLNs might be involved. Another possible explanation might be micrometastases in lymph nodes, other than the SLN (skip metastases).

Other studies reported a lower sensitivity of the SLNB procedure in FOM tumours compared to other oral cavity subsites due to the shine-through phenomenon.^{7,8,21,22} One patient in this study had a

FOM with an IRR resulting in an 80% sensitivity and a 96% NPV for FOM tumours. Retrospectively, this SLNB was overlooked because of this shine-through phenomenon (Figure 2). To overcome shine-through and subsequent regional recurrences, Stoeckli et al²³ proposed a surgical technique with dissection of all the LNs in level I irrespective of the location of the SLNs. Van den Berg et al²⁴ combined the SLNB procedure with radio and fluorescence guidance and found this combination especially helpful in detecting SLNs located close to the primary tumour. Our data support the findings of the

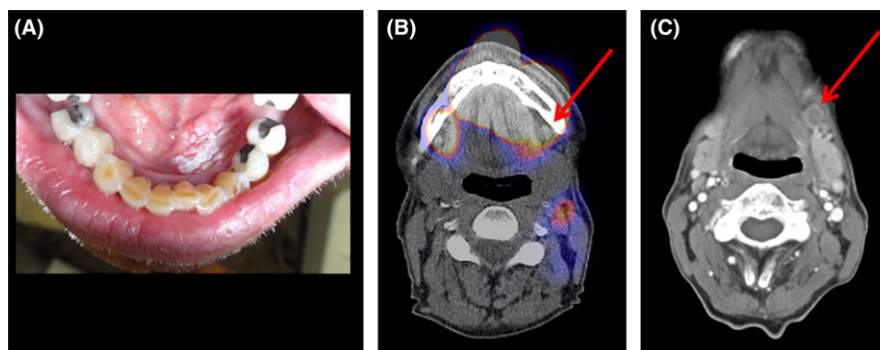

FIGURE 2 Shine-through phenomenon example. Patient with floor of mouth tumour on the left side closes the midline (A), with a lymph node within the tumour hotspot (B) and an isolated regional recurrence after 19 mo (C)

previously mentioned studies^{23,24} that patients with primary tumours adjacent to level I could benefit from additional techniques besides the SLNB procedure alone.

The upstaging rate in this study (27%) is in agreement with the literature; 23%-37%.^{1,2,7,8} We found no additional metastasis in the MRND lymph nodes after a SLNB positive for ITCs or micrometastases. Recently, den Toom et al reported that the ratio of positive vs negative SLNs and the size of the tumour in the SLN possibly could be predictive factors for non-SLN metastasis in SLN positive patients. However, their analysis was underpowered due to the use of the ITC, micro- and macrometastasis classification in just a few SLNB studies.²⁵ No additional metastasis in ITC or micrometastasis SLN positive patients could be the reason why Liu and Wang et al¹⁵ concluded in their meta-analysis that SSS is not necessary for SLN assessment. Despite the lack of impact of the SSS on the IRR rate, in agreement with den Toom and our data presented in this paper, SLN metastasis size might be used to select patients for routine follow-up instead of MRND.⁸ Besides the SSS itself, also the step interval size could be discussed. After the second international conference on SLNB, intervals of 150 μ m were recommended.²⁶ As was reported earlier for breast cancer, Jefferson et al suggested that SSS intervals of 2 mm are thin enough to detect micrometastasis.^{27,28} In this study, intervals of 500 μ m were used, because our head and neck SCC protocol was adapted from our vulvar SCC SLNB protocol. This is a protocol we have much experience with and has shown to provide accurate staging of vulvar SCC in our centre.²⁹⁻³¹ Besides this, the accuracy we found is comparable to that of most head and neck SLNB studies.¹⁵ Moreover, the ITC, micro- and macrometastasis ratio is comparable with other studies, indicating that we did not miss ITCs using this protocol. We therefore assume that this protocol has not influenced our results. However, we propose to continue SSS and classification of SLN metastasis size according to Hermanek, until well powered studies have defined the clinical impact of the SLN metastasis size.³² Afterwards, further research is needed to reach consensus about minimal interval thickness for SSS to detect these metastases with clinical impact.

Thirty-three patients had SLNs on both sides of the neck, also in cases with lateralised border of tongue tumours. Moreover, 1 patient did not show ipsilateral lymphatic drainage patterns, but instead showed a negative contralateral SLN. This patient did not develop IRR at either side within 34 months follow-up. These 34 (37%) patients showed the advantage of detecting unexpected drainage patterns with the SLNB procedure and were thereby prevented from undertreatment.

Despite the good accuracy of the SLNB procedure, improvements might be made for the clinical negative neck. For example, in our centres, the use of blue dye has been abandoned, because it blurred surgical tumour resection margins preoperatively. A disadvantage of the SLNB procedure is the second operation for the MRND after a positive SLNB. Especially in frail elderly or patients with multiple comorbidities, a second operation with general anaesthesia is undesirable due to a higher complication and mortality chance.³³ Moreover, in all positive cases, scar tissue makes the neck

dissection surgery more challenging in the SLN levels. To avoid repeat surgery, the possibility of intraoperatively staging of SLNs with frozen sections has been studied.³⁴ However, frozen sections have a substantial false negative rate; therefore, frozen sections of the SLNs are not applied in our centres. Also, a substantial amount of the SLN is lost for the FFPE sections and thereby increasing the risk of missing ITCs and micrometastases.³⁴

In an ideal situation, patients at high risk of lymph node metastases are preoperatively selected for MRND or watchful waiting. In the current study, an infiltrative tumour border configuration or a pT2 tumour was significantly associated with more regional metastases. Our research group reported earlier infiltration depth and lymphovascular invasion as independent predictors for nodal status in pT1-2N0 and N-status determination by routine HKD and watchful waiting.³⁵ These markers are not associated with positive lymph nodes in this study. The lack of significance could be explained by the difference in patient selection between the mentioned study by Melchers (cN0 and cN+) and this study (cN0).³⁵ Therefore, the SLNB procedure is still more accurate in detecting occult metastasis in cT1-2N0 OSCC than the current clinical and pathological markers. In addition, it would be interesting to study the prognostic value of OSCC lymph node status associated biological markers such as WISP1, RAB25 or EpCAM in cT1-2N0 OSCC SLNB staged patients.³⁶⁻³⁸

4.3 | Study limitations

Limitation of this study is that the SLNB procedure was not part of the standard workflow for cT1-2N0 OSCC patients in the first years after introduction. If we analyse the accuracy without the 6 patients from this period, the sensitivity and NPV are still 85% and 94% respectively.

5 | CONCLUSION

In this retrospective well-defined cohort consisting of 91 patients, we showed that the sentinel lymph node biopsy is an accurate diagnostic technique in detecting occult metastases in cT1-2N0 OSCC and is a safe and reliable alternative to an END or watchful waiting.

ACKNOWLEDGEMENT

None declared.

CONFLICT OF INTEREST

None declared.

ORCID

K. Boeve  <http://orcid.org/0000-0003-1290-531X>

REFERENCES

- Schilling C, Stoeckli SJ, Haerle SK, et al. Sentinel European Node Trial (SENT): 3-year results of sentinel node biopsy in oral cancer. *Eur J Cancer*. 2015;51:2777-2784.
- Brogli MA, Haile SR, Stoeckli SJ. Long-term experience in sentinel node biopsy for early oral and oropharyngeal squamous cell carcinoma. *Ann Surg Oncol*. 2011;18:2732-2738.
- Ganly I, Patel S, Shah J. Early stage squamous cell cancer of the oral tongue—clinicopathologic features affecting outcome. *Cancer*. 2012;118:101-111.
- Larsen SR, Johansen J, Sorensen JA, Kroghdahl A. The prognostic significance of histological features in oral squamous cell carcinoma. *J Oral Pathol Med*. 2009;38:657-662.
- de Bree R, Nieweg OE. The history of sentinel node biopsy in head and neck cancer: from visualization of lymphatic vessels to sentinel nodes. *Oral Oncol*. 2015;51:819-823.
- Pedersen NJ, Jensen DH, Hedback N, et al. Staging of early lymph node metastases with the sentinel lymph node technique and predictive factors in T1/T2 oral cavity cancer: a retrospective single-center study. *Head Neck*. 2016;38(Suppl 1):E1033-E1040.
- Flach GB, Bloemena E, Klop WM, et al. Sentinel lymph node biopsy in clinically N0 T1-T2 staged oral cancer: the Dutch multicenter trial. *Oral Oncol*. 2014;50:1020-1024.
- Den Toom IJ, Heuveling DA, Flach GB, et al. Sentinel node biopsy for early-stage oral cavity cancer: the VU University Medical Center experience. *Head Neck*. 2015;37:573-578.
- van den Brekel MW, Castelijns JA, Stel HV, Golding RP, Meyer CJ, Snow GB. Modern imaging techniques and ultrasound-guided aspiration cytology for the assessment of neck node metastases: a prospective comparative study. *Eur Arch Otorhinolaryngol*. 1993;250:11-17.
- Schoder H, Carlson DL, Kraus DH, et al. 18F-FDG PET/CT for detecting nodal metastases in patients with oral cancer staged N0 by clinical examination and CT/MRI. *J Nucl Med*. 2006;47:755-762.
- Woolgar JA, Beirne JC, Vaughan ED, Lewis-Jones HG, Scott J, Brown JS. Correlation of histopathologic findings with clinical and radiologic assessments of cervical lymph-node metastases in oral cancer. *Int J Oral Maxillofac Surg*. 1995;24(1 Pt 1):30-37.
- D'Cruz AK, Vaish R, Kapre N, et al. Elective versus therapeutic neck dissection in node-negative oral cancer. *N Engl J Med*. 2015;373:521-529.
- Teymoortash A, Hoch S, Eivazi B, Werner JA. Postoperative morbidity after different types of selective neck dissection. *Laryngoscope*. 2010;120:924-929.
- Chone CT, Anitelli MB, Magalhaes RS, et al. Impact of immunohistochemistry in sentinel lymph node biopsy in head and neck cancer. *Eur Arch Otorhinolaryngol*. 2013;270:313-317.
- Liu M, Wang SJ, Yang X, Peng H. Diagnostic efficacy of sentinel lymph node biopsy in early oral squamous cell carcinoma: a meta-analysis of 66 studies. *PLoS ONE*. 2017;12:e0170322.
- Dutch Central Committee on Research Involving Human Subjects. <http://www.ccmo.nl/en/non-wmo-research>. Accessed August 11, 2017.
- Dutch guideline head and neck cancer 2014. <https://www.nvmka.nl/sites/www.nvmka.nl/files/Richtlijn%20Hoofd-halstumoren%202015.pdf>. Accessed March 30, 2017.
- Boeve K, Schepman KP, Vegt BV, et al. Lymphatic drainage patterns of oral maxillary tumors: approachable locations of sentinel lymph nodes mainly at the cervical neck level. *Head Neck*. 2017;39:486-491.
- Pezier T, Nixon IJ, Gurney B, et al. Sentinel lymph node biopsy for T1/T2 oral cavity squamous cell carcinoma—a prospective case series. *Ann Surg Oncol*. 2012;19:3528-3533.
- Weiss MH, Harrison LB, Isaacs RS. Use of decision analysis in planning a management strategy for the stage N0 neck. *Arch Otolaryngol Head Neck Surg*. 1994;120:699-702.
- Alkureishi LW, Ross GL, Shoaib T, et al. Sentinel node biopsy in head and neck squamous cell cancer: 5-year follow-up of a European multicenter trial. *Ann Surg Oncol*. 2010;17:2459-2464.
- Civantos FJ, Zitsch RP, Schuller DE, et al. Sentinel lymph node biopsy accurately stages the regional lymph nodes for T1-T2 oral squamous cell carcinomas: results of a prospective multi-institutional trial. *J Clin Oncol*. 2010;28:1395-1400.
- Stoeckli SJ, Huebner T, Huber GF, Brogli MA. Technique for reliable sentinel node biopsy in squamous cell carcinomas of the floor of mouth. *Head Neck*. 2016;38:1367-1372.
- van den Berg NS, Brouwer OR, Klop WM, et al. Concomitant radio- and fluorescence-guided sentinel lymph node biopsy in squamous cell carcinoma of the oral cavity using ICG-(99 m)Tc-nanocolloid. *Eur J Nucl Med Mol Imaging*. 2012;39:1128-1136.
- Den Toom IJ, Bloemena E, van Weert S, Karagozoglu KH, Hoekstra OS, de Bree R. Additional non-sentinel lymph node metastases in early oral cancer patients with positive sentinel lymph nodes. *Eur Arch Otorhinolaryngol*. 2017;274:961-968.
- Stoeckli SJ, Pfaltz M, Ross GL, et al. The second international conference on sentinel node biopsy in mucosal head and neck cancer. *Ann Surg Oncol*. 2005;12:919-924.
- Jefferson GD, Sollaccio D, Gomez-Fernandez CR, Civantos F Jr. Evaluation of immunohistochemical fine sectioning for sentinel lymph node biopsy in oral squamous cell carcinoma. *Otolaryngol Head Neck Surg*. 2011;144:216-219.
- Bell RB, Markiewicz MR, Dierks EJ, Gregoire CE, Rader A. Thin serial step sectioning of sentinel lymph node biopsy specimen may not be necessary to accurately stage the neck in oral squamous cell carcinoma. *J Oral Maxillofac Surg*. 2013;71:1268-1277.
- Te Grootenhuys NC, van der Zee AG, van Doorn HC, et al. Sentinel nodes in vulvar cancer: long-term follow-up of the GROningen International Study on Sentinel nodes in Vulvar cancer (GROINSS-V) I. *Gynecol Oncol*. 2016;140:8-14.
- Slomovitz BM, Coleman RL, Oonk MH, van der Zee A, Levenback C. Update on sentinel lymph node biopsy for early-stage vulvar cancer. *Gynecol Oncol*. 2015;138:472-477.
- Van der Zee AG, Oonk MH, De Hullu JA, et al. Sentinel node dissection is safe in the treatment of early-stage vulvar cancer. *J Clin Oncol*. 2008;26:884-889.
- Hermanek P, Hutter RV, Sobin LH, Wittekind C. International Union against cancer. Classification of isolated tumor cells and micrometastasis. *Cancer*. 1999;86:2668-2673.
- Turrentine FE, Wang H, Simpson VB, Jones RS. Surgical risk factors, morbidity, and mortality in elderly patients. *J Am Coll Surg*. 2006;203:865-877.
- Melkane AE, Mamelle G, Wycisk G, et al. Sentinel node biopsy in early oral squamous cell carcinomas: a 10-year experience. *Laryngoscope*. 2012;122:1782-1788.
- Melchers LJ, Schuurin E, van Dijk BA, et al. Tumour infiltration depth ≥ 4 mm is an indication for an elective neck dissection in pT1cN0 oral squamous cell carcinoma. *Oral Oncol*. 2012;48:337-342.
- Clausen MJ, Melchers LJ, Mastik MF, et al. RAB25 expression is epigenetically downregulated in oral and oropharyngeal squamous cell carcinoma with lymph node metastasis. *Epigenetics*. 2016;11:653-663.
- Clausen MJ, Melchers LJ, Mastik MF, et al. Identification and validation of WISP1 as an epigenetic regulator of metastasis in oral squamous cell carcinoma. *Genes Chromosom Cancer*. 2016;55:45-59.

38. van der Gun BT, Melchers LJ, Ruiters MH, de Leij LF, McLaughlin PM, Rots MG. EpCAM in carcinogenesis: the good, the bad or the ugly. *Carcinogenesis*. 2010;31:1913-1921.

SUPPORTING INFORMATION

Additional Supporting Information may be found online in the supporting information tab for this article.

How to cite this article: Boeve K, Schepman KP, Schuurung E, et al. High sensitivity and negative predictive value of sentinel lymph node biopsy in a retrospective early stage oral cavity cancer cohort in the Northern Netherlands. *Clin Otolaryngol*. 2018;43:1080-1087. <https://doi.org/10.1111/coa.13107>