

## University of Groningen

### Imaging infective endocarditis

Gomes, Anna; van Geel, Peter Paul; Santing, Michiel; Prakken, Niek H J; Ruis, Mathilde L; van Assen, Sander; Slart, Riemer H J A; Sinha, Bhanu; Glaudemans, Andor W J M

*Published in:*  
Journal of Nuclear Cardiology

*DOI:*  
[10.1007/s12350-018-1383-8](https://doi.org/10.1007/s12350-018-1383-8)

**IMPORTANT NOTE:** You are advised to consult the publisher's version (publisher's PDF) if you wish to cite from it. Please check the document version below.

*Document Version*  
Publisher's PDF, also known as Version of record

*Publication date:*  
2020

[Link to publication in University of Groningen/UMCG research database](#)

*Citation for published version (APA):*

Gomes, A., van Geel, P. P., Santing, M., Prakken, N. H. J., Ruis, M. L., van Assen, S., Slart, R. H. J. A., Sinha, B., & Glaudemans, A. W. J. M. (2020). Imaging infective endocarditis: Adherence to a diagnostic flowchart and direct comparison of imaging techniques. *Journal of Nuclear Cardiology*, 27(2), 592-608. <https://doi.org/10.1007/s12350-018-1383-8>

#### Copyright

Other than for strictly personal use, it is not permitted to download or to forward/distribute the text or part of it without the consent of the author(s) and/or copyright holder(s), unless the work is under an open content license (like Creative Commons).

The publication may also be distributed here under the terms of Article 25fa of the Dutch Copyright Act, indicated by the "Taverne" license. More information can be found on the University of Groningen website: <https://www.rug.nl/library/open-access/self-archiving-pure/taverne-amendment>.

#### Take-down policy

If you believe that this document breaches copyright please contact us providing details, and we will remove access to the work immediately and investigate your claim.

*Downloaded from the University of Groningen/UMCG research database (Pure): <http://www.rug.nl/research/portal>. For technical reasons the number of authors shown on this cover page is limited to 10 maximum.*

# Imaging infective endocarditis: Adherence to a diagnostic flowchart and direct comparison of imaging techniques

Anna Gomes, MD, PhD,<sup>a</sup> Peter Paul van Geel, MD, PhD,<sup>b</sup> Michiel Santing, MD,<sup>c</sup> Niek H. J. Prakken, MD, PhD,<sup>c</sup> Mathilde L. Ruis, BSc,<sup>a,d</sup> Sander van Assen, MD, PhD,<sup>e</sup> Riemer H. J. A. Slart, MD, PhD,<sup>f,g</sup> Bhanu Sinha, MD, PhD,<sup>a</sup> and Andor W. J. M. Glaudemans, MD, PhD<sup>f</sup>

<sup>a</sup> Department of Medical Microbiology, University of Groningen, University Medical Center Groningen, Groningen, The Netherlands

<sup>b</sup> Department of Cardiology, University of Groningen, University Medical Center Groningen, Groningen, The Netherlands

<sup>c</sup> Department of Radiology, University of Groningen, University Medical Center Groningen, Groningen, The Netherlands

<sup>d</sup> Carl von Ossietzky University Oldenburg, Oldenburg, Germany

<sup>e</sup> Department of Internal Medicine, Infectious Diseases, Treant Care Group, Hoogeveen, The Netherlands

<sup>f</sup> Department of Nuclear Medicine & Molecular Imaging, University of Groningen, University Medical Center Groningen, Groningen, The Netherlands

<sup>g</sup> Department of Biomedical Photonic Imaging, TechMed Centre, University of Twente, Enschede, The Netherlands

Received May 18, 2018; accepted Jul 17, 2018

doi:10.1007/s12350-018-1383-8

**Background.** Multimodality imaging is recommended to diagnose infective endocarditis. Value of additional imaging to echocardiography in patients selected by a previously proposed flowchart has not been evaluated.

**Methods.** An observational single-center study was performed. Adult patients suspected of endocarditis/device infection were prospectively and consecutively enrolled from March 2016 to August 2017. Adherence to a diagnostic imaging-in-endocarditis-flowchart was evaluated in 176 patients. Imaging techniques were compared head-to-head in 46 patients receiving echocardiography (transthoracic plus transesophageal), multi-detector computed tomography angiography (MDCTA), and <sup>18</sup>F-fluorodeoxyglucose positron emission tomography (FDG-PET/CT).

**Results.** 69% of patients (121/176) adhered to the flowchart. Sensitivity of echocardiography, MDCTA, FDG-PET/CT in patients without prosthesis was 71%, 57%, 29% (86% when combined), while specificity was 100%, 75%, 100%, respectively. Sensitivity in patients with prosthesis was 75%, 75%, 83%, respectively (100% when combined), while specificity was 86%

The authors of this article have provided a PowerPoint file, available for download at SpringerLink, which summarises the contents of the paper and is free for re-use at meetings and presentations. Search for the article DOI on SpringerLink.com

**Electronic supplementary material** The online version of this article (<https://doi.org/10.1007/s12350-018-1383-8>) contains supplementary material, which is available to authorized users.

**Funding** This study was funded by INTERREG project EurHealth-IHealth (Project Number 202085).

Reprint requests: Anna Gomes, MD, PhD, Departments of Medical Microbiology, University of Groningen, University Medical Center Groningen, Hanzeplein 1 (HPC:EB80), 9713GZ Groningen, The Netherlands; [a.gomes@umcg.nl](mailto:a.gomes@umcg.nl)

1071-3581/\$34.00

Copyright © 2018 The Author(s)

for all three modalities. Echocardiography performed best in the assessment of vegetations, morphological valve abnormalities/dehiscence, septum defects, and fistula formation. MDCTA performed best in the assessment of abscesses and ventricular assist device infection. FDG-PET/CT performed best in the assessment of cardiac device infection, extracardiac infectious foci, and alternative diagnoses.

**Conclusions.** This study demonstrates that the evaluated imaging-in-endocarditis-flowchart is applicable in daily clinical practice. Echocardiography, MDCTA, and FDG-PET/CT provide relevant complementary diagnostic information, particularly in patients with intracardiac prosthetic material. (J Nucl Cardiol 2018)

**Key Words:** Echo • CT • PET • valvular heart disease • infection • diagnostic and prognostic application

#### Abbreviations

ECG	Electrocardiogram
ESC	European Society of Cardiology
FDG-PET/CT	<sup>18</sup> F-fluorodeoxyglucose positron emission tomography/computed tomography
ICD	Implantable cardioverter defibrillator
LVAD	Left ventricular assist device
MDCTA	Multi-detector computed tomography angiography
NVE	Native valve endocarditis
PVE	Prosthetic valve endocarditis
TEE	Transoesophageal echocardiography
TTE	Transthoracic echocardiography

## INTRODUCTION

Infective endocarditis is a life-threatening disease.<sup>1</sup> Mortality rates are 15% to 20% during the acute phase and 40% within 1 year.<sup>1,2</sup> Neither the mortality of endocarditis nor its incidence decreased in the past 30 years.<sup>3</sup> Currently, the incidence of important risk factors is increasing, e.g., aging population, implantation of intracardiac prosthetic material, and healthcare contact.<sup>4–9</sup>

Early and accurate diagnosis of endocarditis is crucial, because delay in adequate treatment impairs outcome.<sup>10,11</sup> However, coming to a diagnosis is often difficult and requires a multidisciplinary collaborative approach. Therefore, the clinical diagnosis of endocarditis in everyday practice is based on probability criteria that allow for standardization (European Society of Cardiology [ESC] 2015 modified criteria).<sup>12</sup>

The former (modified Duke) criteria still bear a high degree of diagnostic uncertainty regarded as suboptimal,

in particular in patients with intracardiac prosthetic material.<sup>12–15</sup> Therefore, newer imaging techniques, in addition to echocardiography, are now part of the diagnostic workup for endocarditis.<sup>12</sup> These techniques include computed tomography (CT), <sup>18</sup>F-fluorodeoxyglucose positron emission tomography/low-dose CT (FDG-PET/CT), and leukocyte scintigraphy with single-photon emission computed tomography/low-dose CT.

Recently, we published a systematic literature review on the diagnostic value of these newer imaging techniques in endocarditis/device infection, and proposed a diagnostic flowchart (Figure 1)<sup>16</sup>. We hypothesized that this flowchart is applicable in clinical practice. In this study, we evaluated the adherence of all included patients to this flowchart after its implementation in an academic medical center. The available data on prospective head-to-head comparison of imaging techniques in diagnosing endocarditis/device infection is scarce.<sup>16–18</sup> We hypothesized that echocardiography, FDG-PET/CT and electrocardiogram (ECG)-gated multi-detector CT angiography (MDCTA) provide complementary diagnostic information in suspected endocarditis/device infection if their performance is indicated by the flowchart. We compared the accuracy of these techniques head-to-head in a subset of patients referred for all these imaging techniques.

## MATERIAL AND METHODS

### Study Design, Subjects

We performed a prospective observational monocenter study in an academic hospital. The study was approved by the institutional review board (METc2016/045) and subjects signed informed consent. From March 2016 to August 2017 all adult patients presenting with a suspicion of endocarditis/device infection according to “the British Society for Antimicrobial Chemotherapy criteria”<sup>19</sup> were consecutively enrolled

**Table 1.** Data of included patients for evaluation of the adherence to the imaging-in-endocarditis-flowchart (n = 176)

<b>N = 176</b>	<b>No intracardiac prosthetic material</b>	<b>Intracardiac prosthetic material</b>	<b>Total</b>
Included patients	100	76	176
<i>n = 105 males (60%), mean age 64 years [18-95], n = 28 deceased (16%)</i>			
Intracardiac prosthetic material	N/A	76 (100%)	76 (43%)
Valvuloplasty		9 (12%)	9 (5%)
Prosthetic valve (sole)		37 (49%)	37 (21%)
Bentall procedure		8 (11%)	8 (5%)
Pacemaker/ICD		22 (29%)	22 (13%)
LVAD		6 (8%)	6 (3%)
Patch		3 (4%)	3 (2%)
TTE, n (%)	95 (95%)	71 (93%)	166 (94%)
TEE, n (%)	67 (67%)	52 (68%)	119 (68%)
FDG-PET/CT			
Total, n (%)	70 (70%)	49 (64%)	119 (68%)
Cardiac*, n (%)	57 (57%)	45 (59%)	102 (58%)
MDCTA, n (%)	36 (36%)	31 (41%)	67 (38%)
Imaging workup according to flowchart, n (%)	77 (77%)*	44 (59%)*	121 (69%)
<i>n = 71 males (59%), mean age 65 years [20-95], n = 25 deceased (21%), mean hospital stay 56 days [0-94]</i>			
Imaging workup not according to flowchart, n (%)	23 (23%)*	32 (41%)*	55 (31%)
<i>n = 33 males (60%), mean age 61 years [18-84], n = 3 deceased (5%), mean hospital stay 33 days [12-94]</i>			
Head-to-head comparison	27 (27%)	19 (25%)	46 (26%)
<i>n = 27 males (59%), mean age 66 years [27-95], n = 5 deceased (11%)</i>			
Deceased, n (%)	15 (15%)	13 (17%)	28 (16%)

*Deceased*, patient deceased after median follow-up time of 7 months [range 0-15]; *ICD*, implantable cardioverter defibrillator; *LVAD*, left ventricular assist device; *MDCTA*, electrocardiogram-gated multidetector computed tomography angiography; *n*, number of patients; *N/A*, not applicable; *FDG-PET/CT total*, <sup>18</sup>F-fluorodeoxyglucose positron emission tomography with low-dose computed tomography for attenuation correction; *FDG-PET/CT cardiac\**, good quality PET for cardiac evaluation performed after adequate patient preparation with 24 hour low-carbohydrate, fat-allowed diet and ≥ 6 hour fasting before the scan; *SD*, standard deviation; *TEE*, transesophageal echocardiography; *TTE*, transthoracic echocardiography

\*Difference of  $P < 0.05$  between the patients with and without intracardiac prosthetic material

for the flowchart evaluation (Table 1, Figure 2). The inclusion of patients started after the implementation of the flowchart in our hospital protocol for infective endocarditis. Patients receiving FDG-PET/CT, MDCTA, transthoracic (TTE), and transoesophageal (TEE) echocardiography were included in a head-to-head comparison of imaging accuracy for infective endocarditis and/or infection of any component of intracardiac prosthetic material. Patients were treated according to current guidelines<sup>12,19,20</sup> and expert opinion.

### Intracardiac Prosthetic Material

Included prosthesis were valve plasty, biological or mechanical prosthetic valve (sole valve or valve with vascular prosthetic graft), pacemaker, implantable cardioverter

defibrillator (ICD), left ventricular assist device (LVAD), and patches to close cardiac defects.

### Reference Standard

The final diagnosis of endocarditis/device infection was established by expert clinical judgement in a multidisciplinary team of endocarditis specialists having access to all available clinical information during hospital admission (with initial interpretation) and follow-up of at least 2 months. The core team consisted of infectious diseases specialists, medical microbiologists, and cardiologists. Guiding in decision making were the ESC 2015 modified criteria,<sup>12</sup> but ultimately decisive was the complete clinical evaluation and final post-hoc judgement by the expert team.



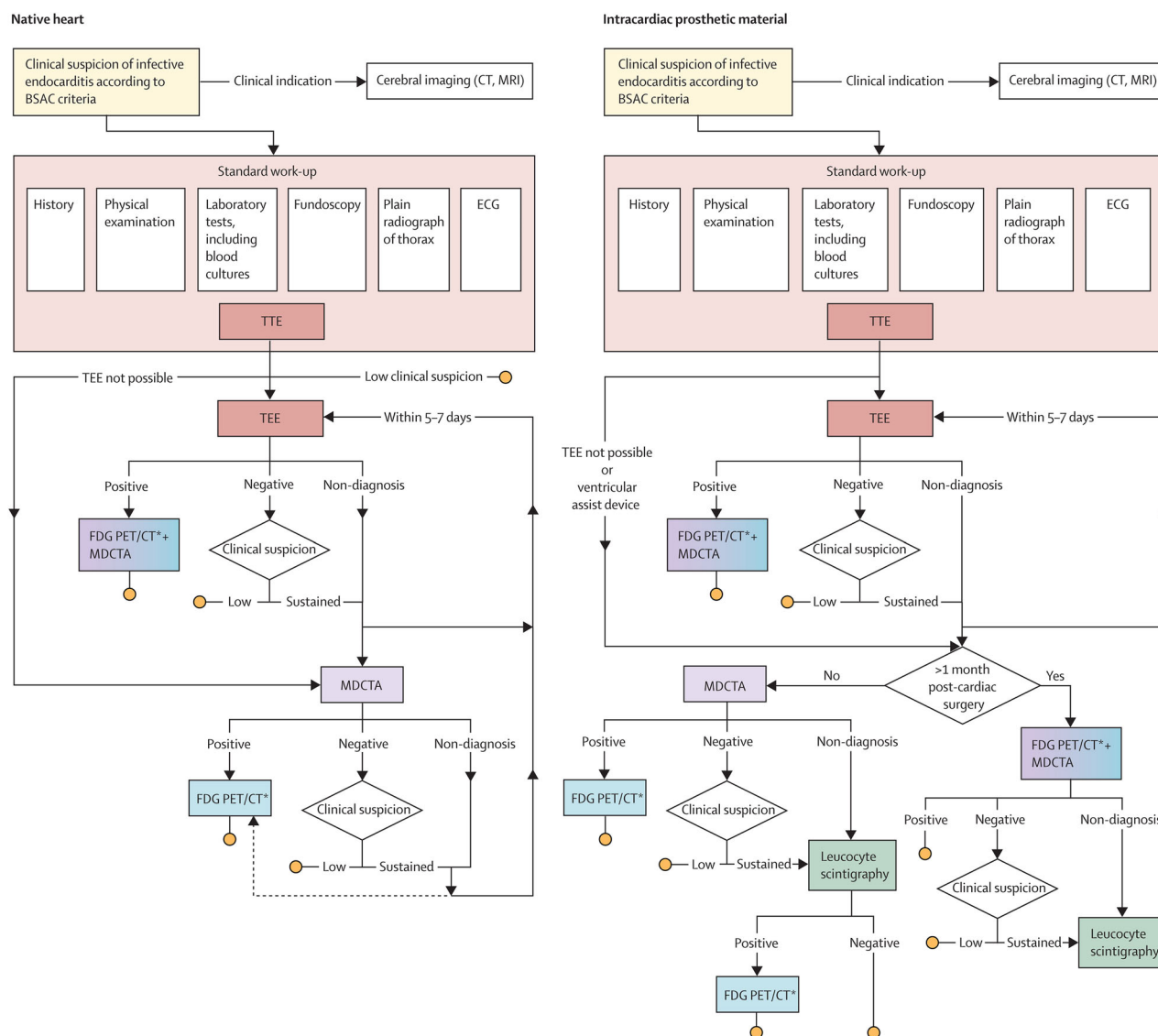

**Figure 1.** Diagnostic imaging-in-endocarditis-flowchart<sup>16</sup>. Reprinted from The Lancet Infectious Diseases, 17(1), Gomes A, Glaudemans AW, Touw DJ, van Melle JP, Willems TP, Maass AH et al., Diagnostic value of imaging in infective endocarditis: a systematic review, e1–e14, Copyright (2017), with permission from Elsevier.

## Flowchart Adherence

The rating, whether the imaging workup for each patient adhered to the imaging-in-endocarditis-flowchart or not, was determined by expert clinical judgement according to the following rules: (1) the need to perform additional imaging mainly depended on the persistent suspicion of endocarditis/device infection and the existence of a plausible alternative working diagnosis. Following the diagnostic flowchart does not necessarily mean that all of the included imaging techniques needed to be performed; (2) if a technique could not be performed due to contraindications, but the rest of the flowchart was followed, this was regarded as “according to the flowchart”; and (3) if not all planned techniques were

performed because a plausible alternative working diagnosis was identified during the diagnostic process, this was regarded as “according to the flowchart”.

## Echocardiography

TTE and TEE were performed according to current guidelines.<sup>14</sup> Findings that were regarded compatible with a diagnosis of endocarditis/device infection included vegetations, destructive lesions provoking valve aneurysm, perforation, prolapse, chordae or papillary muscle rupture, abscess, pseudoaneurysm, and/or fistula formation. Complications regarded indicative for endocarditis included severe valve regurgitation.



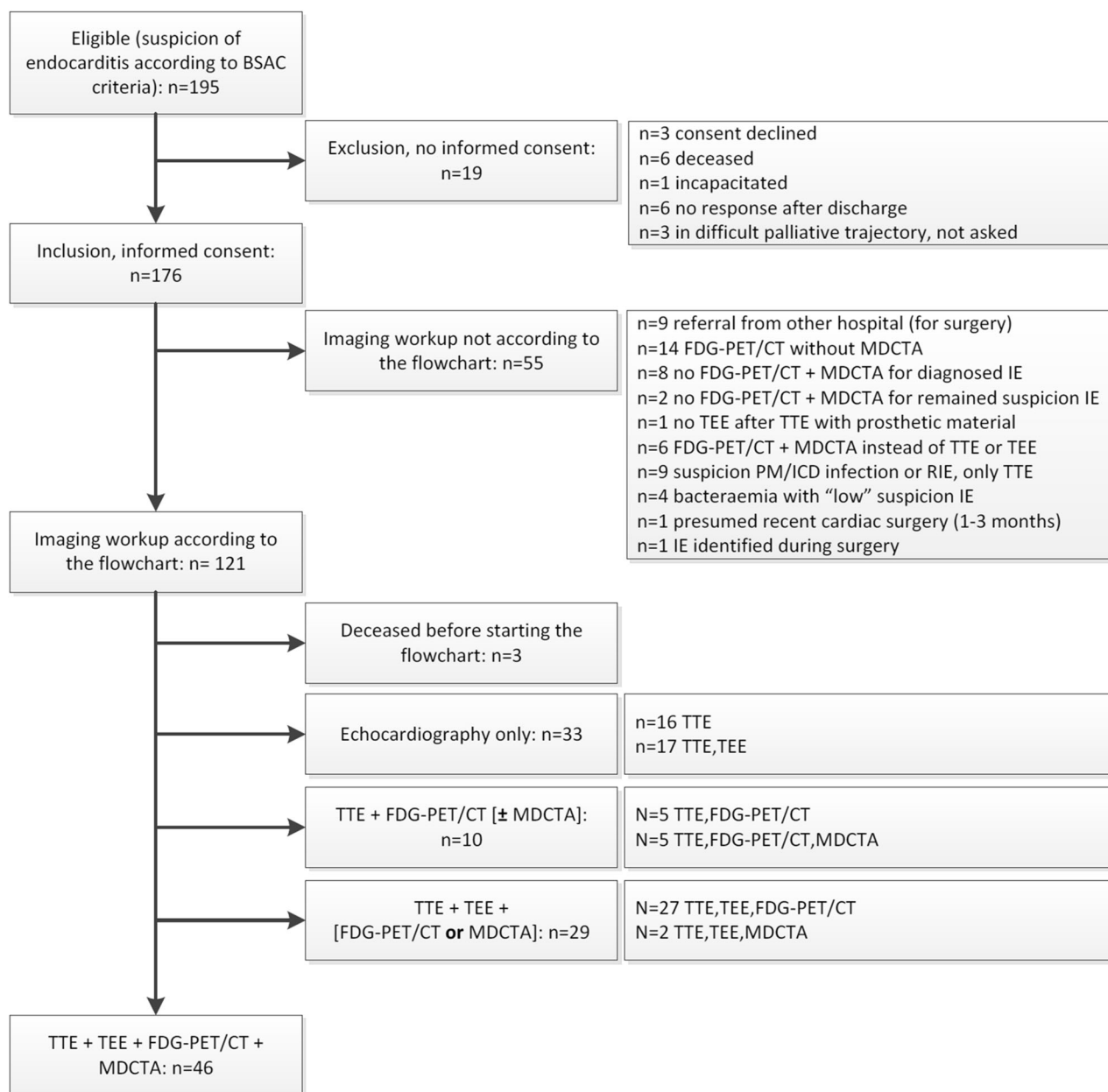

**Figure 2.** Flow of patients. *BSAC*, British Society for Antimicrobial Chemotherapy; *ICD*, implantable cardioverter defibrillator; *IE*, infective endocarditis; *MDCTA*, multi-detector computed tomography angiography; *PET*,  $^{18}\text{F}$ -fluorodeoxyglucose positron emission tomography/low-dose CT; *PM*, pacemaker; *RIE*, right-sided endocarditis; *TEE*, transesophageal; *TTE*, transthoracic echocardiography.

## MDCTA

MDCTA was performed on the same camera system as used for FDG-PET/CT (one-stop-shop principle) after intravenous Iomeron 350 contrast infusion (flow of 4 cc/seconds; volume individually adjusted based on duration of scanning and interscan delay; estimated effective dose of 3 to 10 mSv). Retrospective ECG-gating at 30% to 70% was used. Subsequently, all

anonymized scans were analyzed individually, separately and independently by two readers (MS, NHJP) who were blinded for all clinical information. A locally applied, predefined scoring system for the assessment of CTA was used for findings consistent with endocarditis/device infection. These signs included vegetations, destructive lesions provoking valve aneurysm, perforation, prolapse, chordae or papillary muscle rupture,

**Table 2.** Data of patients included for a head-to-head analysis of imaging techniques (n = 46)

<b>N = 46</b>	<b>No intracardiac prosthetic material</b>	<b>Intracardiac prosthetic material</b>
Patients	27	19
Intracardiac prosthetic material	N/A	19 (100%)
Valvuloplasty	N/A	3 (16%)
Prosthetic valve	N/A	12 (63%)
Biological		8 (42%)
Mechanical		2 (11%)
Bio-Bentall		1 (5%)
Mechano-Bentall		1 (5%)
Pacemaker/ICD	N/A	3 (16%)
LVAD	N/A	2 (11%)
Patch	N/A	2 (11%)
Time since cardiothoracic surgery, median [range]	N/A	2.9 years [9 days–8.4 years]
TTE/TEE positive, n (%)	5 (19%)*	10 (53%)*
MDCTA positive, n (%)	9 (33%)	10 (53%)
FDG-PET/CT positive, n (%)		
Cardiac	2 (7%)*	11 (58%)*
Extracardiac	21 (78%)	13 (68%)
Final diagnosis endocarditis/device infection, n (%)	7 (26%)*	12 (63%)*

*Final diagnosis*, patient diagnosed during expert team meeting after a median follow-up time of 6 months [range 2–17]; *ICD*, implantable cardioverter defibrillator; *LVAD*, left ventricular assist device; *MDCTA*, electrocardiogram-gated multidetector computed tomography angiography; *n*, number of patients; *N/A*, not applicable; *FDG-PET/CT extracardiac*, <sup>18</sup>F-fluorodeoxyglucose positron emission tomography with low-dose computed tomography for attenuation correction; *FDG-PET/CT cardiac*, good quality PET for cardiac evaluation performed after adequate patient preparation with 24 hour low-carbohydrate, fat-allowed diet and ≥ 6 hour fasting before the scan; *TEE*, transesophageal echocardiography; *TTE*, transthoracic echocardiography. \*Difference of  $P < 0.05$  between the patients with and without intracardiac prosthetic material

abscess, pseudoaneurysm, and/or fistula formation. Any inconsistencies were resolved in consensus. The final diagnosis was reported as either “positive” or “negative”, but in some cases both readers indicated that additional information was necessary and these scans were additionally classified as “possible”.

## FDG-PET/CT

FDG-PET/CT was performed with the same camera system as used for MDCTA (one-stop-shop principle). According to the flowchart, FDG-PET/CT could be indicated for the cardiac diagnosis of endocarditis/device infection or to identify extracardiac infectious foci. For all scans, patients were prepared with a 24-hour low-carbohydrate/fat-allowed diet and a minimum of 6 hours fasting. All patients were scanned from skull-base to mid-thigh. Images were acquired on a BioGraph 64-slice mCT (Siemens Healthcare, Knoxville, USA) and reconstructions were performed according to the EANM/EARL guidelines.<sup>21</sup> FDG-activity of 3 MBq/kg of body weight (mean 244 MBq ± 53 MBq) was injected intravenously 60 minutes before PET data acquisition, according to existing guidelines.<sup>21</sup> All scans were accompanied by low-dose CT-scanning for attenuation correction and anatomical positioning and performed early in the diagnostic process, preferably within 4 days and maximally 7

days after the start of antimicrobial therapy. All anonymized scans were separately analyzed in consensus by two experienced readers (AWJMG, RHJAS) who were blinded for all clinical information. Image analysis was performed using the Siemens Syngo.via (Client version 3.0; Siemens, Erlangen, Germany). FDG-uptake was evaluated qualitatively by pattern recognition (homogeneous or focal/heterogeneous) and by a predefined visual grading system using a 4-point score (1:uptake < mediastinum, 2:liver > uptake > mediastinum, 3:uptake = liver, 4:uptake > liver). Liver function (ASAT/ALAT) was checked to decide if liver FDG-uptake could be used as a reference.<sup>22</sup> Uptake was graded as “positive” for infection when tracer uptake intensity was graded ≥ 2 and when the pattern was focal/heterogeneous.

## Statistical Analysis

The sensitivity of two different imaging workups (echocardiography alone vs. with FDG-PET/MDCTA) was compared within groups (with/without prosthesis) with two-sided McNemar’s testing of paired proportions. Differences between groups were compared with the two-tailed Fisher’s exact and unpaired *t* tests. *P* values < 0.05 are suggestive of a difference between groups.



**Table 3.** Diagnostic accuracy of imaging techniques for the cardiac diagnosis of endocarditis/device infection (n = 46)

<b>No intracardiac prosthetic material</b>				
		<b>Endocarditis/device infection</b>		
	<b>TTE/TEE</b>	<b>Yes</b>	<b>No</b>	<b>Total</b>
Sensitivity 71%	Positive	5	0	5
Specificity 100%	Negative	2	20	22
PPV 100%	Total	7	20	27
NPV 91%				
		<b>Endocarditis/device infection</b>		
	<b>MDCTA</b>	<b>Yes</b>	<b>No</b>	<b>Total</b>
Sensitivity 57%	Positive	4	5	9
Specificity 75%	Negative	3	15	18
PPV 44%	Total	7	20	27
NPV 83%				
		<b>Endocarditis/device infection</b>		
	<b>FDG-PET/CT</b>	<b>Yes</b>	<b>No</b>	<b>Total</b>
Sensitivity 29%	Positive	2	0	2
Specificity 100%	Negative	5	20	25
PPV 100%	Total	7	20	27
NPV 80%				
<b>Intracardiac prosthetic material</b>				
		<b>Endocarditis/device infection</b>		
	<b>TTE/TEE</b>	<b>Yes</b>	<b>No</b>	<b>Total</b>
Sensitivity 75%	Positive	9	1	10
Specificity 86%	Negative	3	6	9
PPV 90%	Total	12	7	19
NPV 67%				
		<b>Endocarditis/device infection</b>		
	<b>MDCTA</b>	<b>Yes</b>	<b>No</b>	<b>Total</b>
Sensitivity 75%	Positive	9	1	10
Specificity 86%	Negative	3	6	9
PPV 90%	Total	12	7	19
NPV 67%				
		<b>Endocarditis/device infection</b>		
	<b>FDG-PET/CT</b>	<b>Yes</b>	<b>No</b>	<b>Total</b>
Sensitivity 83%	Positive	10	1	11
Specificity 86%	Negative	2	6	8
PPV 91%	Total	12	7	19
NPV 75%				





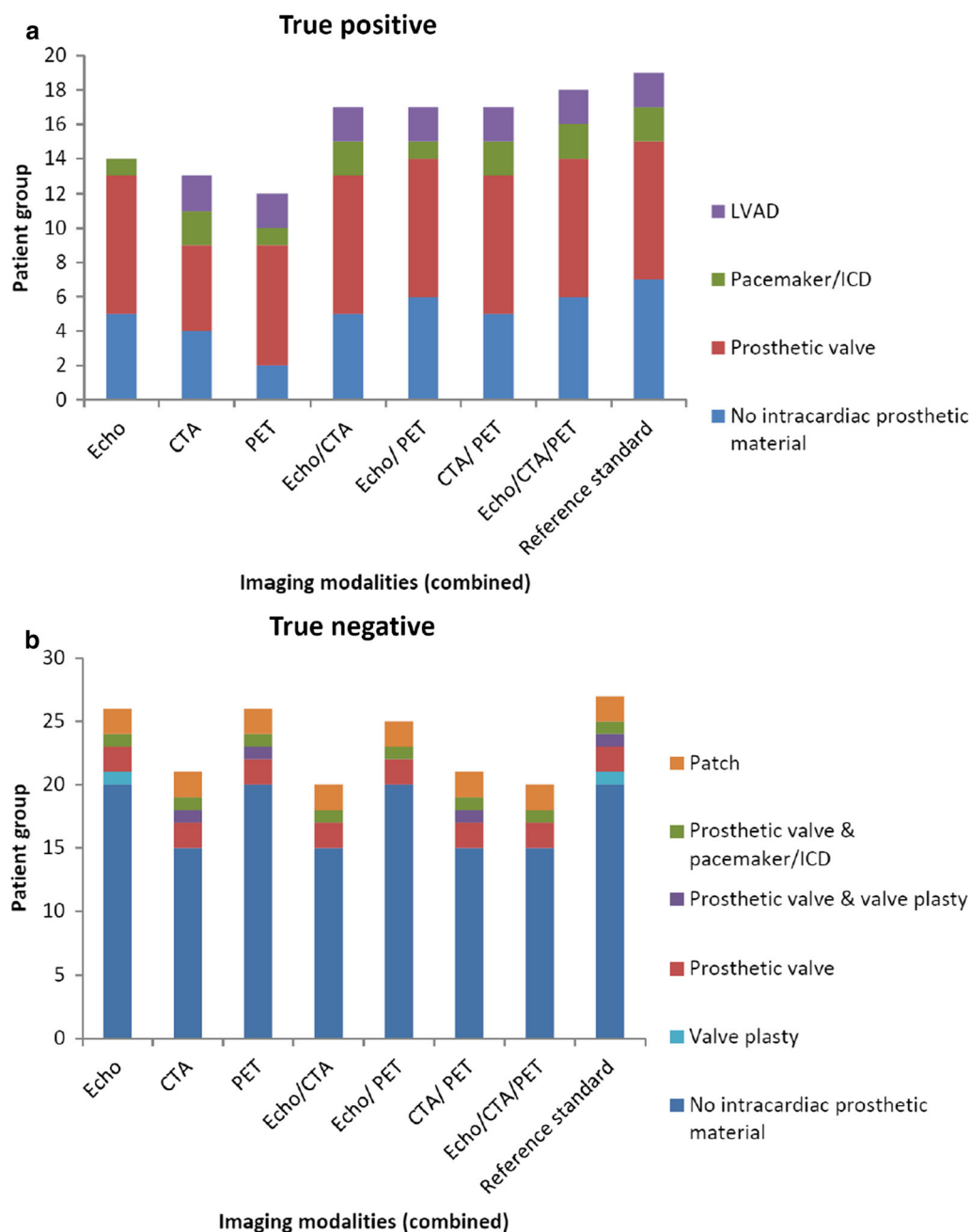

**Figure 3.** True positive (A)/negative (B) imaging. Figure shows that maximum sensitivity is reached with all techniques combined, but at the cost of decreased specificity. CTA, MDCTA; Echo, (transthoracic and transesophageal) echocardiography; PET, FDG-PET/CT.

## RESULTS

### Flowchart Adherence

The majority (121, 69%) of 176 enrolled patients received an imaging workup according to the flowchart (Figure 2, Table 1). In patients with prosthetic material, compliance with the flowchart was

significantly lower than in patients without prosthetic material (59% vs 77%,  $P = 0.0086$ ), but there were no statistical differences between these groups regarding the number of performed imaging procedures (Table 1).

Major reasons for not adhering to the flowchart are shown in Figure 2. Reasons directly after introduction of the flowchart included unfamiliarity with it and—in the

**Table 4.** Discrepancy analysis showing the yield of imaging techniques (n = 29)

N = 29 Nr.	IPM	Pathogen detected	Imaging techniques			Reference standard (incl. surgery)
			TTE/TEE	MDCTA	FDG-PET/CT (visual valve)	
1	Bio-PV	<i>S. aureus</i>	TP: MV, PV vegetations with severe PI, small ASD TN	FN	TP: PV grade 2 focal uptake	P
2	None	<i>S. aureus</i>	TN	FP: MV thickening	TN	N
3	None	<i>T. whipplei</i>	TP: AV, MV, PV vegetations with severe AS, AI, PI	TP: AV vegetation, abscess; AV, MV, PV thickening	TP: AV grade 4 focal uptake	P (destroyed AV, MV)
4	None	<i>S. aureus</i>	TN	TN (possible): AV, MV thickening; AV surplus	TN	N
5	Pacemaker	<i>S. aureus</i>	FN	TP: MV, AV thickening	FN	P
6	Bio-AV, MVP	<i>S. aureus</i>	FP: dehiscence MVP	TN	TN	N (AV normal, MV destroyed)
7	None	<i>S. aureus</i>	FN	FN	FN	P
8	None	<i>S. aureus</i>	TN	FP (possible): AV annular thickening; MV thickening, surplus.	TN	N
9	None	<i>S. equi</i>	TN	TN (possible): AV thickening, surplus	TN	N
10	LVAD, MVP	<i>S. aureus</i>	FN	TP: air bubbles, contrast extravasation, induration outflow graft, retrosternal abscess/hematoma	TP: LVAD and driveline grade 4 focal uptake	P (indurated tissue around driveline, large cavity around LVAD with 150ml retrosternal pus, fat necrosis around outflow cannula)
11	None	None	TN	TN (possible): AV thickening, surplus.	TN	N (AV calcified)

**Table 4** continued

N = 29 Nr.	IPM	Pathogen detected	Imaging techniques			Reference standard (incl. surgery)
			TTE/TEE	MDCTA	FDG-PET/CT (visual valve)	
12	Mechano-Bentall	<i>P. acnes</i>	TP: AV paravalvular cavity communicating with LVOT, paravalvular regurgitation	TP: AV vegetation, dehiscence, dysfunction, large abscess, paravalvular leakage. MV thickening	TP: AV grade 4 focal uptake, 2 spleen abscesses	P (dehiscence proximal suture line with large abscess cavity, AV 33% lose)
13	Bio-AV	<i>S. aureus</i>	TP: MV vegetations.	FN	TP: AV grade 4 focal uptake, abscess left groin.	P
14	Mechano-MV	<i>S. epidermidis</i>	TP: MV annulus vegetations with severe regurgitation	FN-suboptimal scan-	TP: MV grade 3 focal uptake	P
15	None	<i>S. aureus</i>	TN	FP (possible): TV thickening, surplus	TN	N
16	None	<i>S. aureus</i>	TN	FP: MV thickening, surplus.	TN	N
17	Bio Bentall	<i>L. monocytogenes</i>	TP: AV vegetation, annulus thickening, paravalvular regurgitation	TP: AV surplus, annular thickening, fat infiltration. MV thickening, surplus	TP: AV grade 4 focal uptake	P
18	None	<i>S. mitis</i>	TP: AV vegetation, thickening; severe AI; pericardial fluid	TP: AV thickening, surplus	FN	P (AV destructed)
19	None	<i>T. whipplei</i>	FN	FN (possible): MV thickening, surplus.	TP: MV grade 3 focal uptake	P
20	None	<i>S. aureus</i>	TN	FP: MV thickening, surplus	TN	N
21	MVP	None	TN	FP: MV annular thickening, surplus.	FP: MV grade 4 focal uptake	N
22	Bio-AV	<i>S. aureus</i>	TP: AV paravalvular abscess	TP (possible): AV surplus, annular infiltration	TP: AV grade 4 focal uptake	P

**Table 4** continued

N = 29 Nr.	IPM	Pathogen detected	Imaging techniques			Reference standard (incl. surgery)
			TTE/TEE	MDCTA	FDG-PET/CT (visual valve)	
23	Bio-AV	<i>E. faecalis</i>	TP: MV vegetation, prolapse; MS	TP: MV annulus vegetation, degeneration, detachment papillary muscle/chordae; AV annulus thickening	TP: MV grade 4 focal uptake, AV equivocal	P (signs of endocarditis on AV, MV; AV destructed, MV calcified)
24	LVAD	<i>S. lugdunensis</i>	FN	TP: LVAD infection	TP: LVAD grade 4 focal uptake, bone metastatic infection of right hip and shoulder, left wrist	P (small hole in outflow graft with pus in bend relief, surrounding indurated tissue)
25	None	<i>S. aureus</i>	TP: AV vegetation, paravalvular abscess, fistula, destruction	TP: AV vegetation and thickening, MV vegetation.	FN	P (AV insufficient, paravalvular abscess)
26	Bio-AV	<i>P. acnes</i>	TP: AV vegetations, paravalvular abscess; pericardial fluid	TP: AV thickening, dehiscence, angulation, dilatation	FN	P (prosthesis dysfunction)
27	Pacemaker	<i>S. aureus</i>	TP: lead vegetation, slight TI	TP: lead surplus	TP: lead grade 2 focal uptake, metastatic foci in both lungs, bone (spondylodiscitis L2, right hip and shoulder), aortic root, RCA	P
28	None	<i>S. dysgalactiae</i>	TP: MV vegetation, AV destruction, severe AI, AS, poor LV function	FN	FN	P (AV calcified)

**Table 4** continued

N = 29 Nr.	IPM	Pathogen detected	Imaging techniques			Reference standard (incl. surgery)
			TTE/TEE	MDCTA	FDG-PET/CT (visual valve)	
29	None	<i>S. mutans</i>	TP: AV vegetations, perforation, thickening	TP: AV thickening, surplus	FN	P (AV destructed, insufficient, stenotic)

The remaining n = 17 patients had all imaging negative and no endocarditis/device infection  
*Gold standard*, expert team diagnosis; *surplus*, non-conclusive vegetation/pannus/thrombus detected; *AI*, aortic valve insufficiency; *AS*, aortic valve stenosis; *ASD*, atrial septum defect; *AV*, aortic valve; *FN*, false negative; *FP*, false positive; *IPM*, intracardiac prosthetic material *in situ*; *LV*, left ventricle; *LVT*, left ventricular outflow tracts; *MI*, mitral valve insufficiency; *MS*, mitral valve stenosis; *MV*, mitral valve; *MVP*, mitral valve prolapse; *Nr.*, patient number; *N*, negative; *PI*, pulmonary valve insufficiency; *PS*, pulmonary valve stenosis; *PV*, pulmonary valve; *TI*, tricuspid valve insufficiency; *TN*, true negative; *TP*, true positive; *TV*, tricuspid valve

**Figure 4.** Illustration of the complementary information provided by different imaging techniques. Data shown for a 73-year-old male with *Enterococcus faecalis* endocarditis of his biological prosthetic aortic valve and native mitral valve (Table 4 nr. 23, study nr. 10000246): **A** transthoracic echocardiography, two chamber view, showing the mitral valve with vegetation; **B** transesophageal echocardiography, mitral commissural 60° view, showing the mitral valve with vegetation; **C** contrast-enhanced ECG-triggered MDCTA-scan, four chamber view, showing the mitral valve with vegetation; **D** fused FDG-PET/CT-scan, sagittal and horizontal views, showing FDG-uptake equivocal at the aortic valve (circular) and increased focal at the mitral valve (spot).

beginning—unavailability of a one-stop-shop protocol for concurrent FDG-PET/MDCTA. Other reasons for non-compliance were referral from another hospital, suspicion of right-sided endocarditis (focus on TTE and not TEE), suspicion of LVAD driveline infection (focus on FDG-PET/CT), reluctance to use FDG-PET/CT within 1 to 3 months after cardi thoracic surgery and performance of FDG-PET/CT for *Staphylococcus aureus* bacteraemia which routinely neither includes appropriate patient preparation nor MDCTA.

Other reasons for refraining from more imaging, but regarded as “in accordance with the flowchart”, included patient death before completion of the workup, indication for emergency surgery, and inability to perform TEE (lack of cooperation, patients’ refusal to perform the procedure, anatomical abnormalities, or swallowing disorders). Reasons for refraining from MDCTA included contraindication for the use of contrast agents [anaphylactic reaction or renal failure (estimated glomerular filtration rate < 45 mL/min)] and cardiac tachycardia/arrhythmias.

## Head-to-Head Comparison

Twenty-six percent (46/176) of the included patients underwent echocardiography (TTE and TEE), FDG-PET/CT, and MDCTA as indicated by the flowchart (Figure 2, Table 1). In these patients, available for a head-to-head comparison, endocarditis/device infection were more often diagnosed in patients with vs without prosthesis (63% [12/19] vs 26% [7/27],  $P = 0.02$ , Table 2). Leukocyte scintigraphy was not performed in any patient.

**Diagnostic accuracy.** Echocardiography performed better in patients without vs with prosthesis (Table 3). In patients without prosthesis, echocardiography had a better sensitivity and specificity than MDCTA (71% and 100% vs. 57% and 75%, respectively, Table 3). Conversely, in patients with prosthesis, echocardiography and MDCTA had equal sensitivity



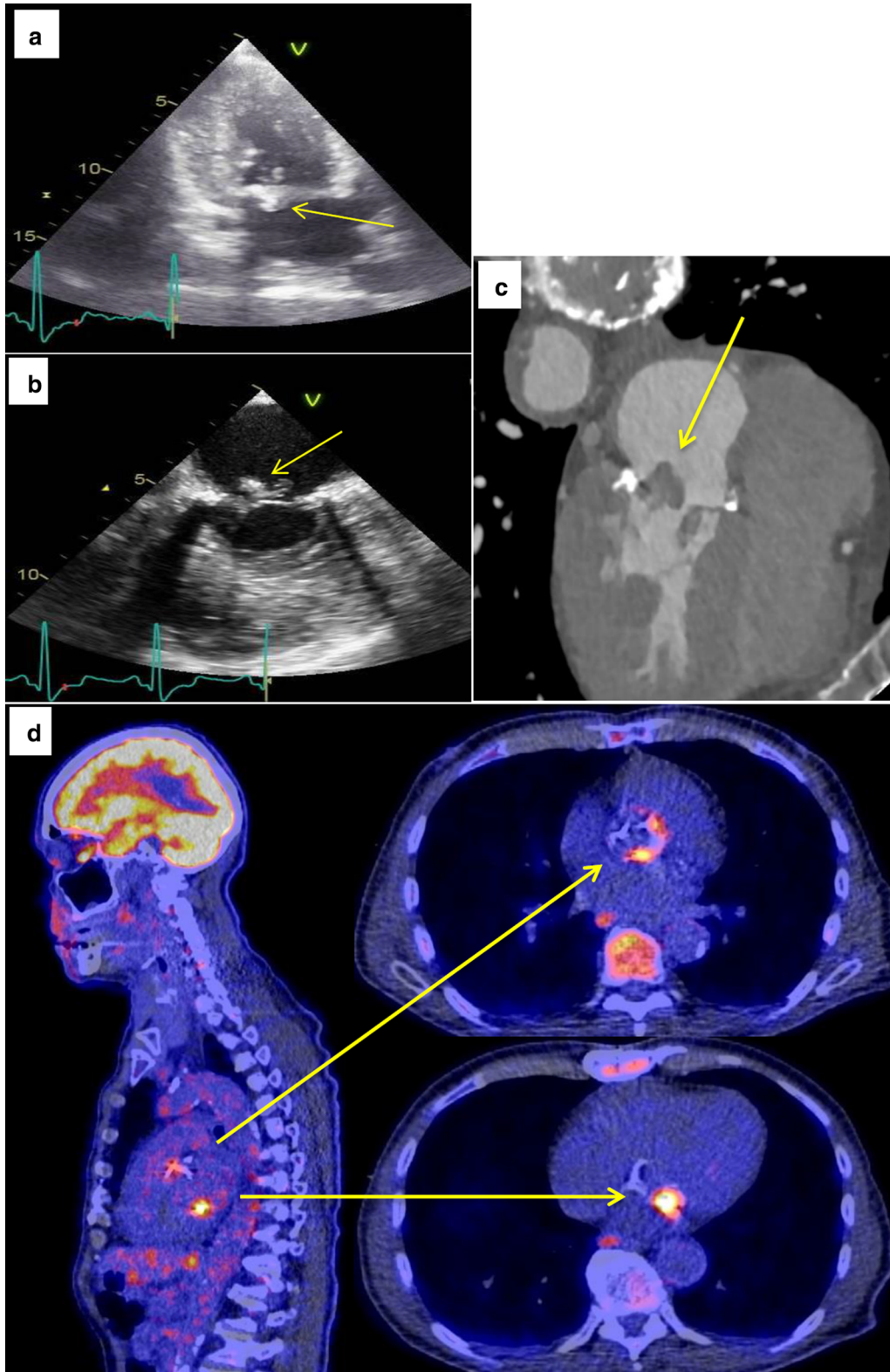

(75%) and specificity (86%, Table 3). MDCTA yielded more false-positive results in patients without prosthesis and performed better in patients with prosthesis (positive predictive value 44% and 90%, respectively; Table 3). FDG-PET/CT was more sensitive in patients with vs without prosthesis (83% vs. 29%, Table 3).

Of the 19 patients included in the head-to-head comparison with a final diagnosis of endocarditis/device infection, 73% (14/19) were identified by echocardiography, 68% by MDCTA (13/19), 63% by FDG-PET/CT (12/19), and 95% by all techniques together (18/19) (Figure 3, Supplementary Table S1). The combined use of all techniques identified endocarditis/device infection in 86% of patients without prosthesis (6/7) and 100% of patients with prosthesis (12/12).

**Relative contribution.** Besides the relevance of negative scans in the clinical reasoning process, the addition of both FDG-PET/CT and MDCTA to echocardiography provided clinically relevant information regarding (extent of) the infection in 2 of 7 patients without prosthesis ( $P = 0.480$ ) and in 8 of 12 patients with prosthesis ( $P = 0.013$ ) (Table 4, Figure 4, Supplementary Table S2). Including confirmation of diagnosis, these numbers were 3 of 7 ( $P = 0.248$ ) and 11 of 12 ( $P = 0.003$ ) patients, respectively.

Echocardiography identified valve insufficiency and stenosis, septum defects, pericardial fluid and assessed ventricular function. Valve perforation and destruction ( $n = 3$ ) and fistula formation ( $n = 2$ ) were only identified by echocardiography. Echocardiography identified vegetations in 12 of 13 patients and visualized 4 of 5 abscesses. Prosthetic valve dehiscence and regurgitation were identified with echocardiography (2 of 3) as was valve prolapse (1 of 1). Valve plasty dehiscence (1 of 1) however was falsely attributed to endocarditis. Echocardiography was false negative in 5 patients: 2 with LVAD related infection, 2 with native valve endocarditis (NVE), and 1 with an unclear locus of infection (Table 4—nr. 5, study nr. 10000092, who had a cerebral vascular accident).

MDCTA identified vegetations in 8 patients. Notably, MDCTA often identified not further specified valve “surplus” (non-conclusive vegetation/pannus/thrombus), which could retrospectively be identified as a vegetation with a final diagnosis of endocarditis in some cases but as false-positive in others ( $n = 6$ ). MDCTA identified abscesses (5 of 5), LVAD related infection (2 of 2), prosthetic valve dehiscence and regurgitation (2 of 3) and valve prolapse (1 of 1). Notably, it identified valve thickening neither identified by echocardiography nor FDG-PET/CT, retrospectively to be regarded as a sign of endocarditis in 3 patients but as false-positive in others ( $n = 7$ ). MDCTA was false negative in 5 patients (including 1 suboptimal scan): 4 had vegetations (3

prosthetic and 1 native valves) and 1 had *T. whipplei* NVE which was only FDG-PET/CT positive. With MDCTA coronary stenosis was identified in 20 of 46 patients (43%).

Physiological myocardial FDG-uptake was sufficiently suppressed in 91% (42/46) of patients. Liver function tests were normal in 93% (43/46) of patients. In the other 3, liver function was affected, but FDG-uptake was regarded within the normal range, thereby not influencing assessment of potential pathological foci. FDG-PET/CT identified LVAD related infection (2 of 2), pacemaker lead infection (1 of 1) and infected valves (3 native, 6 prosthetic valves). FDG-PET/CT was false negative in 7 patients: 5 with NVE, 1 with prosthetic valve endocarditis (PVE) and 1 with an unclear focus of infection (previously described). FDG-PET/CT also identified important septic emboli and metastatic infection in 6 patients, (abscesses in the spleen and groin, metastatic infection of the hip, shoulder, wrist, spine, aortic root, coronary artery and lungs), other alternative foci for infection in 16 patients and other complications (e.g., detection of possible occult primary malignant tumors) in 17 patients.

## DISCUSSION

We evaluated the adherence to an imaging-in-endocarditis-flowchart and showed that it is applicable in clinical practice. We found a difference in the adherence between patients with and without prosthesis, but not in the applied imaging techniques in these groups. Non-adherence was probably due to a similar workup as in patients without prosthesis; while according to the flowchart in patients with prosthesis additional imaging techniques were required. We revealed an optimal sensitivity for patients without prosthesis of 86% and with prosthesis of 100%, when echocardiography, MDCTA and FDG-PET/CT were combined for the diagnosis of endocarditis/device infection and demonstrated that these imaging techniques provide complementary diagnostic information if they are indicated by the flowchart. Adding FDG-PET/MDCTA to echocardiography provides significant relevant information in patients with prosthesis. Therefore, our results support the use of additional imaging techniques as indicated by the flowchart, aiding diagnosis particularly in patients with prosthesis.

In this study, echocardiography performed best in identifying morphological valve abnormalities, septum defects, and fistula formation. It was the only technique assessing ventricular function. Echocardiography was superior to MDCTA for the identification of vegetations and prosthetic valve dehiscence.



Our results confirm that MDCTA is superior to echocardiography for the identification of abscesses and is regarded particularly useful in patients with prosthesis due to their high incidence of abscesses and mycotic aneurysms.<sup>23</sup> In addition, MDCTA identified all LVAD infections and visualized the coronary arteries. Hereby, it has the potential to improve prognosis by guiding surgical management.<sup>24</sup> MDCTA generally performed less well in our study as compared to earlier studies reporting a pooled sensitivity, specificity, positive and negative predictive value of 93% to 100%, 83% to 88%, 97%, and 88%, respectively.<sup>24–26</sup> The lower performance in our study likely reflects factors compatible with clinical practice: (1) instead of patients with possible/definite endocarditis according to the modified Duke criteria, we included patients suspected of endocarditis/device infection based on “the British Society for Antimicrobial Chemotherapy criteria”;<sup>19</sup> (2) instead of 64/256-slice and dual source scanners, we used a 64-slice scanner; and (3) a different assessment of 37% (17/46) scans between more and less experienced readers.

Our data support the combined use of FDG-PET/MDCTA, that can be performed by hybrid camera systems during a single visit. MDCTA was positive while FDG-PET/CT was negative in 5 cases and MDCTA was negative while FDG-PET/CT was positive in 4 cases. We noticed that MDCTA identified not further specified “surplus” on and thickening of valves, falsely regarded compatible with endocarditis/device infection. The functional data provided by FDG-PET/CT distinguishes active from non-active deviations identified by MDCTA, mainly in patients with prosthesis.<sup>27</sup> In the ESC 2015 modified criteria, abnormal perivalvular FDG-uptake is a major criterion for PVE but not for NVE, due to its low sensitivity in this group.<sup>12,16–18,28,29</sup> Furthermore, FDG-PET/CT can detect extracardiac infectious complications which might reveal an additional minor diagnostic criterion.<sup>12</sup> In our study, FDG-PET/CT correctly identified PVE in 86% (6/7) of cases, and possibly missed one due to its low-virulent pathogen *Propionibacterium acnes*. In line with literature, FDG-PET/CT indicated for the identification of extracardiac infectious complications or alternative diagnosis, identified NVE in 38% (3/8) of cases.<sup>16</sup> FDG-PET/CT identified LVAD and pacemaker infection. Three patients with pacemakers were included in the head-to-head comparison and FDG-PET/CT identified extracardiac foci in all. In one patient it additionally showed pathological uptake at the lead, the aortic root and right coronary artery. FDG-PET/CT also demonstrated major clinical importance by imaging the rest of the body, detecting multiple septic emboli, metastatic infection, possible occult primary malignant

tumors, alternative infectious foci, and other complications.

In our diagnostic imaging-in-endocarditis flowchart, we advise not to perform FDG-PET/CT during a period of 1 month after surgery. The ESC guidelines of 2017 state a 3-month period post cardiothoracic surgery in which it is advised not to perform FDG-PET/CT for diagnosing infective endocarditis, due to a risk of false-positive results of the regenerative process and post-surgical inflammation. However, the 3 month restriction period as stated in the ESC guidelines is not based on strong scientific evidence. There is still debate ongoing regarding the minimal interval. Both 3 months (by the ESC) and 1 months (by the EANM guidelines for FDG-PET imaging in infectious diseases)<sup>21</sup> have been proposed. Instead of defining a strict post-operative period before performing FDG-PET/CT, one should always keep in mind the possibility of false-positive findings post cardiothoracic surgery, also depending on used material and surgical glue. This is also the case even years after the implantation. Besides, this post-operative period only accounts for the surgical area; disseminated areas of infection outside the heart region should not have this limitation.

A potential limitation includes selection bias for the head-to-head comparison, as it was performed in more complicated cases in which all imaging was obtained. Nonetheless, as we aimed to evaluate the flowchart, the accuracy of imaging in the patients for whom the flowchart indicates it, is relevant. Patients with a lower suspicion of endocarditis/device infection received clinical care probably to a lower degree guided by the imaging-in-endocarditis-flowchart. As a consequence, selection bias might also explain the difference found in the mortality rates of patients following the flowchart vs patients that did not. Also the limited number of patients in the head-to-head comparison is a limitation, especially the relative large part (27 patients) without intracardiac prosthetic material in which FDG-PET/CT normally is limited and has to be interpreted carefully. However, in this group in a large amount of patients (78%) extracardiac findings were detected on FDG-PET/CT, emphasizing the role of this imaging technique also in this patient group. Another limitation includes the reassessment of FDG-PET and MDCTA by observers blinded to the clinical data, which resulted in more conservative estimates than in clinical practice due to their lack of information, thereby reducing external validity.

In summary, this is the first study to investigate the feasibility, adherence, and performance of an imaging-in-endocarditis-flowchart in patients suspected of endocarditis/device infection. We conclude that the flowchart is applicable in clinical practice and of added

value, as multimodality imaging suggested by the flowchart provides complementary diagnostic information in patients, especially in those with intracardiac prosthetic material. Future studies should assess whether the flowchart conveys a better prognosis for patients and cost-effectiveness of this diagnostic algorithm.

## NEW KNOWLEDGE GAINED

The imaging-in-endocarditis-flowchart is workable in clinical practice. In patients in whom performance of MDCTA and FDG-PET/CT are suggested in addition to echocardiography by the imaging-in-endocarditis-flowchart, these techniques generally provide relevant complementary diagnostic information, in particular in patients with intracardiac prosthetic material.

## Acknowledgements

*We thank all patients for their consent to use their medical data. We thank Paul van Snick, nuclear technologist at the Department of Nuclear Medicine and Molecular Imaging, for uploading and anonymising all scans.*

## Disclosure

*A. Gomes, P.P van Geel, M. Santing, N.H.J. Prakken, M.L. Ruis, S. van Assen, R.H.J.A. Slart, B. Sinha, and A.W.J.M. Glaudemans declare that they have no conflict of interest.*

## Open Access

*This article is distributed under the terms of the Creative Commons Attribution 4.0 International License (<http://creativecommons.org/licenses/by/4.0/>), which permits unrestricted use, distribution, and reproduction in any medium, provided you give appropriate credit to the original author(s) and the source, provide a link to the Creative Commons license, and indicate if changes were made.*

## References

1. Murdoch DR, Corey GR, Hoen B, Miro JM, Fowler VG Jr, Bayer AS, et al. Clinical presentation, etiology, and outcome of infective endocarditis in the 21st century: The International Collaboration on Endocarditis-Prospective Cohort Study. *Arch Intern Med* 2009;169:463-73.
2. Thuny F, Giorgi R, Habachi R, Ansaldi S, Le Dolley Y, Casalta JP, et al. Excess mortality and morbidity in patients surviving infective endocarditis. *Am Heart J* 2012;164:94-101.
3. Moreillon P, Que YA. Infective endocarditis. *Lancet* 2004;363:139-49.
4. Uslan DZ, Sohail MR, St Sauver JL, Friedman PA, Hayes DL, Stoner SM, et al. Permanent pacemaker and implantable cardioverter defibrillator infection: A population-based study. *Arch Intern Med* 2007;167:669-75.
5. Kim DH, Tate J, Dresen WF, Papa FC Jr, Bloch KC, Kalams SA, et al. Cardiac implanted electronic device-related infective endocarditis: Clinical features, management, and outcomes of 80 consecutive patients. *Pacing Clin Electrophysiol* 2014;37:978-85.
6. Bor DH, Woolhandler S, Nardin R, Brusch J, Himmelstein DU. Infective endocarditis in the U.S., 1998–2009: a nationwide study. *PLoS ONE* 2013;8:e60033.
7. Cabell CH, Heidenreich PA, Chu VH, Moore CM, Stryjewski ME, Corey GR, et al. Increasing rates of cardiac device infections among Medicare beneficiaries: 1990–1999. *Am Heart J* 2004;147:582-6.
8. Tornos P, Gonzalez-Alujas T, Thuny F, Habib G. Infective endocarditis: The European viewpoint. *Curr Probl Cardiol* 2011;36:175-222.
9. Habets J. Computed tomography of prosthetic heart valves. PhD thesis, Utrecht University, the Netherlands 2012: Full-text available at <http://dspace.library.uu.nl/handle/1874/243557>.
10. Saby L, Laas O, Habib G, Cammilleri S, Mancini J, Tessonnier L, et al. Positron emission tomography/computed tomography for diagnosis of prosthetic valve endocarditis: Increased valvular <sup>18</sup>F-fluorodeoxyglucose uptake as a novel major criterion. *J Am Coll Cardiol* 2013;61:2374-82.
11. Vos FJ, Bleeker-Rovers CP, Kullberg BJ, Adang EM, Oyen WJ. Cost-effectiveness of routine <sup>18</sup>F-FDG PET/CT in high-risk patients with gram-positive bacteremia. *J Nucl Med* 2011;52:1673-8.
12. Habib G, Lancellotti P, Antunes MJ, Bongiorni MG, Casalta JP, Del Zotti F, et al. 2015 ESC Guidelines for the management of infective endocarditis: the task force for the management of infective endocarditis of the European Society of Cardiology (ESC). Endorsed by: European Association for Cardio-Thoracic Surgery (EACTS), the European Association of Nuclear Medicine (EANM). *Eur Heart J* 2015;36:3075-128.
13. Baddour LM, Epstein AE, Erickson CC, Knight BP, Levison ME, Lockhart PB, et al. Update on cardiovascular implantable electronic device infections and their management: A scientific statement from the American Heart Association. *Circulation* 2010;121:458-77.
14. Habib G, Badano L, Tribouilloy C, Vilacosta I, Zamorano JL, Galderisi M, et al. Recommendations for the practice of echocardiography in infective endocarditis. *Eur J Echocardiogr* 2010;11:202-19.
15. Farkowski MM, Milkowski M, Dziuk M, Pytkowski M, Marciniak M, Kraska A, et al. Economical aspect of PET/CT-guided diagnosis of suspected infective endocarditis in a patient with implantable cardioverter-defibrillator. *Heart Lung* 2014;43:341-3.
16. Gomes A, Glaudemans AW, Touw DJ, van Melle JP, Willems TP, Maass AH, et al. Diagnostic value of imaging in infective endocarditis: A systematic review. *Lancet Infect Dis* 2017;17:e1-14.
17. Pizzi MN, Roque A, Fernandez-Hidalgo N, Cuellar-Calabria H, Ferreira-Gonzalez I, Gonzalez-Alujas MT, et al. Improving the diagnosis of infective endocarditis in prosthetic valves and intracardiac devices with <sup>18</sup>F-Fluorodeoxyglucose Positron Emission Tomography/Computed Tomography Angiography: Initial results at an infective endocarditis referral center. *Circulation* 2015;132:1113-26.
18. Pizzi MN, Dos-Subira L, Roque A, Fernandez-Hidalgo N, Cuellar-Calabria H, Pijuan Domenech A, et al. <sup>18</sup>F-FDG-PET/CT angiography in the diagnosis of infective endocarditis and cardiac device infection in adult patients with congenital heart disease and prosthetic material. *Int J Cardiol* 2017;248:396-402.
19. Gould FK, Denning DW, Elliott TS, Foweraker J, Perry JD, Prendergast BD, et al. Guidelines for the diagnosis and antibiotic treatment of endocarditis in adults: A report of the working party

- of the British Society for Antimicrobial Chemotherapy. *J Antimicrob Chemother* 2012;67:269-89.
20. Nishimura RA, Otto CM, Bonow RO, Carabello BA, Erwin JP 3rd, Guyton RA, et al. 2014 AHA/ACC guideline for the management of patients with valvular heart disease: a report of the American College of Cardiology/American Heart Association task force on practice guidelines. *J Am Coll Cardiol* 2014;63(22):e57-185.
21. Jamar F, Buscombe J, Chiti A, Christian PE, Delbeke D, Donohoe KJ, et al. EANM/SNMMI guideline for 18F-FDG use in inflammation and infection. *J Nucl Med* 2013;54:647-58.
22. Pak K, Kim SJ, Kim IJ, Kim K, Kim H, Kim SJ. Hepatic FDG uptake is not associated with hepatic steatosis but with visceral fat volume in cancer screening. *Nucl Med Mol Imaging* 2012;46:176-81.
23. Habets J, Budde RP, Symersky P, van den Brink RB, de Mol BA, Mali WP, et al. Diagnostic evaluation of left-sided prosthetic heart valve dysfunction. *Nat Rev Cardiol* 2011;8:466-78.
24. Habets J, Tanis W, van Herwerden LA, van den Brink RB, Mali WP, de Mol BA, et al. Cardiac computed tomography angiography results in diagnostic and therapeutic change in prosthetic heart valve endocarditis. *Int J Cardiovasc Imaging* 2014;30:377-87.
25. Feuchtner GM, Stolzmann P, Dichtl W, Schertler T, Bonatti J, Scheffel H, et al. Multislice computed tomography in infective endocarditis: Comparison with transesophageal echocardiography and intraoperative findings. *J Am Coll Cardiol* 2009;53:436-44.
26. Fagman E, Perrotta S, Bech-Hanssen O, Flinck A, Lamm C, Olaison L, et al. ECG-gated computed tomography: A new role for patients with suspected aortic prosthetic valve endocarditis. *Eur Radiol* 2012;22:2407-14.
27. Treglia G, Bertagna F. Factors influencing the sensitivity of <sup>18</sup>F-FDG PET/CT in the detection of infective endocarditis. *Eur J Nucl Med Mol Imaging* 2013;40:1112-3.
28. Saby L, Le Dolley Y, Laas O, Tessonnier L, Cammilleri S, Casalta JP, et al. Early diagnosis of abscess in aortic bioprosthetic valve by <sup>18</sup>F-fluorodeoxyglucose positron emission tomography-computed tomography. *Circulation* 2012;126:e217-20.
29. Jimenez-Ballve A, Perez-Castejon MJ, Delgado-Bolton RC, Sanchez-Enrique C, Vilacosta I, Vivas D, et al. Assessment of the diagnostic accuracy of 18F-FDG PET/CT in prosthetic infective endocarditis and cardiac implantable electronic device infection: Comparison of different interpretation criteria. *Eur J Nucl Med Mol Imaging* 2016;43:2401-12.