

University of Groningen

Serial FLT PET imaging to discriminate between true progression and pseudoprogression in patients with newly diagnosed glioblastoma

Brahm, Cyrillo G; den Hollander, Martha W; Enting, Roelien H; de Groot, Jan Cees; Solouki, A Millad; den Dunnen, Wilfred F A; Heesters, Mart A A M; Wagemakers, Michiel; Verheul, Henk M W; de Vries, Elisabeth G. E.

Published in:

European Journal of Nuclear Medicine and Molecular Imaging

DOI:

[10.1007/s00259-018-4090-4](https://doi.org/10.1007/s00259-018-4090-4)

IMPORTANT NOTE: You are advised to consult the publisher's version (publisher's PDF) if you wish to cite from it. Please check the document version below.

Document Version

Publisher's PDF, also known as Version of record

Publication date:

2018

[Link to publication in University of Groningen/UMCG research database](#)

Citation for published version (APA):

Brahm, C. G., den Hollander, M. W., Enting, R. H., de Groot, J. C., Solouki, A. M., den Dunnen, W. F. A., Heesters, M. A. A. M., Wagemakers, M., Verheul, H. M. W., de Vries, E. G. E., Pruim, J., & Walenkamp, A. M. E. (2018). Serial FLT PET imaging to discriminate between true progression and pseudoprogression in patients with newly diagnosed glioblastoma: a long-term follow-up study. *European Journal of Nuclear Medicine and Molecular Imaging*, 45(13), 2404-2412. <https://doi.org/10.1007/s00259-018-4090-4>

Copyright

Other than for strictly personal use, it is not permitted to download or to forward/distribute the text or part of it without the consent of the author(s) and/or copyright holder(s), unless the work is under an open content license (like Creative Commons).

The publication may also be distributed here under the terms of Article 25fa of the Dutch Copyright Act, indicated by the "Taverne" license. More information can be found on the University of Groningen website: <https://www.rug.nl/library/open-access/self-archiving-pure/taverne-amendment>.

Take-down policy

If you believe that this document breaches copyright please contact us providing details, and we will remove access to the work immediately and investigate your claim.



Serial FLT PET imaging to discriminate between true progression and pseudoprogression in patients with newly diagnosed glioblastoma: a long-term follow-up study

Cyrillo G. Brahm^{1,2} · Martha W. den Hollander¹ · Roelien H. Enting³ · Jan Cees de Groot⁴ · A. Millad Solouki⁴ · Wilfred F. A. den Dunnen⁵ · Mart A. A. M. Heesters⁶ · Michiel Wagemakers⁷ · Henk M. W. Verheul² · Elisabeth G. E. de Vries¹ · Jan Pruim^{8,9} · Annemiek M. E. Walenkamp¹

Received: 4 April 2018 / Accepted: 9 July 2018
© The Author(s) 2018

Abstract

Purpose Response evaluation in patients with glioblastoma after chemoradiotherapy is challenging due to progressive, contrast-enhancing lesions on MRI that do not reflect true tumour progression. In this study, we prospectively evaluated the ability of the PET tracer ¹⁸F-fluorothymidine (FLT), a tracer reflecting proliferative activity, to discriminate between true progression and pseudoprogression in newly diagnosed glioblastoma patients treated with chemoradiotherapy.

Methods FLT PET and MRI scans were performed before and 4 weeks after chemoradiotherapy. MRI scans were also performed after three cycles of adjuvant temozolomide. Pseudoprogression was defined as progressive disease on MRI after chemoradiotherapy with stabilisation or reduction of contrast-enhanced lesions after three cycles of temozolomide, and was compared with the disease course during long-term follow-up. Changes in maximum standardized uptake value (SUV_{max}) and tumour-to-normal uptake ratios were calculated for FLT and are presented as the mean SUV_{max} for multiple lesions.

Results Between 2009 and 2012, 30 patients were included. Of 24 evaluable patients, 7 showed pseudoprogression and 7 had true progression as defined by MRI response. FLT PET parameters did not significantly differ between patients with true progression and pseudoprogression defined by MRI. The correlation between change in SUV_{max} and survival ($p = 0.059$) almost reached the standard level of statistical significance. Lower baseline FLT PET uptake was significantly correlated with improved survival ($p = 0.022$).

Conclusion Baseline FLT uptake appears to be predictive of overall survival. Furthermore, changes in SUV_{max} over time showed a tendency to be associated with improved survival. However, further studies are necessary to investigate the ability of FLT PET imaging to discriminate between true progression and pseudoprogression in patients with glioblastoma.

Keywords Glioblastoma multiforme · FLT PET · Pseudoprogression · Chemoradiotherapy · Ki67

Cyrillo G. Brahm and Martha W. den Hollander contributed equally to this work.

This work was presented at the ASCO Annual Meeting, 2014.

✉ Annemiek M. E. Walenkamp
a.walenkamp@umcg.nl

¹ Department of Medical Oncology, University of Groningen, University Medical Centre Groningen, P.O. Box 30.001, 9700 RB Groningen, The Netherlands

² Department of Medical Oncology, VU University Medical Centre, Cancer Centre Amsterdam, Amsterdam, The Netherlands

³ Department of Neurology, University of Groningen, University Medical Centre Groningen, Groningen, The Netherlands

⁴ Department of Radiology, University of Groningen, University Medical Centre Groningen, Groningen, The Netherlands

⁵ Department of Pathology, University of Groningen, University Medical Centre Groningen, Groningen, The Netherlands

⁶ Department of Radiotherapy, University of Groningen, University Medical Centre Groningen, Groningen, The Netherlands

⁷ Department of Neurosurgery, University of Groningen, University Medical Centre Groningen, Groningen, The Netherlands

⁸ Department of Nuclear Medicine, University of Groningen, University Medical Centre Groningen, Groningen, The Netherlands

⁹ Department of Molecular Imaging, University of Groningen, University Medical Centre Groningen, Groningen, The Netherlands

Introduction

Glioblastoma (GBM) is the most common and most aggressive primary brain tumour. It accounts for more than 50% of all gliomas and has an incidence rate of 3.19 per 100,000 in the United States [1]. Current first-line treatment, consisting of maximal surgical resection followed by postoperative radiation with concomitant and adjuvant temozolomide (TMZ) therapy, has improved 2-year survival from 11% to 27% and 5-year survival from 2% to 10% [2]. However, response evaluation of this treatment in these patients is problematic because of the difficulty in distinguishing recurrent tumour (i.e. true progression) from pseudoprogression. Pseudoprogression is defined as progressive gadolinium-enhanced lesions on MRI immediately after the end of concurrent chemoradiotherapy, following stabilisation or spontaneous improvement in the contrast-enhanced lesions without further treatment other than adjuvant TMZ [3, 4]. This is observed in 28–66% of all GBM patients undergoing chemoradiotherapy, and primarily occurs within the first 3 months after completion of chemoradiotherapy [5]. The difficulty in distinguishing true progression from pseudoprogression impedes clinical decision making in these patients. In patients with pseudoprogression, standard treatment with adjuvant TMZ should be continued, whereas in patients with true tumour progression, other treatment modalities – although scarce – or palliative supportive care are more appropriate.

The use of several amino acid tracers, including ^{11}C -methionine (MET), ^{18}F -fluoroethyl-L-tyrosine (FET) and L-3,4-dihydroxy-6- ^{18}F -fluorophenylalanine (F-DOPA), for the metabolic imaging of brain tumours has been extensively explored [6–9]. Imaging studies with these amino acid tracers have provided valuable information on the identification of nonenhancing, metabolically active tumour areas, and the prediction of treatment response in patients receiving antiangiogenic therapy [10–12].

Interestingly, ^{18}F -fluorothymidine (FLT) is an ^{18}F -labelled thymidine analogue that is taken up preferentially by proliferating cells. FLT tracer uptake reflects thymidine kinase 1 activity, which is involved in DNA synthesis, and can be used as a measure of cell proliferation. In several tumour types, FLT uptake measured with PET corresponds to the Ki67 proliferation index, and its change is correlated with response to therapy [13, 14].

In glioma patients, FLT uptake has been used for tumour grading and is correlated with Ki67 proliferation index [15, 16]. Moreover, FLT PET has been found to perform better in predicting survival and recurrence in glioma patients than FDG PET and MRI [17, 18]. However, to date, no prospective study has been conducted to determine the ability of FLT PET to discriminate

between pseudoprogression and true progression. Therefore, the aim of this prospective study in patients with newly diagnosed GBM was to determine whether FLT PET scans, performed before and after chemoradiotherapy, can discriminate between true progression and pseudoprogression as measured by MRI after three courses of adjuvant TMZ. In addition, MRI responses were compared and verified in relation to the disease course during long-term follow-up.

Materials and methods

Patients and treatment

Patients with newly diagnosed GBM or gliosarcoma (WHO grade IV, hereafter referred to as GBM) who were eligible for standard treatment with radiotherapy and TMZ were prospectively included. After surgical resection or biopsy, patients were treated with radiotherapy consisting of 2 Gy irradiation 5 out of 7 days per week for 6 weeks, for a total dose of 60 Gy. Patients received concomitant TMZ orally at a dose of 75 mg/m² daily for 6 weeks. After a treatment break of 4 weeks, patients received up to six cycles of adjuvant TMZ (150–200 mg/m²) for 5 days every 28 days. The use of corticosteroids during treatment was recorded. No changes in treatment were introduced based on the results of the FLT PET scan. Overall survival was calculated from the date of informed consent to the date of death or last known date alive, censored at the time of analysis (end of December 2017). Written informed consent was obtained from all individual participants included in the study. The protocol was approved by the local medical ethics committee and registered with the Dutch trial register (NTR3680).

MRI imaging

Patients underwent standard radiological follow-up with MRI (1.5 T using T1, T2 and contrast-enhanced 3D T1 gradient echo sequences) within 72 h of surgery (baseline), 10 weeks after the start of treatment (4 weeks after completing chemoradiotherapy), 22 weeks after the start of treatment (after the third cycle of adjuvant TMZ or earlier as clinically indicated), and every 3 months thereafter. MRI data for this study were assessed by an independent neuroradiologist and a radiologist-in-training using the Macdonald criteria for tumour response evaluation [19]. Pseudoprogression was defined as progressive disease on MRI at 10 weeks, with stabilisation or reduction in enhancing lesions on MRI at 22 weeks. True progression was defined as progressive disease on MRI at both 10 weeks and 22 weeks. The MRI responses were confirmed in relation to the disease course during long-term survival follow-up of these patients.

FLT PET imaging

FLT was synthesized as described by Been et al. [20]. FLT PET scans were performed after surgery, but before the start of radiotherapy (baseline) and 10 weeks after the start of treatment (4 weeks after completing chemoradiotherapy). Patients were instructed to fast for a minimum of 4 h before intravenous injection of tracer. For FLT, 200 MBq was administered 30 min before the baseline PET scan (mean \pm SD 201.22 \pm 14.16 MBq) and follow-up scan (mean \pm SD 196.60 \pm 26.70 MBq). A 60-min dynamic protocol was used in the first three patients to determine the optimal timing, followed by an abbreviated, static protocol of 30 min in the remaining patients. PET scans were performed on either an HR+ ECAT Exact or an mCT PET scanner (Siemens, Knoxville, TN). Baseline and follow-up PET scans were performed on the same scanner in almost all patients. Both the ECAT Exact and mCT PET scanners were standardized according to The Netherlands protocol for standardization and quantification of FDG whole-body PET studies in multicentre trials, which ultimately formed the foundation for the European Association of Nuclear Medicine (EANM) procedure guidelines for tumour PET imaging [21–23].

The maximum standardized uptake value (SUV_{max}) was assessed according to EANM procedure guidelines by drawing a region of interest (ROI) around every lesion on a separate reconstruction [22]. For multiple lesions, the mean SUV_{max} was calculated. FLT PET scans were fused with the most recent MRI scan to differentiate actual tumour from postsurgery effects outside the cerebrum if needed. The SUV_{mean} for normal brain tissue was assessed by drawing a ROI in the contralateral brain tissue. Tumour and nontumour ROIs were drawn by the same clinical researcher and were confirmed by a nuclear medicine physician. Tumour-to-normal (T/N) ratios were determined by dividing the SUV_{max} of the tumour by the SUV_{mean} of the normal brain tissue. Threshold values for SUV_{max} and T/N ratio, and a FLT PET response, defined as a 25% decrease in SUV_{max} between the first and second FLT PET scan, were based on corresponding FLT studies in the literature [18, 24, 25].

Ki67 immunohistochemical staining

Deparaffinized GBM tissue from primary surgery or biopsy was used to evaluate the proliferation fraction of tumour cells (tissue slices of thickness 4 μ m). Antigen retrieval was performed using 10 mM Tris/1 mM EDTA (pH 9) in a microwave at 700 W. Endogenous peroxidase and biotin were blocked using routine techniques. The slides were incubated with the primary antibody, Ki67 (clone MIB-1; Dako, Glostrup, Denmark) at room temperature for 1 h, followed by application of the secondary antibody, peroxidase-conjugated rabbit anti-mouse serum (Dako), and the tertiary antibody,

peroxidase-conjugated goat anti-rabbit serum (Dako), for 30 min each. The first antibody was diluted 1/100 in 1% bovine serum albumin (BSA)/phosphate-buffered saline (PBS). The secondary and tertiary antibodies were diluted 1/100 in 1% BSA/PBS with 1% AB serum. Colour was developed with 3,3'-diaminobenzidine (Sigma, Zwijndrecht, The Netherlands) for 10 min. The slides were scanned for hot spots of proliferative activity. In one high-power field ($\times 400$ magnification) the fraction of Ki67-positive nuclei/total number of nuclei was determined.

Statistics

Taal et al. found that 18 of 85 patients (20%) had discordant MRI scans showing disease progression on the first follow-up scan 4 weeks after the end of radiotherapy followed by stabilisation or a reduction in the contrast-enhanced lesions on MRI at 22 weeks, indicating pseudoprogression [3]. McNemar's test showed that five discordant MRI scans in the absence of discordant FLT PET scans would be sufficient to prove the superiority of FLT PET over MRI for discriminating between true progression and pseudoprogression. Based on these assumptions, at least 25 patients were needed for this study.

An independent samples *t* test and the Mann–Whitney *U* test were used to compare FLT uptake and T/N ratios, respectively, between patients with and without pseudoprogression. To discriminate between true progression and pseudoprogression, receiver operating characteristic curves were used to find an optimal cut-off value for FLT uptake and changes in uptake. Fisher's exact test was used to determine if FLT PET could accurately identify patients with pseudoprogression, based on optimal cut-off values. Kaplan–Meier curves with the log-rank test were used to analyse survival in our long-term survival follow-up. An additional multiple Cox regression analysis was performed on survival data to correct for clinical variables (i.e. tumour extent and size, steroid use and Ki67 proliferation index). Furthermore, hazard ratios (HRs) for clinical variables were calculated and are reported with 95% confidence intervals (CIs). Lastly, a Pearson correlation test was used to calculate correlations between FLT uptake and proliferation index. A two-sided *p* value of <0.05 was considered significant. Statistics were calculated using IBM SPSS Statistics 22. Graphs were generated using GraphPad Prism version 7.02 for Windows.

Results

Patients

Of 30 patients (28 with GBM and 2 with gliosarcoma, WHO grade IV) included between November 2009 and November 2012 (Table 1), five were not evaluable for pseudoprogression due to early death, salvage surgery or clinical deterioration

Table 1 Patient characteristics

Characteristic	Value
Age (years), median (range)	58 (33–68)
Sex, <i>n</i>	
Male	17
Female	13
Tumour type, <i>n</i>	
Glioblastoma	26
Secondary glioblastoma	2
Gliosarcoma	2
Type of intervention, <i>n</i>	
Biopsy	3
Surgical resection	27
Completed treatment, <i>n</i>	
Radiotherapy	29
Concomitant temozolomide	23
Adjuvant temozolomide ^a	11

^a Of 27 patients available for analysis

that prevented further participation in the study, and one was excluded from the pseudoprogression analysis as only a baseline MRI scan before tumour resection was available. The CONSORT diagram is shown in Fig. 1.

Baseline FLT PET scans were performed 4.9 ± 3.8 days before the start of radiotherapy, except in two patients who had their baseline FLT PET scan 2 and 4 days after the start of radiotherapy for logistic reasons. Follow-up FLT PET scans were performed 27.0 ± 8.0 days after completion of radiotherapy. Three patients had their follow-up FLT PET scan 1 day after the start of adjuvant TMZ. Finally, for logistic reasons two patients had their FLT PET scan 6 and 22 days after the start of adjuvant TMZ, respectively.

Pseudoprogression as defined by MRI response

A total of 24 patients were analysed for pseudoprogression (Fig. 1). The mean SUV_{max} values at baseline and at 10 weeks in these 24 patients were 1.96 ± 1.00 and 1.28 ± 0.53 , respectively. Pseudoprogression was observed in seven patients, and true progression in seven other patients (Fig. 2). Ten patients had either stable disease or a complete response on MRI after 10 weeks (Table 2). Six patients, of whom one had pseudoprogression and another had true progression, initially showed no baseline FLT uptake due to a macroscopic gross total resection of their tumour. Therefore, some of the pseudoprogression analyses had to be performed in the remaining patients.

Patients with pseudoprogression had mean SUV_{max} values of 2.01 ± 1.08 at baseline and 1.41 ± 0.65 at 10 weeks, compared with 2.07 ± 1.11 at baseline and 1.28 ± 0.62 at 10 weeks in patients with true progression. There was no significant difference between patients with pseudoprogression and those with true progression in SUV_{max} at baseline ($p = 0.928$), SUV_{max} at 10 weeks ($p = 0.699$), change in SUV_{max} ($p = 0.567$) and T/N ratio ($p = 0.699$) on FLT PET scans. Furthermore, FLT parameters in patients with pseudoprogression and those with true progression did not significantly differ from the FLT parameters in patients with stable disease or complete response.

Two of the patients with pseudoprogression were identified based on FLT uptake reduction, while three patients with true progression also showed a decrease in SUV_{max} of more than 25% (sensitivity 29%, specificity 43%). Furthermore, cut-off values identified as optimal by others for identifying recurrent tumour with a SUV of ≥ 1.34 and a T/N ratio of ≥ 4.94 were applied to FLT PET scans at 10 weeks [24, 25]. However, this approach did not provide an accurate prediction in all patients.

Fig. 1 CONSORT diagram

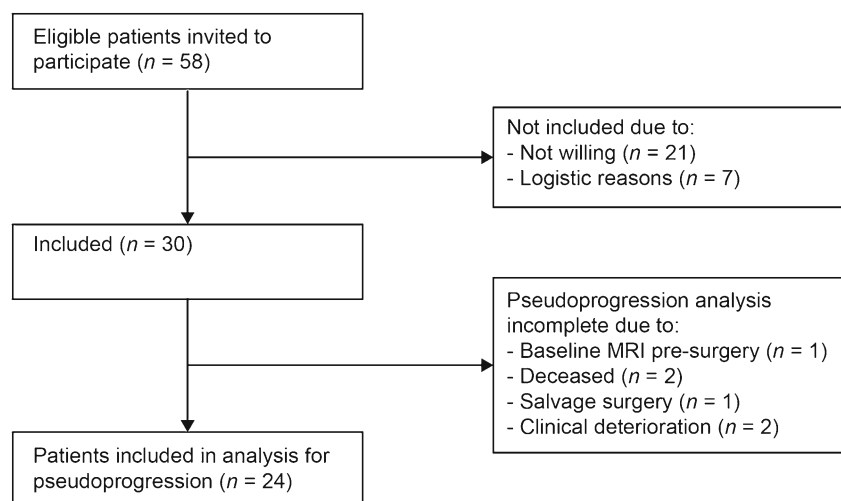

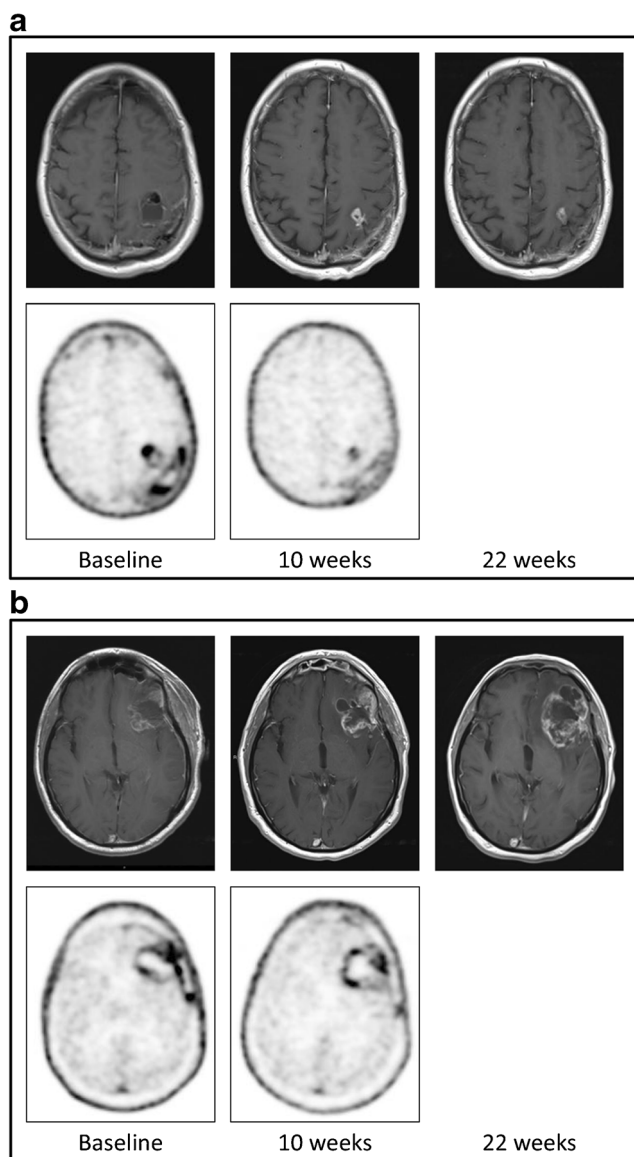

Fig. 2 MRI and FLT PET imaging in a patient with (a) pseudoprogression and (b) true progression: top row: MRI images at baseline (left), 10 weeks (centre) and 22 weeks (right); bottom row: PET images at baseline (left) and 10 weeks (right). FLT PET images showed a SUV_{max} of 1.44 at baseline and 0.74 at 10 weeks in the patient with pseudoprogression, and 3.70 at baseline and 1.80 at 10 weeks in the patient with true progression

ROC curves showed no other reasonable cut-off value for any parameter.

Long-term follow-up

In all 30 patients, a baseline FLT PET scan was available. However, five patients showed no FLT uptake on baseline FLT PET. Therefore, survival analyses with SUV_{max} at baseline were based on 25 patients. At the end of December 2017, 27 patients had died and three were censored at the date last known to be alive. The

median overall survival in all patients was 14.1 months (95% CI 3.4–24.8 months).

SUV_{max} at baseline and 10 weeks were both significantly correlated with survival (HR = 3.03, 95% CI 1.72–5.33, $p < 0.001$, and HR = 5.16, 95% CI 1.83–14.55, $p = 0.002$, respectively). The correlation between change in SUV_{max} (ΔSUV_{max}) and survival almost reached the standard level of statistical significance (HR = 0.44, 95% CI 0.19–1.03, $p = 0.059$). When compared to the response defined by MRI after three cycles of adjuvant TMZ, MRI response was more significantly associated with survival ($p = 0.028$) than SUV_{max} at baseline ($p = 0.048$) and at follow-up ($p = 0.044$).

Furthermore, use of steroids, tumour size and extent of disease were significantly associated with survival ($p = 0.007$, $p = 0.001$ and $p = 0.047$, respectively). After correction for these clinical variables, SUV_{max} at baseline remained significantly correlated with survival (HR = 6.82, 95% CI 1.31–35.42, $p = 0.022$; Table 3). Furthermore, the results of the subgroup analysis, excluding six patients who were scanned during radiotherapy or TMZ treatment, were comparable to those of the main analysis.

Proliferation index

In the 28 patients with specimens available for Ki67 staining, the mean SUV_{max} at baseline and at 10 weeks, and ΔSUV_{max} did not correlate with the Ki67 index of the tumour tissue before treatment ($r = 0.233$, $p = 0.285$; $r = -0.321$, $p = 0.145$; and $r = -0.191$, $p = 0.420$, respectively).

Discussion

In this small, prospective trial, we defined pseudoprogression and true progression based on both MRI scans, and compared MRI responses with the disease course during long-term follow-up. Changes in SUV_{max} (ΔSUV_{max}) between the FLT PET scan at baseline and 10 weeks did not discriminate between true progression and pseudoprogression as defined by MRI. Interestingly, during long-term follow-up, ΔSUV_{max} between baseline and 10 weeks showed a tendency to be associated with improved survival. Furthermore, in the 24 patients included in our analysis, a lower baseline FLT uptake did not correlate with Ki67 index, but was predictive of a longer survival.

Despite the urgent need to distinguish between true progression and pseudoprogression in GBM patients, this is one of the few prospective studies that has assessed the ability of FLT PET imaging to distinguish pseudoprogression from true progression with long-term follow-up [26]. To date, mainly retrospective studies have been performed in patients with radiological suspicion of recurrent brain tumour at different time points, and these have shown variable results. In one study, FLT PET had a low specificity for distinguishing

Table 2 Overview of results in all included patients

Category	Patient no.	SUV _{max} baseline	T/N baseline	SUV _{max} 10 weeks	T/N 10 weeks	Change SUV _{max} (%)	MRI 10 weeks	MRI 22 weeks	Ki67 (%)	Overall survival (months)
Pseudoprogression	3	NU	ND	0.81	3.1	ND	PD	SD	35	31.9
	4 ^a	1.73	5.6	1.58	6.3	−8.7	PD	SD	35	16.8
	14	1.23	3.0	1.14	3.5	−7.3	PD	SD	60	45.3
	15	1.90	5.3	1.61	4.0	−15.3	PD	SD	18	9.5
	18	4.17	8.7	2.67	3.3	−36.0	PD	SD	ND	9.4
	25	1.61	6.0	1.33	3.9	−17.4	PD	SD	50	41.2
	28	1.44	7.6	0.74	4.1	−48.6	PD	SD	50	50.2 ^c
	8	2.18	14.5	0.74	4.4	−66.1	PD	PD	50	19.3
Progressive disease	13	NU	ND	0.96	1.7	ND	PD	PD	25	8.8
	20	1.38	3.9	1.68	2.8	21.7	PD	PD	30	11.3
	21	1.59	5.9	0.85	2.3	−46.5	PD	PD	25	59.4 ^c
	22 ^{a,b}	0.65	2.0	0.68	2.7	4.6	PD	PD	20	13.6
	27	3.70	9.5	1.80	5.3	−51.4	PD	PD	50	5.9
	29	2.93	8.1	2.23	5.9	−23.9	PD	PD	7	7.5
Other	2	NU	ND	NU	ND	ND	SD	SD	40	40.3
	5	1.24	3.1	1.46	3.2	17.7	SD	PD	40	19.7
	6 ^a	1.75	4.4	0.95	2.9	−45.7	SD	SD	30	31.2
	9	2.43	6.2	1.14	2.5	−53.1	SD	SD	30	24.0
	10	NU	ND	NU	ND	ND	CR	PD	10	14.1
	11 ^a	NU	ND	NU	ND	ND	CR	CR	50	28.4
	16	3.00	5.9	1.26	2.6	−58.0	SD	PD	19	9.7
	19	1.10	2.0	1.00	1.9	−9.1	SD	SD	40	62.2 ^c
	23 ^{a,b}	0.35	1.5	NU	ND	ND	CR	CR	15	19.4
	26	2.85	16.8	0.93	5.5	−67.4	SD	PD	60	6.4
Excluded from analysis	1	1.55	3.4	1.33	2.8	−14.2	NE	SD	30	29.0
	7	1.59	7.6	1.34	8.4	−15.7	PD	PD	25	10.0
	12 ^a	2.84	9.8	1.64	5.1	−42.3	SD	ND	30	4.1
	17	5.02	9.0	ND	ND	ND	ND	ND	50	1.3
	24	1.64	6.6	ND	ND	ND	SD	ND	20	8.7
	30	1.42	3.3	ND	ND	ND	SD	SD	ND	10.6

CR complete response, PD progressive disease, SD stable disease, ND not done, NE not evaluable, NU no uptake

^a Patient underwent follow-up FLT PET during adjuvant temozolomide treatment (range 1–22 days)

^b Patient underwent baseline FLT PET during radiotherapy (range 2–4 days)

^c Patient censored at date last known alive

recurrent tumour from benign lesions in 20 patients [25]. Three other studies were able to discriminate between true progression and radionecrosis in 15, 19 and 21 glioma patients, respectively, using FLT kinetic values and the T/N ratio [24, 27, 28].

MRI is still considered the optimal modality for the assessment of treatment response and effects [3]. Consequently, changes on MRI at 10 and 22 weeks were used in our study to define pseudoprogression and true progression. Unfortunately, at the time of this study, the RANO criteria for glioma response evaluation on MRI were still under development, and therefore, the MacDonald criteria were used

instead. As well as the imaging characteristics on conventional contrast-enhanced T1-weighted MRI images, the RANO response criteria also include characteristics on T2-weighted and fluid-attenuated inversion recovery (FLAIR) images [29]. However, due to the difficulty in identifying tumour lesions without contrast enhancement and the quantitative evaluation of the degree of T2/FLAIR changes to define tumour progression, an adequate assessment of treatment response or tumour recurrence with the help of the RANO criteria remains problematic [30, 31].

A key limitation of FLT, in contrast to MET, FET and F-DOPA amino acid tracers, is that FLT uptake is primarily

Table 3 Univariate and multivariate survival analyses

		No. of events/no. of patients	Hazard ratio (95% CI)	<i>p</i> value
Univariate analysis				
SUV _{max} at baseline		–	3.03 (1.72–5.33)	<0.001
SUV _{max} at 10 weeks		–	5.16 (1.83–14.55)	0.002
ΔSUV _{max}		–	0.44 (0.19–1.03)	0.059
Use of steroids	No	8/10	1	0.007
	Yes	19/20	3.21 (1.37–7.53)	
Tumour size (mm ²)		–	1.00 (1.000–1.001)	0.001
Tumour extent	Single lobe	19/22	1	0.047
	Multiple lobes	8/8	2.37 (1.01–5.55)	
Ki67 (%)		–	0.97 (0.94–1.01)	0.095
Multivariate analysis				
SUV _{max} at baseline		–	6.82 (1.31–35.42)	0.022
SUV _{max} at 10 weeks		–	5.01 (0.62–40.56)	0.131
ΔSUV _{max}		–	0.42 (0.12–1.45)	0.170
Use of steroids	No	8/10	1	0.554
	Yes	19/20	1.50 (0.39–5.70)	
Tumour size (mm ²)		–	1.00 (1.000–1.004)	0.011
Tumour extent	Single lobe	19/22	1	0.022
	Multiple lobes	8/8	18.38 (1.54–219.96)	
Ki67 (%)		–	1.01 (0.97–1.06)	0.595

restricted to contrast-enhancing tumour lesions due to its dependence on the permeability and tumour disruption of the blood–brain barrier [31, 32]. Therefore, the inability to accurately discriminate between true progression and pseudoprogression in our prospective study with FLT PET may well have been due to the fact that FLT uptake in high-grade gliomas reflects not only trapping of FLT in proliferating tumour cells, but also disruption of the blood–brain barrier [33]. As a result, areas showing true progression as well as pseudoprogression would show an increased FLT uptake.

An important limitation of this study is that only SUV_{max} was used for quantification of FLT uptake. The use of SUV_{max} does not take into account the heterogeneity in FLT uptake. Therefore, kinetic analysis might be of interest to distinguish between FLT uptake due to proliferation and FLT leakage that results from disruption of the blood–brain barrier, as shown in previous studies [33–36]. In addition, kinetic analysis would support the correct interpretation of the static FLT data. Unfortunately, kinetic analysis could not be performed in the present study, as FLT PET scans were performed 30 min after tracer injection. However, SUV_{max} is easy to obtain, is mostly used in clinical practice with FDG PET imaging, and has been proven to be robust. In glioma, SUV_{max} quantification of FLT uptake has a repeatability coefficient of 23%, which seems to be better than corresponding values for FDG PET [37, 38]. Furthermore, in other studies FLT kinetic values have been found to be well correlated with SUV parameters [39, 40]. Several studies have suggested other parameters for

quantification of FLT PET, such as proliferative volume and parametric response maps [12, 41]. Due to the small numbers of patients and the different approaches used for quantification, direct comparison of the results is difficult.

Lastly, it is difficult to determine the optimal timing of serial FLT PET imaging before and during GBM treatment. Since the aim of this study was to differentiate between true progression and pseudoprogression after chemoradiotherapy, the baseline FLT PET scan was performed after surgery. Imaging before surgery would have revealed tumour uptake, but most patients undergo a gross total resection of tumour tissue. However, imaging after surgery can also lead to increased FLT uptake due to increased blood flow and proliferation as part of the wound healing process. This might also explain the lack of correlation between FLT uptake and the Ki67 index in our study, in contrast to the results of previous studies, in which the FLT PET scans were often performed before surgery [15–17].

Interestingly, FLT PET uptake at baseline and at 10 weeks was significantly correlated with survival. Furthermore, a decrease in FLT uptake over time also showed a tendency to be associated with improved survival ($p = 0.059$). After correction for clinical variables, only baseline FLT uptake remained significantly associated with survival. However, previous studies have also confirmed that (change in) FLT uptake is a strong independent predictor of survival [12, 18, 42]. This is in line with the results of imaging studies using FET and F-DOPA amino acid PET tracers [11, 12]. Therefore, FLT

uptake may still provide useful prognostic information in patients with GBM.

Conclusion

Our study suggests that further evaluation of FLT PET imaging is warranted to define its ability to discriminate between pseudoprogression and true progression in GBM patients treated with chemoradiotherapy, as this remains an urgent unmet need.

Acknowledgments The clinical protocol was drafted at the ECCO-AACR-EORTC-ESMO Workshop Flims, Switzerland, 2008, on Methods in Clinical Cancer Research.

Compliance with ethical standards

Conflicts of interest None.

Ethical approval All procedures performed in studies involving human participants were in accordance with the ethical standards of the institutional and national research committee and in compliance with the principles of the 1964 Declaration of Helsinki and its later amendments or comparable ethical standards.

Informed consent Informed consent was obtained from all individual participants included in the study.

Open Access This article is distributed under the terms of the Creative Commons Attribution 4.0 International License (<http://creativecommons.org/licenses/by/4.0/>), which permits unrestricted use, distribution, and reproduction in any medium, provided you give appropriate credit to the original author(s) and the source, provide a link to the Creative Commons license, and indicate if changes were made.

References

- Dolecek TA, Propp JM, Stroup NE, Kruchko C. CBTRUS statistical report: primary brain and central nervous system tumors diagnosed in the United States in 2005–2009. *Neuro Oncol*. 2012;14(Suppl 5):v1–49. <https://doi.org/10.1093/neuonc/nos218>.
- Stupp R, Hegi ME, Mason WP, van den Bent MJ, Taphoorn MJ, Janzer RC, et al. Effects of radiotherapy with concomitant and adjuvant temozolomide versus radiotherapy alone on survival in glioblastoma in a randomised phase III study: 5-year analysis of the EORTC-NCIC trial. *Lancet Oncol*. 2009;10:459–66. [https://doi.org/10.1016/s1470-2045\(09\)70025-7](https://doi.org/10.1016/s1470-2045(09)70025-7).
- Taal W, Brandsma D, de Bruin HG, Bromberg JE, Swaak-Kragten AT, Smitt PA, et al. Incidence of early pseudo-progression in a cohort of malignant glioma patients treated with chemoradiation with temozolomide. *Cancer*. 2008;113:405–10. <https://doi.org/10.1002/cncr.23562>.
- Brandsma D, Stalpers L, Taal W, Sminia P, van den Bent MJ. Clinical features, mechanisms, and management of pseudoprogression in malignant gliomas. *Lancet Oncol*. 2008;9:453–61. [https://doi.org/10.1016/s1470-2045\(08\)70125-6](https://doi.org/10.1016/s1470-2045(08)70125-6).
- Fink J, Born D, Chamberlain MC. Pseudoprogression: relevance with respect to treatment of high-grade gliomas. *Curr Treat Options Oncol*. 2011;12:240–52. <https://doi.org/10.1007/s11864-011-0157-1>.
- Dunet V, Rossier C, Buck A, Stupp R, Prior JO. Performance of 18F-fluoro-ethyl-tyrosine (18F-FET) PET for the differential diagnosis of primary brain tumor: a systematic review and metaanalysis. *J Nucl Med*. 2012;53:207–14. <https://doi.org/10.2967/jnumed.111.096859>.
- Glaudemans AW, Enting RH, Heesters MA, Dierckx RA, van Rheenen RW, Walenkamp AM, et al. Value of 11C-methionine PET in imaging brain tumours and metastases. *Eur J Nucl Med Mol Imaging*. 2013;40:615–35. <https://doi.org/10.1007/s00259-012-2295-5>.
- Lapa C, Linsenmann T, Monoranu CM, Samnick S, Buck AK, Bluemel C, et al. Comparison of the amino acid tracers 18F-FET and 18F-DOPA in high-grade glioma patients. *J Nucl Med*. 2014;55:1611–6. <https://doi.org/10.2967/jnumed.114.140608>.
- Kratochwil C, Combs SE, Leotta K, Afshar-Oromieh A, Rieken S, Debus J, et al. Intra-individual comparison of 18F-FET and 18F-DOPA in PET imaging of recurrent brain tumors. *Neuro Oncol*. 2014;16:434–40. <https://doi.org/10.1093/neuonc/not199>.
- Hutterer M, Nowosielski M, Putzer D, Jansen NL, Seiz M, Schocke M, et al. [18F]-fluoro-ethyl-L-tyrosine PET: a valuable diagnostic tool in neuro-oncology, but not all that glitters is glioma. *Neuro Oncol*. 2013;15:341–51. <https://doi.org/10.1093/neuonc/nos300>.
- Galldiks N, Rapp M, Stoffels G, Fink GR, Shah NJ, Coenen HH, et al. Response assessment of bevacizumab in patients with recurrent malignant glioma using [18F]Fluoroethyl-L-tyrosine PET in comparison to MRI. *Eur J Nucl Med Mol Imaging*. 2013;40:22–33. <https://doi.org/10.1007/s00259-012-2251-4>.
- Harris RJ, Cloughesy TF, Pope WB, Nghiemphu PL, Lai A, Zaw T, et al. 18F-FDOPA and 18F-FLT positron emission tomography parametric response maps predict response in recurrent malignant gliomas treated with bevacizumab. *Neuro Oncol*. 2012;14:1079–89. <https://doi.org/10.1093/neuonc/nos141>.
- Salskov A, Tammisetti VS, Grierson J, Vesselle H. FLT: measuring tumor cell proliferation in vivo with positron emission tomography and 3'-deoxy-3'-[18F]fluorothymidine. *Semin Nucl Med*. 2007;37:429–39. <https://doi.org/10.1053/j.semnuclmed.2007.08.001>.
- Shields AF, Grierson JR, Dohmen BM, Machulla HJ, Stayanoff JC, Lawhom-Crews JM, et al. Imaging proliferation in vivo with [F-18]FLT and positron emission tomography. *Nat Med*. 1998;4:1334–6. <https://doi.org/10.1038/33337>.
- Choi SJ, Kim JS, Kim JH, Oh SJ, Lee JG, Kim CJ, et al. [18F]3'-deoxy-3'-fluorothymidine PET for the diagnosis and grading of brain tumors. *Eur J Nucl Med Mol Imaging*. 2005;32:653–9. <https://doi.org/10.1007/s00259-004-1742-3>.
- Saga T, Kawashima H, Araki N, Takahashi JA, Nakashima Y, Higashi T, et al. Evaluation of primary brain tumors with FLT-PET: usefulness and limitations. *Clin Nucl Med*. 2006;31:774–80. <https://doi.org/10.1097/01.rlu.0000246820.14892.d2>.
- Chen W, Cloughesy T, Kamdar N, Satyamurthy N, Bergsneider M, Liau L, et al. Imaging proliferation in brain tumors with 18F-FLT PET: comparison with 18F-FDG. *J Nucl Med*. 2005;46:945–52.
- Chen W, Delaloye S, Silverman DH, Geist C, Czernin J, Sayre J, et al. Predicting treatment response of malignant gliomas to bevacizumab and irinotecan by imaging proliferation with [18F] fluorothymidine positron emission tomography: a pilot study. *J Clin Oncol*. 2007;25:4714–21. <https://doi.org/10.1200/jco.2006.10.5825>.
- Macdonald DR, Cascino TL, Schold SC Jr, Cairncross JG. Response criteria for phase II studies of supratentorial malignant glioma. *J Clin Oncol*. 1990;8:1277–80. <https://doi.org/10.1200/jco.1990.8.7.1277>.

20. Been LB, Hoekstra HJ, Suurmeijer AJ, Jager PL, van der Laan BF, Elsinga PH. [18F]FLT-PET and [18F]FDG-PET in the evaluation of radiotherapy for laryngeal cancer. *Oral Oncol.* 2009;45:e211–5. <https://doi.org/10.1016/j.oraloncology.2009.07.008>.
21. Boellaard R, Oyen WJ, Hoekstra CJ, Hoekstra OS, Visser EP, Willemsen AT, et al. The Netherlands protocol for standardisation and quantification of FDG whole body PET studies in multi-centre trials. *Eur J Nucl Med Mol Imaging.* 2008;35:2320–33. <https://doi.org/10.1007/s00259-008-0874-2>.
22. Boellaard R, O'Doherty MJ, Weber WA, Mottaghay FM, Lonsdale MN, Stroobants SG, et al. FDG PET and PET/CT: EANM procedure guidelines for tumour PET imaging: version 1.0. *Eur J Nucl Med Mol Imaging.* 2010;37:181–200. <https://doi.org/10.1007/s00259-009-1297-4>.
23. Boellaard R, Delgado-Bolton R, Oyen WJ, Giammarile F, Tatsch K, Eschner W, et al. FDG PET/CT: EANM procedure guidelines for tumour imaging: version 2.0. *Eur J Nucl Med Mol Imaging.* 2015;42:328–54. <https://doi.org/10.1007/s00259-014-2961-x>.
24. Spence AM, Muzi M, Link JM, O'Sullivan F, Eary JF, Hoffman JM, et al. NCI-sponsored trial for the evaluation of safety and preliminary efficacy of 3'-deoxy-3'-[18F]fluorothymidine (FLT) as a marker of proliferation in patients with recurrent gliomas: preliminary efficacy studies. *Mol Imaging Biol.* 2009;11:343–55. <https://doi.org/10.1007/s11307-009-0215-2>.
25. Hong IK, Kim JH, Ra YS, Kwon DH, Oh SJ, Kim JS. Diagnostic usefulness of 3'-deoxy-3'-[18F]fluorothymidine positron emission tomography in recurrent brain tumor. *J Comput Assist Tomogr.* 2011;35:679–84. <https://doi.org/10.1097/RCT.0b013e3182345b0e>.
26. Laymon CM, Oborski MJ, Lee VK, Davis DK, Wiener EC, Lieberman FS, et al. Combined imaging biomarkers for therapy evaluation in glioblastoma multiforme: correlating sodium MRI and F-18 FLT PET on a voxel-wise basis. *Magn Reson Imaging.* 2012;30:1268–78. <https://doi.org/10.1016/j.mri.2012.05.011>.
27. Enslow MS, Zollinger LV, Morton KA, Butterfield RI, Kadmas DJ, Christian PE, et al. Comparison of 18F-fluorodeoxyglucose and 18F-fluorothymidine PET in differentiating radiation necrosis from recurrent glioma. *Clin Nucl Med.* 2012;37:854–61. <https://doi.org/10.1097/RLU.0b013e318262c76a>.
28. Shishido H, Kawai N, Miyake K, Yamamoto Y, Nishiyama Y, Tamiya T. Diagnostic value of 11C-methionine (MET) and 18F-Fluorothymidine (FLT) positron emission tomography in recurrent high-grade gliomas; differentiation from treatment-induced tissue necrosis. *Cancers (Basel).* 2012;4:244–56. <https://doi.org/10.3390/cancers4010244>.
29. Wen PY, Macdonald DR, Reardon DA, Cloughesy TF, Sorensen AG, Galanis E, et al. Updated response assessment criteria for high-grade gliomas: Response Assessment in Neuro-Oncology Working Group. *J Clin Oncol.* 2010;28:1963–72. <https://doi.org/10.1200/jco.2009.26.3541>.
30. Chinot OL, Macdonald DR, Abrey LE, Zahlmann G, Kerloeguen Y, Cloughesy TF. Response assessment criteria for glioblastoma: practical adaptation and implementation in clinical trials of antiangiogenic therapy. *Curr Neurol Neurosci Rep.* 2013;13:347. <https://doi.org/10.1007/s11910-013-0347-2>.
31. Hutterer M, Hattungen E, Palm C, Proescholdt MA, Hau P. Current standards and new concepts in MRI and PET response assessment of antiangiogenic therapies in high-grade glioma patients. *Neuro Oncol.* 2015;17:784–800. <https://doi.org/10.1093/neuonc/nou322>.
32. Nowosielski M, DiFranco MD, Putzer D, Seiz M, Recheis W, Jacobs AH, et al. An intra-individual comparison of MRI, [18F]-FET and [18F]-FLT PET in patients with high-grade gliomas. *PLoS One.* 2014;9:e95830. <https://doi.org/10.1371/journal.pone.0095830>.
33. Muzi M, Spence AM, O'Sullivan F, Mankoff DA, Wells JM, Grierson JR, et al. Kinetic analysis of 3'-deoxy-3'-18F-fluorothymidine in patients with gliomas. *J Nucl Med.* 2006;47:1612–21.
34. Ullrich R, Backes H, Li H, Kracht L, Miletic H, Kesper K, et al. Glioma proliferation as assessed by 3'-fluoro-3'-deoxy-L-thymidine positron emission tomography in patients with newly diagnosed high-grade glioma. *Clin Cancer Res.* 2008;14:2049–55. <https://doi.org/10.1158/1078-0432.ccr-07-1553>.
35. Backes H, Ullrich R, Neumaier B, Kracht L, Wienhard K, Jacobs AH. Noninvasive quantification of 18F-FLT human brain PET for the assessment of tumour proliferation in patients with high-grade glioma. *Eur J Nucl Med Mol Imaging.* 2009;36:1960–7. <https://doi.org/10.1007/s00259-009-1244-4>.
36. Wardak M, Schiepers C, Dahlbom M, Cloughesy T, Chen W, Satyamurthy N, et al. Discriminant analysis of 18F-fluorothymidine kinetic parameters to predict survival in patients with recurrent high-grade glioma. *Clin Cancer Res.* 2011;17:6553–62. <https://doi.org/10.1158/1078-0432.ccr-10-3290>.
37. Lodge MA, Holdhoff M, Leal JP, Bag AK, Nabors LB, Mintz A, et al. Repeatability of 18F-FLT PET in a multicenter study of patients with high-grade glioma. *J Nucl Med.* 2017;58:393–8. <https://doi.org/10.2967/jnumed.116.178434>.
38. Velasquez LM, Boellaard R, Kollia G, Hayes W, Hoekstra OS, Lammertsma AA, et al. Repeatability of 18F-FDG PET in a multicenter phase I study of patients with advanced gastrointestinal malignancies. *J Nucl Med.* 2009;50:1646–54. <https://doi.org/10.2967/jnumed.109.063347>.
39. Price SJ, Fryer TD, Cleij MC, Dean AF, Joseph J, Salvador R, et al. Imaging regional variation of cellular proliferation in gliomas using 3'-deoxy-3'-[18F]fluorothymidine positron-emission tomography: an image-guided biopsy study. *Clin Radiol.* 2009;64:52–63. <https://doi.org/10.1016/j.crad.2008.01.016>.
40. Schiepers C, Dahlbom M, Chen W, Cloughesy T, Czernin J, Phelps ME, et al. Kinetics of 3'-deoxy-3'-18F-fluorothymidine during treatment monitoring of recurrent high-grade glioma. *J Nucl Med.* 2010;51:720–7. <https://doi.org/10.2967/jnumed.109.068361>.
41. Idema AJ, Hoffmann AL, Boogaarts HD, Troost EG, Wesseling P, Heerschap A, et al. 3'-Deoxy-3'-18F-fluorothymidine PET-derived proliferative volume predicts overall survival in high-grade glioma patients. *J Nucl Med.* 2012;53:1904–1910. <https://doi.org/10.2967/jnumed.112.105544>.
42. Schwarzenberg J, Czernin J, Cloughesy TF, Ellingson BM, Pope WB, Geist C, et al. 3'-deoxy-3'-18F-fluorothymidine PET and MRI for early survival predictions in patients with recurrent malignant glioma treated with bevacizumab. *J Nucl Med.* 2012;53:29–36. <https://doi.org/10.2967/jnumed.111.092387>.