

University of Groningen

Snow white

Lameijer, H.; Kwant, M.; Doff-Holman, M.

Published in:
 Netherlands Heart Journal

DOI:
[10.1007/s12471-017-1017-9](https://doi.org/10.1007/s12471-017-1017-9)

IMPORTANT NOTE: You are advised to consult the publisher's version (publisher's PDF) if you wish to cite from it. Please check the document version below.

Document Version
 Publisher's PDF, also known as Version of record

Publication date:
 2017

[Link to publication in University of Groningen/UMCG research database](#)

Citation for published version (APA):

Lameijer, H., Kwant, M., & Doff-Holman, M. (2017). Snow white. *Netherlands Heart Journal*, 25(12), 691-692. <https://doi.org/10.1007/s12471-017-1017-9>

Copyright

Other than for strictly personal use, it is not permitted to download or to forward/distribute the text or part of it without the consent of the author(s) and/or copyright holder(s), unless the work is under an open content license (like Creative Commons).

The publication may also be distributed here under the terms of Article 25fa of the Dutch Copyright Act, indicated by the "Taverne" license. More information can be found on the University of Groningen website: <https://www.rug.nl/library/open-access/self-archiving-pure/taverne-amendment>.

Take-down policy

If you believe that this document breaches copyright please contact us providing details, and we will remove access to the work immediately and investigate your claim.

Downloaded from the University of Groningen/UMCG research database (Pure): <http://www.rug.nl/research/portal>. For technical reasons the number of authors shown on this cover page is limited to 10 maximum.

Snow white

H. Lameijer¹ · M. Kwant¹ · M. Doff-Holman¹

Published online: 13 July 2017

© The Author(s) 2017. This article is an open access publication.

A 56-year-old man, admitted to a forensic psychiatric centre, presented at our emergency department. He had been found indoors in a chair, unconscious (Glasgow coma score 1–1–1), duration unknown, with shallow breathing and symmetrical pinpoint pupils. We suspected opioid intoxication and administered naloxone 0.1 mg twice intravenously, without sufficient effect on consciousness or respiration. We sedated, intubated and mechanically ventilated the patient to protect the airway and provide respiratory support. At our emergency department his respiration was stable, with a pulse of 56 bpm without cardiac murmurs, blood pressure 130/80 mm Hg, and a capillary refill time <2 s. His pupils remained pinpoint and an intravenous needle puncture wound was observed in his left arm. Cerebral computed tomography was performed and excluded intracerebral haemorrhage and basilar thrombosis. An electrocardiogram was performed (Fig. 1). What abnormalities can be observed and what do they suggest? What are the implications for further management of this patient?

Answer

You will find the answer elsewhere in this issue.

Open Access This article is distributed under the terms of the Creative Commons Attribution 4.0 International License (<http://creativecommons.org/licenses/by/4.0/>), which permits unrestricted use, distribution, and reproduction in any medium, provided you give appropriate credit to the original author(s) and the source, provide a link to the Creative Commons license, and indicate if changes were made.

✉ H. Lameijer
h.lameijer@umcg.nl

¹ Department of Emergency Medicine, University Medical Centre Groningen, University of Groningen, Groningen, The Netherlands



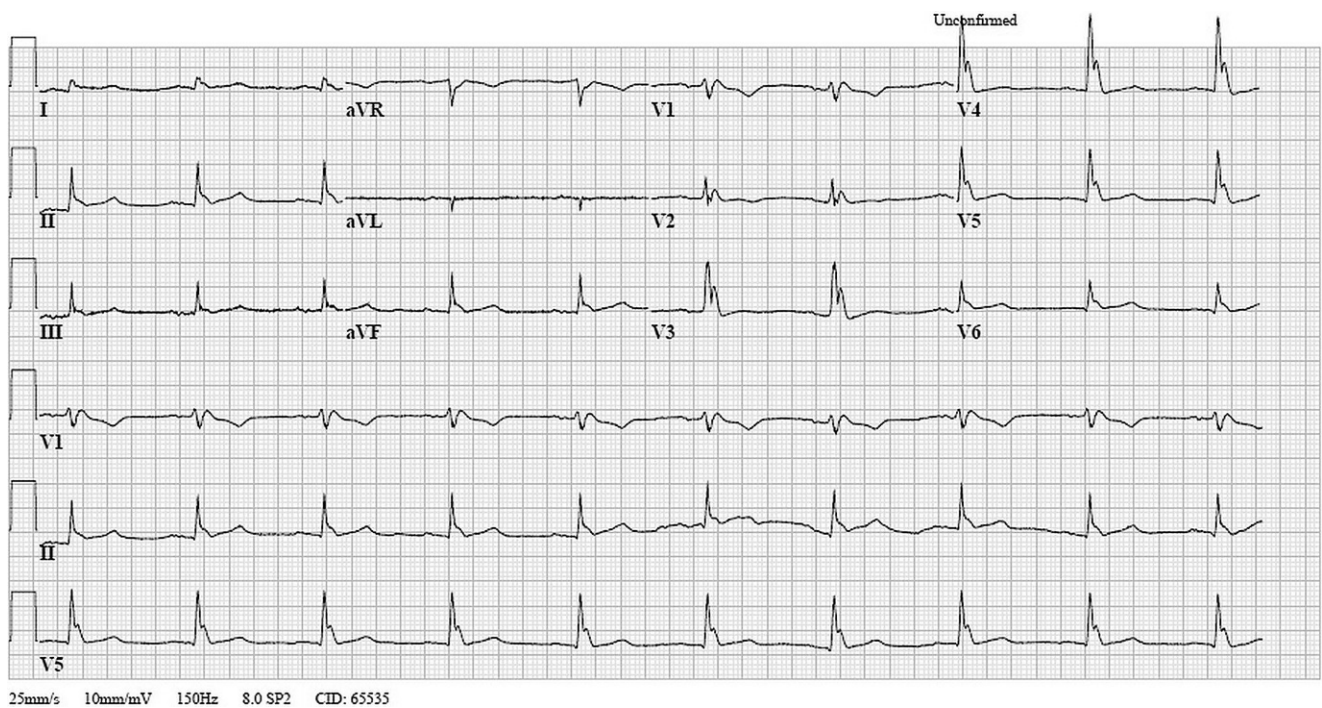

Fig. 1 Electrocardiogram made after primary survey

Advertisement placed here.



Houten 2017

Advertisement placed here.



Houten 2017