

University of Groningen

Orthopaedic management of Hurler's disease after hematopoietic stem cell transplantation

van der Linden, Marleen H.; Kruijt, Moyo C.; Sakkers, Ralph J. B.; de Koning, Tom J.; Oner, F. Cumhur; Castelein, Rene M.

Published in:
Journal of Inherited Metabolic Disease

DOI:
[10.1007/s10545-011-9304-x](https://doi.org/10.1007/s10545-011-9304-x)

IMPORTANT NOTE: You are advised to consult the publisher's version (publisher's PDF) if you wish to cite from it. Please check the document version below.

Document Version
Publisher's PDF, also known as Version of record

Publication date:
2011

[Link to publication in University of Groningen/UMCG research database](#)

Citation for published version (APA):

van der Linden, M. H., Kruijt, M. C., Sakkers, R. J. B., de Koning, T. J., Oner, F. C., & Castelein, R. M. (2011). Orthopaedic management of Hurler's disease after hematopoietic stem cell transplantation: A systematic review. *Journal of Inherited Metabolic Disease*, 34(3), 657-669. <https://doi.org/10.1007/s10545-011-9304-x>

Copyright

Other than for strictly personal use, it is not permitted to download or to forward/distribute the text or part of it without the consent of the author(s) and/or copyright holder(s), unless the work is under an open content license (like Creative Commons).

The publication may also be distributed here under the terms of Article 25fa of the Dutch Copyright Act, indicated by the "Taverne" license. More information can be found on the University of Groningen website: <https://www.rug.nl/library/open-access/self-archiving-pure/taverne-amendment>.

Take-down policy

If you believe that this document breaches copyright please contact us providing details, and we will remove access to the work immediately and investigate your claim.

Downloaded from the University of Groningen/UMCG research database (Pure): <http://www.rug.nl/research/portal>. For technical reasons the number of authors shown on this cover page is limited to 10 maximum.

Orthopaedic management of Hurler's disease after hematopoietic stem cell transplantation: a systematic review

Marleen H. van der Linden · Moyo C. Kruyt ·
Ralph J. B. Sakkers · Tom J. de Koning ·
F. Cumhur Öner · René M. Castelein

Received: 11 October 2010 / Revised: 11 February 2011 / Accepted: 17 February 2011 / Published online: 17 March 2011
© The Author(s) 2011. This article is published with open access at Springerlink.com

Abstract

Objective The introduction of hematopoietic stem cell transplantation (HSCT) has significantly improved the life-span of Hurler patients (mucopolysaccharidosis type I-H, MPS I-H). Yet, the musculoskeletal manifestations seem largely unresponsive to HSCT. In order to facilitate evidence based management, the aim of the current study was to give a systematic overview of the orthopaedic complications and motor functioning of Hurler's patients after HSCT.

Methods A systematic review was conducted of the medical literature published from January 1981 to June 2010. Two reviewers independently assessed all eligible citations, as identified from the Pubmed and Embase databases. A pre-developed data extraction form was used to systematically collect information on the prevalence of radiological and clinical signs, and on the orthopaedic treatments and outcomes.

Results A total of 32 studies, including 399 patient reports were identified. The most frequent musculoskeletal abnormalities were odontoid hypoplasia (72%), thoracolumbar kyphosis (81%), genu valgum (70%), hip dysplasia (90%)

and carpal tunnel syndrome (63%), which were often treated surgically during the first decade of life. The overall complication rate of surgical interventions was 13.5%. Motor functioning was further hampered due to reduced joint mobility, hand dexterity, motor development and longitudinal growth.

Conclusion Stem cell transplantation does not halt the progression of a large range of disabling musculoskeletal abnormalities in Hurler's disease. Although prospective data on the quantification, progression and treatment of these deformities were very limited, early surgical intervention is often advocated. Prospective data collection will be mandatory to achieve better evidence on the effect of treatment strategies.

Introduction

Hurler's disease (mucopolysaccharidosis type I, MPS I-H) is an autosomal recessive lysosomal storage disease with an estimated incidence of about 1/ 100,000 (Malm et al. 2008b). The disorder is caused by a deficiency of the enzyme α -L-iduronidase (IDUA), leading to the cellular accumulation of the glycosaminoglycans (GAGs) dermatan and heparan sulphate. This cellular accumulation, in turn, leads to progressive and generalised cell, tissue and organ dysfunction. If left untreated, patients will die early of cardiopulmonary failure (median age 6.8 years) (Moore et al. 2008). In addition, patients will develop progressive mental retardation, corneal clouding, hepatosplenomegaly and *dysostosis multiplex* (Cleary and Wraith 1995). *Dysostosis multiplex* refers to a broad constellation of skeletal abnormalities such as a thickened skull, shortened long bones, odontoid hypoplasia, vertebral abnormalities, ace-

Communicated by: Ed Wraith

Competing interest: None declared.

M. H. van der Linden · M. C. Kruyt (✉) · R. J. B. Sakkers ·
F. C. Öner · R. M. Castelein
Department of Orthopaedics, University Medical Center Utrecht,
HP G 05.228, Postbus 85500, 3508 GA Utrecht, The Netherlands
e-mail: m.c.kruyt@umcutrecht.nl

T. J. de Koning
Department of Metabolic Diseases,
University Medical Center Utrecht,
Utrecht, The Netherlands

tabular dysplasia, genu valgum and short/ broad digits (Aldenhoven et al. 2009). These abnormalities presumably arise from a lack of primary ossification at several predilection sites, a lack of secondary bone remodelling, and dysfunction of ligamentous structures and joint capsules (Field et al. 1994). Histological examination of growth plates revealed swollen vacuole-filled chondrocytes, architectural irregularities, and failure of cartilage mineralization (Silveri et al. 1991). The exact pathophysiological mechanism underlying the bony abnormalities in Hurler's disease remains unclear, however.

The introduction of hematopoietic stem cell transplantation (HSCT) in 1981 by Hobbs has significantly improved the survival and disease progression of Hurler patients (Hobbs 1981). Following successful engraftment, the donor cells provide a natural source of the deficient enzyme, which results in improved cardiopulmonary symptoms, decreased hepatosplenomegaly and an improved neurodevelopmental status (Peters and Steward 2003; Souillet et al. 2003; Hugh-Jones 1986). As a result, treated patients now survive into adulthood. Yet, the majority of the musculoskeletal problems seem largely unresponsive to HSCT, presumably due to insufficient penetration of the donor enzyme in the skeletal tissues (Breider et al. 1989).

Due to the increased life expectancy of Hurler patients, and the limited response of their musculoskeletal abnormalities to HSCT, orthopaedic problems become relevant in the follow-up of these patients. The majority of Dutch Hurler patients are treated at our institution, and orthopaedic questions regarding the optimal treatment of these disabling musculoskeletal abnormalities have accumulated. Although the literature and the worldwide MPS I registry (Pastores et al. 2007) provide some answers, a systematic overview of the prevalence, clinical course and treatment of the various orthopaedic manifestations of Hurler's disease is currently lacking. Therefore, the objective of this study was to provide a systematic review on the musculoskeletal manifestations of Hurler's disease after HSCT, with emphasis on the orthopaedic treatment and outcome. Additionally, information on aspects of motor functioning such as gait/mobility, motor skills, joint range of motion and longitudinal growth was systematically collected.

Methods

Search strategy

An electronic search of the literature published from January 1981 to June 2010 was conducted in Pubmed and Embase, by using MeSH (Medical Subject Heading, Medline) and EMBASE terms, as well as free text words. The search included the terms *Hurler*, *mucopolysaccharidosis*

type I, *MPS I*, *iduronidase deficiency*, *orthopaedic*, *orthopedic*, *dysostosis multiplex*, *musculoskeletal*, *hip*, *spine*, *knee*, *joint*, *bones*, *myelopathy*, *kyphosis*, *genu valgum*, *carpal tunnel syndrome*, *trigger finger*, *odontoid*, *growth*, *height* and *motor development*. Two reviewers (MV and MK) independently assessed the titles and abstracts of all eligible citations to determine if they met the inclusion criteria. Selected articles were then evaluated in full text by the same two reviewers. Additional articles were sought by reference tracking. Disagreements were resolved by means of discussion.

Inclusion and exclusion criteria

The search strategy was confined to patients with Hurler's disease after hematopoietic stem cell transplantation (HSCT) in combination with a description of the musculoskeletal manifestations and/or the topics: gait, motor skills, joint range of motion (ROM), longitudinal growth and neurological symptoms. Only original articles published after 1981 were selected (the introduction of HSCT for MPS by Hobbs (Hobbs 1981)). All languages were included. Case reports and selected patient populations were reviewed for treatment options only. Papers were excluded if patients were not treated with HSCT, or if we remained unsure about previous HSCT after contacting the authors.

Data extraction

A pre-developed data extraction form was used to systematically collect all relevant information from the articles. All data were scored in relation to the patient's age and duration of follow-up after HSCT. The orthopaedic aspects contained the radiological and clinical signs of spinal involvement, hip dysplasia, genu valgum, carpal tunnel syndrome and trigger fingers. In addition, all available information on orthopaedic treatments and outcomes was collected. A surgical complication or adverse outcome was defined as the need for a re-operation, a correction that was judged insufficient by the authors (e.g. tibio-femoral angle $>7^\circ$, Odunusi et al. 1999), or the absence of an objective improvement in disease symptoms.

Data analysis

The average prevalence of the radiological and clinical signs of Hurler's disease was calculated by pooling all reported cases per topic (so called patient reports). In addition, weighted averages of the age at HSCT and duration of follow-up after HSCT were calculated. A similar method was used to pool all data on treatment options and outcome. The number of reports that were

available for the calculation of the average age at HSCT and follow-up after HSCT was usually somewhat smaller compared to the number of available reports on prevalence (data not shown). For the prevalence data, only papers on non-selected patient cohorts were included. As a consequence, five papers were excluded from this analysis; three on CTS (17 patients referred for CTS diagnostics), one on kyphosis (one patient referred for anterior fusion) (Dalvie et al. 2001), and one on linear growth (eight patients treated with growth hormone therapy) (Polgreen et al. 2009).

When reviewing the included articles, 5 studies stated that similar patients were included in multiple papers. The number of patients that were reported twice ranged from 2–6. Yet, the topics and duration of follow-up differed across the studies. All other included papers were analysed for potential patient overlap as well. As shown in Table 1, a large number of studies originated from a limited number of institutions. After careful comparison, no more than two papers with potential patient overlap per topic were identified. Because these papers contained unique and relevant data, all selected patient reports were included for further evaluation.

Results

Description of studies

A total of 32 studies (31 case series and one case report) published between 1993 and 2009 were included (see Fig. 1 for flow chart and Table 2). These studies described a total

of 399 patient reports. The vast majority of studies (29) were longitudinal and of retrospective nature. A total of 26 studies described only Hurler patients, the other six studies described mixed patient populations. The average age of the patients at HSCT was 18.8 ± 7.0 months (25 studies, $n=348$ patients, range across studies 13–48 months). The average duration of follow-up was 73.3 ± 35.4 months after HSCT (23 studies, $n=321$ patients, range across studies 10.5–134.4 months). The donor source that was used for HSCT treatment was described by 16 studies; eight had included multiple donor types, four used cord blood transplantations only, three were confined to unrelated donors, and one to related donors. The success rate of HSCT was described by 14 papers, with full engraftment at the first attempt in on average 76% of the cases (range 47–100%). In the following sections, the motor functioning/longitudinal growth and musculoskeletal manifestations of Hurler's disease will be addressed separately (section 3.2 and 3.3 respectively). Note that prevalence data were calculated based on subgroup analyses, with average group sizes of 55 patients (range 21–107) for motor functioning (Table 3A), 48 (range 7–103) for the musculoskeletal manifestations (Table 3B), and 88 (range 7–170) for the surgical interventions (Table 3C).

Motor functioning and longitudinal growth of Hurler patients after HSCT

With increasing life expectancy in Hurler's disease, recent research activities have focussed their attention on everyday functioning. Gait and independent mobility are important

Table 1 Institutes at which the included studies were conducted

Origin of included studies	Total number of articles	Total number of patients
University of Minnesota, Minneapolis, U.S.A.	8	210
University of North Carolina, Chapel Hill, U.S.A	3	41
Westminster Children's Hospital, London, U.K.	3	17
Our Lady's Hospital for Sick Children, Dublin, Ireland	2	31
Royal Manchester Children's Hospital, Manchester, U.K.	2	22
Hôpital Debrousse, Lyon, France	2	20
Karolinska University Hospital, Stockholm, Sweden	2	10
Children's Hospital and Franciscan Hospital for children, Boston, U.S.A.	2	2
Duke University Medical Center, Durham, U.S.A.	1	17
University of Kentucky Medical Center, Lexington, U.S.A.	1	11
University of California, San Francisco, U.S.A.	1	7
Children's Hospital, Hannover Medical School, Hannover, Germany	1	5
Children's Hospital, North Adelaide, Australia	1	3
Hôpital Neurologique, Lyon, France	1	1
University of Western Ontario, London, Canada	1	1
Pellenberg University Hospital, Lubbeek, Belgium	1	1
Total	32	399

Fig. 1 Flow chart of included studies

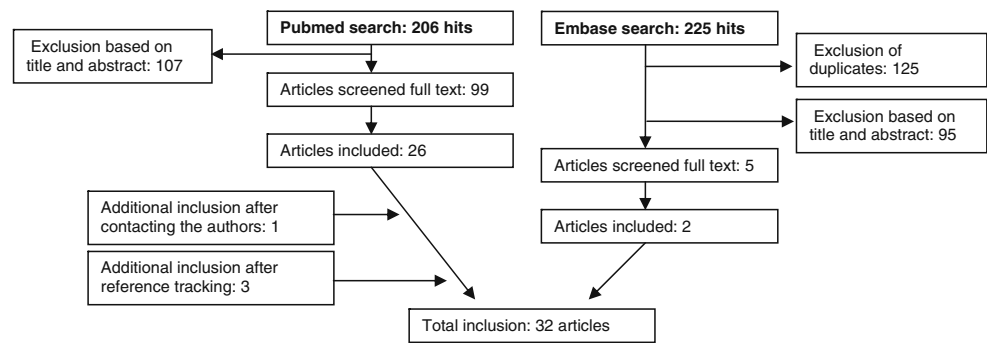

aspects of everyday motor functioning. A total of nine studies, including 81 patients investigated gait in Hurler's disease (see also Table 3A). All of these studies addressed one of three aspects of gait: 1) development of independent walking in toddlers, 2) quality of gait, and 3) independent gait and mobility in late childhood/ adolescence. With respect to independent walking, four studies reported a delayed onset (Hugh-Jones 1986; Dusing et al. 2007a; Ringden et al. 2006; Dusing et al. 2007b). This developmental delay was attributed to limited practice during hospitalisation for HSCT, in addition to orthopaedic abnormalities (Dusing et al. 2007a). The second aspect of gait, quality of gait, has recently been addressed by Dusing et al. in a group of 18 patients (Dusing et al. 2007a). The patients had reduced walking speed, shortened step length, and increased energy expenditure early in life. Yet, walking speed and step length normalised by the age of 4 years. The third aspect of gait concerned the preservation of independent gait (see also Table 3A). While the majority of patients remained mobile, independent unaided gait was lost in 12 patients (24.5%), at a mean follow-up of 72.6 months after HSCT, predominantly due to orthopaedic complications such as severe genu valgum and hip dislocation.

Other aspects that contribute to motor functioning are the development of gross and fine motor skills. These were generally studied on a group level, using developmental scales such as the Vineland Adaptive Behavior Scales (VABS) (Bjoraker et al. 2006), Peabody Developmental Motor Scales, edition 2 (PDMS-2) (Dusing et al. 2007a; Dusing et al. 2007b; Dusing et al. 2005), Denver Developmental Screening Test (DDST) (Lucke et al. 2007), and the more recently developed MPS-PPM (MPS physical performance measure) (Dumas et al. 2004). Evaluation of these five studies, including a total of 63 patients, showed that Hurler patients were limited in their gross motor development and had mild to pronounced motor retardation between 0 and 4 years of age, when compared to age-referenced controls. However, the limitations in a group of 41 treated Hurler patients were milder as compared to a cross-sectional group of 43 non-treated patients (Bjoraker et al. 2006). Not surprisingly, the degree of motor development was associated with the age and

developmental status of the patients at the time of HSCT, such that the younger and less affected patients had a better developmental outcome (Bjoraker et al. 2006).

On the topic of fine motor skills, specifically hand dexterity, individual patient data were available (see Table 3A). Although age-referenced hand function improved after HSCT treatment (Hugh-Jones 1986; Lucke et al. 2007), 88.5% of the patients still showed impairments in comparison to healthy children. These impairments were partly caused by comorbidities such as CTS (Malm et al. 2008b), trigger fingers (Weinstein et al. 2004) and spinal cord compression (Kachur and Del Maestro 2000), and for the other part by bony abnormalities such as broad stubby digits.

Limitations in joint range of motion (ROM), especially of the upper extremity, were another main feature of Hurler's disease (prevalence 94.5%, see Table 3A). Although positive effects of HSCT on joint ROM were consistently reported, joint mobility in treated Hurler patients remained limited (Field et al. 1994; Hugh-Jones 1986; Weinstein et al. 2004; Fleming et al. 1998; Guffon et al. 1998). Fixed flexion contractures of the lower extremity were occasionally reported in the older literature, when surgical interventions of progressive hip subluxation and genu valgum were postponed (Field et al. 1994).

Although some authors have optimistically reported normalised longitudinal growth following HSCT (Hugh-Jones 1986), growth rates appeared compromised at long term follow-up. A total of nine studies, including 107 patients, have reported growth details. A height below 2SD of the average is generally considered abnormal. Information on the number of patients shorter than -2SD was provided by 58 patient reports. A total of 51.7% of these patients had short stature, with a mean follow-up of 80.2 months after HSCT. The linear growth of Hurler patients was associated with the age at HSCT (Souillet et al. 2003; Polgreen et al. 2008; Vellodi et al. 1997), such that a younger age at HSCT resulted in a larger height. High enzyme levels following HSCT, and conditioning regimens for HSCT without total body irradiation were also associated with a larger height (Polgreen et al. 2008). In general, the growth rate of Hurler patients remained

Table 2 Specifications of the included articles

Year of publication	First author	Number of Hurler patients	Age at HSCT (months)	Follow up since HSCT (months)	Major topics
1986	Hugh-Jones	5	19.6	37.8	Kyphosis, gait, hand dexterity, joint ROM, growth
1993	Belani	30			C1-2 instability, odontoid dysplasia, cord compression, neurological symptoms
1993	Hopwood	3	13	> 120	Kyphosis, hip dislocation, genu valgum, CTS, gait, joint ROM and surgical procedures *
1994	Bona	1			CTS (surgery)
1994	Field	11	19.5	111	Kyphosis, hip dysplasia, genu valgum, CTS, joint ROM, growth and surgical procedures
1996	Masterson	8	9	28	Hip dysplasia (surgery), gait
1996	Tandon	12	16	54	C1-2 instability, odontoid dysplasia, soft tissue deposition, cord compression, vertebral abnormalities, kyphosis (surgery), scoliosis, disc abnormalities, spondylolisthesis, neurological symptoms
1997	Vellodi	10	17	134.4	C1-2 instability, odontoid hypoplasia, soft tissue deposition, cord compression, kyphosis, hip dysplasia, gait, motor development, hand dexterity, growth and surgical procedures
1998	Flemming	11	20	60	Joint ROM
1998	Guffon	9		60	Kyphosis, hip dysplasia, genu valgum, CTS, joint ROM, growth and surgical procedures
1998	van Heest	15	21		CTS and trigger finger surgery
1999	Odunusi	17	19		Genu valgum (surgery)
2000	Hite	8	20	104.4	Odontoid hypoplasia, soft tissue deposition, cord compression
2000	Kachur	1	24	72	Cord compression (surgery), soft tissue deposition, kyphosis, genu valgum, neurological symptoms, hand dexterity, muscle strength
2001	Dalvie	1	48	12	Kyphosis (surgery)
2003	Souillet	11	24.2	90	C1-2 instability, kyphosis, scoliosis, genu valgum, hip dysplasia, CTS, joint ROM, muscle strength, growth and surgical procedures
2004	Dumas	1			Gait, motor development
2004	Staba	17	18	54	Kyphosis, growth and surgical procedures
2004	Weinstein	7	20	55.2	C1-2 instability, soft tissue deposition, vertebral and disc abnormalities, kyphosis, hip dysplasia, genu valgum, CTS and trigger fingers, neurological symptoms, hand dexterity, joint ROM and surgical procedures
2005	Dusing	2	22.5	10.5	Motor development, hand dexterity, kyphosis, hip dislocation
2005	van Meir	1			CTS and kyphosis surgery
2006	Bjoraker	41	21.7	67.2	Motor development
2006	Ringdén	4	< 20		Kyphosis (surgery), hip dislocation, gait, neurological symptoms
2007	Dusing	21	17.1	16.2	Motor development, genu valgum
2007	Dusing	18	18.8	29.9	Gait
2007	Khanna	43	19	103.2	CTS (surgery)
2007	Lucke	5	25	46	Motor development, hand dexterity
2008	Malm	6	18	67.2	Hip dysplasia, CTS, neurological symptoms, hand dexterity, growth and surgical procedures
2008	Polgreen	48	20	83	Growth
2008	Taylor	23	9.4	102	Kyphosis, scoliosis, genu valgum, hip dysplasia, gait, joint ROM, muscle strength, growth and surgical procedures
2009	Polgreen	8			Kyphosis, genu valgum and surgical procedures
2009	Rebello	1			Hip dysplasia (surgery)

HSCT=hematopoietic stem cell transplantation, ROM=range of motion, CTS=carpal tunnel syndrome

* Surgical procedures are not further specified in the current table

Table 3 A, B, C. Motor functioning, musculoskeletal manifestations, and surgical interventions in Hurler's disease after HSCT treatment

Topic		Total number of papers	Total number of patients	Affected patients N (%)	Age at HSCT (months)	Follow-up after HSCT (months)
A. Motor functioning						
Gait / mobility		9	81	*		
	Unaided, independent gait	6	49	12 (24.5)	20.0	72.6
ROM	hip, knee, shoulder, elbow	7	55	52 (94.5)	20.6	92.0
Longitudinal growth		9	107	*		
	Growth < -2SD of normal	5	58	30 (51.7)	20.0	80.2
	Sitting height/ trunk growth	2	21	*		
Motor development		5	63	*		
Hand dexterity		7	26	23 (88.5)	20.8	50.1
Neurological symptoms		7	61	12 (19.7)	20.6	48.5
Muscle strength		3	45	*		
B. Musculoskeletal manifestations						
I. Radiological signs						
X-ray of cervical spine						
	C1-2 instability	5	70	14 (20.0)	19.2	84.2
	Odontoid hypoplasia	4	60	43 (71.7)	17.4	94.2
MRI of cervical spine						
	Soft tissue deposition around odontoid	5	28	24 (85.7)	17.9	97.8
	Spinal cord compression	5	59	4 (6.8)	18.8	100.0
	Ligamentous hypertrophy	3	19	6 (31.6)	20.1	107.7
X-ray or MRI of thoracolumbar spine						
Vertebral abnormalities		3	30	28 (93.3)	18.2	75.2
Kyphosis		14	101	82 (81.2)	16.6	80.0
Scoliosis		3	46	15 (32.6)	14.7	86.6
Spondylolisthesis		1	12	10 (83.3)	16.0	54.0
Disc abnormalities		2	10	3 (30.0)	16.8	54.2
X-knee						
	Genu valgum	9	103	72 (69.9)	16.4	74.2
	Dysplasia of proximal tibial metaphysis	2	34	23 (67.6)	12.7	104.9
X-hip						
	Hip dysplasia	8	67	60 (89.6)	15.4	84.4
	Hip dislocation/ (sub)luxation	8	32	13 (40.6)	14.4	54.5
II. Hand involvement						
Carpal tunnel syndrome		7	90	57 (63.3)	18.4	90.7
Trigger fingers		1	7	4 (57.1)	20.0	55.2
C. Surgical interventions						
Treatment						
Cervical fusion		5	45	5 (11.1)	20.6	97.2
Spinal cord decompression		2	17	3 (17.6)	18.2	101.8
Thoracolumbar spinal fusion		14	170	55 (32.4)	16.5	86.2
Knee surgery		8	140	51 (36.4)	16.0	80.0
Hip containment surgery		9	101	46 (45.5)	16.1	84.2
Carpal tunnel release		12	141	79 (56.0)	19.1	93.2
Trigger finger release		1	7	4 (57.1)	20.0	55.2

HSCT=hematopoietic stem cell transplantation, ROM=range of motion, SD=standard deviation

*=limited data available on the number of affected patients; available group data will be discussed in the results section

normal for several years, after which it gradually decreased. For example, Vellodi et al. showed that the average height of 10 patients reached -2SD at an age of 6 years (Vellodi et al. 1997). The decreased growth was largely attributable to a reduced trunk growth with an average sitting height below 3SD at 8 years of age, and below 4SD at 12 years of age (corresponding subischial leg length of 0 SD and -2 SD respectively).

Motor functioning in Hurler's disease was further compromised by neurological comorbidities. A total of seven papers, including 61 patients, documented the neurological status of the patients. Neurological complications were observed in 19.7% of the patients, consisting of increased intracranial pressure (n=4), a tethered cord (n=2), signs of spinal cord or cauda compression (n=4) and abnormal neurological leg functioning (n=3). Reduced muscle strength was generally not found (Souillet et al. 2003; Field et al. 1994), although one report described mild proximal weakness of the legs (Taylor et al. 2008).

Musculoskeletal manifestations of Hurler's disease - prevalence

The prevalence of the main orthopaedic and radiological signs of Hurler's disease is depicted in Table 3B. In the following section, these orthopaedic signs will be addressed separately.

Spine Cervical involvement was frequently reported in Hurler's disease. In particular, a failure of ossification of the odontoid process (odontoid dysplasia or hypoplasia), which was identified in 71.7% of the patients (Vellodi et al. 1997; Belani et al. 1993; Hite et al. 2000; Tandon et al. 1996). Somewhat remarkably, the odontoid dysplasia appeared to respond favourably to HSCT treatment (improvement of moderate/severe to mild dysplasia in 10 patients) (Hite et al. 2000; Tandon et al. 1996). Soft tissue depositions around the odontoid process were found in 85.7% of the patients, and 31.6% showed hypertrophy of the longitudinal ligaments (Weinstein et al. 2004; Kachur and Del Maestro 2000; Vellodi et al. 1997; Hite et al. 2000; Tandon et al. 1996). These cervical manifestations may result in potentially life-threatening atlantoaxial instability and spinal cord compression. Yet, in the Hurler population these symptoms were relatively rare. Atlantoaxial instability, based on flexion-extension X-rays, was identified in 20% of the patients (Souillet et al. 2003; Weinstein et al. 2004; Vellodi et al. 1997; Belani et al. 1993; Tandon et al. 1996). Cervical spinal cord compression, predominantly based on MRI imaging, was observed in only 3.4% (2 cases) (Kachur and Del Maestro 2000; Vellodi et al. 1997; Belani et al. 1993; Hite et al. 2000; Tandon et al. 1996).

One of the other key features of spinal involvement in Hurler's disease is the thoracolumbar kyphosis or gibbus deformity, which was observed in 81% of the patients (see also Table 3B). The thoracolumbar kyphosis usually develops at the level of L1-L2, and has been observed as early as birth (Cleary and Wraith 1995; Dusing et al. 2005). Failure of ossification of the anterior superior aspect of the vertebral body, i.e. beaking, was observed in 93.3% of the patients (Table 3B). Spondylolisthesis was frequently observed as well, with thinning and elongation of the pedicles, hypoplasia of the facet joints and scalloping of the posterior border of the vertebrae (Weinstein et al. 2004; Tandon et al. 1996). Only two studies reported disc space narrowing (three affected patients, prevalence 30%). Thoracolumbar spinal cord compression was also rare and documented for two patients (prevalence 3.4%) (Weinstein et al. 2004; Tandon et al. 1996). Although not as common as kyphosis, scoliosis was relatively common in Hurler patients as well (prevalence 32.6%). In 53% of the scoliosis patients, scoliosis was observed in combination with kyphosis.

Hips Another predilection site for the failure of primary ossification in Hurler's disease was the acetabulum, resulting in acetabular dysplasia with subsequent hip lateralisation and (sub)luxation. A total of eight articles including 67 patients addressed acetabular dysplasia, with a prevalence of 89.6%. Early arthrography consistently revealed a non-ossified cartilaginous acetabular roof, with a centrally ossified femoral head (Field et al. 1994; Taylor et al. 2008; Masterson et al. 1996), sometimes in combination with an eversion of the acetabular labrum (Masterson et al. 1996). Acetabular dysplasia was not necessarily associated with dislocation of the hip (dislocation present in 40.6% of the patients). In order to quantify the degree of acetabular dysplasia, several methods have been used. Especially for patients undergoing surgery, measures of the MEA (mean acetabular angle), CEA (centre-edge angle), and the extrusion index have been documented (Weinstein et al. 2004; Taylor et al. 2008; Masterson et al. 1996; Rebello et al. 2009). On average, MEA scores ranged from 36° pre-operatively to 20° post-operatively (n=27 patients). In addition to acetabular dysplasia, coxa valga and thinning of the femoral epiphysis were consistently shown as well (n=8 (100%) and n=42 (100%) respectively) (Field et al. 1994; Taylor et al. 2008; Masterson et al. 1996).

Knees Failure of ossification was also observed for the lateral margin of the proximal tibial metaphysis, resulting in progressive genu valgum. A total of 103 patient reports on genu valgum showed a prevalence of 69.9%. Genu valgum was usually defined as a tibial femoral shaft angle of >7°, with an average pre-operative angle of 17.9° (angular data

for only $n=13$ patients). It was predominantly identified between 2 and 5 years of age (Odunusi et al. 1999). Spontaneous regression was not observed, and progression has been associated with severe functional limitations (Field et al. 1994).

Hands The prevalence of carpal tunnel syndrome (CTS), as identified from seven papers including 90 patients, was 63.3% (see Table 3B). The compression of the median nerve was caused by GAG deposition in the flexor retinaculum, in combination with skeletal deformities (Field et al. 1994; Van Heest et al. 1998). The development of CTS was directly associated with the age of the patients at HSCT, with each year prior to HSCT leading to a 58% increase in the risk of developing CTS (Khanna et al. 2007). The development of CTS seemed also related to the enzyme activity after HSCT, since all patients with low enzyme activity in the study of Khanna et al. developed CTS (Khanna et al. 2007). Additional limitations in hand dexterity might originate from the development of trigger fingers with flexion deformities. Reports on the prevalence of trigger fingers were limited (one paper, seven patients) with a prevalence of 57.1% (Weisstein et al. 2004).

Musculoskeletal manifestations of Hurler's disease – orthopaedic management

Most authors recommended early surgical intervention in Hurler's disease (Field et al. 1994; Weisstein et al. 2004; Taylor et al. 2008; Masterson et al. 1996; Odunusi et al. 1999). Yet, timing and type of surgery greatly varied. Table 3C shows the prevalence of the various surgical interventions. Table 4 summarizes their subtypes and outcomes. The average age at which Hurler patients underwent surgery is depicted in Table 5. A total of 252 reports on orthopaedic surgeries were identified, with 163 reports on treatment outcome. In the past, cardiopulmonary complications such as difficult intubation and coronary obstruction have led to several intra-operative deaths in Hurler patients (Belani et al. 1993). Improved anaesthetic techniques and increased knowledge have reduced the risk of such intra-operative complications (Ard et al. 2005; Martins et al. 2009). With regard to the orthopaedic outcome, the overall complication rate was 13.5% (22 affected patients). Yet, some treatments had complication rates up to 42.9% (thoracolumbar bracing, $n=6$ / isolated femoral osteotomy, $n=6$) and 56.3% (epiphyseal stapling, $n=9$). Surgical failure was generally not due to non-union, as bone-healing showed normal callus formation and union (Field et al. 1994). In the following section, the subtypes and outcomes of the various surgical interventions will be further elaborated on.

Spine Surgical treatments for cervical instability and spinal cord compression were relatively rare in Hurler's disease, with a prevalence of 11.1% and 17.6% respectively (see also Table 3C). In the case of cervical instability, both occiput-C2 and C1-C2 fusions were performed (see Table 4). The outcome was discussed for only one patient with a temporary non-union following an occiput-C2 fusion, due to suboptimal immobilisation after surgery (Minerva brace) (Weisstein et al. 2004). For cervical cord compression, successful laminectomies have been described. Yet, further details on the surgical technique were lacking.

The orthopaedic treatment of thoracolumbar kyphosis appeared to be contentious with respect to both timing and type of intervention. For mild cases of kyphosis (i.e. an angle below 40°) treatment was often postponed. Spontaneous improvement of mild kyphosis was observed in 15.2% of the patients (7 cases) (Weisstein et al. 2004; Staba et al. 2004). In addition, 21 cases of stable mild kyphosis were described (Souillet et al. 2003; Weisstein et al. 2004; Taylor et al. 2008; Staba et al. 2004). It must be mentioned, however, that follow-up periods for these patients did not extend into adolescence. In the case of progression or anticipated progression of kyphosis, some authors have attempted bracing (Souillet et al. 2003; Guffon et al. 1998; Taylor et al. 2008; Tandon et al. 1996). The outcome of bracing was variable, with ongoing progression of the kyphotic angle in 42.9% of the patients (six cases, see also Table 4).

When the kyphotic angle progressed, surgical intervention was often required. The pre-operative Cobb's angle was on average 58.8° (angular data for only 4 patients). Furthermore, spinal cord compression, as observed in two cases, was a clear indication for surgery. Spinal fusion was performed in 32.4% of the patients, with an average follow-up duration of 86 months after HSCT (see Table 3C). The average age at spinal fusion was 5.9 years (see Table 5). For the surgical correction of kyphosis, both anterior and posterior short segment fusions were described, as well as their combination. As appears from Table 4, no adverse outcomes were reported for any of the techniques.

Hips Hip containment surgery as a treatment for hip dysplasia was common in Hurler patients (prevalence 45.5%, see Table 3C). The average age at surgery was 7.4 years (see Table 4 and 5). Several techniques have been attempted, such as an isolated femoral osteotomy, an isolated pelvic osteotomy and a combination of both techniques. As is shown in Table 4, isolated femoral osteotomies have resulted in a large percentage of failure (42.9%, $n=6$) due to the absence of acetabular remodelling after surgery, requiring revision surgery (Field et al. 1994; Vellodi et al. 1997; Taylor et al. 2008). Therefore, a

Table 4 Orthopaedic treatments and outcome

Orthopaedic treatment for	Number of articles	Number of patients operated on	Number of patients with reported outcome	Complication rate	Description of complication	
Cervical instability						
O-C2 fusion	3	3	1	100% *	Non- union (Minerva brace)	
C1-2 fusion	1	1				
Cervical fusion, NFS	1	1				
Total	5	5				
Cord compression						
Cervical laminectomy	2	2	2	0%		
Thoracal laminectomy	1	2				
Total	3	4				
Kyphosis						
Anterior fusion	2	3	1	0% *	Progression of kyphosis	
Posterior fusion	3	12	6	0%		
Ant+post fusion	1	1				
Spinal fusion, NFS	9	39	6	0%		
Bracing	5	16	14	42.9%		
Total	15	58				
Genu valgum						
Epiphyseal stapling	5	22	16	56.3%		Staple dislodgement/ Relapse after removal
Hemi-epiphysiodesis	1	2				
Osteotomy	1	1				
Surgery, NFS	1	26				
Total	9	51				
Hip dysplasia						
Isolated femoral osteotomy	5	16	14	42.9%	No acetabular remodelling	
Isolated pelvic osteotomy	4	8	8	0%		
Femoral+pelvic osteotomy	5	19	17	0%		
Surgery, NFS	2	39				
Total	15	46				
Carpal tunnel syndrome						
Soft tissue release	13	80	70	1.4%	No improvement of NCV	
Trigger digits						
Soft tissue release	3	10	8	0%		
Overall total	63	252	163	13.5%		

NFS=not further specified, NCV=nerve conduction velocity

* Note that these percentages are based on a single patient report

combination of a pelvic and femoral osteotomy was attempted instead, in 19 patients. The latter technique showed good results, with no reported adverse outcomes (Souillet et al. 2003; Weisstein et al. 2004; Taylor et al. 2008; Masterson et al. 1996). More recently, it has been shown that an isolated pelvic osteotomy without an additional femoral osteotomy, performed in 8 patients, was sufficient to contain proper femoral head coverage as well (Ringden et al. 2006; Weisstein et al. 2004; Taylor et al. 2008; Masterson et al. 1996).

Knees Genu valgum usually occurred between 2 and 5 years of age (Odunusi et al. 1999). Since spontaneous improvement was generally not observed, a surgical correction was carried out in a considerable amount of patients (36.4%, see Table 3C). The most common type of surgery was a temporary hemi-epiphysiodesis by medial epiphyseal stapling (Table 4), performed at an average age of 7.7 years (Table 5). Complications were reported for 56.3% of the patients (n=9) (Taylor et al. 2008; Odunusi et al. 1999). The majority of adverse outcomes were related to the dislodge-

Table 5 Average age of Hurler patients at surgery

Surgery	Average age at surgery (years)	Age range across studies (years)	Total number of operated patients with age reference
Cervical fusion	9.3	[7–12]	3
Spinal cord decompression	8	[8]	1
Thoracolumbar spinal fusion	5.9	[3.5–9.3]	22
Epiphyseal stapling	7.7	[6.5–11]	9
Hip containment surgery	7.4	[4.4–8.6]	18
Carpal tunnel release	5.4	[3.4–9.3]	57
Trigger finger release	6.9	[6.9]	4

ment of staples due to the use of suboptimal materials (barbed stainless steel), rather than by MPS I disease characteristics. Consequently, no complications have been described after the introduction of new materials (barbed vitallium staples) and the 8-plate (Taylor et al. 2008; Odunusi et al. 1999). Genu valgum was also corrected by a permanent hemi-epiphysiodesis in two patients. Since the outcome of this technique largely depends on the (unpredictable) appendicular growth of Hurler patients after surgery, this technique has become obsolete.

Hands Surgical release of the carpal tunnel, with or without additional tenosynovectomy of the flexor retinaculum, was the most often reported musculoskeletal intervention in Hurler patients (80 patient reports, Table 4; prevalence of 56%, Table 3C). A total of 70 patient reports on the outcome of surgical release for CTS were identified (see Table 4). Following surgery, muscle strength and EMG findings considerably improved. Although these beneficial effects have even been described for patients with already severe nerve compression, surgical release presumably elicits better results if done early (Van Heest et al. 1998). A lack of EMG improvements following surgery was reported only once (1.4% of the cases (Vellodi et al. 1997)).

Trigger fingers were reported less frequently, with only ten descriptions of a surgical release in the current literature (see Table 4). All trigger finger releases were performed in conjunction with a CTS release. The techniques used, were a resection of the A-1 with or without the A-3 pulley, sometimes with an additional partial flexor digitorum superficialis tendon resection (Van Heest et al. 1998). The outcome was generally good, with no recurrences and improved digital flexion and hand dexterity (Van Heest et al. 1998).

Discussion and conclusion

The aim of the current study was to systematically review the developmental and orthopaedic implications of Hurler's

disease after treatment with HSCT. A considerable number of papers (32) with a total of 399 relevant patient reports were identified. Among these papers were only few prospective studies (n=3) and no comparative studies. This has led to great variability in the scoring methods used, and carries the risk of a reporting bias. Another serious limitation of the currently published material was the relatively short follow-up period (on average 73.3 months after HSCT). Consequently, long term perspectives can not be given. Furthermore, the executed subgroup analyses were based on varying sample sizes, ranging from 7–170 patients. Nevertheless, the quantification of the prevalence and treatment of the various musculoskeletal complications, as currently given, may enhance the insights in the orthopaedic treatment of Hurler's disease.

The most frequently reported musculoskeletal manifestations of Hurler's disease after HSCT were odontoid hypoplasia, thoracolumbar kyphosis, genu valgum, hip dysplasia and carpal tunnel syndrome. Motor functioning was further compromised by reduced joint mobility, hand dexterity, motor skills, longitudinal growth, and neurological comorbidities. Although the positive effects of HSCT on the musculoskeletal manifestations of Hurler's disease were limited, improvements in joint mobility, motor skills, odontoid dysplasia, carpal tunnel syndrome and longitudinal growth were identified (Field et al. 1994; Hugh-Jones 1986; Weisstein et al. 2004; Fleming et al. 1998; Guffon et al. 1998; Hite et al. 2000). The improvements in joint mobility have been attributed to a reduction in GAG accumulation in the relatively well vascularised synovium, following the availability of donor enzyme in the blood (Breider et al. 1989). The improved joint mobility in addition to overall improvements in neuro-cognitive development might, in turn, explain the improved gross and fine motor skills of treated Hurler patients (Peters and Steward 2003). The etiology behind the improvement of the odontoid process deserves further attention, as it appears to be the only responsive endochondral bone (Hite et al. 2000; Tandon et al. 1996).

With regard to the positive effects of HSCT treatment, early timing seems favourable (Souillet et al. 2003;

Bjoraker et al. 2006; Polgreen et al. 2008; Vellodi et al. 1997; Hite et al. 2000; Khanna et al. 2007). However, even early treatment cannot prevent dysostosis multiplex, presumably because many ossification defects have already developed prior to HSCT treatment. For example, kyphosis and hip dysplasia often appear at birth (Cleary and Wraith 1995; Ringden et al. 2006; Dusing et al. 2005; Malm et al. 2008a). Besides insufficient GAG clearance, further progression of the musculoskeletal abnormalities may be due to early irreversible changes both in the growth plate and the tendoligamentous complex responsible for load transfer and stability.

Although the natural course of the musculoskeletal manifestations of Hurler's disease after HSCT remains largely unknown, an active approach towards the orthopaedic management of these patients seems warranted, due to the irreversible and progressive nature of their deficiencies. Since various surgeries are often performed in the first decade of life, a combination of surgeries, for example of the hip and knee, is advocated (Odunusi et al. 1999). Unfortunately, prospective data on treatment outcome were lacking, making it impossible to determine possibly associated factors such as age, degree of deformity and weight bearing status at the time of treatment. Nevertheless, some general recommendations regarding the orthopaedic management and follow-up of Hurler patients may be formulated based on the currently published literature.

Cervical spine abnormalities are a major concern, since they might result in potentially life-threatening atlantoaxial instability and spinal cord compression, as has been frequently described in mucopolysaccharidosis type IV (MPS IV, Morquio's disease) and type VI (MPS VI, Maroteaux-Lamy) (Hughes et al. 1997; Thorne et al. 2001). In the Hurler population these symptoms were relatively rare. One of the reasons might be that odontoid dysplasia responded favourably to HSCT treatment (Hite et al. 2000; Tandon et al. 1996). Nevertheless, annual follow-up with MRI imaging should be considered. In order to treat atlantoaxial instability, it is currently not clear whether occipito-cervical fusions should be favoured above C1-C2 fusions.

Regarding the thoracolumbar kyphosis, various hypotheses on the pathogenesis have been posted. Swischuk (1970) suggested that it resulted from a combination of poor muscle tone, altered weight-bearing forces, growth abnormalities and disc herniation (Swischuk 1970). More recent findings point towards an important role of failure of ossification of the anterior superior aspect of the vertebral body (Field et al. 1994; Weisstein et al. 2004; Tandon et al. 1996). Bracing therapy might be considered especially in patients who are too young for surgery (Tandon et al. 1996; White and Harnatz 2010). Yet, the effectiveness remains largely unknown due to limited follow-up data and lack of

information on the natural course of kyphosis in Hurler's disease. In the current literature, surgical intervention for progressive kyphosis was performed at a relatively young age (5.9 years). The decision to surgically intervene largely depended on the angle of kyphosis and the related risk of progression. The average pre-operative Cobbs angle of the Hurler patients (58.8°) was consistent with general guidelines for spinal fusion (Cobbs angle exceeding 60°) (Arlet and Schlenzka 2005). Both anterior and posterior short segment fusions might be considered. Although no adverse outcomes were reported for any of the techniques, personal communications imply that posterior fusion alone may lead to failure and the need of re-operation (White and Harnatz 2010). Clinical experience with anterior fusion, in contrast, seems promising, with no failures in a period of 10 years (personal communication with Dr. H. Noordeen, Great Ormond Street Hospital for Children, London, UK).

Hip dysplasia was found in the majority of Hurler patients. Yet, it should be noticed that the femoral head appeared well contained within the non-ossified lateral acetabular roof in many (Field et al. 1994; Taylor et al. 2008; Masterson et al. 1996). Nevertheless, nearly half of the patients underwent hip containment surgery. A typical feature of Hurler's disease appeared to be the failure of acetabular remodelling following an isolated femoral osteotomy. Consequently, an osteotomy of the pelvis (with or without additional femoral osteotomy) is favoured above an isolated femoral osteotomy in Hurler patients.

Progressive genu valgum occurred in the majority of patients and should be treated surgically because of the disabling consequences. Genu valgum was often treated by a temporary hemi-epiphyseodesis in the form of medial epiphyseal stapling. In children under 6 years, stapling as well as the 8-plate are difficult due to the small size of the epiphysis. In contrast, epiphyseal stapling may no longer be sufficient if the angular deformity of the knee is too large (Odunusi et al. 1999). Consequently, most patients are treated between 6–8 years of age. With respect to surgical intervention, a large percentage of adverse outcomes was observed due to the use of a suboptimal materials. After the introduction of new materials, adverse outcomes were no longer observed (Taylor et al. 2008; Odunusi et al. 1999).

With respect to carpal tunnel syndrome, an aggressive approach seems warranted. Early recognition is important, since surgical release can prevent adverse outcomes with muscle wasting, flexion contractures of the fingers, secondary bony changes and subsequent reduction in hand dexterity (Field et al. 1994; Souillet et al. 2003; Weisstein et al. 2004; Guffon et al. 1998; Vellodi et al. 1997; Van Heest et al. 1998; Khanna et al. 2007; Van Meir and De Smet 2005; Bona et al. 1994). Because classical symptoms such as numbness, tingling and nocturnal pain are often lacking

(Van Heest et al. 1998), annual EMG testing is advisable. When a soft tissue release for CTS is performed, intra-operative inspection of the tendons of the fingers is indicated.

To conclude, stem cell transplantation has yielded enormous improvements in the therapy of Hurler's disease and patients are now surviving into adulthood. In order to benefit optimally from HSCT treatment, early timing is favourable. Consequently, the diagnostic delay should be reduced below the currently reported 9 months (Cleary and Wraith 1995). Since the skeletal abnormalities (especially the thoracolumbar kyphosis) account for ~40% of the presenting signs and are often present at birth (Cleary and Wraith 1995), orthopaedic surgeons should play an important role in earlier diagnosis. Early surgical treatment is advocated and seems warranted, due to the limited response of the skeletal abnormalities to HSCT and their progressive and irreversible nature. However, prospective studies using standardised data collection are mandatory to further optimise the orthopaedic management of these patients.

Details of funding The authors confirm independence of sponsors.

Open Access This article is distributed under the terms of the Creative Commons Attribution Noncommercial License which permits any noncommercial use, distribution, and reproduction in any medium, provided the original author(s) and source are credited.

References

- Aldenhoven M, Sakkers RJB, Boelens J, De Koning TJ, Wulffraat NM (2009) Musculoskeletal manifestations of lysosomal storage disorders. *Ann Rheum Dis* 68:1659–1665
- Ard JL, Bekker A, Frempong-Boadu AK (2005) Anesthesia for an adult with mucopolysaccharidosis I. *J Clin Anesth* 17:624–626
- Arlat V, Schlenzka D (2005) Scheuermann's kyphosis: Surgical management. *Eur Spine J* 14:817–827
- Belani KG, Krivit W, Carpenter BL et al (1993) Children with mucopolysaccharidosis: perioperative care, morbidity, mortality, and new findings. *J Pediatr Surg* 28:403–408, discussion 408–10
- Bjoraker KJ, Delaney K, Peters C, Krivit W, Shapiro EG (2006) Long-term outcomes of adaptive functions for children with mucopolysaccharidosis I (Hurler syndrome) treated with hematopoietic stem cell transplantation. *J Dev Behav Pediatr* 27:290–296
- Bona I, Vial C, Brunet P, Couturier JC, Girard-Madoux M, Bady B, Guibaud P (1994) Carpal tunnel syndrome in Mucopolysaccharidoses. A report of four cases in child. *Electromyogr Clin Neurophysiol* 34:471–475
- Breider MA, Shull RM, Constantopoulos G (1989) Long-term effects of bone marrow transplantation in dogs with mucopolysaccharidosis I. *Am J Pathol* 134:677–692
- Cleary MA, Wraith JE (1995) The presenting features of mucopolysaccharidosis type IH (Hurler syndrome). *Acta Paediatr* 84:337–338
- Dalvie SS, Noordeen MH, Vellodi A (2001) Anterior instrumented fusion for thoracolumbar kyphosis in mucopolysaccharidosis. *Spine (Phila Pa 1976)* 26:E539–E541
- Dumas HM, Fragala MA, Haley SM, Skrinar AM, Wraith JE, Cox GF (2004) Physical performance testing in mucopolysaccharidosis I: a pilot study. *Pediatr Rehabil* 7:125–131
- Dusing SC, Rosenberg A, Hiemenz JR, Piner S, Escolar M (2005) Gross and fine motor skills of children with Hurler syndrome (MPS-IH) post umbilical cord blood transplantation: a case series report. *Pediatr Phys Ther* 17:264–267
- Dusing SC, Thorpe DE, Mercer VS, Rosenberg AE, Poe MD, Escolar ML (2007a) Temporal and spatial gait characteristics of children with Hurler syndrome after umbilical cord blood transplantation. *Phys Ther* 87:978–985
- Dusing SC, Thorpe DE, Poe MD, Rosenberg AE, Mercer VS, Escolar ML (2007b) Gross motor development of children with Hurler syndrome after umbilical cord blood transplantation. *Phys Ther* 87:1433–1440
- Field RE, Buchanan JA, Coppelmans MG, Aichroth PM (1994) Bone-marrow transplantation in Hurler's syndrome. Effect on skeletal development. *J Bone Joint Surg Br* 76:975–981
- Fleming DR, Henslee-Downey PJ, Ciocchi G, Romond EH, Marciniak E, Munn RK, Thompson JS (1998) The use of partially HLA-mismatched donors for allogeneic transplantation in patients with mucopolysaccharidosis-I. *Pediatr Transplant* 2:299–304
- Guffon N, Souillet G, Maire I, Straczek J, Guibaud P (1998) Follow-up of nine patients with Hurler syndrome after bone marrow transplantation. *J Pediatr* 133:119–125
- Hite SH, Peters C, Krivit W (2000) Correction of odontoid dysplasia following bone-marrow transplantation and engraftment (in Hurler syndrome MPS I H). *Pediatr Radiol* 30:464–470
- Hobbs JR (1981) Bone marrow transplantation for inborn errors. *Lancet* 2:735–739
- Hughes DG, Chadderton RD, Cowie RA, Wraith JE, Jenkins JPR (1997) MRI of the brain and craniocervical junction in Morquio's disease. *Neuroradiology* 39:381–385
- Hugh-Jones K (1986) Psychomotor development of children with mucopolysaccharidosis type I-H following bone marrow transplantation. *Birth Defects Orig Artic Ser* 22:25–29
- Kachur E, Del Maestro R (2000) Mucopolysaccharidoses and spinal cord compression: case report and review of the literature with implications of bone marrow transplantation. *Neurosurgery* 47:223–228, discussion 228–9
- Khanna G, Van Heest AE, Agel J et al (2007) Analysis of factors affecting development of carpal tunnel syndrome in patients with Hurler syndrome after hematopoietic cell transplantation. *Bone Marrow Transplant* 39:331–334
- Lucke T, Das AM, Hartmann H, Sykora KW, Donnerstag F, Schmid-Ott G, Grigull L (2007) Developmental outcome in five children with Hurler syndrome after stem cell transplantation: a pilot study. *Dev Med Child Neurol* 49:693–696
- Malm G, Gustafsson B, Berglund G et al. (2008a) Outcome in six children with mucopolysaccharidosis type IH, Hurler syndrome, after haematopoietic stem cell transplantation (HSCT). *Acta Paediatr* 97:1108–1112
- Malm G, Lund AMY, Mansson J, Heiberg A (2008b) Mucopolysaccharidoses in the Scandinavian countries: Incidence and prevalence. *Acta Paediatr Int J Paediatr* 97:1773
- Martins AM, Dualibi AP, Norato D et al. (2009) Guidelines for the Management of Mucopolysaccharidosis Type I. *J Pediatr* 155: S32–S46
- Masterson EL, Murphy PG, O'Meara A, Moore DP, Dowling FE, Fogarty EE (1996) Hip dysplasia in Hurler's syndrome: orthopaedic management after bone marrow transplantation. *J Pediatr Orthop* 16:731–733

- Moore D, Connock MJ, Wraith E, Lavery C (2008) The prevalence of and survival in Mucopolysaccharidosis I: Hurler, Hurler-Scheie and Scheie syndromes in the UK. *Orphanet J Rare Dis* 3:24
- Odunusi E, Peters C, Krivit W, Ogilvie J (1999) Genu valgum deformity in Hurler syndrome after hematopoietic stem cell transplantation: correction by surgical intervention. *J Pediatr Orthop* 19:270–274
- Pastores GM, Arn P, Beck M et al. (2007) The MPS I registry: design, methodology, and early findings of a global disease registry for monitoring patients with Mucopolysaccharidosis Type I. *Mol Genet Metab* 91:37–47
- Peters C, Steward CG (2003) Hematopoietic cell transplantation for inherited metabolic diseases: An overview of outcomes and practice guidelines. *Bone Marrow Transplant* 31:229–239
- Polgreen LE, Tolar J, Plog M et al. (2008) Growth and endocrine function in patients with Hurler syndrome after hematopoietic stem cell transplantation. *Bone Marrow Transplant* 41:1005–1011
- Polgreen LE, Plog M, Schwender JD et al. (2009) Short-term growth hormone treatment in children with Hurler syndrome after hematopoietic cell transplantation. *Bone Marrow Transplant* 44:279–285
- Rebello G, Zilkens C, Dudda M, Matheney T, Kim Y (2009) Triple pelvic osteotomy in complex hip dysplasia seen in neuromuscular and teratologic conditions. *J Pediatr Orthop* 29:527–534
- Ringden O, Remberger M, Svahn BM et al. (2006) Allogeneic hematopoietic stem cell transplantation for inherited disorders: experience in a single center. *Transplantation* 81:718–725
- Silveri CP, Kaplan FS, Fallon MD, Bayever E, August CS (1991) Hurler syndrome with special reference to histologic abnormalities of the growth plate. *CLIN ORTHOP RELAT RES*: 305–311
- Souillet G, Guffon N, Maire I et al. (2003) Outcome of 27 patients with Hurler's syndrome transplanted from either related or unrelated haematopoietic stem cell sources. *Bone Marrow Transplant* 31:1105–1117
- Staba SL, Escolar ML, Poe M et al. (2004) Cord-blood transplants from unrelated donors in patients with Hurler's syndrome. *N Engl J Med* 350:1960–1969
- Swischuk LE (1970) The beaked, notched, or hooked vertebra: its significance in infants and young children. *Radiology* 95:661–664
- Tandon V, Williamson JB, Cowie RA, Wraith JE (1996) Spinal problems in mucopolysaccharidosis I (Hurler syndrome). *J Bone Joint Surg Br* 78:938–944
- Taylor C, Brady P, O'Meara A, Moore D, Dowling F, Fogarty E (2008) Mobility in Hurler syndrome. *J Pediatr Orthop* 28:163–168
- Thorne JA, Javadpour M, Hughes DG, Wraith E, Cowie RA (2001) Craniovertebral abnormalities in type VI mucopolysaccharidosis (Maroteaux-Lamy syndrome). *Neurosurgery* 48:849–853
- Van Heest AE, House J, Krivit W, Walker K (1998) Surgical treatment of carpal tunnel syndrome and trigger digits in children with mucopolysaccharide storage disorders. *J Hand Surg Am* 23:236–243
- Van Meir N, De Smet L (2005) Carpal tunnel syndrome in children. *J Pediatr Orthop B* 14:42–45
- Vellodi A, Young EP, Cooper A et al. (1997) Bone marrow transplantation for mucopolysaccharidosis type I: experience of two British centres. *Arch Dis Child* 76:92–99
- Weinstein JS, Delgado E, Steinbach LS, Hart K, Packman S (2004) Musculoskeletal manifestations of Hurler syndrome: long-term follow-up after bone marrow transplantation. *J Pediatr Orthop* 24:97–101
- White KK, Harnatz P (2010) Orthopedic management of mucopolysaccharide disease. *J Pediatr Rehabil Med* 3:47–56