

University of Groningen

Pregnancy-related myocardial infarction

Lameijer, H.; Lont, M. C.; Buter, H.; van Boven, A. J.; Boonstra, P. W.; Pieper, P. G.

Published in:
Netherlands Heart Journal

DOI:
[10.1007/s12471-017-0989-9](https://doi.org/10.1007/s12471-017-0989-9)

IMPORTANT NOTE: You are advised to consult the publisher's version (publisher's PDF) if you wish to cite from it. Please check the document version below.

Document Version
Publisher's PDF, also known as Version of record

Publication date:
2017

[Link to publication in University of Groningen/UMCG research database](#)

Citation for published version (APA):

Lameijer, H., Lont, M. C., Buter, H., van Boven, A. J., Boonstra, P. W., & Pieper, P. G. (2017). Pregnancy-related myocardial infarction. *Netherlands Heart Journal*, 25(6), 365-369. <https://doi.org/10.1007/s12471-017-0989-9>

Copyright

Other than for strictly personal use, it is not permitted to download or to forward/distribute the text or part of it without the consent of the author(s) and/or copyright holder(s), unless the work is under an open content license (like Creative Commons).

The publication may also be distributed here under the terms of Article 25fa of the Dutch Copyright Act, indicated by the "Taverne" license. More information can be found on the University of Groningen website: <https://www.rug.nl/library/open-access/self-archiving-pure/taverne-amendment>.

Take-down policy

If you believe that this document breaches copyright please contact us providing details, and we will remove access to the work immediately and investigate your claim.

Downloaded from the University of Groningen/UMCG research database (Pure): <http://www.rug.nl/research/portal>. For technical reasons the number of authors shown on this cover page is limited to 10 maximum.



Pregnancy-related myocardial infarction

H. Lameijer^{1,2} · M. C. Lont³ · H. Buter³ · A. J. van Boven⁴ · P. W. Boonstra⁴ · P. G. Pieper¹

Published online: 19 April 2017
© The Author(s) 2017. This article is an open access publication.

Abstract

Introduction The risk of acute myocardial infarction in young women is low, but increases during pregnancy due to the physiological changes in pregnancy, including hypercoagulability. Ischaemic heart disease during pregnancy is not only associated with increased maternal morbidity and mortality, but also with high neonatal complications. Advancing maternal age and other risk factors for cardiovascular diseases may further increase the risk of ischaemic heart disease in young women.

Methods We searched the coronary angiography database of a Dutch teaching hospital to identify women with acute myocardial infarction who presented during pregnancy or postpartum between 2011 and 2013.

Results We found two cases. Both women were in their early thirties and both suffered from myocardial infarction in the postpartum period. Acute myocardial infarction was due to coronary stenotic occlusion in one patient and due to coronary artery dissection in the other patient. Coronary artery dissection is a relatively frequent cause of myocardial infarction during pregnancy. Both women were treated by percutaneous coronary intervention and survived.

Conclusion Physicians should be aware of the increased risk of myocardial infarction when encountering pregnant or postpartum women presenting with chest pain.

Keywords Pregnancy · Myocardial infarction · Ischaemic heart disease · Gender

Introduction

Ischaemic heart disease (IHD) and acute myocardial infarction in fertile women are rare [1]. However, pregnancy greatly increases the risk for IHD in these women [2, 3]. This can be explained by the physiological changes in pregnancy, including a hyperdynamic circulation and hypercoagulability. Advancing maternal age and other risk factors for cardiovascular diseases may further increase the risk of IHD in young women [4, 5]. IHD during pregnancy is not only associated with increased maternal morbidity and mortality, but also with high neonatal complications [2, 6, 7]. Information about IHD during pregnancy or the postpartum period is scarcely available and mainly consists of case reports, two studies, and few reviews [2, 6–9]. While the treatment of IHD advances, contemporary cases of pregnancy-related IHD are scarce [7]. We therefore present two recent cases of acute myocardial infarction presenting during pregnancy or in the postpartum period.

Methods

We searched the coronary angiography database of the Department of Cardiology of the Medical Centre Leeuwarden, a teaching hospital in Leeuwarden, the Netherlands. We selected fertile women (defined as <45 years) who un-

✉ H. Lameijer
h.lameijer@umcg.nl

¹ Department of Cardiology, University Medical Center Groningen, University of Groningen, Groningen, The Netherlands

² Department of Emergency Medicine, University of Groningen, UMCG Groningen, Groningen, The Netherlands

³ Department of Intensive Care, Medical centre Leeuwarden, Leeuwarden, The Netherlands

⁴ Department of Cardiology and Cardiothoracic Surgery, Medical Centre Leeuwarden, Leeuwarden, The Netherlands



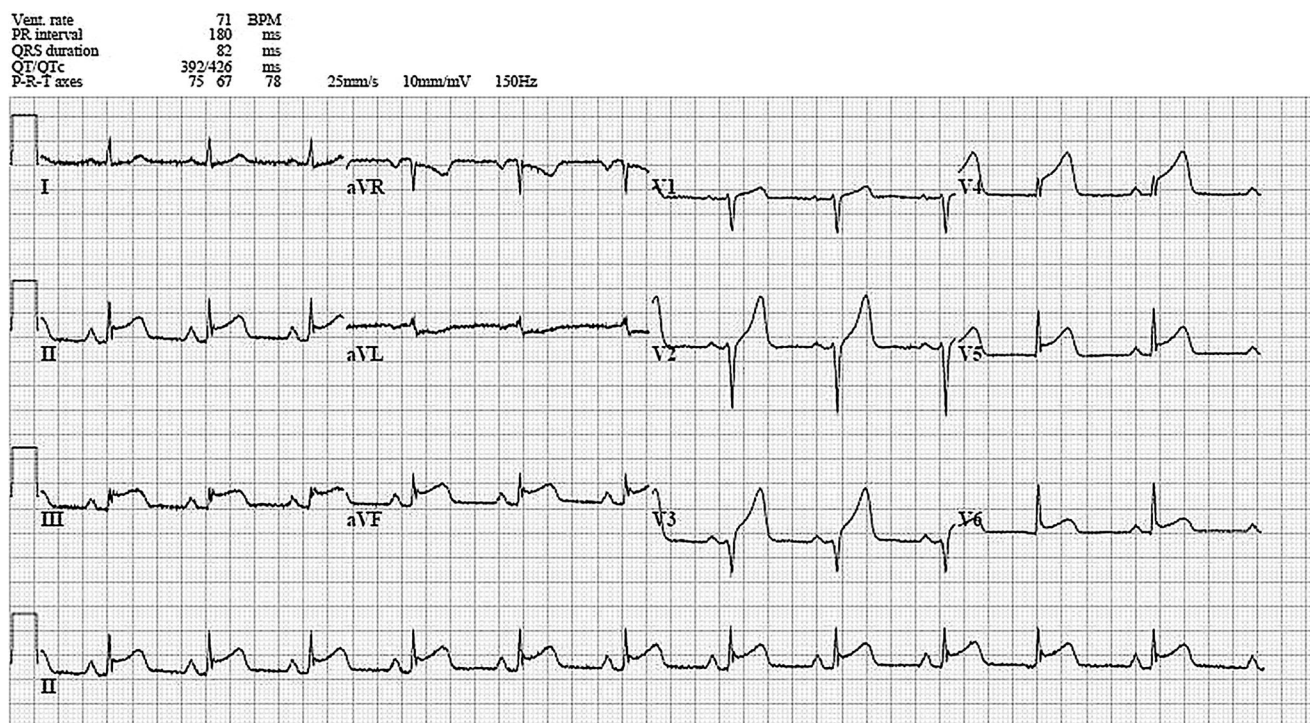

Fig. 1 An ECG showing ST segment elevation in leads II, III, aVF and V2–V5 and minimal ST segment depression in aVL, suggesting panischaemia

derwent coronary angiography between March 2011 and March 2013. Women who underwent coronary angiography during pregnancy or up to three months postpartum were included. We searched their medical files for proven IHD, coronary artery disease or acute myocardial infarction, based on coronary angiography results during pregnancy and up to three months postpartum.

Report

Fourteen young, fertile women underwent coronary angiography; two women met our inclusion criteria.

Case 1

A 31-year-old woman, gravida 8 para 4 (G8P4), presented at our cardiology department with chest pain three weeks after delivery of a healthy neonate. She had a history of alcohol and recreational drug abuse (cocaine and amphetamine). Other risk factors for cardiovascular diseases were smoking, hypertension and hypercholesterolaemia. She presented with chest pain, and additional complaints were nausea, vomiting, excessive perspiration and epigastric pain. Physical examination showed a pale woman with clammy skin. She was hypotensive (blood pressure 87/53 mm Hg) with a heart rate of 60 beats per minute.

Cardiac auscultation showed no abnormalities. Electrocardiogram (ECG) showed acute ST elevation myocardial infarction (STEMI) (Fig. 1). Echocardiography showed a moderately reduced left ventricular function with akinesia of the septal, anterior and distal inferior wall, without signs of pericardial effusion. A coronary angiography was performed (Fig. 2). She was treated with bare metal stenting. Creatine kinase (CK) levels were elevated to 3760 U/l, CK-MB levels to 217 U/l. A toxicology screening was performed at presentation and she tested negative for cocaine or other recreational drugs. She was discharged after five days; her condition was stable. During follow-up, she was admitted to a cardiac rehabilitation programme and was encouraged to alter her high-risk lifestyle. Echocardiography during follow-up showed an estimated left ventricular ejection fraction of 40–45%.

Case 2

A 30-year-old woman, G3P3, with a history of migraine headaches for which she incidentally used tramadol and acetaminophen, presented at our emergency department three months postpartum. She complained about chest pain and excessive perspiration. Pain diminished after administration of nitroglycerine sublingually. Physical examination revealed that she was in shock; she had a systolic blood pressure of 90 mm Hg and a regular tachycardia of 120

Fig. 2 A coronary angiography of patient 1, showing occlusion of the left anterior descending artery distally from the first diagonal artery before and after treatment

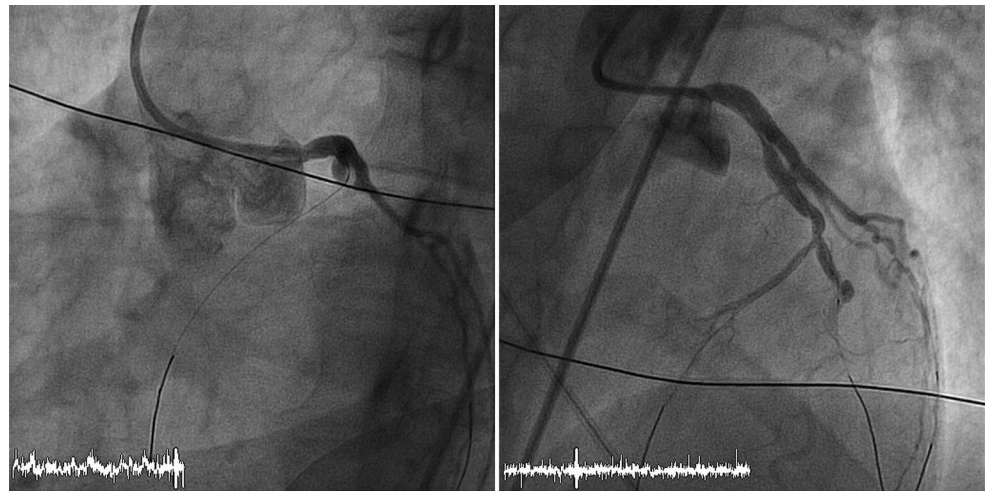

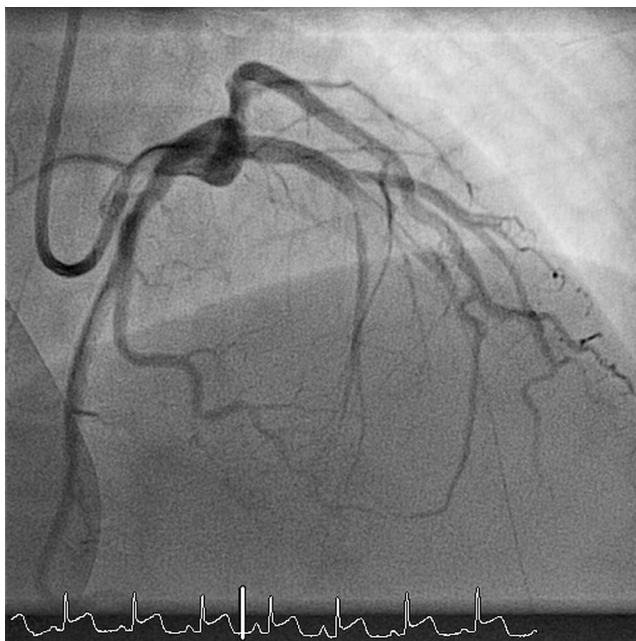

Fig. 3 A coronary angiography of patient 2, showing an occlusion of the left main coronary artery and a dissection of the left anterior descending artery and circumflex coronary artery

beats per minute. She also had a pale, cold skin. Auscultation revealed no cardiac murmurs. ECG suggested a STEMI of the anterior wall. Coronary angiography was performed and revealed an occlusion of the left main coronary artery and a dissection of the left anterior descending artery and circumflex coronary artery (Fig. 3). During coronary angiography, external defibrillation was applied twice to treat ventricular fibrillation. Echocardiography after the coronary angiography showed akinesia of the anterior wall and mitral valve regurgitation grade II. Because of her compromised haemodynamic state despite the initiation of inotropics, an intra-aortic balloon pump was inserted. Emergency coronary artery bypass grafting was performed with a left in-

ternal mammary artery graft to the left anterior descending artery and a saphenous venous graft to the anterolateral and obtuse marginal branches. A subsequent postoperative cardiogenic shock was treated with the intra-aortic balloon pump for one day and inotropics for two days. Her condition steadily improved and she was discharged from the intensive care unit after five days. At hospital discharge, ten days after admission, echocardiography showed a moderately reduced left ventricular function without valvular regurgitation. At follow-up, three weeks after discharge, she was in stable condition without any signs or symptoms of ischaemia or heart failure.

Discussion

We identified two cases of pregnancy-related IHD in a teaching hospital over a two-year period. As previously described in this journal, pregnancy-related IHD is rare, with an incidence of 2.8 to 6.2 per 100,000 deliveries described in recent reviews [2, 3, 6]. In this large teaching hospital, only 14 women of fertile age underwent a coronary angiography during the period searched, and two of them (14%) had pregnancy-related IHD. One of our patients had several risk factors for IHD, consistent with the literature where a high prevalence of risk factors is reported in pregnancy-associated IHD, specifically when atherosclerotic disease is present [7]. Our second patient, who had a coronary artery dissection, however, had no risk factors for coronary artery disease, which is again consistent with current literature [7]. Coronary artery dissection, which is rare outside pregnancy, is one of the main aetiologies of acute myocardial infarction during pregnancy or the postpartum period [7].

Both women presented with chest pain in the postpartum period. This is consistent with the literature, where the majority of cases of acute myocardial infarction during preg-



nancy present with chest pain in the third trimester or the postpartum period and predominantly involve the anterior myocardial wall [2, 3, 6].

Both women were treated successfully for IHD and survived. Myocardial infarction during or shortly after pregnancy is a very high-risk condition with maternal mortality rates ranging from 5.1 to 11% [2, 3, 6]. When a pregnant woman presents with chest pain, the diagnoses that should be considered are pulmonary embolism, aortic dissection and myocardial infarction. ECG and troponin levels should be assessed to diagnose infarction, while echocardiography and computerised tomography are needed to diagnose aortic dissection and pulmonary embolism. Percutaneous coronary intervention is the preferred treatment in women with STEMI or non-STEMI who have risk factors, according to current guidelines [8]. Bare metal stents are preferred over drug-eluting stents in pregnant women, because prolonged dual antiplatelet therapy is preferably avoided [8, 9]. In stable patients with coronary artery dissection a more conservative approach has been advocated, since spontaneous healing often occurs and percutaneous coronary intervention is fraught with technical difficulties and a high failure rate [10]. Medical treatment may include beta blockers and acetylsalicylic acid. Clopidogrel, though safe in animal studies, should be used with caution since experience in humans is limited. ACE-inhibitors and angiotensin receptor blockers are contra-indicated during pregnancy. Vaginal delivery is usually appropriate [11]. Standard IHD risk factor management such as reducing smoking habits, obesity, hypertension and hypercholesterolaemia and treating lipoprotein disorders should be implemented. Additionally, antiphospholipid syndrome as a contributor to myocardial infarction in young women with a history of pregnancy morbidity such as spontaneous abortions, as observed in our first case, should be evaluated [12].

Conclusion

Physicians should be aware of this increased risk of manifestations of IHD when encountering young pregnant or postpartum women with chest pain.

Conflict of interest H. Lameijer, M. C. Lont, H. Buter, A. J. van Boven, P. W. Boonstra and P. G. Pieper declare that they have no competing interests.

Open Access This article is distributed under the terms of the Creative Commons Attribution 4.0 International License (<http://creativecommons.org/licenses/by/4.0/>), which permits unrestricted use, distribution, and reproduction in any medium, provided you give appropriate credit to the original author(s) and the source, provide a link to the Creative Commons license, and indicate if changes were made.

References

1. Vinatier D, Virelizier S, Depret-Mosser S, et al. Pregnancy after myocardial infarction. *Eur J Obstet Gynecol Reprod Biol.* 1994;56:89–93.
2. Ladner HE, Danielsen B, Gilbert WM. Acute myocardial infarction in pregnancy and the puerperium: a population-based study. *Obstet Gynecol.* 2005;105:480–4.
3. James AH, Jamison MG, Biswas MS, Brancazio LR, Swamy GK, Myers ER. Acute myocardial infarction in pregnancy: a United States population-based study. *Circulation.* 2006;113:1564–71.
4. Mokdad AH, Serdula MK, Dietz WH, Bowman BA, Marks JS, Koplan JP. The spread of the obesity epidemic in the United States, 1991–1998. *JAMA.* 1999;282:1519–22.
5. Cunningham FG, Leveno KJ. Childbearing among older women – the message is cautiously optimistic. *N Engl J Med.* 1995;333:1002–4.
6. Roth A, Elkayam U. Acute myocardial infarction associated with pregnancy. *J Am Coll Cardiol.* 2008;52:171–80.
7. Lameijer H, Kampman MA, Oudijk MA, Pieper PG. Ischaemic heart disease during pregnancy or post-partum: systematic review and case series. *Neth Heart J.* 2015;23:249–57.
8. European Society of Gynecology, Association for European Paediatric Cardiology, German Society for Gender Medicine, Regitz-Zagrosek V, Blomstrom Lundqvist C, et al. ESC Guidelines on the management of cardiovascular diseases during pregnancy: the Task Force on the Management of Cardiovascular Diseases during Pregnancy of the European Society of Cardiology (ESC). *Eur Heart J.* 2011;32:3147–97.
9. Regitz-Zagrosek V, Jaguszewska K, Preis K. Pregnancy-related spontaneous coronary artery dissection. *Eur Heart J.* 2015;36:2273–4.
10. Vijayaraghavan R, Verma S, Gupta N, Saw J. Pregnancy-related spontaneous coronary artery dissection. *Circulation.* 2014;130:1915–20.
11. Regitz-Zagrosek V, Seeland U, Geibel-Zehender A, Gohlke-Barwolf C, Kruck I, Schaefer C. Cardiovascular diseases in pregnancy. *Dtsch Arztebl.* 2011;108:267–73.
12. Miyakis S, Lockshin MD, Atsumi T, et al. International consensus statement on an update of the classification criteria for definite antiphospholipid syndrome (APS). *J Thromb Haemost.* 2006;4:295–306.





CVOI E-learning formula!

This is the CVOI e-learning article. The author has prepared 10 questions which are available through the website of the Cardiovascular Educational Institute (CVOI). Please follow the instructions below.

After finishing the questions you will be asked to fill in your name, hospital and e-mail address; then press the button 'verzenden'.

When 6 out of the 10 questions are answered correctly, you acquire 1 accreditation point granted by the Quality Committee of the Netherlands Society of Cardiology (NVVC). The acquired point will be credited to your personal file in the GAIA system. You will also receive an e-mail with all the correct answers.

Over a period of one year 10 e-learning articles will appear in 10 subsequent NHJ editions. In each edition the e-learning article will be recognisable by a special icon. On an annual basis you can collect 10 accreditation points. The accreditation points are credited in the GAIA system by the CVOI.

If you need additional information, please contact the CVOI by e-mail: cvoi@cvoi.org or by phone: 030-2345001.

J.J. Piek
Chief editor NHJ

K.B. Schick
Coordinator CVOI