

University of Groningen

Structural brain imaging correlates of ASD and ADHD across the lifespan

Rommelse, Nanda; Buitelaar, Jan K.; Hartman, Catharina A.

Published in:
Journal of Neural Transmission

DOI:
[10.1007/s00702-016-1651-1](https://doi.org/10.1007/s00702-016-1651-1)

IMPORTANT NOTE: You are advised to consult the publisher's version (publisher's PDF) if you wish to cite from it. Please check the document version below.

Document Version
Publisher's PDF, also known as Version of record

Publication date:
2017

[Link to publication in University of Groningen/UMCG research database](#)

Citation for published version (APA):

Rommelse, N., Buitelaar, J. K., & Hartman, C. A. (2017). Structural brain imaging correlates of ASD and ADHD across the lifespan: a hypothesis-generating review on developmental ASD-ADHD subtypes. *Journal of Neural Transmission*, 124(2), 259-271. <https://doi.org/10.1007/s00702-016-1651-1>

Copyright

Other than for strictly personal use, it is not permitted to download or to forward/distribute the text or part of it without the consent of the author(s) and/or copyright holder(s), unless the work is under an open content license (like Creative Commons).

The publication may also be distributed here under the terms of Article 25fa of the Dutch Copyright Act, indicated by the "Taverne" license. More information can be found on the University of Groningen website: <https://www.rug.nl/library/open-access/self-archiving-pure/taverne-amendment>.

Take-down policy

If you believe that this document breaches copyright please contact us providing details, and we will remove access to the work immediately and investigate your claim.

Downloaded from the University of Groningen/UMCG research database (Pure): <http://www.rug.nl/research/portal>. For technical reasons the number of authors shown on this cover page is limited to 10 maximum.

Structural brain imaging correlates of ASD and ADHD across the lifespan: a hypothesis-generating review on developmental ASD–ADHD subtypes

Nanda Rommelse^{1,2} · Jan K. Buitelaar^{2,3} · Catharina A. Hartman⁴

Received: 25 June 2016 / Accepted: 11 November 2016 / Published online: 21 December 2016
© The Author(s) 2016. This article is published with open access at Springerlink.com

Abstract We hypothesize that it is plausible that biologically distinct developmental ASD–ADHD subtypes are present, each characterized by a distinct time of onset of symptoms, progression and combination of symptoms. The aim of the present narrative review was to explore if structural brain imaging studies may shed light on key brain areas that are linked to both ASD and ADHD symptoms and undergo significant changes during development. These findings may possibly pinpoint to brain mechanisms underlying differential developmental ASD–ADHD subtypes. To this end we brought together the literature on ASD and ADHD structural brain imaging symptoms and particularly highlight the adolescent years and beyond. Findings indicate that the vast majority of existing MRI studies has been cross-sectional and conducted in children, and sometimes did include adolescents as well, but without explicitly documenting on this age group. MRI studies documenting on age effects in adults with ASD and/or ADHD are rare, and if age is taken into

account, only linear effects are examined. Data from various studies suggest that a crucial distinctive feature underlying different developmental ASD–ADHD subtypes may be the differential developmental thinning patterns of the anterior cingulate cortex and related connections towards other prefrontal regions. These regions are crucial for the development of cognitive/effortful control and socio-emotional functioning, with impairments in these features as key to both ASD and ADHD.

Keywords Autism spectrum disorder · Attention-deficit/hyperactivity disorder · Comorbidity · Life span · MRI · Brain · Adults · Adolescence · Anterior cingulate cortex · Prefrontal

Background and aim

Autism spectrum disorder (ASD) and attention deficit hyperactivity disorder (ADHD) frequently co-occur. Exact comorbidity rates are not well known due to the DSM-IV restriction of diagnosing ASD and ADHD in the same individual. Hence, available diagnostic comorbidity estimates are based on only a few papers and are likely biased (see for review Rommelse et al. 2010). In addition, prevalence of the full diagnosis of ASD (and ADHD) are much more affected by administrative changes as is the case for prevalence of symptoms (Lundström et al. 2015 BMJ). Several papers have reported on the overlapping prevalence of symptoms of ASD and ADHD, a less biased method to examine the overlapping occurrence of both disorders (Lundstrom et al. 2015). A recent paper on a population-based twin sample of $N = 17,000$ children (9–12 years) concluded that ‘individuals with all three (i.e., social impairments, communication impairments, restricted

✉ Nanda Rommelse
n.lambregts-rommelse@psy.umcn.nl

¹ Department of Psychiatry, Donders Institute for Brain, Cognition and Behavior, Radboud University Medical Center, Nijmegen, The Netherlands

² Karakter, Child and Adolescent Psychiatry University Center, Nijmegen, The Netherlands

³ Department of Cognitive Neuroscience, Donders Institute for Brain, Cognition and Behavior, Radboud University Medical Center, Nijmegen, The Netherlands

⁴ Department of Psychiatry, Interdisciplinary Center of Psychopathology and Emotion Regulation (ICPE) & Research School of Behavioral and Cognitive Neuroscience, University Medical Center Groningen, University of Groningen, Groningen, The Netherlands

repetitive behaviors) ASD domains in the sample never showed hyperactivity alone but often exhibited co-occurring impulsivity, or co-occurring impulsivity and inattention' (p. 447; Ronald et al. 2014). Based on this sample (Table 2, p. 445; Ronald et al. 2014), 82% of the boys and 95% of the girls with high ASD traits on all three domains showed impairments on at least one of the three ADHD domains (inattention, hyperactivity, impulsivity); 42% of the boys and 62% of the girls with ASD traits on all three domains showed impairments on at least two ADHD symptom domains; and 24% of the boys and 66% of the girls with ASD traits on all three domains showed impairments on all three ADHD symptom domains. This shows that the vast majority of children with ASD (particularly girls) suffer from co-occurring ADHD traits on at least one domain.

Clinicians often struggle deciding if one, or the other, or both disorders, best describe the patient's problems. A strong body of literature has convincingly shown that many similarities are present in genetic factors, brain characteristics, and cognitive profiles (Doherty and Owen 2014; Dougherty et al. 2016; Edlow 2016; Fluegge 2016; Hartman et al. 2016; Homberg et al. 2016; Johnson et al. 2015; Pinto et al. 2016; Polderman et al. 2014; Rommelse et al. 2010, 2011; Ronald and Hoekstra 2011; Ronald et al. 2014; Scheinost et al. 2016; Simons et al. 2016; Tan et al. 2016; Taylor et al. 2015; Visser et al. 2016). However, this body of literature is for the vast majority based on the findings in childhood samples. Despite our knowledge of change in the mechanisms underlying the development of healthy individuals until elderly age, studies on neurodevelopmental disorders like ADHD and ASD have been strongly restricted to childhood. Age of onset for ASD and ADHD is nearly always in childhood (Jensen and Steinhausen 2015; but see recent work on late-onset ADHD, Agnew-Blais et al. 2016; Caye et al. 2016; Moffitt et al. 2015), which is the probable reason for this bias in the literature. This bias is remarkable, since it is already well known that developmental changes take place in both ADHD and ASD symptom domains also after childhood.

We recently elaborately reviewed the literature on ASD-ADHD symptom development across the lifespan and related cognitive/effortful control skills (Hartman et al. 2016), and concluded that both ADHD and ASD symptom constellations are not at all stable across development—with some symptom dimensions (attention problems and social problems) being much more persistent than other symptom dimensions (hyperactivity/impulsivity and repetitive behaviors). Importantly, we argued that the co-occurrence of ADHD and ASD symptoms seem to vary with age as well, with strongest co-occurrence in adolescence and least co-occurrence in toddlerhood and old age (Hartman et al. 2016). In line with this change,

cognitive/effortful control—a core component of self-regulation and functionally interdependent with social skills—undergoes substantial changes with age. Initial evidence suggests that complex executive functions (EFs), based on ratings in daily life, likewise show the greatest deviance in adolescence relative to normative development (Hartman et al. 2016). If indeed the socio-cognitive mechanisms behind the ASD-ADHD symptom co-occurrence may show changes across the lifespan as well, we argued that periods of strong cognitive and social change, i.e., infancy/toddlerhood, adolescence and old age, provide excellent time windows to study how ASD or ADHD develop side by side (Hartman et al. 2016).

Preliminary support for mechanistic change across development was found when reviewing genetically informative studies (Rommelse and Hartman 2016). Longitudinal twin studies on ADHD symptoms report that new, age specific genetic effects influence both ADHD symptom domains in adolescence and adulthood (e.g., Greven et al. 2011; Pingault et al. 2015). It is plausible that this holds for ASD as well, although there are currently no data to confirm this. Importantly, these findings pertain to heritability estimates based on quantitative genetic studies (mostly twin studies). An elucidation of the relevance of identified gene variants over the age span rests on molecular genetic studies with patients followed over the lifespan. Molecular genetic studies on ADHD and ASD are only beginning to take lifespan developmental change into account.

Thus, the above outlined results indicate changes occur in (the overlap of) ADHD and ASD symptom domains across the lifespan, which may be linked to age-related changes in involved etiological mechanisms. We hypothesize that it is plausible that biologically distinct developmental ASD-ADHD subtypes are present, each characterized by a distinct time of onset of symptoms, progression and combination of symptoms. We previously hypothesized that ASD and ADHD may be seen as different manifestations of one overarching disorder (Rommelse et al. 2011; van der Meer et al. 2012). The manifestations of this overarching disorder may range from ADHD with few if any social handicaps and problems, through ADHD with greater levels of social and communicative problems, to ASD as the most severe subtype characterized by additional and more severe social problems. Particularly during developmental periods of rapid change driven by normative genetic and environmental mechanisms (such as early childhood, adolescence, elderly age), symptoms may either become milder or reversely, increase and become fully manifest (Hartman et al. 2016). Based on the literature and clinical experience, we hypothesize that six meaningful developmental ASD-ADHD subtypes exist (Fig. 1): a very severe developmental subtype with still increasing ASD symptoms during

**ASD and ADHD as expressions of one overarching disorder:
hypothetical developmental subtypes from childhood to
adulthood**

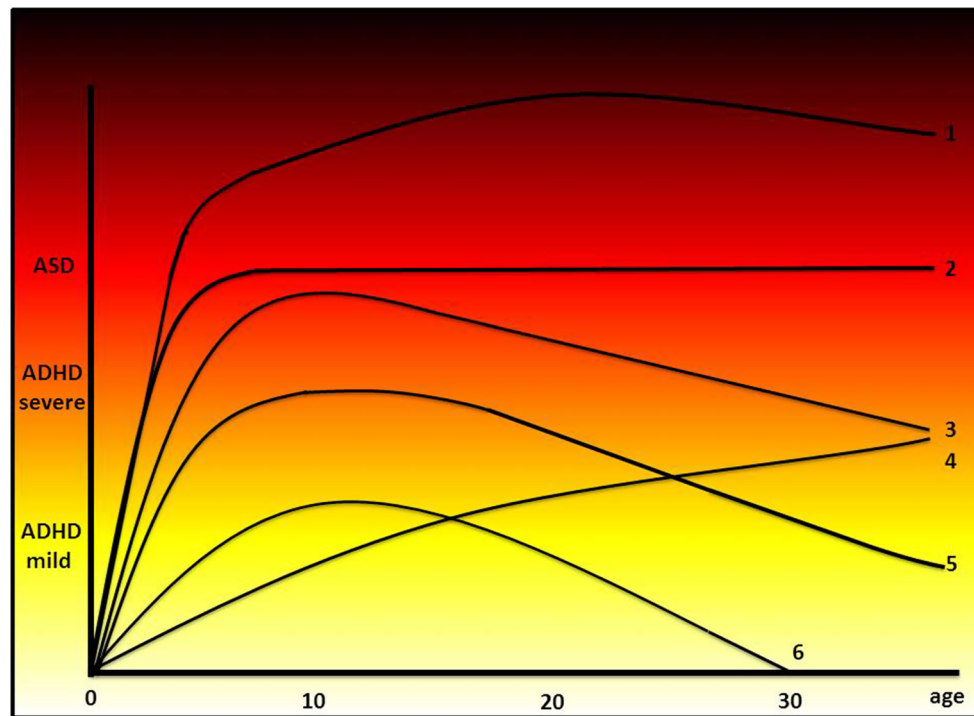

Fig. 1 ASD and ADHD as expressions of one overarching disorder: hypothetical developmental subtypes from childhood to adulthood. Hypothetical ASD–ADHD developmental subtypes from childhood to adulthood within the framework of an overarching disorder model. From *top to bottom* 1 a very severe developmental subtype with still increasing ASD symptoms during adolescence; 2 typically observed developmental subtype with increasing symptoms in childhood and stabilization afterwards; 3 subtype with very severe ADHD symptoms

approaching ASD levels during adolescence and becoming milder afterwards; 4 recently reported late-onset ADHD subtype with symptoms increasing during adolescence; 5 typically observed developmental subtype with ADHD symptoms without ASD symptoms, with ADHD symptoms becoming milder during adolescence; 6 typically observed mild ADHD subtype that mostly does not require intervention

adolescence; a typically observed developmental subtype with increasing symptoms in childhood and stabilization afterwards; a subtype with very severe ADHD symptoms approaching ASD levels during adolescence and becoming milder afterwards; a recently reported late-onset ADHD subtype with symptoms increasing during adolescence; a typically observed developmental subtype with ADHD symptoms without ASD symptoms, with ADHD symptoms becoming milder during adolescence; and a typically observed mild ADHD subtype that mostly does not require intervention. At least three predictions follow from this model:

1. If ASD is indeed best regarded as the more severe form, it is expected that infants and toddlers transgressing towards ASD will show precursors and symptoms of ADHD before the core symptoms of ASD become manifest (developmental subtypes 1, 2, 3);
2. It may be expected that in adolescence and young adulthood, when ADHD symptom improvement is

most pronounced in a proportion of individuals, ASD symptoms will likely improve as well. That is, this ‘transitory’ subtype suggests that the severe form of the overarching disorder is not likely to remain in the absence of the milder ADHD symptoms (developmental subtype 3);

3. For some children, once development has derailed and the most severe form of the disorder (ASD) has become manifest, an unrepairable damage has taken place and full recovery does not take place. These individuals that have developed ASD will always remain symptomatic to some extent, with co-occurring ADHD symptoms present. This ‘scarring’ subtype finds its parallel in, for example, permanent hearing loss after recurrent ear infections, leading to permanent bone malformations in the inner ear despite the absence of recurrent ear infections (developmental subtypes 1 and 2).

These developmental ASD–ADHD subtypes may each be linked to distinct brain developmental pathways. The

aim of the present narrative review was therefore to explore if structural brain imaging studies may shed light on key brain areas that are linked to both symptom constellations and undergo significant changes during development, particularly in the adolescent years and beyond. The findings may possibly pinpoint to brain mechanisms underlying the developmental ASD–ADHD subtypes. To this end we bring together the literature on ASD and ADHD structural brain imaging symptoms and particularly highlight the adolescent years and beyond. Our work will illustrate the need for a lifespan approach to detect brain-based developmental ADHD–ASD phenotypes.

Methods

Given that the focus of empirical studies, reviews and meta-analyses are usually on childhood years, we only briefly summarized the childhood literature and focused our search in the literature on the much less studied developmental periods of adolescence and adulthood instead. Studies were included reporting on dimensional measures of ASD and ADHD and/or categorical diagnoses. We searched for empirical studies with respondents beyond age 12, and if papers reported on a clinical diagnosis of ADHD and/or ASD we checked if the age of onset criteria were (retrospectively) determined, in accordance with DSM-5 criteria. Electronic literature searches via PubMed and Psycinfo were conducted for articles that were published before October 2016 (unlimited by date of publication) in the English language (unlimited by date of publication). We used broad search terms to not miss out on relevant work, subsequently scrutinizing abstracts, and if needed the full text, to determine if the study reported on findings relevant in relation to developmental aspects of core symptoms and brain characteristics. We were particularly keen on finding studies with multiple measures over time to capture possible longitudinal change. We confined ourselves to studies based on humans and filtered out those that were not described in English. Given that the information we were after is oftentimes “hidden” in papers (e.g., although not apparent from the title that a paper had a developmental focus, a correlation between age and symptoms could be provided), our research strategy was to employ a very lenient threshold at the level of inclusion based on the title, after which we made a more stringent selection of those papers that provided relevant developmental information. The following combinations of keywords were used to identify the relevant articles: ‘autism/ASD’, ‘ADHD’, ‘social’, ‘attention’, ‘activity’, ‘impulsivity’, ‘adolescence/adolescents’, ‘adult’, ‘longitudinal’, ‘prospective’, ‘development’, ‘brain’, ‘structural MRI’, ‘neuro’, and ‘structural imaging’. Both original research

articles and meta-analyses, and systematic and narrative reviews were included, and references in these papers were checked for additional relevant literature. Despite these attempts, we do not claim to be exhaustive and cover all papers that may have met the search criteria. Rather we want to highlight the need for a lifespan-approach in studying ASD–ADHD co-occurrence in relation to structural brain imaging and discuss findings in the context of an overarching disorder hypothesis.

We will start with an overview on the normal developmental pattern of structural brain correlates and associated etiological factors, followed by the findings for ADHD, then ASD and—although scarcely available—by findings directly related to both. Findings will be summarized and in the discussion we elaborate on new insights in the light of the overarching disorder hypothesis.

Results

Brain correlates and underlying mechanisms of typical development across the lifespan

Recent years have seen much progress in our knowledge on life course, and in particular adolescent brain development. These normative changes may follow different patterns, and in transaction with the environment, have unique consequences for ASD and ADHD (Picci and Scherf 2015; Shaw et al. 2015). From childhood to young adulthood, several studies using magnetic resonance imaging (MRI) scans have shown developmental changes of white and gray matter volumes and overall brain volume (see for reviews Hedman et al. 2012; Lebel and Beaulieu 2011; Mills and Tamnes 2014). Around 9 years of age a 1% annual brain growth is found which levels off until at age 13 and a gradual volume decrease sets in. White matter volume significantly increases with age till around age 30, while there is a concomitant decrease in gray matter volume. In contrast to common views on brain development, between late adolescence and young adulthood (18–35 years) possibly another wave of growth occurs or at least a period of no brain tissue loss. After age 35 years volume loss sets in which accelerates after age 60 (Hedman et al. 2012).

With increasing age between birth and young adulthood, the brain is increasingly organized into distinct neural networks, with increasing integration within networks and increasing segregation between networks (Sherman et al. 2014). Subcortical regions mature earlier than prefrontal regions (involved in controlled cognition) (Mills et al. 2014). The maturation of the prefrontal cortex shows a predominantly linear trajectory until late adolescence/young adulthood, but subcortical structures like the

striatum a quadratic trajectory, leading to a developmental disbalance of prefrontal control of subcortical functioning during adolescence (Casey et al. 2010; Galvan et al. 2006, 2007). This is possibly related to increased risk-taking, sensation-seeking behaviors and emotionality during adolescence, but also to increased ability for divergent thinking and creativity (Kleibeuker et al. 2013). Healthy cognitive aging appears to be linked to a preservation of structural brain integrity in old age rather than recruitment of ‘reserves’ (i.e., other brain networks) for maintaining cognitive abilities (reviewed in Draganski et al. 2013). This concept of ‘brain maintenance’ assumes the existence of a threshold of neurodegeneration burden, explaining superior cognitive performance by the preservation of the structural and functional integrity of the brain. In contrast, accelerated cognitive decline is mostly linked to neurodegeneration of structures in the prefrontal cortex (Henstridge et al. 2015).

It is unknown how these patterns of brain development across the lifespan are (dis)similar for males and females, since most MRI studies do not provide sufficient data to investigate differential effects between males and females across development (Hedman et al. 2012). Studies that do report on sex differences suggest brain volume may peak earlier in girls than in boys with a greater decline in cerebral volume in girls as compared with boys during adolescence (Lenroot et al. 2007; but see Ment et al. 2009). These sex differences on brain development shed light on the sex differences in normal adolescent development, but not on ASD and ADHD prevalence differences between the sexes. For that, more insight is needed in sex differences regarding very early brain development, from conception to school-age, the developmental period where the first precursors and symptoms of both disorders usually emerge. Nonetheless, they may aid explaining possible sex differences in the course of ADHD and ASD, a topic that has not been studied so far. Most studies in adulthood and old age suggest the rate of change in whole brain volume is similar in males and females (reviewed in Hedman et al. 2012).

When reviewing the underlying mechanisms responsible for these substantial brain changes during development, the heritability estimates of brain structures appear to change over the lifespan. Heritability estimates indicate how much variation in a trait in a population is due to genetic variation among individuals in that population. Heritability must be estimated from the similarities observed in subjects varying in their level of genetic or environmental similarity. Heritability estimates can change without any genetic change occurring, such as when the environment starts contributing to more (or less) variation; what matters is the relative contribution. It has been reported that brain areas that develop phylogenetically and ontologically early, such as the primary sensory cortex, show greater heritability in

childhood, whereas brain areas more pronounced in humans and involved in cognitive functions predominantly found in higher functioning species (like the dorsal prefrontal cortex) show greater heritability in adolescence relative to childhood (Lenroot et al. 2009). A meta-analysis on the heritability of brain development reported that heritability is stronger for brain structure (60–80%) than function (~40%), although the latter estimate was based on relatively few studies conducted so far and is usually less reliably estimated (lower test–retest reliability) (see for review Jansen et al. 2015). Substantial heritabilities were found for cortical surface area, cortical thickness, gray matter volume, and white matter volume, although estimates differed dependent on the region investigated. Overall, during development from childhood to adulthood, heritability estimates for most volume measures of brain structures slightly increased, but strong differences were found between white and gray matter volumes, with high heritability estimates for white—but not gray—matter already from birth onwards, possibly suggesting virtually no environmental influences on the ‘hard wiring’ of the brain (Jansen et al. 2015). Heritability measures for white matter microstructure (measured using DTI) showed lower heritability estimates compared to volume measurements (White and Gottesman 2012). Overall, findings suggest that heritability estimates for most brain structures are somewhat higher in adult twin samples than childhood/adolescent twin samples, but conclusions regarding *developmental change* in genetic effects cannot be drawn due to the cross-sectional nature of the samples, the collapsing of broad age ranges in one single group, and the absence of studies including age as moderator in analyses. A longitudinal study including a large group of children, adolescents and adults found that the heritability of cortical thickness increases gradually throughout late childhood and adolescence (Schmitt et al. 2014). To what extent these genetic influences on the developing brain are different in ADHD or ASD is currently unknown. Yet this is plausible, given the findings of strong heritabilities in brain areas associated with cognitive control, which is strongly linked to ADHD and ASD.

Zooming in on sex differences regarding genetic effects on brain development is particularly relevant given that the prevalence of ASD and ADHD are known to differ between the sexes. Brain specific sex-biased gene expression may to some extent underpin this prevalence difference. A meta-analysis specifically examining the role of sex-chromosomes on brain development, concluded that although the X and Y chromosomes have opposing effects on overall brain size, they exert highly convergent influences on local brain anatomy across phylogenetically and ontologically differentially developing brain areas, particularly centers for social perception, communication, and

decision-making (Raznahan et al. 2016), cognitive domains that play a key role in ASD and ADHD. In contrast, a meta-analysis examining the sex-biased expression of genes including all chromosomes in various human tissues, reported significant sex differences in gene expression in the brain, specifically in the anterior cingulate cortex (1818 genes) (Mayne et al. 2016). Surprisingly, many of these sex-biased genes were not under the direct influence of sex chromosome genes or sex hormones. These results combined suggest that sex-chromosomes appear not to play a major role in explaining sex differences regarding brain development (except overall size) and do not account for strong prevalence difference of ASD and ADHD between males and females; rather sex-biased expression of autosomal genes in the brain may account for sex differences in sexually dimorphic traits, among which ASD and ADHD.

The above described normative brain changes are not solely pre-programmed, but also under strong influence of a variety of environmental factors, such as (positive) parenting (Whittle et al. 2014), stressful life events (Luby et al. 2013; Lupien et al. 2009), or alcohol consumption (Luciana et al. 2013). The brain is all but static, strongly depending on the life phase specific alterations that occur within typical development and in transaction with the environment. There appear to be crucial time windows of plasticity that accommodate the new developmental tasks that individuals face (Khundrakpam et al. 2013, 2015). Suboptimal development during this sensitive time as this may be the case in ASD and ADHD may set the stage for changes in brain development later on. Understanding the mechanisms underlying these plastic brain changes—particularly during windows of increased plasticity—may contribute to distinguishing progressive brain changes in ADHD and ASD from healthy developmental processes.

Brain correlates of ADHD across the lifespan

During the last two decades, a large number of imaging studies have documented on structural brain characteristics in children with ADHD (see for reviews Cortese et al. 2012; McCarthy et al. 2014; Kasperek et al. 2015; Philip et al. 2012; Via et al. 2011). Volumetric studies have generally reported decreased cortical thickness and gray matter volumes in adults with ADHD relative to healthy controls (Proal et al. 2011). Focusing on longitudinal repeated MRI studies, including adolescents and adults, compared to what is known on normative changes, a series of studies by Shaw and colleagues on individuals with ADHD and controls are of relevance. One of the initial studies reported that children with ADHD showed relative slow cortical thinning in regions important for attentional control between the ages of ~9 years and ~14.5 years (Shaw et al. 2006, Shaw et al. 2007a, b; later (also

independently) replicated using dimensional measures of ADHD: Ducharme et al. 2012; Shaw et al. 2011). In addition, abnormalities in the development of cortical asymmetries from childhood (~10 years) to adolescent age (~17 years) were found (Shaw et al. 2009). This cohort has now been followed longitudinally until young adulthood (~24 years). The delay in cortical thinning was found to be related to a delay in the developmental trajectories of the surface area, but not in those of cortical gyrification (Shaw et al. Shaw et al. 2012a, b) and cortical thickening or minimal thinning was found exclusively among individuals who remitted (Shaw et al. 2013). Findings from this longitudinal sample thus suggest that delayed, and subsequently fixed cortical thinning may be a marker for ADHD persisting into adulthood.

Findings from other research groups are beginning to emerge. A cross-sectional comparison of cortical thickness in children, adolescents and adults with ADHD indicated that a thinning of the cortical surface in the right frontal lobe was present in all age groups (Almeida et al. 2010). However, an ongoing longitudinal pediatric neuroimaging study conducted across ages 5–25 years in both healthy and clinical populations, suggest white matter volumes increase and gray matter volumes follow an inverted U trajectory, with peak size occurring at different times in different regions. At a group level, differences related to ADHD are seen for gray and white matter volumes, rates of change, and for interconnectedness among disparate brain regions, illustrating the complex mix of ADHD brain correlates across age (Giedd et al. 2015).

When zooming in on MRI studies in adolescents with ADHD, an abnormally high fractional anisotropy (FA) in frontal networks, smaller prefrontal volumes, decreased orbitofrontal volumes and abnormalities in insula, occipital, and somatosensory areas have been documented (Davenport et al. 2010; Franck et al. 2016). Evidence for differential brain maturation processes underlying symptom domain specific improvements during adolescence has also been reported: lower FA and mean diffusivity (MD) (indices of white matter microstructure) in the left corticospinal tract at follow-up were associated with improvements of hyperactive/impulsive—but not inattentive—symptoms. Since the corticospinal tract is important in the control of voluntary movements, this may pinpoint to differential brain mechanisms underlying developmental changes during adolescence in the various symptom domains (Franck et al. 2015). In addition, abnormalities in subcortical volumes like the basal ganglia have been reported in adolescents with ADHD (and their first degree non-affected relatives) (Greven et al. 2015; Sobel et al. 2010), with cross-sectional findings suggesting these volumes decrease with age in controls but not in participants with ADHD (Greven et al. 2015). In a

longitudinal imaging study following children (~10.5 years) until early adolescence (~13 years), a nonprogressive loss of volume was reported in participants with ADHD in the superior cerebellar vermis which did not correlate with outcome. In contrast, progressively decreasing inferior-posterior cerebellar lobes correlated with worse outcome (but note, participants were still in early adolescence) (Mackie et al. 2007). These findings indicate significant age moderating effects occur during adolescence, possibly explaining the significant change in ADHD symptoms that take place in a proportion of patients during this time window.

A review on imaging studies in children and adults with ADHD concluded that results pointed to the persistence of changes in brain structure into adulthood, although there might be a tendency for improvement of caudate nucleus pathology (Kasperek et al. 2015). Furthermore, cross-sectional MRI studies in adults have reported no differences between persistent and remittent ADHD as well as region specific increased thickness in patients with ADHD (Duerden et al. 2012; Proal et al. 2011). In a cross-sectional population-based sample of adults in their late 60s and early 70s, it was examined whether ADHD symptoms correlate with callosal thickness (Luders et al. 2016). Results indicated that there were negative correlations between several regions within the corpus callosum and ADHD symptoms, possibly suggesting reduced inter-hemispheric communication/myelination related to ADHD symptoms at this age. However, these findings only pertained to males. In females, opposite findings emerged with callosal thickness (rostral body) being positively related to hyperactivity. The possibility of sexually dimorphic neurobiology of ADHD symptoms at this age as well as earlier in development remains a real possibility (Cortese et al. 2012; McCarthy et al. 2014; Philip et al. 2012; Via et al. 2011).

With a growing number of publications by independent research groups on longitudinal brain measures collected in individuals with ADHD, it is expected that in the upcoming years a more solid view will emerge on brain imaging correlates of persistent and remitted (or even adulthood-onset; see Agnew-Blais et al. 2016; Caye et al. 2016; Moffitt et al. 2015) cases of ADHD in males and females.

Brain correlates of ASD across the lifespan

Relative to ADHD, longitudinal MRI studies in adolescents and adults with ASD are scarce. Several lines of research suggest that cortical development in ASD sets out with accelerated expansion in early childhood, accelerated thinning later in childhood, and atypical thinning (decelerated versus accelerated, depending on cortical region) in early adulthood (Courchesne et al. 2011; Lange et al. 2015;

Ismail et al. 2016; Sacco et al. 2015; Wallace et al. 2015; Zielinski et al. 2014). This atypical trajectory of brain maturation gives rise to differences in functioning and connectivity and may make individuals with ASD at risk for accelerated cortical decline in later life (Ecker et al. 2015). Importantly, cortical thickness abnormalities in ASD are region-specific and remain dynamic well into adulthood (Ismail et al. 2016; Lange et al. 2015; Wallace et al. 2015; Zielinski et al. 2014; but see Wallace et al. 2012, reporting on developmentally stable thinner right superior temporal sulcus in relation to subclinical ASD traits in typically developing children and adolescents). Cross-sectional attempts to map age-related changes into adulthood confirm moderating effects of age on brain anatomy in ASD (e.g., Ismail et al. 2016; Itahashi et al. 2014; Kleinhans et al. 2012; Saitoh et al. 2001; Schumann et al. 2004), with potentially nonlinear relationships between subcortical volumes and brain volumes inducing heterogeneous findings in different study samples (Lefebvre et al. 2015). A recent meta-analysis on brain structures involved in social cognition documented significant increases in cortical thickness in individuals with ASD in the left pars opercularis aspect of the inferior frontal gyrus relative to age, and to mean thickness of the left hemisphere (Patriquin et al. 2016). Furthermore, interactions examining the combined effect of diagnosis, age and mean thickness revealed that the thickness of the left pars opercularis decreased in individuals with ASD as a function of age and as a function of the mean thickness of the right hemisphere combined. A similar effect was also noticed in the right fusiform gyrus, with ASD-control group differences heavily influenced by the interactions between age and mean thickness of the right hemisphere (Patriquin et al. 2016). Significant age moderating effects on subcortical structures in ASD have also been reported for the amygdala and the cerebellar vermal lobules VI-VII (Sacco et al. 2015; Stanfield et al. 2008). Despite the cross-sectional nature of these studies, age moderating effects on ASD-control group differences are clearly present and deserve attention within longitudinal studies.

Overlapping brain correlates of ADHD/ASD across the lifespan

Several imaging studies have compared brain characteristics in adolescents/young adults with ASD and ADHD symptoms (Brieber et al. 2007; Christakou et al. 2013; Fine et al. 2014; Lim et al. 2013, 2015). Findings are heterogeneous, with overlapping and nonoverlapping findings related to ASD and ADHD, but no consistent pattern has so far emerged. One study showed gray matter *reductions* in the medial temporal lobe and gray matter *increases* in the left inferior parietal cortex in *both ASD and ADHD* in

adolescence, with somewhat more profound increased gray matter volume in the right supramarginal gyrus in adolescents with ASD (Brieber et al. 2007). Other studies reported on dissimilar brain characteristics associated with ASD and ADHD in adolescence/adulthood. In one study, it was reported that adolescent boys (11–17 years) with ADHD showed gray matter *reductions* of the right posterior cerebellum and left middle/superior temporal gyrus, whereas adolescent boys with ASD showed to a lesser extent gray matter *increases* in the left middle/superior temporal gyrus (Lim et al. 2013, 2015). A small study comparing corpus callosum volumes in young adolescents [~ 13 years (8–18 years)] with ASD and ADHD, reported that larger midbody areas compared to controls were found in adolescents with ASD but not ADHD (Fine et al. 2014). Quantitative measures of ASD and ADHD in relation to gray matter volumes in healthy young adults (18–29 years) also showed non-overlapping results, with ASD symptoms correlating with the left posterior cingulate, and ADHD symptoms with the right parietal lobe, right temporal frontal cortex, bilateral thalamus, and left hippocampus/amygdala complex (Geurts et al. 2013, but see Koolschijn et al. 2015 for non-replication of ASD findings). This heterogeneous mix of findings is difficult to interpret due to the lack of longitudinal brain measures used, the small sample sizes with large heterogeneity within the clinical and control groups, the often arbitrary distinction between both clinical groups where comorbid ADHD is largely ignored in ASD studies and high levels of ASD symptoms are present in subjects with ADHD (as reported by for instance Brieber et al. 2007, the ASD affected group had equally high levels of ADHD symptoms as the ADHD affected group) and the various methods used to select brain measures of interest.

As indicated, no studies have longitudinally and simultaneously mapped ASD and ADHD symptoms in relation to brain characteristics in adolescents or adults. However, one longitudinal imaging study examined effortful control (self-report) in adolescents (T1 ~ 13 years, T2 ~ 16.5 years). Effortful control—the ability to voluntarily manage attention and inhibit or activate behavior as needed to adapt, especially in the context of low motivation—is associated with both ASD and ADHD. A study in healthy control participants reported that a greater age-related thinning of the left anterior cingulate cortex was associated with less reduction in effortful control and in turn with improvements in socio-emotional functioning and reductions of psychopathological symptoms (aggression, mood and anxiety) (Vijayakumar et al. 2014). In other words, an increased/accelerated thinning of the anterior cingulate cortex was associated with more stable levels of effortful control and in turn with better socio-emotional functioning. Although no direct link with ADHD or ASD was made in this study, the findings

correspond with the studies reporting on delayed/decelerated thinning in adolescence/young adulthood in ASD and ADHD. In a cross-sectional attempt to map gray and white matter volume changes in relation to both ADHD and ASD symptoms in ADHD affected adolescents [~ 17 years (10–26 years)] (O'Dwyer et al. 2014, 2016), ASD symptoms strongly diminished with age in ADHD affected adolescents. Subjects with ADHD without ASD symptoms had smaller total brain volumes than control subjects, which was not the case for adolescents with ADHD and stable high ASD symptom levels. Subclinical elevated ASD symptom levels were associated with more gray matter volume, whereas more clinical levels of ASD symptoms were associated with both increased gray and white matter volumes (O'Dwyer et al. 2014). Furthermore, the caudate nucleus and globus pallidus volumes appeared of critical importance in predicting the level of ASD-like symptoms of participants with ADHD (O'Dwyer et al. 2016). However, these effects did not appear to be related to age, albeit the findings pertained to individuals of different ages rather than longitudinal changes.

Summary and discussion

In summary, in healthy controls distinct developmental trajectories have been observed for cortical thickness, myelination and maturation of distinct neural networks, volume changes in individual structures, and hemispheric specialization. Cortical thickness can be used to estimate individuals' brain maturity. What is clearly evident is that brain maturation in ADHD and ASD is altered or delayed from (early) childhood on. This likely changes the brain further on in development, compounding effects due to altered daily life experiences and compensatory brain changes. That the typically developing human brain is not fully mature until well into adulthood—and also remains to a certain degree receptive and flexible during the entire life—suggests that in ASD and ADHD cortical maturation is likely protracted until further across the lifespan, in combination with permanent alterations. The vast majority of existing MRI studies, however, has been cross-sectional, based on small samples and conducted in children, and sometimes did include adolescents as well, but without explicitly documenting on this age group. MRI studies documenting on age effects in adults with ASD and/or ADHD are rare, and if age is taken into account, only linear effects are examined. The few studies directly comparing brain characteristics associated with ASD and ADHD provide a heterogeneous mix of findings that is difficult to interpret due to the lack of longitudinal brain measures, the various methods used, and the sometimes arbitrary distinction between both clinical groups.

ADHD and ASD symptoms are developmentally complex phenotypes characterized by both continuity and change across the life span. We plotted six hypothetical developmental ASD–ADHD subtypes based on the overarching disorder hypothesis (see Fig. 1). We hypothesize that these different developmental subtypes may have distinct causes and distinct functional outcomes. A crucial distinctive feature underlying these various developmental subtypes may be the differential developmental thinning patterns of the anterior cingulate cortex and related connections towards other prefrontal regions. As reviewed above, these regions are crucial for the development of cognitive/effortful control and poorer socio-emotional functioning (Alahyane et al. 2014; Cachia et al. 2016; Gariépy et al. 2014; Lincoln and Hooker 2014; Ordaz et al. 2013; Peters et al. 2016), two key common features underlying both ASD and ADHD. Currently, data are lacking to confirm or refute these ASD–ADHD developmental subtypes as well as the potential role of distinct developmental thinning patterns of the ACC and related connections towards other prefrontal regions underlying these developmental subtypes. Longitudinal studies are needed that repeatedly map both ASD and ADHD symptoms from childhood age onwards until late adulthood and relate these symptom trajectories to repeatedly measured brain characteristics.

Our review indicates that findings on neural mechanisms underlying ASD and ADHD in childhood years cannot be automatically extrapolated to adolescence and adulthood. Findings from genetic factors underlying brain structure show greater heritability in childhood for earlier maturing areas and greater heritability in adulthood for later maturing areas. Understanding the mechanisms underlying these normative brain changes—particularly during windows of increased plasticity—may contribute to distinguishing progressive brain changes in ADHD and ASD from healthy developmental processes. It is likely that adolescence and young adulthood are crucial phases wherein new genetic effects may become relevant in determining further development of cortical thickness, general cognitive ability and potentially neurodevelopmental disorders (Greven et al. 2011; Pingault et al. 2015). Suboptimal brain development during this sensitive time as this is the case in ASD and ADHD may set the stage for significant changes in brain development later on. Available evidence suggests these genetic factors influencing suboptimal brain development are largely generic instead of disorder-specific.

The clear age effects on—and large within group heterogeneity of—brain anatomy in relation to ASD and ADHD symptoms, do call into question the attempts to design uniform brain-based diagnostic classification algorithms that largely ignore these age effects and within group heterogeneity (see for extensive reviews

Arbabshirani et al. 2016; Wolfers et al. 2015). We believe that developmentally and gender sensitive MRI markers need to be used to detect biologically more homogeneous subtypes. Needed are empirical modeling approaches that go beyond ‘lumping and splitting’ (see for review Marquand et al. 2016b) to re(de)fine developmental phenotypic subgroups based on multidimensional, longitudinally measured quantitative symptom levels instead of using cross-sectional, DSM-based heterogeneous groups. Given the tremendous methodological progress that is being made in the field neuroimaging (like multimodal MRI), it becomes increasingly possible to link multivariate neurobiological mechanisms to these behaviorally refined subtypes, for instance using a normative modeling approach (Marquand et al. 2016a). Normative modeling provides a natural framework to estimate the deviation from normal functioning at the individual level without dichotomizing the cohort. Such efforts are needed to be able to detect etiologically distinct developmental subtypes, which in turn can inform prognosis and choice for intervention.

Acknowledgements We would like to thank our colleagues Prof. Hilde Geurts and prof. Barbara Franke for their valuable comments on this manuscript.

Compliance with ethical standards

Conflict of interest None of the authors report potential conflicts of interest.

Open Access This article is distributed under the terms of the Creative Commons Attribution 4.0 International License (<http://creativecommons.org/licenses/by/4.0/>), which permits unrestricted use, distribution, and reproduction in any medium, provided you give appropriate credit to the original author(s) and the source, provide a link to the Creative Commons license, and indicate if changes were made.

References

- Agnew-Blais JC, Polanczyk GV, Danese A, Wertz J, Moffitt TE, Arseneault L (2016) Evaluation of the persistence, remission, and emergence of attention-deficit/hyperactivity disorder in young adulthood. *JAMA Psychiatry*. 73(7):713–720
- Alahyane N, Brien DC, Coe BC, Stroman PW, Munoz DP (2014) Developmental improvements in voluntary control of behavior: effect of preparation in the fronto-parietal network? *Neuroimage*. 98:103–117
- Almeida LG, Ricardo-Garcell J, Prado H, Barajas L, Fernández-Bouzas A, Avila D, Martínez RB (2010) Reduced right frontal cortical thickness in children, adolescents and adults with ADHD and its correlation to clinical variables: a cross-sectional study. *J Psychiatr Res* 4(16):1214–1223
- Arbabshirani MR, Plis S, Sui J, Calhoun VD (2016) Single subject prediction of brain disorders in neuroimaging: Promises and pitfalls. *Neuroimage*. doi:10.1016/j.neuroimage.2016.02.079
- Brieber S, Neufang S, Bruning N, Kamp-Becker I, Remschmidt H, Herpertz-Dahlmann B, Fink GR, Konrad K (2007) Structural brain abnormalities in adolescents with autism spectrum disorder

- and patients with attention deficit/hyperactivity disorder. *J Child Psychol Psychiatry* 48(12):1251–1258
- Cachia A, Borst G, Tissier C, Fisher C, Plaze M, Gay O, Rivi�re D, Gogtay N, Giedd J, Mangin JF, Houd� O, Raznahan A (2016) Longitudinal stability of the folding pattern of the anterior cingulate cortex during development. *Dev Cogn Neurosci* 19:122–127
- Casey BJ, Jones RM, Levita L, Libby V, Pattwell SS, Ruberry EJ, Soliman F, Somerville LH (2010) The storm and stress of adolescence: insights from human imaging and mouse genetics. *Dev Psychobiol* 52(3):225–235
- Caye A, Rocha TB, Anselmi L, Murray J, Menezes AM, Barros FC, Goncalves H, Wehrmeister F, Jensen CM, Steinhausen HC, Swanson JM, Kieling C, Rohde LA (2016) Attention-deficit/hyperactivity disorder trajectories from childhood to young adulthood: evidence from a birth cohort supporting a late-onset syndrome. *JAMA Psychiatry*. 73(7):705–712
- Christakou A, Murphy CM, Chantiluke K, Cubillo AI, Smith AB, Giampietro V, Daly E, Ecker C, Robertson D, MRC AIMS consortium, Murphy DG, Rubia K (2013) Disorder-specific functional abnormalities during sustained attention in youth with Attention Deficit Hyperactivity Disorder (ADHD) and with autism. *Mol Psychiatry* 18(2):236–244
- Cortese S, Kelly C, Chabernaud C, Proal E, Di Martino A, Milham MP, Castellanos FX (2012) Toward systems neuroscience of ADHD: a meta-analysis of 55 fMRI studies. *Am J Psychiatry* 169(10):1038–1055
- Courchesne E, Campbell K, Solso S (2011) Brain growth across the life span in autism: age-specific changes in anatomical pathology. *Brain Res* 1380:138–145
- Davenport ND, Karatekin C, White T, Lim KO (2010) Differential fractional anisotropy abnormalities in adolescents with ADHD or schizophrenia. *Psychiatry Res* 181(3):193–198
- Doherty JL, Owen MJ (2014) Genomic insights into the overlap between psychiatric disorders: implications for research and clinical practice. *Genome Med*. 6:29
- Dougherty CC, Evans DW, Myers SM, Moore GJ, Michael AM (2016) A comparison of structural brain imaging findings in autism spectrum disorder and attention-deficit hyperactivity disorder. *Neuropsychol Rev* 26(1):25–43
- Draganski B, Lutti A, Kherif F (2013) Impact of brain aging and neurodegeneration on cognition: evidence from MRI. *Curr Opin Neurol* 26(6):640–645
- Ducharme S, Hudziak JJ, Botteron KN, Albaugh MD, Nguyen TV, Karama S et al (2012) Decreased regional cortical thickness and thinning rate are associated with inattention symptoms in healthy children. *J Am Acad Child Adolesc Psychiatry* 51(1):18–27
- Duerden EG, Mak-Fan KM, Taylor MJ, Roberts SW (2012) Regional differences in grey and white matter in children and adults with autism spectrum disorders: an activation likelihood estimate (ALE) meta-analysis. *Autism Res*. 5(1):49–66
- Ecker C, Bookheimer SY, Murphy DG (2015) Neuroimaging in autism spectrum disorder: brain structure and function across the lifespan. *Lancet Neurol* 14(11):1121–1134
- Edlow AG (2016) Maternal obesity and neurodevelopmental and psychiatric disorders in offspring. *Prenat Diagn*. doi:10.1002/pd.4932
- Fine JG, Musielak KA, Semrud-Clikeman M (2014) Smaller splenium in children with nonverbal learning disability compared to controls, high-functioning autism and ADHD. *Child Neuropsychol*. 20(6):641–661
- Fluegge K (2016) Does environmental exposure to the greenhouse gas, N₂O, contribute to etiological factors in neurodevelopmental disorders? A mini-review of the evidence. *Environ Toxicol Pharmacol* 47:6–18
- Franx W, Zwiers MP, Mennes M, Oosterlaan J, Heslenfeld D, Hoekstra PJ et al (2015) White matter microstructure and developmental improvement of hyperactive/impulsive symptoms in attention-deficit/hyperactivity disorder. *J Child Psychol Psychiatry* 56(12):1289–1297
- Franx W, Llera A, Mennes M, Zwiers MP, Faraone SV, Oosterlaan J, Heslenfeld D, Hoekstra PJ, Hartman CA, Franke B, Buitelaar JK, Beckmann CF (2016) Integrated analysis of gray and white matter alterations in attention-deficit/hyperactivity disorder. *Neuroimage Clin*. 11:357–367
- Galvan A, Hare TA, Parra CE, Penn J, Voss H, Glover G, Casey BJ (2006) Earlier development of the accumbens relative to orbitofrontal cortex might underlie risk-taking behavior in adolescents. *J Neurosci* 26(25):6885–6892
- Galvan A, Hare T, Voss H, Glover G, Casey BJ (2007) Risk-taking and the adolescent brain: who is at risk? *Dev Sci*. 10(2):F8–F14
- Gari�py JF, Watson KK, Du E, Xie DL, Erb J, Amasino D, Platt ML (2014) Social learning in humans and other animals. *Front Neurosci*. 8:58
- Geurts HM, Ridderinkhof KR, Scholte HS (2013) The relationship between grey-matter and ASD and ADHD traits in typical adults. *J Autism Dev Disord* 43(7):1630–1641
- Giedd JN, Raznahan A, Alexander-Bloch A, Schmitt E, Gogtay N, Rapoport JL (2015) Child psychiatry branch of the National Institute of Mental Health longitudinal structural magnetic resonance imaging study of human brain development. *Neuropsychopharmacology*. 40(1):43–49
- Greven CU, Asherson P, Rijdsdijk FV, Plomin R (2011) A longitudinal twin study on the association between inattentive and hyperactive-impulsive ADHD symptoms. *J Abnorm Child Psychol* 39(5):623–632
- Greven CU, Bralten J, Mennes M, O'Dwyer L, van Hulzen KJ, Rommelse N et al (2015) Developmentally stable whole-brain volume reductions and developmentally sensitive caudate and putamen volume alterations in those with attention-deficit/hyperactivity disorder and their unaffected siblings. *JAMA Psychiatry*. 72(5):490–499
- Hartman CA, Geurts HM, Franke B, Buitelaar JK, Rommelse NN (2016) Changing ASD-ADHD symptom co-occurrence across the lifespan with adolescence as crucial time window: Illustrating the need to go beyond childhood. *Neurosci Biobehav Rev* 71:529–541
- Hedman AM, van Haren NE, Schnack HG, Kahn RS, Hulshoff Pol HE (2012) Human brain changes across the life span: a review of 56 longitudinal magnetic resonance imaging studies. *Hum Brain Mapp* 33(8):1987–2002
- Henstridge CM, Jackson RJ, Kim JM, Herrmann AG, Wright AK, Harris SE et al (2015) Post-mortem brain analyses of the Lothian Birth Cohort 1936: extending lifetime cognitive and brain phenotyping to the level of the synapse. *Acta Neuropathol Commun*. 3:53
- Homberg JR, Kyzar EJ, Scattoni ML, Norton WH, Pittman J, Gaikwad S, Nguyen M, Poudel MK, Ullmann JF, Diamond DM, Kaluyeva AA, Parker MO, Brown RE, Song C, Gainetdinov RR, Gottesman II, Kalueff AV (2016) Genetic and environmental modulation of neurodevelopmental disorders: translational insights from labs to beds. *Brain Res Bull* 125:79–91
- Ismail MM, Keynton RS, Mostapha MM, ElTanboly AH, Casanova MF, Gimel'farb GL, El-Baz A (2016) Studying autism spectrum disorder with structural and diffusion magnetic resonance imaging: a survey. *Front Hum Neurosci*. 10:211
- Itahashi T, Yamada T, Nakamura M, Watanabe H, Yamagata B, Jimbo D, Shioda S, Kuroda M, Toriizuka K, Kato N, Hashimoto R (2014) Linked alterations in gray and white matter morphology in adults with high-functioning autism spectrum disorder: a multimodal brain imaging study. *Neuroimage Clin*. 7:155–169

- Jansen A, Mous SE, White T, Posthuma D, Polderman TJ (2015) What twin studies tell us about the heritability of brain development, morphology, and function: a review. *Neuropsychol Rev* 25(1):27–46
- Jensen CM, Steinhausen HC (2015) Comorbid mental disorders in children and adolescents with attention-deficit/hyperactivity disorder in a large nationwide study. *Atten Deficit Hyperact Disord* 7(1):27–38
- Johnson MH, Gliga T, Jones E, Charman T (2015) Annual research review: infant development, autism, and ADHD—early pathways to emerging disorders. *J Child Psychol Psychiatry* 56(3):228–247
- Kasperek T, Theiner P, Filova A (2015) Neurobiology of ADHD from childhood to adulthood: findings of imaging methods. *J Atten Disord* 19(11):931–943
- Khundrakpam BS, Reid A, Brauer J, Carbonell F, Lewis J, Ameis S, Karama S, Lee J, Chen Z, Das S, Evans AC, Brain Development Cooperative Group (2013) Developmental changes in organization of structural brain networks. *Cereb Cortex* 23(9):2072–2085
- Khundrakpam BS, Tohka J, Evans AC, Brain Development Cooperative Group (2015) Prediction of brain maturity based on cortical thickness at different spatial resolutions. *Neuroimage* 111:350–359
- Kleibeuker SW, De Dreu CK, Crone EA (2013) The development of creative cognition across adolescence: distinct trajectories for insight and divergent thinking. *Dev Sci* 16(1):2–12
- Kleinmans NM, Pauley G, Richards T, Neuhaus E, Martin N, Corrigan NM et al (2012) Age-related abnormalities in white matter microstructure in autism spectrum disorders. *Brain Res* 2012(1479):1–16
- Koolschijn PC, Geurts HM, van der Leij AR, Scholte HS (2015) Are autistic traits in the general population related to global and regional brain differences? *J Autism Dev Disord* 45(9):2779–2791
- Lange N, Travers BG, Bigler ED, Prigge MB, Froehlich AL, Nielsen JA et al (2015) Longitudinal volumetric brain changes in autism spectrum disorder ages 6–35 years. *Autism Res* 8(1):82–93
- Lebel C, Beaulieu C (2011) Longitudinal development of human brain wiring continues from childhood into adulthood. *J Neurosci* 31:10937–10947
- Lefebvre A, Beggiato A, Bourgeron T, Toro R (2015) Neuroanatomical diversity of corpus callosum and brain volume in autism: meta-analysis, analysis of the autism brain imaging data exchange project, and simulation. *Biol Psychiatry* 78(2):126–134
- Lenroot RK, Gogtay N, Greenstein DK, Wells EM, Wallace GL, Clasen LS, Blumenthal JD, Lerch J, Zijdenbos AP, Evans AC, Thompson PM, Giedd JN (2007) Sexual dimorphism of brain developmental trajectories during childhood and adolescence. *Neuroimage* 36:1065–1073
- Lenroot RK, Schmitt JE, Ordaz SJ, Wallace GL, Neale MC, Lerch JP et al (2009) Differences in genetic and environmental influences on the human cerebral cortex associated with development during childhood and adolescence. *Hum Brain Mapp* 30:163–174
- Lim L, Marquand A, Cubillo AA, Smith AB, Chantiluke K, Simmons A, Mehta M, Rubia K (2013) Disorder-specific predictive classification of adolescents with attention deficit hyperactivity disorder (ADHD) relative to autism using structural magnetic resonance imaging. *PLoS One* 8(5):e63660
- Lim L, Chantiluke K, Cubillo AI, Smith AB, Simmons A, Mehta MA, Rubia K (2015) Disorder-specific grey matter deficits in attention deficit hyperactivity disorder relative to autism spectrum disorder. *Psychol Med* 45(5):965–976
- Lincoln SH, Hooker CI (2014) Neural structure and social dysfunction in individuals at clinical high risk for psychosis. *Psychiatry Res* 224(3):152–158
- Luby J, Belden A, Botteron K, Marrus N, Harms MP, Babb C et al (2013) The effects of poverty on childhood brain development: the mediating effect of caregiving and stressful life events. *JAMA Pediatr* 167(12):1135–1142
- Luciana M, Collins PF, Muetzel RL, Lim KO (2013) Effects of alcohol use initiation on brain structure in typically developing adolescents. *Am J Drug Alcohol Abuse* 39(6):345–355
- Luders E, Kurth F, Das D, Oyarce DE, Shaw ME, Sachdev P, Easteal S, Anstey KJ, Cherbuin N (2016) Associations between corpus callosum size and ADHD symptoms in older adults: the PATH through life study. *Psychiatry Res* 256:8–14
- Lundström S, Reichenberg A, Anckarsäter H, Lichtenstein P, Gillberg C (2015) Autism phenotype versus registered diagnosis in Swedish children: prevalence trends over 10 years in general population samples. *BMJ* 350:h1961
- Lupien SJ, McEwen BS, Gunnar MR, Heim C (2009) Effects of stress throughout the lifespan on the brain, behaviour and cognition. *Nat Rev Neurosci* 10(6):434–445
- Mackie S, Shaw P, Lenroot R, Pierson R, Greenstein DK, Nugent TF 3rd, Sharp WS et al (2007) Cerebellar development and clinical outcome in attention deficit hyperactivity disorder. *Am J Psychiatry* 164(4):647–655
- Marquand AF, Rezek I, Buitelaar J, Beckmann CF (2016a) Understanding heterogeneity in clinical cohorts using normative models: beyond case-control studies. *Biol Psychiatry* 80(7):552–561
- Marquand AF, Wolfers T, Mennes M, Buitelaar J, Beckmann CF (2016b) Beyond lumping and splitting: a review of computational approaches for stratifying psychiatric disorders. *Biol Psychiatry Cogn Neurosci Neuroimaging* 1(5):433–447
- Mayne BT, Bianco-Miotto T, Buckberry S, Breen J, Clifton V, Shoubridge C, Roberts CT (2016) Large scale gene expression meta-analysis reveals tissue-specific, sex-biased gene expression in humans. *Front Genet* 7:183
- McCarthy H, Skokauskas N, Frodl T (2014) Identifying a consistent pattern of neural function in attention deficit hyperactivity disorder: a meta-analysis. *Psychol Med* 44(4):869–880
- Ment LR, Kesler S, Vohr B, Katz KH, Baumgartner H, Schneider KC, Delancy S, Silbereis J, Duncan CC, Constable RT, Makuch RW, Reiss AL (2009) Longitudinal brain volume changes in preterm and term control subjects during late childhood and adolescence. *Pediatrics* 123:503–511
- Mills KL, Tamnes CK (2014) Methods and considerations for longitudinal structural brain imaging analysis across development. *Dev Cogn Neurosci* 9:172–190
- Mills KL, Goddings AL, Clasen LS, Giedd JN, Blakemore SJ (2014) The developmental mismatch in structural brain maturation during adolescence. *Dev Neurosci* 36(3–4):147–160
- Moffitt TE, Houts R, Asherson P, Belsky DW, Corcoran DL, Hammerle M et al (2015) Is adult ADHD a childhood-onset neurodevelopmental disorder? Evidence from a four-decade longitudinal cohort study. *Am J Psychiatry* 172(10):967–977
- O'Dwyer L, Tanner C, van Dongen EV, Greven CU, Bralten J, Zwiers MP et al (2014) Brain volumetric correlates of autism spectrum disorder symptoms in attention deficit/hyperactivity disorder. *PLoS One* 9(6):e101130
- O'Dwyer L, Tanner C, van Dongen EV, Greven CU, Bralten J, Zwiers MP, Franke B, Heslenfeld D, Oosterlaan J, Hoekstra PJ, Hartman CA, Groen W, Rommelse N, Buitelaar JK (2016) Decreased left caudate volume is associated with increased severity of autistic-like symptoms in a Cohort of ADHD patients and their unaffected siblings. *PLoS One* 11(11):e0165620
- Ordaz SJ, Foran W, Velanova K, Luna B (2013) Longitudinal growth curves of brain function underlying inhibitory control through adolescence. *J Neurosci* 33(46):18109–18124

- Patriquin MA, DeRamus T, Libero LE, Laird A, Kana RK (2016) Neuroanatomical and neurofunctional markers of social cognition in autism spectrum disorder. *Hum Brain Mapp* 37(11):3957–3978
- Peters S, Van Duijvenvoorde AC, Koolschijn PC, Crone EA (2016) Longitudinal development of frontoparietal activity during feedback learning: contributions of age, performance, working memory and cortical thickness. *Dev Cogn Neurosci* 19:211–222
- Philip RC, Dauvermann MR, Whalley HC, Baynham K, Lawrie SM, Stanfield AC (2012) A systematic review and meta-analysis of the fMRI investigation of autism spectrum disorders. *Neurosci Biobehav Rev* 36(2):901–942
- Picci G, Scherf KS (2015) A two-hit model of autism: adolescence as the second hit. *Clin Psychol Sci* 3(3):349–371
- Pingault JB, Viding E, Galéra C, Greven CU, Zheng Y, Plomin R, Rijdsdijk F (2015) Genetic and environmental influences on the developmental course of attention-deficit/hyperactivity disorder symptoms from childhood to adolescence. *JAMA Psychiatry* 72(7):651–658
- Pinto R, Rijdsdijk F, Ronald A, Asherson P, Kuntsi J (2016) The genetic overlap of attention-deficit/hyperactivity disorder and autistic-like traits: an investigation of individual symptom scales and cognitive markers. *J Abnorm Child Psychol* 44(2):335–345
- Polderman TJ, Hoekstra RA, Posthuma D, Larsson H (2014) The co-occurrence of autistic and ADHD dimensions in adults: an etiological study in 17,770 twins. *Transl Psychiatry* 4:e435
- Proal E, Reiss PT, Klein RG, Mannuzza S, Gotimer K, Ramos-Olazagasti MA et al (2011) Brain gray matter deficits at 33-year follow-up in adults with attention-deficit/hyperactivity disorder established in childhood. *Arch Gen Psychiatry* 68(11):1122–1134
- Raznahan A, Lee NR, Greenstein D, Wallace GL, Blumenthal JD, Clasen LS, Giedd JN (2016) Globally divergent but locally convergent X- and Y-chromosome influences on cortical development. *Cereb Cortex* 26(1):70–79
- Rommelse NN, Hartman CA (2016) Review: changing (shared) heritability of ASD and ADHD across the lifespan. *Eur Child Adolesc Psychiatry* 25(3):213–215
- Rommelse NN, Franke B, Geurts H, Hartman CA, Buitelaar JK (2010) Shared heritability of attention-deficit/hyperactivity disorder and autism spectrum disorder. *Eur Child Adolesc Psychiatry* 19:281–295
- Rommelse NN, Geurts HM, Franke B, Buitelaar JK, Hartman CA (2011) A review on cognitive and brain endophenotypes that may be common in autism spectrum disorder and attention-deficit/hyperactivity disorder and facilitate the search for pleiotropic genes. *Neurosci Biobehav Rev* 35:1363–1396
- Ronald A, Hoekstra RA (2011) Autism spectrum disorders and autistic traits: a decade of new twin studies. *Am J Med Gen B: Neuropsych Gen* 156:255–274
- Ronald A, Larsson H, Anckarsäter H, Lichtenstein P (2014) Symptoms of autism and ADHD: a Swedish twin study examining their overlap. *J Abnorm Psychol* 123(2):440–451
- Sacco R, Gabriele S, Persico AM (2015) Head circumference and brain size in autism spectrum disorder: a systematic review and meta-analysis. *Psychiatry Res* 234(2):239–251
- Saitoh O, Karns CM, Courchesne E (2001) Development of the hippocampal formation from 2 to 42 years: mRI evidence of smaller area dentata in autism. *Brain* 124(Pt 7):1317–1324
- Scheinost D, Sinha R, Cross SN, Kwon SH, Sze G, Constable RT, Ment LR (2016) Does prenatal stress alter the developing connectome? *Pediatr Res*. doi:10.1038/pr.2016.197
- Schmitt JE, Neale MC, Fassassi B, Perez J, Lenroot RK, Wells EM, Giedd JN (2014) The dynamic role of genetics on cortical patterning during childhood and adolescence. *Proc Natl Acad Sci USA* 111(18):6774–6779
- Schumann CM, Hamstra J, Goodlin-Jones BL, Lotspeich LJ, Kwon H, Buonocore MH, Lammers CR, Reiss AL, Amaral DG (2004) The amygdala is enlarged in children but not adolescents with autism; the hippocampus is enlarged at all ages. *J Neurosci* 24(28):6392–6401
- Shaw P, Lerch J, Greenstein D, Sharp W, Clasen L, Evans A et al (2006) Longitudinal mapping of cortical thickness and clinical outcome in children and adolescents with attention-deficit/hyperactivity disorder. *Arch Gen Psychiatry* 63(5):540–549
- Shaw P, Eckstrand K, Sharp W, Blumenthal J, Lerch JP, Greenstein D et al (2007a) Attention-deficit/hyperactivity disorder is characterized by a delay in cortical maturation. *Proc Natl Acad Sci USA* 104(49):19649–19654
- Shaw P, Gornick M, Lerch J, Addington A, Seal J, Greenstein D et al (2007b) Polymorphisms of the dopamine D4 receptor, clinical outcome, and cortical structure in attention-deficit/hyperactivity disorder. *Arch Gen Psychiatry* 64(8):921–931
- Shaw P, Lalonde F, Lepage C, Rabin C, Eckstrand K, Sharp W et al (2009) Development of cortical asymmetry in typically developing children and its disruption in attention-deficit/hyperactivity disorder. *Arch Gen Psychiatry* 66(8):888–896
- Shaw P, Gilliam M, Liverpool M, Weddle C, Malek M, Sharp W et al (2011) Cortical development in typically developing children with symptoms of hyperactivity and impulsivity: support for a dimensional view of attention deficit hyperactivity disorder. *Am J Psychiatry* 168(2):143–151
- Shaw M, Hodgkins P, Caci H, Young S, Kahle J, Woods AG, Arnold LE (2012a) A systematic review and analysis of long-term outcomes in attention deficit hyperactivity disorder: effects of treatment and non-treatment. *BMC Med* 10:99
- Shaw P, Malek M, Watson B, Sharp W, Evans A, Greenstein D (2012b) Development of cortical surface area and gyrification in attention-deficit/hyperactivity disorder. *Biol Psychiatry* 72(3):191–197
- Shaw P, Malek M, Watson B, Greenstein D, de Rossi P, Sharp W (2013) Trajectories of cerebral cortical development in childhood and adolescence and adult attention-deficit/hyperactivity disorder. *Biol Psychiatry* 74(8):599–606
- Shaw P, Sudre G, Wharton A, Weingart D, Sharp W, Sarlls J (2015) White matter microstructure and the variable adult outcome of childhood attention deficit hyperactivity disorder. *Neuropsychopharmacology* 40(3):746–754
- Sherman LE, Rudie JD, Pfeifer JH, Masten CL, McNealy K, Dapretto M (2014) Development of the default mode and central executive networks across early adolescence: a longitudinal study. *Dev Cogn Neurosci* 10:148–159
- Simons A, Eyskens F, Glazemakers I, van West D (2016) Can psychiatric childhood disorders be due to inborn errors of metabolism? *Eur Child Adolesc Psychiatry*. doi:10.1007/s00787-016-0908-4
- Sobel LJ, Bansal R, Maia TV, Sanchez J, Mazzone L, Durkin K et al (2010) Basal ganglia surface morphology and the effects of stimulant medications in youth with attention deficit hyperactivity disorder. *Am J Psychiatry* 167(8):977–986
- Stanfield AC, McIntosh AM, Spencer MD, Philip R, Gaur S, Lawrie SM (2008) Towards a neuroanatomy of autism: a systematic review and meta-analysis of structural magnetic resonance imaging studies. *Eur Psychiatry* 23(4):289–299
- Tan BW, Pooley JA, Speelman CP (2016) A meta-analytic review of the efficacy of physical exercise interventions on cognition in individuals with autism spectrum disorder and ADHD. *J Autism Dev Disord* 46(9):3126–3143
- Taylor MJ, Charman T, Ronald A (2015) Where are the strongest associations between autistic traits and traits of ADHD? evidence from a community-based twin study. *Eur Child Adolesc Psychiatry* 24(9):1129–1138

- van der Meer JM, Oerlemans AM, van Steijn DJ, Lappenschaar MG, de Sonneville LM, Buitelaar JK, Rommelse NN (2012) Are autism spectrum disorder and attention-deficit/hyperactivity disorder different manifestations of one overarching disorder? Cognitive and symptom evidence from a clinical and population-based sample. *J Am Acad Child Adolesc Psychiatry* 51:1160–1172
- Via E, Radua J, Cardoner N, Happé F, Mataix-Cols D (2011) Meta-analysis of gray matter abnormalities in autism spectrum disorder: should Asperger disorder be subsumed under a broader umbrella of autistic spectrum disorder? *Arch Gen Psychiatry* 68(4):409–418
- Vijayakumar N, Whittle S, Dennison M, Yücel M, Simmons J, Allen NB (2014) Development of temperamental effortful control mediates the relationship between maturation of the prefrontal cortex and psychopathology during adolescence: a 4-year longitudinal study. *Dev Cogn Neurosci* 9:30–43
- Visser JC, Rommelse NN, Grevén CU, Buitelaar JK (2016) Autism spectrum disorder and attention-deficit/hyperactivity disorder in early childhood: a review of unique and shared characteristics and developmental antecedents. *Neurosci Biobehav Rev* 65:229–263
- Wallace GL, Shaw P, Lee NR, Clasen LS, Raznahan A, Lenroot RK et al (2012) Distinct cortical correlates of autistic versus antisocial traits in a longitudinal sample of typically developing youth. *J Neurosci* 32(14):4856–4860
- Wallace GL, Eisenberg IW, Robustelli B, Dankner N, Kenworthy L, Giedd JN, Martin A (2015) Longitudinal cortical development during adolescence and young adulthood in autism spectrum disorder: increased cortical thinning but comparable surface area changes. *J Am Acad Child Adolesc Psychiatry* 54(6):464–469
- White T, Gottesman I (2012) Brain connectivity and gyrification as endophenotypes for schizophrenia: weight of the evidence. *Curr Top Med Chem* 12(21):2393–2403
- Whittle S, Simmons JG, Dennison M, Vijayakumar N, Schwartz O, Yap MB et al (2014) Positive parenting predicts the development of adolescent brain structure: a longitudinal study. *Dev Cogn Neurosci* 8:7–17
- Wolfers T, Buitelaar JK, Beckmann CF, Franke B, Marquand AF (2015) From estimating activation locality to predicting disorder: a review of pattern recognition for neuroimaging-based psychiatric diagnostics. *Neurosci Biobehav Rev* 57:328–349
- Zielinski BA, Prigge MB, Nielsen JA, Froehlich AL, Abildskov TJ, Anderson JS et al (2014) Longitudinal changes in cortical thickness in autism and typical development. *Brain* 137:1799–1812