

University of Groningen

Diagnostic accuracy of magnetic resonance imaging techniques for treatment response evaluation in patients with high-grade glioma, a systematic review and meta-analysis

van Dijken, Bart R. J.; van Laar, Peter Jan; Holtman, Gea A; van der Hoorn, Anouk

Published in:
European Radiology

DOI:
[10.1007/s00330-017-4789-9](https://doi.org/10.1007/s00330-017-4789-9)

IMPORTANT NOTE: You are advised to consult the publisher's version (publisher's PDF) if you wish to cite from it. Please check the document version below.

Document Version
Publisher's PDF, also known as Version of record

Publication date:
2017

[Link to publication in University of Groningen/UMCG research database](#)

Citation for published version (APA):

van Dijken, B. R. J., van Laar, P. J., Holtman, G. A., & van der Hoorn, A. (2017). Diagnostic accuracy of magnetic resonance imaging techniques for treatment response evaluation in patients with high-grade glioma, a systematic review and meta-analysis. *European Radiology*, 27(10), 4129-4144.
<https://doi.org/10.1007/s00330-017-4789-9>

Copyright

Other than for strictly personal use, it is not permitted to download or to forward/distribute the text or part of it without the consent of the author(s) and/or copyright holder(s), unless the work is under an open content license (like Creative Commons).

The publication may also be distributed here under the terms of Article 25fa of the Dutch Copyright Act, indicated by the "Taverne" license. More information can be found on the University of Groningen website: <https://www.rug.nl/library/open-access/self-archiving-pure/taverne-amendment>.

Take-down policy

If you believe that this document breaches copyright please contact us providing details, and we will remove access to the work immediately and investigate your claim.

Downloaded from the University of Groningen/UMCG research database (Pure): <http://www.rug.nl/research/portal>. For technical reasons the number of authors shown on this cover page is limited to 10 maximum.

Diagnostic accuracy of magnetic resonance imaging techniques for treatment response evaluation in patients with high-grade glioma, a systematic review and meta-analysis

Bart R. J. van Dijken¹ · Peter Jan van Laar^{1,2} · Gea A. Holtman Anouk van der Hoorn^{1,2}

Received: 5 December 2016 / Revised: 1 February 2017 / Accepted: 23 February 2017
© The Author(s) 2017. This article is published with open access at Springerlink.com

Abstract

Objective Treatment response assessment in high-grade gliomas uses contrast enhanced T1-weighted MRI, but is unreliable. Novel advanced MRI techniques have been studied, but the accuracy is not well known. Therefore, we performed a systematic meta-analysis to assess the diagnostic accuracy of anatomical and advanced MRI for treatment response in high-grade gliomas.

Methods Databases were searched systematically. Study selection and data extraction were done by two authors independently. Meta-analysis was performed using a bivariate random effects model when ≥ 5 studies were included.

Results Anatomical MRI (five studies, 166 patients) showed a pooled sensitivity and specificity of 68% (95%CI 51–81) and 77% (45–93), respectively. Pooled apparent diffusion coefficients (seven studies, 204 patients) demonstrated a sensitivity of 71% (60–80) and specificity of 87% (77–93). DSC-perfusion (18 studies, 708 patients) sensitivity was 87% (82–91) with a specificity of 86% (77–91). DCE-perfusion (five studies, 207 patients) sensitivity was 92% (73–98) and

specificity was 85% (76–92). The sensitivity of spectroscopy (nine studies, 203 patients) was 91% (79–97) and specificity was 95% (65–99).

Conclusion Advanced techniques showed higher diagnostic accuracy than anatomical MRI, the highest for spectroscopy, supporting the use in treatment response assessment in high-grade gliomas.

Key points

- Treatment response assessment in high-grade gliomas with anatomical MRI is unreliable
- Novel advanced MRI techniques have been studied, but diagnostic accuracy is unknown
- Meta-analysis demonstrates that advanced MRI showed higher diagnostic accuracy than anatomical MRI
- Highest diagnostic accuracy for spectroscopy and perfusion MRI
- Supports the incorporation of advanced MRI in high-grade glioma treatment response assessment

Keywords Glioma · Magnetic resonance imaging · Meta-analysis · Magnetic resonance spectroscopy · Treatment response

Electronic supplementary material The online version of this article (doi:10.1007/s00330-017-4789-9) contains supplementary material, which is available to authorized users.

✉ Anouk van der Hoorn
a.van.der.hoorn@umcg.nl

¹ University Medical Center Groningen Department of Radiology, University of Groningen, Hanzeplein 1, P. O. Box 30.001, 9700 RB Groningen, The Netherlands

² University Medical Center Groningen, Center for Medical Imaging-North East Netherlands, University of Groningen, Groningen, The Netherlands

³ University Medical Center Groningen, Department of General Practice, University of Groningen, Groningen, The Netherlands

Abbreviations

| | |
|--------|--|
| ADC | Apparent diffusion coefficient |
| ASL | Arterial spin labelling |
| CCRT | Concomitant chemoradiotherapy |
| CI | Confidence interval |
| DCE | Dynamic contrast enhanced |
| DSC | Dynamic susceptibility contrast |
| HGG | High-grade glioma |
| MRS | Magnetic resonance spectroscopy |
| PRISMA | Preferred reporting items for systematic reviews and meta-analysis |

| | |
|--------|---|
| QUADAS | Quality assessment of diagnostic accuracy studies |
| RANO | Response assessment in neuro-oncology |
| rCBV | Relative cerebral blood volume |
| TMZ | Temozolomide |
| WHO | World Health Organisation |

Introduction

High-grade gliomas (HGG) are the most common primary brain tumours in adults and have low survival rates [1]. Current standard therapy consists of surgical gross total or subtotal resection followed by concomitant chemoradiotherapy (CCRT) and adjuvant chemotherapy with temozolomide (TMZ) [2]. Decisions about continuation or discontinuation of treatment for individual patients with high-grade gliomas depend on adequate imaging. Similarly, identification of new active drugs often depends on assessment of an objective response rate, which is established by changes in the tumour seen on imaging [3].

Traditionally, response assessment in HGG is done on the basis of assessment by contrast (gadolinium) enhanced T1-weighted MRI. However, this technique represents a disruption of the blood-brain barrier and thereby does not measure tumour activity specifically [4]. In many situations, changes in enhancement do not correlate with response. Up to 50% of the patients show pseudo-progression, in which an increase in contrast enhancement does not reflect tumour progression, but treatment induced changes [5].

To overcome limitations of anatomical T1-weighted MRI with gadolinium, more advanced imaging techniques have been employed in patients with HGG [4]. Diffusion-weighted MRI is frequently performed in routine clinical practice to image changes in cytoarchitecture and cellular density [6, 7]. However, even newer imaging methods based on MRI can identify tumour-induced neovascularization (perfusion weighted MRI) and changes in concentrations of metabolites (magnetic resonance spectroscopy) [6–8].

Many small limited studies have shown the potential usefulness of the different advanced techniques for assessment of treatment response in HGG [6–8]. However, a systematic review and meta-analysis demonstrating the diagnostic accuracy of the anatomical and all advanced MRI techniques is lacking.

To this end, we conducted a systematic review and meta-analysis to provide an overview of the diagnostic accuracy of treatment response assessment in HGG patients. We hypothesized that advanced MRI techniques show a higher diagnostic accuracy compared to anatomical MRI techniques in patients treated for HHG.

Methods

This systematic review and meta-analysis was performed according to the Preferred Reporting Items for Systematic Reviews and Meta-Analysis (PRISMA) criteria [9]. Additionally, the AMSTAR guidelines and the Cochrane handbook for review of diagnostic test accuracy were also used [10].

Search strategy

See [electronic supplementary material](#).

Selection criteria

Studies including HGG patients that received first line standard therapy according to the Stupp protocol and underwent anatomical or advanced MRI imaging were included [2]. Studies were included if 2x2 tables could be extracted. The definitive diagnosis, either treatment induced changes or tumour progression, was established by histological follow-up, imaging follow-up, clinical follow-up, or a combination of these.

Reasons for exclusion were other intracranial malignancies, metastases, and brainstem or optic gliomas. Studies among paediatric patients (<18 years) and case reports were also excluded. Studies that were conducted before 2005 were excluded as TMZ was not incorporated in standard therapy before 2005, while TMZ might increase the occurrence of treatment related imaging changes [7, 11]. Finally, studies that used a MRI <1.5 Tesla were excluded as this does not represent current clinical practice.

Study selection, data extraction, and quality assessment

After duplicates were eliminated, studies were screened for eligibility based on title, abstract, and subsequently on full text by two authors independently (BD, AH). Data from the included studies were extracted with the use of a data extraction form. Extracted data contained true positives, false positives, true negatives, false negatives, and general characteristics. General characteristics included total number of patients, study design, mean age, and age range of patients, gender, tumour histology, selection criteria of included patients, reference standard (histology/imaging/clinical follow-up), MRI characteristics and time-point of progression on MRI, and the cut-off value of the index test. If 2x2 tables could not be generated, the authors were requested to provide these data. Study quality was assessed according to the quality assessment of diagnostic accuracy studies (QUADAS-2) [12].

Statistical analysis

Sensitivity and specificity with 95% confidence interval (CI) were calculated for all MRI modalities in RevMan 5.3 (Cochrane collaboration, Copenhagen, Denmark). Analyses of study heterogeneity are not recommended, because it is a univariate measure that does not account for heterogeneity explained by phenomena such as positivity threshold effects [13]. Visual inspection of the generated forest plots was done to assess heterogeneity. We evaluated whether the following factors could explain heterogeneity; study design, mean age of patients, WHO type, cut-off value of the index test, type of follow-up, and time point of progression on MRI (see also Table 1). We performed subgroup analysis (≥ 5 studies) to explore and explain heterogeneity in test characteristics. Moreover, we evaluated whether outliers could be explained by study or patient characteristics, and we performed sensitivity analysis without outliers to evaluate how robust the results are.

Bivariate random effects models are used, because heterogeneity is to be expected in diagnostic test accuracy studies [49]. Pooled estimates of sensitivity, specificity, positive likelihood ratios, and negative likelihood ratios with 95%CI were calculated for each index test consisting of five or more studies, using the MIDAS module for meta-analysis of diagnostic test accuracy studies in STATA/SE 12.1 (College Station, TX, USA).

To provide insight in the potential clinical consequences, we established a hypothetical cohort of 100 HGG patients suggestive of progression for each MRI technique. We calculated 2x2 tables by using the mean tumour prevalence of the reference standard, pooled sensitivities and specificities of each MRI modality, and we present the number of misclassifications, false positives and false negatives. The hypothetical tumour prevalence was based on the mean tumour prevalence of the cohort studies included in this meta-analysis.

Results

A total of 1371 unduplicated studies were identified through our electronic database search (Fig. 1). After selection based on title and abstract, the remaining studies underwent full-text eligibility assessment. Full text assessment resulted in the identification of 45 relevant studies [14–48, 50–59]. We requested data to generate 2x2 tables from ten studies, but none of the authors could provide the requested data, resulting in no unpublished data in this meta-analysis. Thus, final inclusion consisted of a total of 35 studies in this systematic review of which four (11%) were abstracts only [25, 26, 37, 38]. The study characteristics of the included and excluded studies are shown in Table 1 and Table 2, respectively.

The included studies consisted of 1174 patients with a mean age of 51.6 years of whom 61.3% were male

(Table 3). The initial lesion was proven to be WHO type III in 11% ($N=124$) and WHO type IV in 81% ($N=951$). The remaining 8% ($N=99$) was unspecified HGG. Mean tumour prevalence of the 34 cohort studies was 60% (range 31–85%). One case-control study was not taken into account for the calculation of the tumour prevalence [42]. Histological follow-up was used in 43% of patients ($N=502$), imaging follow-up in 35% of patients ($N=406$), clinical follow-up in <1% of patients ($N=3$), and a combination of follow-up methods was used in 22% of patients ($N=263$).

Several of the included studies analysed multiple MRI modalities; therefore, a total of five anatomical MRI studies ($N=166$) [23, 29, 39, 44, 47], seven apparent diffusion coefficient (ADC) studies ($N=204$) [14, 15, 24, 25, 30, 33, 41], 18 dynamic susceptibility contrast (DSC) studies ($N=708$) [15–17, 19, 20, 22–28, 30, 31, 37, 38, 40, 45], five studies on dynamic contrast enhanced (DCE) ($N=207$) [18, 21, 32, 40, 42], two arterial spin labelling (ASL) studies ($N=102$) [20, 40], and nine magnetic resonance spectroscopy (MRS) studies ($N=203$) were included [22, 24, 34–36, 40, 43, 46, 48].

Methodological quality of included studies

See [electronic supplementary material](#) and Fig. 2.

Main findings

The forest plots and pooled results are demonstrated in Fig. 3 and Table 4, respectively. The anatomical MRI forest plot (five studies, 166 patients) shows a high variation in both sensitivity and specificity, with wide confidence intervals for three studies [23, 29, 44]. The wide confidence intervals of two references could be explained by the small sample size [23, 29]. The moderate methodological quality might explain the wider confidence intervals in the other study [44]. Anatomical MRI showed a pooled sensitivity and specificity of 68% (95%CI 51–81) and 77% (95%CI 45–93), respectively.

Sensitivity and specificity were both homogeneous in the forest plot of the ADC (seven studies, 204 patients); however, the confidence intervals are rather wide for the specificity. For ADC pooled sensitivity and specificity were 71% (95%CI 60–80), and 87% (95%CI 77–93), respectively. One abstract was included in this group [25], but sensitivity analysis excluding this study showed comparable sensitivity (75%, 95%CI 65–83) and specificity (85%, 95%CI 72–93) [15].

The sensitivity of the DSC (18 studies, 708 patients) is homogeneous with small confidence intervals. The specificity showed slightly more variability with wider confidence intervals. DSC showed a sensitivity of 87% (95%CI 82–91) and specificity of 86% (95%CI 77–91). This group included four abstracts [25, 26, 37, 38]. Sensitivity analysis excluding these

Table 1 Characteristics of the included studies

| Reference | N | Study type | Age (years) mean \pm SD (range) | % male | Histology | Selection | Reference standard | Field strength; MRI technique, orientation, slice thickness/ gap in mm (TR/TE/TI in ms); b values | Time point MRI | Diagnostic accuracy (cut-off if provided in the paper) | TP | FP | TN | FN |
|------------------------|----|------------|-----------------------------------|--------|--------------------------|--|--|--|---|--|----|----|----|----|
| Al Sayyari et al. [14] | 16 | Pros | 54 (30-92) | 50 | WHO III: 6 WHO IV: 10 | HGG with new enhan-cement after treatment | Histology (N=4), radioclinical (N=12) | 1.5/3 T, T1 tra 5/- (500-600/7.4-11); T1C tra 5/- (500-600/7.4-11); SWI 3D (49-27/20-40); DWI tra (3900-4500/84-91) b 0 1000. | 5.6 and 8.1 mo (1-26) after end treatment | ADC (ROI based on SWI) ADC (ROI based on T1C) | 9 | 0 | 5 | 2 |
| Alexiou et al. [15] | 30 | Pros | 62 \pm 11.1 | 70 | WHO III: 3 WHO IV: 27 | HGG with suspected recurrence on cMRI. | Histology (N=2), radioclinical (N=28) | 1.5 T, T1 3D 1/0 (25/4.6); T1C tra, sag, cor 1/0 (25/4.6); T2 tra 6/0.6 (3000/90); FLAIR tra 6/0.6 (6300/120/2150); DWI tra 3/0 (9807/131) b 0, 700; DSC tra 7/0 (702/30). | 1 mo after end RT with follow-up every 3 mo | rCBV (2.2) ADC (1.27) FA (0.47) | 24 | 0 | 6 | 0 |
| Back et al. [16] | 79 | Retro | 51 (19-83) | 58 | WHO IV: 79 | GBM with new or enlarged enhan-cement after treatment | Histology (N=22), radioclinical (N=57) | 3 T, T1 tra 5/- (475/10); T1C tra, cor, sag 5/- (450-495/10); T2 tra 5/- (3000/80); DWI tra 5/- (3804/48), b-; DSC tra 5/- (1407/40). | <4 w after end CCRT 4-8 w after first follow-up | Histogram: max (3.1) mode (1.6) range (2.5) % Δ skew (1.17) % Δ kurtosis (5.14) Histogram pattern (3) | 39 | 10 | 27 | 3 |
| Barajas et al. [17] | 57 | Retro | 54 \pm 10.2 | 58 | WHO IV: 57 | GBM after treatment | Histology (N=55), imaging (N=2) | 1.5 T, T1 sag -/- (600/17); T1C sag -/- (1000/54); T1C 3D -/- (34/8); T2 3D -/- (3000/102); FLAIR tra -/- (1000/148/2200); DSC 5/- (1250/54) | 1.7-50.2 mo after end RT | PH (1.38) rCBV (1.75) PSR (87.3%) | 41 | 4 | 16 | 5 |
| Bisdas et al. [18] | 18 | Pros | - | 56 | WHO III+IV: 56 | HGG with suspected recurrence after treatment | Histology (N=5), imaging (N=13) | 3 T, T1 -/- (279/2.5); T1C 3D -/- (279/2.5); T1C 3D (1300/2.6); DCE 4/- (3.4/1.4). | 7.8-13 mo after end CCRT, follow-up with 2-mo intervals | K ^{trans} (0.19) AUC (15.35) | 12 | 1 | 5 | 0 |
| Cha et al. [19] | 35 | Retro | 49 (24-70) | 51 | WHO IV: 35 | GBM with new or enlarged enhan-cement <180 d after treatment | Histology (N=3), imaging (N=32) | 3 T, T1C tra 5/- (500/10); DWI tra 5/- (3000/75) b 0, 1000; DSC tra 5/- (1720/35). | 124 \pm 34.7 d (79-204) after surgery | Size enhan-cement rCBV (1.80) CBV mode (1.60) | 8 | 4 | 20 | 3 |
| Choi et al. [20] | 62 | Retro | 49 (22-79) | 60 | WHO IV: 62 | GBM with new enhan-cement <4 w after treatment | Histology (N=43), imaging (N=19) | - T, T1 tra 5/- (475/10); T1C tra, cor, sag 5/- (450-495/10); T2 tra 5/- (3000/80); DWI tra 5/- (3804/46); DSC tra | MRI follow-up intervals of 2-3 mo | ASL AUC (0.774) DSC | 27 | 10 | 18 | 7 |
| | | | | | | | | | | | 28 | 9 | 19 | 6 |

Table 1 (continued)

| Reference | N | Study type | Age (years) mean \pm SD (range) | % male | Histology | Selection | Reference standard | Field strength; MRI technique, orientation, slice thickness/ gap in mm (TR/TE/TI in ms); b values | Time point MRI | Diagnostic accuracy (cut-off if provided in the paper) | TP | FP | TN | FN |
|---|----|------------|-----------------------------------|--------|---------------------------|---|--|--|--|---|----|----|----|----|
| Chung et al. [21] | 57 | Retro | 51 (25-69) | 53 | WHO IV: 57 | GBM after treatment. | Histology (N = 57) | -/(1407/40); ASL tra 6/- (3000/13). ASL: 3 T. DCE 4/0 (6.4/3.1) | 40 mo after end CCRT | mAUCR (0.23) 90th-AUCR (0.32) | 30 | 3 | 22 | 2 |
| D'Souza et al. [22] | 27 | Pros | 43 (18-61) | 74 | WHO III: 16 WHO IV: 11 | HGG after therapy | Histology (N = 20), radioclinical (N = 7) | 3 T. T1C tra +/- (2000/12); T2 tra +/- (5600/100 ms); FLAIR tra. cor +/- (9000/81/2500); DSC 4/- (1600/30); MRS single voxel 8-12 x 8-12 x8-12 (2000/30), Cho, Cr; NAA; MRS multi voxel 10 x 10 x 15 (1700/30), Cho, Cr NAA. | 10 mo (7-19) after treatment | rCBV Cho/Cr (2.00) | 14 | 0 | 10 | 3 |
| Dandois et al. [23] | 7 | Retro | 51 (25-74) | 57* | WHO III: 1 WHO IV: 6 | HGG after treatment | Histology (N = 2), imaging (N = 4), clinical (N = 1) | 1.5 T. T1C tra 5/1 (30/3); T1C 3D 1.2/0 (30/3); T2 tra 5/1 (4390/90); FLAIR tra 5/1 (10000/120/2100); DWI tra 5/1 (3312/93), b 0, 1000; DSC tra 5/1 mm (1500/35 ms).CE-T1: 3 T. T1 sag 5/1 (225/2.5); T1C 3D 1.4/0 (225/3.2); T2 tra 5/1 (5000/85); FLAIR tra 5/1 (11000/140/2250); DWI tra 5/1 mm (11000/66.6), b 0 1000; DSC 5/1 mm (1700/48 ms); MRS multivoxel 7.5 x 7.5 x 10 (1500/144); 1.5 T. DWI; PWI; MRS multivoxel Cho, NAA, Cho/Cr, NAA/Cr; - T. PWI | 8 w after end CCRT and with 3-mo intervals during 1st year and 3-6-mo intervals thereafter | TIC FLAIR rCBV (182%) ADC rCBV Cho NAA Cr Cho/Cr Cho/NAA | 2 | 0 | 2 | 2 |
| Di Constanzo et al. [24] | 29 | Pros | 63 (38-74) | 62 | WHO IV: 29 | GBM with new enhan-cement after treatment | Imaging (N = 29) | 3 T. T1 sag 5/1 (225/2.5); T1C 3D 1.4/0 (225/3.2); T2 tra 5/1 (5000/85); FLAIR tra 5/1 (11000/140/2250); DWI tra 5/1 mm (11000/66.6), b 0 1000; DSC 5/1 mm (1700/48 ms); MRS multivoxel 7.5 x 7.5 x 10 (1500/144); 1.5 T. DWI; PWI; MRS multivoxel Cho, NAA, Cho/Cr, NAA/Cr; - T. PWI | 8 w after end CCRT and with 3-mo intervals during 1st year and 3-6-mo intervals thereafter | ADC rCBV Cho NAA Cr Cho/Cr Cho/NAA | 17 | 1 | 7 | 4 |
| Goenka et al. [25] (abstract) | 32 | Pros | - | - | WHO III + IV: 32 | HGG after treatment | Histology and/or radioclinical | 1.5 T. DWI; PWI; MRS multivoxel Cho, NAA, Cho/Cr, NAA/Cr; - T. PWI | - | rCBV (2.30) DWI | 15 | 6 | 15 | 0 |
| Heidemans-Hazelaar et al. [26] (abstract) | 32 | Retro | - | - | WHO IV: 32 | GBM with new lesion on cMRI after treatment | Histology or imaging | - | - | rCBV (2.12) | 25 | 1 | 5 | 3 |
| Hu et al. [27] | 13 | Pros | 48 (31-62) | 85 | WHO III: 4 WHO IV: 9 | HGG with new enhan-cement after treatment | Histology (N = 13) | 3 T. T1C fs 3D 2/0 (6.8/2.8/300); DSC 5/0 mm (2000/20). | - | rCBV (0.71) | 22 | 2 | 16 | 0 |

Table 1 (continued)

| Reference | N | Study type | Age (years) mean \pm SD (range) | % male | Histology | Selection | Reference standard | Field strength; MRI technique, orientation, slice thickness/ gap in mm (TR/TE/TI in ms); b values | Time point MRI | Diagnostic accuracy (cut-off if provided in the paper) | TP | FP | TN | FN |
|----------------------|----|------------|-----------------------------------|--------|--------------------------|---|--|--|---|--|----|----|----|----|
| Hu et al. [28] | 11 | Pros | 47 (35-72) | 91 | WHO III: 3 WHO IV: 8 | undergoing re-resection HGG with suspected recurrence after treatment undergoing re-resection | Histology (N = 11) | 3 T. T1C fs 3D 2/0 (6.8/2.8/300); DSC 5/0 mm (2000/20). | - | rCBV without BLS/PLD (0.92-0.96) rCBV with BLS/PLD (1.02-1.03) cMRI | 13 | 0 | 15 | 8 |
| Jora et al. [29] | 7 | Pros | 43 \pm 14.9* (35-72) | 61* | WHO III + IV: 7 | PHGG with suspected residual or recurrence after treatment | Histology (N = 7) | 1.5 T. T1 tra, sag 3-5/- (400-550/14); T1C tra, cor, sag 3/- (400/15); T2 3/- (400/126-130). | - | cMRI | 3 | 1 | 2 | 1 |
| Kim et al. [30] | 51 | Retro | 52 (35-72) | 49 | WHO IV: 51 | GBM with new or enlarged enhance-ment after treatment undergoing re-resection | Histology (N = 51) | 3 T. DWI - $-/-$ b 0, 10, 20, 40, 60, 80, 100, 120, 140, 160, 180, 200, 300, 500, 700 and 900; DSC - $-/(1407/40)$. | 12.5 d before re-resection; 44 w post CCRT | 90(0.056) D10 (0.970) nCBV ₉₀ (2.892) ADC ₁₀ (0.995) rCBV (1.49) | 27 | 1 | 19 | 4 |
| Kong et al. [31] | 90 | Pros | 50 (25-74) | 83 | WHO IV: 90 | GBM with new or enlarged enhance-ment after treatment | Histology (N = 4), - 5/1.5 (3000/80); imaging (N = 86) | 3 T. T1 - 5/1.5 (500/10); T2 - 5/1.5 (3000/80); FLAIR - 5/1.5 (11000/125/-); DSC - 5/2 (1500/35). | 4 w after end treatment and with 2-mo intervals | rCBV (1.49) | 27 | 6 | 51 | 6 |
| Larsen et al. [32] | 13 | Pros | 58 (38-75) | 85 | WHO III: 4 WHO IV: 9 | HGG with unclear cMRI after treatment | Histology (N = 9), imaging (N = 2), clinical (N = 2) | 3 T. DCE - 8/1.5 (3.9/1.9). | 16 \pm 13 mo (3-48) after end RT | DCE | 11 | 0 | 2 | 0 |
| Lee et al. [33] | 22 | Retro | 49 (18-69) | 64 | WHO III: 3 WHO IV: 19 | GBM with new enhance-ment after treatment | Imaging (N = 22) | - T. T1 - 5/1 (558-650/8-20); T2 - 5/1 (4500-5160/91-106.3); FLAIR 5/1 (9000-9900/97-162.9/-); DWI tra 3/1 (6900-10000/55-70) b 0, 1000. | 24 d; (11-60) after end CCRT | ADC (1200x10 ⁻⁶) | 8 | 2 | 10 | 2 |
| Nakajima et al. [34] | 12 | Retro | 50 (23-67) | 33 | WHO III: 5 WHO IV: 7 | HGG with new lesion on cMRI after treatment | Histology (N = 11), radioclinical (N = 1) | 1.5 T. MRS single voxel 12-20 x 12-20 x 16-20 (2000/272). | 24.2 mo (4-80) after end RT | Cho/Cre (2.50) Lac/Cho (1.05) | 5 | 1 | 6 | 0 |
| Palumbo et al. [35] | 24 | Pros | 53 \pm 13.7 (25-76) | 73* | WHO III: 8 WHO IV: 16 | HGG with unclear cMRI after treatment | Histology (N = 24) | 1.5 T. T1 sag 5/0.5 (540/18); T2 cor 5/0.5 (4000/100 ms); FLAIR tra 5/0.5 (8000/120/2000); 1MRS single voxel 4-6 cc (144/2500). | 6-12 mo after surgery | MRS | 16 | 0 | 7 | 1 |
| Peca et al. [36] | 15 | Pros | 53 (28-72) | 45 | WHO IV: 15 | GBM after treatment | Histology (N = 10), imaging (N = 5) | - T. MRS | 4 w after end RT | MRS | 11 | 3 | 1 | 0 |

Table 1 (continued)

| Reference | N | Study type | Age (years) mean \pm SD (range) | % male | Histology | Selection | Reference standard | Field strength; MRI technique, orientation, slice thickness/ gap in mm (TR/TE/TI in ms); b values | Time point MRI | Diagnostic accuracy (cut-off if provided in the paper) | TP | FP | TN | FN |
|---------------------------------|----|------------|-----------------------------------|--------|---------------------------|---|--|--|--|--|----|----|----|----|
| Pica et al. [37] (abstract) | 26 | Pros | - | - | WHO III: 10 WHO IV: 16 | HGG with clinical symptoms after treatment | Histology (N = 8), imaging (N = 18) | - T: DSC | - | rCBV (3.70) | 10 | 6 | 10 | 1 |
| Pugliese et al. [38] (abstract) | 24 | Retro | - | - | WHO IV: 24 | GBM after treatment | Histology or imaging | - T: DSC | <4 mo after surgery | rCBV (2.30) | 8 | 3 | 9 | 3 |
| Reddy et al. [39] | 51 | Retro | 47 (22-71) | 65 | WHO III: 16 WHO IV: 35 | GBM after treatment undergoing re-resection | Histology (N = 51) | - T: T1 tra, cor and/or sag - /- (-/-); T2 and/or sag - /- (-/-); T2 and/or FLAIR - /- (-/-); 1.5 T: DSC - 5/- (1610/30); DCE 3D 5/- (4/1.16); ASL - 5/- (2600/16); MRS multivoxel 10 x 10 x 15 (1570/135). | 2-11 d before re-resection; 7.3 mo after initial surgery | cMRI | 17 | 1 | 17 | 3 |
| Seeger et al. [40] | 40 | Retro | 54 \pm 13.6 | 60 | WHO III + IV: 40 | HGG with new enhan-cement after treatment | Imaging (N = 40) | | | ASL rCBF (2.18) DCE K ^{trans} K(0.058) DSC rCBF r(2.24) DSC rCBV (2.15) Cho/Cr (1.07) | 12 | 3 | 14 | 11 |
| | | | | | | | | | | | 14 | 3 | 14 | 9 |
| | | | | | | | | | | | 18 | 3 | 14 | 5 |
| | | | | | | | | | | | 19 | 4 | 13 | 4 |
| | | | | | | | | | | | 16 | 4 | 13 | 7 |
| | | | | | | | | | | | | | | |
| Song et al. [41] | 20 | Retro | 51 \pm 13.5 (24-68) | 50 | WHO IV: 20 | GBM with enhan-cement after treatment | Imaging (N = 20) | - T: T1 tra 5/1 (558-650/8-20); T2 tra 5/1 (4500-5160/91-106.3); FLAIR tra 5/1 (9000-9900/97-162.9); DWI tra 3/1 (6900-10000/55-70) b 0, 1000; DSC tra 5/1 (1500/30-40) | 22 d (11-34) after end CCRT | ADC ROC curve Observer 1 Observer 2 | 9 | 1 | 9 | 1 |
| | | | | | | | | | | | 8 | 2 | 8 | 2 |
| | | | | | | | | | | | | | | |
| Suh et al. [42] | 79 | Retro | 51 (25-69) | 46 | WHO IV: 79 | GBM with new or enlarged enhan-cement after treatment | Histology (N = 24), imaging with clinical progression (N = 55) | 3 T: DCE 3D 4/0 (6.4/3.1), (1500/30-40) | <4-5 w after end CCRT | mAUCR (0.31) AUCR ₅₀ (0.19) | 38 | 6 | 31 | 4 |
| | | | | | | | | | | | 37 | 6 | 31 | 5 |
| | | | | | | | | | | | | | | |
| Sundgren et al. [43] | 13 | Retro | 46 (31-64) | 54 | WHO III: 9 WHO IV: 4 | HGG with new enhan-cement after treatment | Histology (N = 5), imaging (N = 8) | 1.5 T: T1 tra, sag 6/1.5 (470/min.); T1C tra, sag 6/1.5 (470/min.); T2 f: 6/1.5 mm (3000-5000/98); FLAIR tra 6/1.5 (10000/95/2200); DWI tra, cor, sag 6/0 (10000/min) b 0, 1000; DTI 4/0 (9300/min ms) | 3-6 mo intervals; 28 mo after initial surgery | MRS (1.60-1.80) | 7 | 0 | 6 | 0 |

Table 1 (continued)

| Reference | N | Study type | Age (years) mean \pm SD (range) | % male | Histology | Selection | Reference standard | Field strength; MRI technique, orientation, slice thickness/ gap in mm (TR/TE/TI in ms); b values | Time point MRI | Diagnostic accuracy (cut-off if provided in the paper) | TP | FP | TN | FN |
|-------------------|----|------------|-----------------------------------|--------|---|--|---------------------------------------|---|--|--|----|----|----|----|
| Tie et al. [44] | 19 | Pros | 51 (25-78) | 63 | WHO III: 12 WHO IV: 7 | HGG with clinical or imaging suspicion of recurrence after treatment | Histology (N=9), radiochemical (N=10) | b 0, 1000; MRS. 1.5 T. T1 tra +/- (-/-); T2 tra +/- (-/-); FLAIR tra +/- (-/-). | - | cMRI | 11 | 1 | 3 | 6 |
| Tsien et al. [45] | 27 | Pros | 52 \pm 3.1 (23-74) | - | WHO III: 4 WHO IV: 23 | HGG after STR with min. 4 mL of residual tumour | Imaging (N=27) | 1.5-3 T. DSC - 4-6/0 (1500-2000/50-60). | Prior; 1 w after, 3 w after RT | rCBV | 8 | 6 | 6 | 7 |
| Yaman et al. [46] | 17 | Retro | 45 (23-74) | 65 | WHO III: 2 WHO IV: 15 | HGG with clinical or imaging suspicion of recurrence after treatment | Histology (N=3), imaging (N=14) | 1.5 T. MRS multivoxel (-/35-135). | 1 mo after CCRT + every 3 cycles of TMZ; 75% >6 mo post CCRT | MRS | 13 | 0 | 4 | 0 |
| Young et al. [47] | 93 | Retro | 59 (9-84) | 62 | WHO IV: 93 | GBM with new or enhanced after treatment | Histology (N=28), imaging (N=65) | 1.5-3 T. T1C tra, cor, sag 5/0 (500/10); T2 tra 5/0 (4000-9000/100-125); FLAIR tra 5/0 (9000-10000/125-160/2-200-2250). | 4 weeks after end RT and with 1-2 mo intervals | cMRI | 32 | 18 | 12 | 31 |
| Zeng et al. [48] | 26 | Retro | 40 \pm 9.8 (23-65) | 64 | WHO III: 18 WHO IV: 6 WHO III/IV: 4 | HGG with new enhanced after treatment | Histology (N=21), radiochemical (N=5) | - T. T1 tra 6/- (-/-); T1C tra, cor, sag 6/- (-/-); T2 tra 6/- (-/-); FLAIR tra 6/- (-/-); MRS 3D 8 x 8 x 20-60 (1000/144). | 6 w after RT end for MRI and 3-4 mo intervals | Cho/Cr (1.71) Cho/NAA (1.71) | 16 | 0 | 9 | 1 |
| | | | | | | | | | | | 15 | 0 | 9 | 2 |

The characteristics of the 35 included studies are shown. Abbreviations: ADC = apparent diffusion coefficient; cor = coronal; ASL = arterial spin labelling; AUC = area under the curve; BLS/PLD = baseline subtraction/preload dosing; cat = category; CBV = cerebral blood volume; CCRT = concomitant chemoradiotherapy; cho = choline; cor = coronal; cMRI = conventional MRI; cre = creatine; d = days; DCE = dynamic contrast enhanced; DSC = dynamic susceptibility contrast; DWI = diffusion weighted imaging; DTI = diffusion tensor imaging; FA = Fractional anisotropy; FLAIR = fluid attenuation inversion recovery; FN = false negative; FP = false positive; fs = fat suppressed; GBM = glioblastoma multiforme; h = hours; HGG = high-grade glioma; K^{trans} = transfer constant between intra- and extracellular, extravascular space; NAA = N-acetyl-acetate; lac = lactate; mAUCR = mean area under the curve ratio; max = maximum; min = minimum; mm = millimetre; mo = months; MRS = magnetic resonance spectroscopy; ms = milliseconds; N = number; nCBV = normalised cerebral blood volume; PSR = percentage of signal intensity recovery; pros = prospective; PWI = perfusion weighted imaging; retro retrospective; rCBV = relative cerebral blood volume; ROC = Receiver operating characteristic; rPH = relative peak height; RT = radiotherapy; sag = sagittal; skew = skewness; STR = subtotal resection; SWI = susceptibility weighted imaging; T = Tesla; T1C = T1 post contrast; TE = echo time; TI = inversion time; TN = true negative; TP = true positive; TR = repetition time; tra = transversal; WHO = World Health Organisation; TMZ = temozolomide; w = weeks. * = in complete study cohort

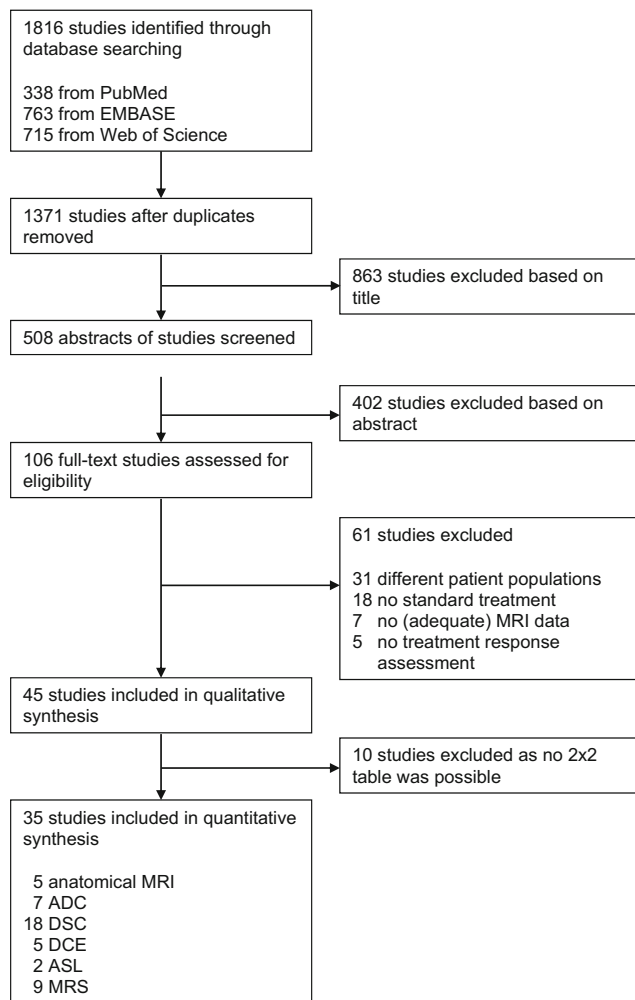

Fig. 1 Flow chart of included studies. Flow chart of included studies. Abbreviations: ADC = apparent diffusion coefficient; ASL = arterial spin labelling; DCE = dynamic contrast enhanced; DSC = dynamic susceptibility contrast; MRI = magnetic resonance imaging; MRS = magnetic resonance spectroscopy

studies showed minor increase in of the sensitivity with 87% (95%CI 81–92) and specificity of 89% (95%CI 80–95).

The confidence interval of the specificity of one study for the DCE (five studies, 207 patients) was also wide without clear reason [32], but the other studies showed small confidence intervals in both the sensitivity and specificity. For DCE the pooled sensitivity was slightly higher compared to the DSC with a sensitivity and specificity of 92% (95%CI 73–98) and 85% (95%CI 76–92), respectively.

For ASL, too few studies (two studies, 102 patients) were included in the meta-analysis for pooled accuracy estimate calculation. ASL showed a sensitivity range of 52–79% and a specificity range of 64–82%.

The forest plot of the MRS (nine studies, 203 patients) was overall homogeneous and showed small confidence intervals, with one exception in the specificity, possibly due to a moderate methodological quality as blinding was not assured both

for the interpretation of the MRI as well as the reference standard [36]. MRS showed the highest pooled sensitivity and specificity with 91% (95%CI 79–97) and 95% (95%CI 65–99), respectively. Sensitivity analysis with the exclusion of one study [36] showed that it has only minor influences on the results altering the group sensitivity and specificity to 92% (95%CI 78–97) and 96 (95%CI 74–100).

Study design, mean age of patients, WHO type, cut-off value of the index test, type of follow-up, and time point of progression on MRI (see also Table 1) were evaluated as co-variables and showed to be unable to explain differences in sensitivity and specificity of the studies.

To provide insight in the clinical implication of the investigated MRI techniques we also calculated the missed number of patients with true progression and total number of misclassifications in a hypothetical cohort of 100 HGG patients. We used the found tumour prevalence (60%) in this current analysis and the pooled sensitivity and specificity of each MRI technique. With anatomical MRI 19 recurrent tumours would be missed. For ADC and DSC this would be 17 and eight missed tumours, respectively. Both DCE and MRS would result in the least missed cases of progression ($N = 5$). Anatomical MRI would show a total of 28 misclassified patients. This would be 22, 14, and 11 for ADC, DSC, and DCE, respectively. MRS would induce the lowest number of misclassifications, with a total of seven out of the 100 patients being misclassified.

Discussion

This meta-analysis including 35 studies, is the first pooling the results of all diagnostic MRI techniques in HGG patients following treatment. We demonstrated that all advanced MRI techniques showed a higher diagnostic accuracy than anatomical MRI in the differentiation between treatment induced changes and true progression. Among the advanced MRI techniques, MRS showed the highest diagnostic accuracy followed by perfusion MRI.

Diffusion derived ADC values showed the lowest accuracy of all advanced MRI techniques; however, it is currently most commonly available. We showed that the employment of novel advanced MRI techniques had higher diagnostic accuracy in the differentiation between true progression and treatment induced changes. Therefore, we suggest the incorporation of other advanced MRI in treatment assessment in HGG on top of DWI. This is supported by several studies that showed that diagnostic accuracy could significantly be enhanced by a combination of two or more advanced MRI techniques [60, 61]. Most important, adding MRS to perfusion weighted techniques could increase the diagnostic accuracy up to 90% in one study [40].

Table 2 Characteristics of the excluded studies

| Reference | N | Study type | Age (years) mean \pm SD (range) | % male | Histology | Selection | Reference standard | Field strength; MRI techniques, orientation, slice thickness/ gap in mm (TR/TE/T1 in ms); b values | Time point MRI | Diagnostic accuracy (cut-off) | TP | FP | TN | FN |
|-----------------------------|----|------------|-----------------------------------|--------|---------------------------|--|--|---|---|---|----|----|----|----|
| Abel et al. [50] (abstract) | 14 | Retro | - | - | WHO IV: 14 | GBM with new or enhanced after treatment | Imaging (N = 14) | - T: FLAIR | 6-8 mo | Change in FLAIR volume | | | | |
| Agerwal et al. [51] | 46 | Retro | 57* (17-70) | 18* | WHO III: 6 WHO IV: 40 | HGG with new or enhanced after treatment | Imaging (N = 46) | 3 T: T1 tra 5/0 (3000/min); T2 tra 5/0 (3000/102); FLAIR tra 5/0 (10·000/120/2250); DTI 5/0 (8000-10000/84.3) b 0, 1000. | - | - | | | | |
| Amin et al. [52] | 19 | Pros | 55* (17-70) | 54* | WHO III: 12 WHO IV: 7 | HGG routine follow-up or with unclear cMRI or CT | Imaging (N = 19) | 1.5 T: T1 tra, cor, sag 10-20/- (-/-); T1C tra, cor, sag 10-20/- (-/-); T2 f: tra 10-20/- (-/-); FLAIR tra 10-20/- (-/-); MRS single voxel 4-8 cm ³ (1500/30). | 4-6 w after end of therapy | Cho/Cr Cho/NAA | | | | |
| Fink et al. [53] | 38 | Retro | 48 (28-70) | 53 | WHO III: 10 WHO IV: 12 | HGG with suspected recurrence after treatment | Histology (N = 14), radioclinical (N = 26) | 3 T: T1 tra 5/0 (400/10); T1C tra 5/0 (400/10); T2 tra 5/0 (3000/90); FLAIR tra (11,000/125/2800); DWI - 4/1 (5210/53), b 0, 1000; DSC tra 3/(16/24); MRS multivoxel 10 x 10 x 12 (2000/144-288). | MRI after CCRT | CBV (2.08) ADC (1.28) Cho/Cr peak area (1.54) Cho/NAA peak height (1.05) | | | | |
| Galldikis et al. [54] | 25 | Pros | 54 (36-73) | 60 | WHO IV: 25 | GBM patients undergoing surgery + CCRT | Imaging (N = 25) | 1.5 T: T1 - 1/- (-/-); T2 - 1/- (-/-); FLAIR - 1/- (-/-). | 11-20 d after surgery, 7-10 d after end CCRT and 6-8 w after end CCRT | - | | | | |
| Prat et al. [55] | 20 | Retro | - | 58* | WHO III: 9 WHO IV: 11 | HGG with new enhanced after treatment | Histology or multi-disciplinary consensus with imaging | - T: PWI - -/- (-/-); MRS - -/- (-/-). | After end CCRT | NAA/Cho (0.70) | | | | |
| Shin et al. [56] | 27 | Retro | 55* (27-72) | 55* | WHO III: 7 WHO IV: 20 | HGG with increased enhanced after treatment | Histology (N = 24), radioclinical (N = 7) | 3 T: T1 - 5/- (250/3.5); T2 - 5/- (5500/93); FLAIR - 5/- (9000/95/2500); DCE - 4/- (4.3-5.1/1.5-1.8); DSC - 1.5/- (1880/30). | - | rCBV (2.33) rK ^{trans} (2.1) AUC (2.29) | | | | |
| Xu et al. [57] | 31 | Pros | 45 (21-65) | 54 | WHO III: 14 WHO IV: 17 | HGG with new enhanced after treatment | Histology (N = 23), imaging (N = 12) | 3 T: T1 tra 5/1 (400/15); T2 tra 5/1 (3500/105); FLAIR tra 5/1 (10000/175/2200); DTI | <72 h before re-resection or biopsy | ADC ratio (1.65) FA ratio (0.36) | | | | |

Table 2 (continued)

| Reference | N | Study type | Age (years) mean \pm SD (range) | % male | Histology | Selection | Reference standard | Field strength; MRI techniques, orientation, slice thickness/ gap in mm (TR/TE/T1 in ms); b values | Time point MRI | Diagnostic accuracy (cut- off) | TP | FP | TN | FN |
|---------------------|----|------------|---|-----------|---------------------------|--|---|--|---|--------------------------------------|----|----|----|----|
| Xu et al. [58] | 31 | Pros | 45 (21-65) | 54 | WHO III: 14 WHO IV: 17 | HGG with new enhancement after treatment | Histology (N = 23), imaging (N = 12) | tra 5/1 (5000/97), b 0, 1000. 3 T, T1 tra 5/1 (400/15); T2 - tra 5/1 (3500/105); FLAIR tra 5/1 (10000/175/2200); DSC tra 5/1 (1400/32). | - | rCBVmax (2.15) | | | | |
| Zeng et al. [59] | 55 | Pros | 44 (23-67) | 55 | WHO III: 36 WHO IV: 19 | HGG with new enhancement after treatment | Histology (N = 39), imaging (N = 16) | 3 T, T1 tra 6/- (500/8 ms); T1C tra, cor, sag 6/- (-/-); T2 tra 6/- (4500/102); FLAIR tra 6/- (9000/120/2250); DWI tra, cor, sag 6/- (5000/64 · 9), b 0, 1000; MRS multivoxel 10 x 10 x 10 (1500/144). | <6 w after end RT and with 2 mo intervals | Cho/Cr Cho/NAA ADC ratio | | | | |

The characteristics of the ten excluded studies are shown. For abbreviations see Table 1

Table 3 General characteristics of included patients

| | |
|---------------------------------|------|
| Patients (N) | 1174 |
| Mean age (years) | 51.6 |
| % Male | 61.3 |
| Histology | |
| - WHO III | 124 |
| - WHO IV | 951 |
| - WHO III or IV (not specified) | 99 |
| Follow-up | |
| - Histology | 502 |
| - Imaging | 406 |
| - Clinical | 3 |
| - Combination | 263 |

General characteristics are shown for the total of all included patients. See Table 1 for abbreviations.

With a pooled sensitivity and specificity of 91% and 95%, respectively, we found MRS to be the most promising advanced MRI technique for the treatment response assessment in HGG. MRS, however, has several limitations. First, the voxel sizes are relatively large possibly leading to partial volume effects between recurrent tumour and treatment induced changes [4]. Detection of smaller lesions on MRS is, therefore, challenging. Secondly, due to low metabolite concentrations, a considerable number of acquisitions are required, resulting in long scan times [7]. Finally, MRS is technically challenging because of the need to exclude signal contamination from tissues adjacent to the tumour, such as lipids (from the scalp) and water (from the ventricles). Surgical clips also disrupt the local field homogeneity and may affect the quality of the data. These limitations challenge the incorporation of MRS in daily practice; however, a multivoxel technique should be feasible to perform in most clinics.

Various metabolic ratios were used in the MRS studies. In this meta-analysis we were unable to differentiate between the various metabolite ratios in MRS, because of the variability of the included ratios. Moreover, three of the included studies did not specify the investigated metabolite ratio [35, 43, 46]. However, five out of the nine included studies identified choline/creatine ratio as the best predictor in the differentiation between true progression and treatment induced changes [22, 24, 40, 43, 48]. One study reported similar results for choline/creatine and lactate/choline ratios, with the latter showing a slightly higher accuracy [34]. Furthermore, the included studies used various thresholds, or did not specify the used thresholds. Only one study used a considerably low cut-off value of 1.07, possibly explaining the low specificity of this study [40].

| | Risk of bias | | | | Applicability concerns | | |
|--|--------------|------------|-----------|-----------------|------------------------|------------|-----------|
| | Patient | Index test | Reference | Flow and timing | Patient | Index test | Reference |
| Alexiou et al., 2014. ¹⁹ | + | + | + | + | + | + | + |
| Al Sayyari et al., 2010. ¹⁸ | + | + | + | + | + | + | + |
| Baek et al., 2012. ²⁵ | + | + | + | + | + | + | + |
| Barajas et al., 2009. ²⁶ | + | + | + | + | + | + | + |
| Bisdas et al., 2011. ³⁸ | + | + | + | + | + | + | + |
| Cha et al., 2014. ²⁷ | + | + | + | + | + | + | + |
| Choi et al., 2012. ²⁸ | + | + | + | + | + | + | + |
| Chung et al., 2013. ³⁹ | + | + | + | + | + | + | + |
| D'Souza et al., 2014. ²⁹ | + | + | + | + | + | + | + |
| Dandois et al., 2010. ¹³ | + | + | + | + | + | + | + |
| Di Constanzo et al., 2014. ²⁰ | + | + | + | + | + | + | + |
| Goenka et al., 2010. ²¹ | + | + | + | + | + | + | + |
| Heidemans-Hazelaar et al., 2010. ³⁰ | + | + | + | + | + | + | + |
| Hu et al., 2009. ³¹ | + | + | + | + | + | + | + |
| Hu et al., 2010. ³² | + | + | + | + | + | + | + |
| Jora et al., 2011. ¹⁴ | + | + | + | + | + | + | + |
| Kim et al., 2014. ²² | + | + | + | + | + | + | + |
| Kong et al., 2011. ³³ | + | + | + | + | + | + | + |
| Larsen et al., 2013. ⁴⁰ | + | + | + | + | + | + | + |
| Lee et al., 2012. ²³ | + | + | + | + | + | + | + |
| Nakajima et al., 2009. ⁴² | + | + | + | + | + | + | + |
| Palumbo et al., 2006. ⁴³ | + | + | + | + | + | + | + |
| Peca et al., 2009. ⁴⁴ | + | + | + | + | + | + | + |
| Pica et al., 2012. ³⁴ | + | + | + | + | + | + | + |
| Pugliese et al., 2012. ³⁵ | + | + | + | + | + | + | + |
| Reddy et al., 2013. ¹⁵ | + | + | + | + | + | + | + |
| Seeger et al., 2013. ³⁷ | + | + | + | + | + | + | + |
| Song et al., 2013. ²⁴ | + | + | + | + | + | + | + |
| Suh et al., 2013. ⁴¹ | + | + | + | + | + | + | + |
| Sundgren et al., 2006. ⁴⁵ | + | + | + | + | + | + | + |
| Tie et al., 2008. ¹⁶ | + | + | + | + | + | + | + |
| Tsien et al., 2010. ³⁶ | + | + | + | + | + | + | + |
| Yaman et al., 2010. ⁴⁶ | + | + | + | + | + | + | + |
| Young et al., 2011. ¹⁷ | + | + | + | + | + | + | + |
| Zeng et al., 2007. ⁴⁷ | + | + | + | + | + | + | + |

Fig. 2 Quality assessment of included studies. The risk of bias in four different domains and concerns about applicability are shown for the included studies. High risk (—), unclear risk (?) and low risk (+)

Among the perfusion techniques, DSC is the most widely used method. However, DSC is a dynamic

parameter and values can vary over time. Yet, there is no consensus about the optimum time point. Furthermore, steroids are known to influence DSC measures, which are regularly prescribed if clinical deterioration due to true progression or treatment effects is present. Finally, there is no automatic post-processing method for identifying regions of interest, and is thus highly operator dependant [4]. This operator-dependant variability is also displayed in our meta-analysis by the different rCBV thresholds among studies (range 0.71–3.7).

DCE showed highest diagnostic accuracy among the perfusion techniques in the differentiation between treatment induced changes and true progression in this meta-analysis. At present, DCE is not widely used in a clinical setting primarily due to complicated quantification of the DCE parameters. Although DCE MRI has limited temporal resolution, the spatial resolution is higher than DSC MRI. This makes DCE more accurate in mixed lesions showing both true progression and treatment induced changes [7].

Although ASL is a complete non-invasive and quantitative method, the universal availability remains its largest limitation [8]. We could only identify two ASL studies and, therefore, it is not possible to make judgments reliably on the diagnostic accuracy of ASL in differentiating between true progression and treatment induced changes.

In our hypothetical cohort of 100 patients, ADC showed fewer misclassifications than anatomical MRI and could thus provide guidance to the definite diagnosis. ADC is a quantifiable measurement and can be achieved fast and easily [4]. However, the reliability of ADC can be affected by oedema and the formation of fibrosis in treatment induced changes [6].

A limitation that also should be noted is the inclusion of four abstracts. Inclusion of abstracts prevent a publication bias. However, quality and extend of information provided in abstracts is limited and they have not undergone the full peer review process as full articles.

Another possible limitation is that not all studies applied the same reference test. However, either histology or imaging follow-up was performed in all except three patients to provide definite diagnosis. Although we considered both histological follow-up and imaging follow-up to be reliable diagnostic methods, the reliability may not be equivalent. According to the Response Assessment in Neuro-Oncology (RANO) criteria, the development of pseudo-progression is limited to the first 3 months after CCRT [3]. However, it is suggested that 30% of pseudo-progression cases occur after more than three months post-CCRT [62]. Therefore, the accuracy of the reference test could differ between the included studies depending on the follow-up duration. However,

a Anatomical MRI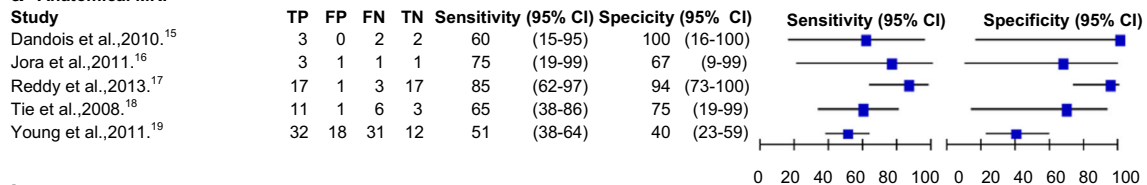 **b Apparent diffusion coefficient (ADC)**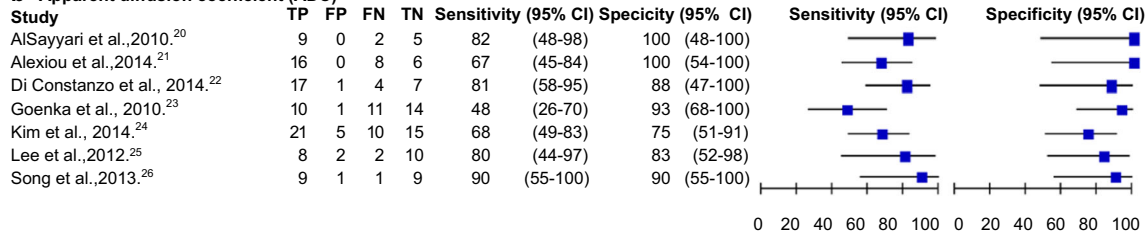 **c Dynamic susceptibility contrast (DSC)**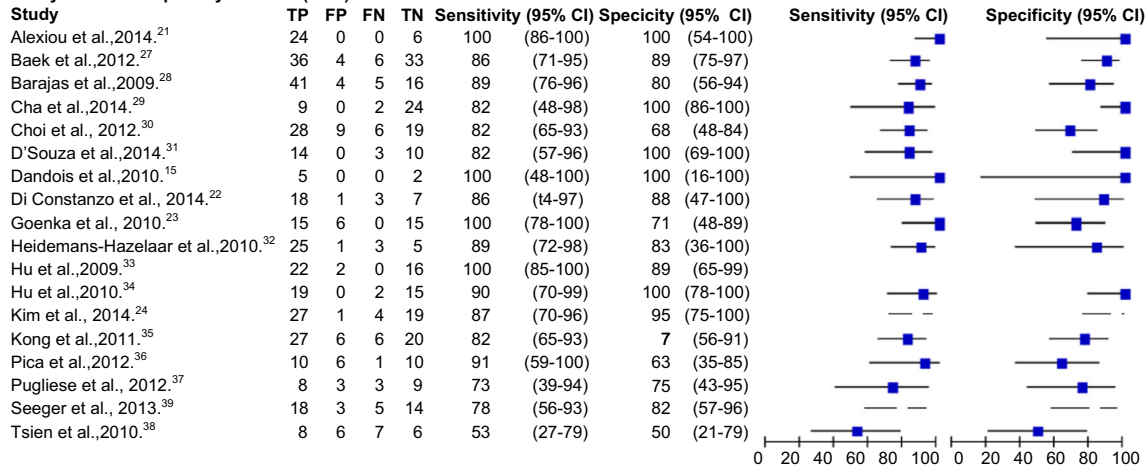 **d Dynamic contrast-enhanced (DCE)**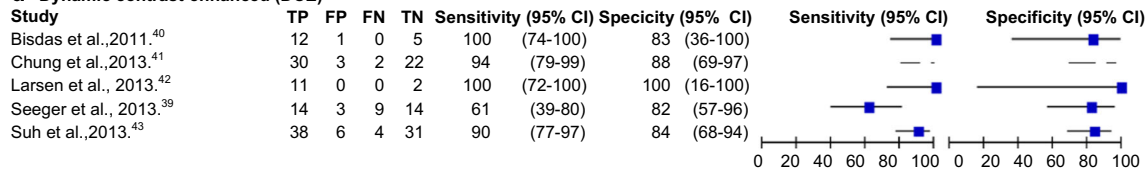 **e Arterial spin labelling (ASL)**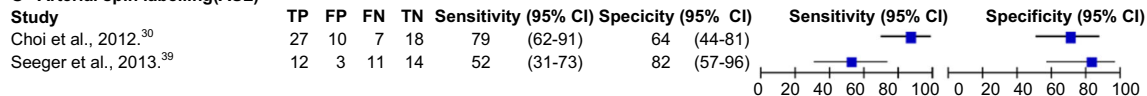 **f Magnetic resonance spectroscopy (MRS)**

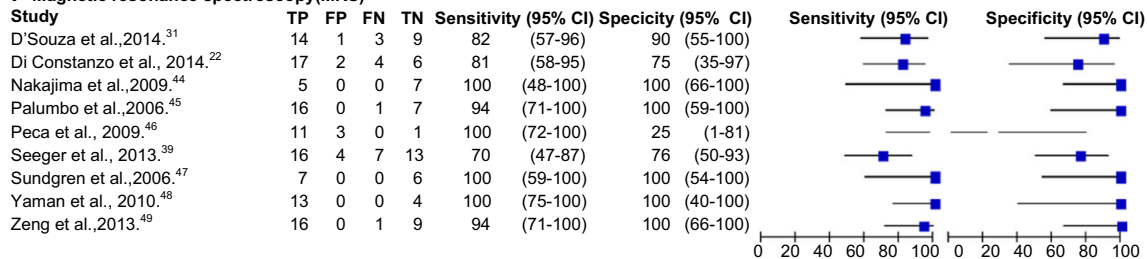

Fig. 3 Forest plots with diagnostic accuracy of different MRI techniques. Diagnostic accuracy and the 2x2 table are displayed with true positives (TP), false positives (FP), false negatives (FN) and true negative (TN). Sensitivity and specificity with the 95% Confidence intervals (CI) are given

no difference could be seen between early follow-up studies and studies that were conducted more than three months after CCRT.

Large multicentre longitudinal prospective trials are needed to define the optimum time for assessment of metabolic and physiological MRI parameters using advanced techniques.

Table 4 Pooled accuracy of MRI techniques

| | Studies | <i>N</i> | Sensitivity(95% CI) | Specificity(95% CI) | Positive LR (95% CI) | Negative LR (95% CI) |
|----------------|---------|----------|---------------------|---------------------|----------------------|----------------------|
| Anatomical MRI | 5 | 166 | 68 (51-81) | 77 (45-93) | 2.9 (0.86-9.82) | 0.42 (0.21-0.85) |
| ADC | 7 | 204 | 71 (60-80) | 87 (77-93) | 5.4 (3.0-9.7) | 0.33 (0.23-0.47) |
| DSC | 18 | 708 | 87 (82-91) | 86 (77-91) | 6.1 (3.6-10.1) | 0.15 (0.10-0.22) |
| DCE | 5 | 207 | 92 (73-98) | 85 (76-92) | 6.4 (3.6-11.3) | 0.09 (0.02-0.36) |
| MRS | 9 | 203 | 91 (79-97) | 95 (65-99) | 17.2 (2.0-151.7) | 0.09 (0.03-0.24) |

Pooled diagnostic accuracy results are shown for all MRI sequences. Abbreviations: CI = confidence interval; LR = likelihood ratio; *N* = number. For other abbreviations see Fig. 1.

These should be in relation to histopathological changes in HGG, treatment effects, and patient outcomes. This would allow for testing all techniques in the same population, which would overcome one major limitation of the current meta-analysis with indirect comparisons only as a direct comparison between tests in a meta-analysis can only be performed if both contain >10 studies. These new prospective trials should use standardised cut-off values also, although they might remain arbitrary because of the heterogeneity in the biological activity of HGG and the use of different MRI systems. An advice with the best cut-off values and ratios for the anatomical and advanced MRI sequences most precisely defining post therapy changes from tumour progression is currently hindered by the high variability of the used cut-offs and variables. However, it would be a valuable guideline for the clinician in daily practise. The latter could be addressed using normalised cut-off values. Despite these possible limitations, implication into clinical practice would be an important step in making an accurate treatment decisions for HGG patients.

Conclusion

Our meta-analysis demonstrated a clear advantage of advanced MRI techniques for differentiation between true progression and treatment-induced changes in patients with HGG. All advanced MRI techniques showed a higher diagnostic accuracy than anatomical MRI. MRS showed the highest diagnostic accuracy followed by perfusion. Although a diffusion technique with ADC values is currently the most common used advanced technique, it showed the lowest diagnostic accuracy of all advanced MRI techniques. This study supports the extension of other advanced MRI techniques for assessment of treatment response in patients with HGG.

Acknowledgements We would like to thank all the authors that tried to provided us with additional data upon our request.

Compliance with ethical standards

Guarantor The scientific guarantor of this publication is Anouk van der Hooft, MD PhD.

Conflict of interest The authors of this manuscript declare no relationships with any companies, whose products or services may be related to the subject matter of the article.

Funding The authors state that this work has received funding by a Mandema stipendium from the University of Groningen (AH).

Statistics and biometry One of the authors, Gea A. Holtman, MSc of the department of general practice, University Medical Centre Groningen, has significant statistical expertise.

Ethical approval Institutional Review Board approval was not required as this is not applicable for meta-analyses.

Informed consent Written informed consent was not required for this study as this is not applicable for meta-analyses.

Methodology

- retrospective
- diagnostic or prognostic study
- performed at one institution

Open Access This article is distributed under the terms of the Creative Commons Attribution 4.0 International License (<http://creativecommons.org/licenses/by/4.0/>), which permits unrestricted use, distribution, and reproduction in any medium, provided you give appropriate credit to the original author(s) and the source, provide a link to the Creative Commons license, and indicate if changes were made.

References

1. DeAngelis LM (2001) Brain tumors. *N Engl J Med* 344:114–123
2. Stupp R, Mason WP, van den Bent MJ et al (2005) Radiotherapy plus concomitant and adjuvant temozolomide for glioblastoma. *N Engl J Med* 352:987–996
3. Wen PY, Macdonald DR, Reardon DA et al (2010) Updated response assessment criteria for high-grade gliomas: Response Assessment in Neuro-Oncology working group. *J Clin Oncol* 28: 1963–1972
4. Dhermain FG, Hau P, Lanfermann H, Jacobs AH, van den Bent MJ (2010) Advanced MRI and PET imaging for assessment of treatment response in patients with gliomas. *Lancet Neurol* 9:906–920

5. Fink J, Born D, Chamberlain MC (2011) Pseudoprogression: relevance with respect to treatment of high-grade gliomas. *Curr Treat Options Oncol* 12:240–252
6. Verma N, Cowperthwaite MC, Burnett MG, Markey MK (2013) Differentiating tumor recurrence from treatment necrosis: A review of neuro-oncologic imaging strategies. *Neuro-Oncology* 15:515–534
7. Brandsma D, Stalpers L, Taal W, Sminia P, van den Bent MJ (2008) Clinical features, mechanisms, and management of pseudo-progression in malignant gliomas. *Lancet Oncol* 9:453–461
8. Telischak NA, Detre JA, Zaharchuk G (2015) Arterial spin labeling MRI: clinical applications in the brain. *J MRI* 41:1165–1180
9. Moher D, Liberati A, Tetzlaff J, Altman DG (2009) Preferred reporting items for systematic reviews and meta-analyses: the PRISMA statement. *Ann Intern Med* 151:264–269
10. Shea BJ, Hamel C, Wells GA et al (2009) AMSTAR is a reliable and valid measurement tool to assess the methodological quality of systematic reviews. *J Clin Epidemiol* 62:1013–1020
11. Chamberlain MC, Glantz MJ, Chalmers L, van Horn A, Sloan AE (2007) Early necrosis following concurrent Temodar and radiotherapy in patients with glioblastoma. *J Neurooncol* 82:81–83
12. Whiting P, Rutjes AWS, Reitsma JB, Bossuyt PM, Kleijnen J (2003) The development of QUADAS: a tool for the quality assessment of studies of diagnostic accuracy included in systematic reviews. *BMC Med Res Methodol* 3:25
13. Macaskill P, Gatsonis C, Deeks JJ, Harbord RM, Takwoingi Y (2010) Chapter 10: Analysing and presenting results. In: Deeks JJ, Bossuyt PM, Gatsonis C (editors), *Cochrane handbook for systematic reviews of diagnostic test accuracy version 1.0*. The Cochrane collaboration. Page 20
14. Al Sayyari A, Buckley R, McHenry C, Pannek K, Coulthard A, Rose S (2010) Distinguishing recurrent primary brain tumor from radiation injury: a preliminary study using a susceptibility-weighted MR imaging guided apparent diffusion coefficient analysis strategy. *AJNR Am J Neuroradiol* 31:1049–1054
15. Alexiou GA, Zikou A, Tsiouris S et al (2014) Comparison of diffusion tensor, dynamic susceptibility contrast MRI and 99mTc-Tetrofosmin brain SPECT for the detection of recurrent high-grade glioma. *Magn Reson Imaging* 32:854–859
16. Baek HJ, King HS, Kim N, Choi YJ, Kim YJ (2012) Percent change of perfusion skewness and kurtosis: a potential imaging biomarker for early treatment response in patients with newly diagnosed glioblastomas. *Radiology* 264:834–843
17. Barajas RF, Chang JS, Segal MR et al (2009) Differentiation of recurrent glioblastoma multiforme from radiation necrosis after external beam radiation therapy with dynamic susceptibility weighted contrast-enhanced perfusion MR imaging. *Radiology* 253:486–496
18. Bisdas S, Naegele T, Ritz R et al (2011) Distinguishing recurrent high-grade gliomas from radiation injury: a pilot study using dynamic contrast-enhanced MR imaging. *Acad Radiol* 18:575–583
19. Cha J, Kim ST, Kim HJ et al (2014) Differentiation of tumor progression from pseudoprogression in patients with posttreatment glioblastoma using multiparametric histogram analysis. *AJNR Am J Neuroradiol* 35:1309–1317
20. Choi YJ, Kim HS, Jahng GH, Kim SJ, Suh DC (2013) Pseudoprogression in patients with glioblastoma: added value of arterial spin labeling to dynamic susceptibility contrast perfusion MR imaging. *Acta Radiol* 54:448–454
21. Chung WJ, Kim HS, Kim N, Choi CG, Kim SJ (2013) Recurrent glioblastoma: optimum area under the curve method derived from dynamic contrast-enhanced T1-weighted perfusion MR imaging. *Radiology* 269:561–568
22. D'Souza MM, Sharma R, Jaimini A et al (2014) 11C-MET PET/CT and advanced MRI in the evaluation of tumor recurrence in high-grade gliomas. *Clin Nucl Med* 39:791–798
23. Dandois V, Rommel D, Renard L, Jamart J, Cosnard G (2010) Substitution of 11C-methionine PET by perfusion MRI during the follow-up of treated high-grade gliomas: Preliminary results in clinical practice. *Neuroradiology* 37:89–97
24. Di Constanzo A, Scarabino T, Trojsi F et al (2014) Recurrent glioblastoma multiforme versus radiation injury: a multiparametric 3-T MR approach. *Radiol Med* 119:616–624
25. Goenka A, Kumar A, Sharma R, Seith A, Kumar R, Julka P (2010) Differentiation of glioma progression or recurrence from treatment-induced changes using a combination of diffusion, perfusion and 3D-MR spectroscopy: A prospective study. *J Neuroimaging* 20:99–100 (abstract 36)
26. Heidemans-Hazelaar C, Van der Kallen B, De Kanter AYW, Vecht CJ (2010) Perfusion MR in differentiating between tumor-progression and pseudo-progression in recurrent glioblastoma multiforme. *J Neurooncol* 12:3 (suppl; abstract 2)
27. Hu LS, Baxter LC, Smith KA et al (2009) Relative cerebral blood volume values to differentiate high-grade glioma recurrence from posttreatment radiation effect: direct correlation between image-guided tissue histopathology and localized dynamic susceptibility-weighted contrast-enhanced perfusion MR imaging measurements. *AJNR Am J Neuroradiol* 30:552–558
28. Hu LS, Baxter LC, Pinnaduwage DS et al (2010) Optimized pre-load leakage-correction methods to improve the diagnostic accuracy of dynamic susceptibility-weighted contrast-enhanced perfusion MR imaging in posttreatment gliomas. *AJNR Am J Neuroradiol* 31:40–48
29. Jora C, Mattakarottu JJ, Aniruddha PG et al (2011) Comparative evaluation of 18F-FDOPA, 13N-AMMONIA, 18F-FDG PET/CT and MRI in primary brain tumors - a pilot study. *Indian J Nucl Med* 26:78–81
30. Kim HS, Suh CH, Kim N, Choi CG, Kim SJ (2014) Histogram analysis of intravoxel incoherent motion for differentiating recurrent tumor from treatment effect in patients with glioblastoma: initial clinical experience. *AJNR Am J Neuroradiol* 35:490–497
31. Kong DS, Kim ST, Kim EH et al (2011) Diagnostic dilemma of pseudoprogression in the treatment of newly diagnosed glioblastomas: the role of assessing relative cerebral blood flow volume and oxygen-6-methylguanine-DNA methyltransferase promoter methylation status. *AJNR Am J Neuroradiol* 32:382–387
32. Larsen VA, Simonsen HJ, Law I, Larsson HBW, Hansen AE (2013) Evaluation of dynamic contrast-enhanced T1-weighted perfusion MRI in the differentiation of tumor recurrence from radiation necrosis. *Neuroradiology* 55:361–369
33. Lee WJ, Choi SH, Park CK et al (2012) Diffusion-weighted MR imaging for the differentiation of true progression from pseudoprogression following concomitant radiotherapy with temozolomide in patients with newly diagnosed high-grade gliomas. *Acad Radiol* 19:1353–1361
34. Nakajima T, Kumabe T, Kanamori M et al (2009) Diffusion-weighted MR imaging for the differentiation of true progression from pseudoprogression following concomitant radiotherapy with Temozolomide in patients with newly diagnosed high-grade gliomas. *Neurol Med Chir* 49:394–401
35. Palumbo B, Lupattelli M, Pelliccioli GP et al (2006) Association of ^{99m}Tc-MIBI brain SPECT and proton magnetic resonance spectroscopy (¹H-MRS) to assess glioma recurrence after radiotherapy. *Q J Med Mol Imag* 50:88–93
36. Peca C, Pacelli R, Elefante A et al (2009) Early clinical and neuro-radiological worsening after radiotherapy and concomitant temozolomide in patients with glioblastoma: tumour progression or radionecrosis? *Clin Neurol Neurosurg* 111:331–334
37. Pica A, Hauf M, Slotboom J, et al. (2012) Dynamic susceptibility contrast perfusion MRI in differentiating radiation necrosis from tumor recurrence in high-grade gliomas. *J Neurooncol* 14:iii35–iii36 (suppl; abstract 74)

38. Pugliese S, Romano A, Minniti G, Bozzao A (2012) Quantitative T2null perfusion evaluation in the differential diagnosis between recurrence and pseudo-progression in patients affected by glioblastoma multiforme treated with radiotherapy and temozolamide. *Neuroradiology* 54:118 (suppl; abstract 1)
39. Reddy K, Westerly D, Chen C (2013) MRI patterns of T1 enhancing radiation necrosis versus tumour recurrence in high-grade gliomas. *J Med Imag Radiat Oncol* 57:349–355
40. Seeger A, Braun C, Skardelly M et al (2013) Comparison of three different MR perfusion techniques and MR spectroscopy for multiparametric assessment in distinguishing recurrent high-grade gliomas from stable disease. *Acad Radiol* 20:1557–1565
41. Song YS, Choi SH, Park CK et al (2013) True progression versus pseudoprogression in the treatment of glioblastomas: a comparison study of normalized cerebral blood volume and apparent diffusion coefficient by histogram analysis. *Korean J Radiol* 14:662–672
42. Suh CH, Kim HS, Choi YJ, Kim N, Kim SJ (2013) Prediction of pseudoprogression in patients with glioblastomas using the initial and final area under the curves ratio derived from dynamic contrast-enhanced T1-weighted perfusion MR imaging. *AJNR Am J Neuroradiol* 34:2278–2286
43. Sundgren PC, Fan X, Weybright P et al (2006) Differentiation of recurrent brain tumor versus radiation injury using diffusion tensor imaging in patients with new contrast-enhancing lesions. *Magn Reson Imaging* 24:1131–1142
44. Tie J, Gunawardana DH, Rosenthal MA (2008) Differentiation of tumor recurrence from radiation necrosis in high-grade gliomas using 201Tl-SPECT. *J Clin Neurosci* 15:1327–1334
45. Tsien C, Galbán CJ, Chenevert TL et al (2010) Parametric response map as an imaging biomarker to distinguish progression from pseudoprogression in high-grade glioma. *J Clin Oncol* 28:2293–2299
46. Yaman E, Buyukberber S, Benekli M et al (2010) Radiation induced early necrosis in patients with malignant gliomas receiving temozolamide. *Clin Neurol Neurosurg* 112:662–667
47. Young RJ, Gupta A, Shah AD et al (2011) Potential utility of conventional MRI signs in diagnosing pseudoprogression in glioblastoma. *Neurology* 76:1918–1924
48. Zeng QS, Li CF, Zhang K, Liu H, Kang XS, Zhen JH (2007) Multivoxel 3D proton MR spectroscopy in the distinction of recurrent glioma from radiation injury. *J Neurooncol* 84:63–69
49. Reitsma JB, Glas AS, Rutjes AW, Scholten RJ, Bossuyt PM, Zinderman AH (2005) Bivariate analysis of sensitivity and specificity produces informative summary measures in diagnostic reviews. *J Clin Epidemiol* 58:982–990
50. Abel R, Jones J, Mandelin P, Cen S, Pagnini P (2012) Distinguishing pseudoprogression from true progression by FLAIR volumetric characteristics compared to 45 Gy isodose volumes in treated glioblastoma patients. *Int J Radiat Oncol Biol Phys* 84:275 (suppl; abstract 2149)
51. Agerwal A, Kumar S, Narang J et al (2013) Morphologic MRI features, diffusion tensor imaging and radiation dosimetric analysis to differentiate pseudoprogression from early tumor progression. *J Neurooncol* 112:413–420
52. Amin A, Moustafa H, Ahmed E, El-Thoukhy M (2012) Glioma residual or recurrence versus radiation necrosis: accuracy of penta-valent technetium-99m-dimercaptosuccinic acid [Tc-99m(V) DMSA] brain SPECT compared to proton magnetic resonance spectroscopy (1H-MRS): Initial results. *J Neurooncol* 106:579–587
53. Fink JR, Carr RB, Matsusue E et al (2012) Comparison of 3 Tesla proton MR spectroscopy, MR perfusion and MR diffusion for distinguishing glioma recurrence from posttreatment effects. *J MRI* 35:56–63
54. Galldiks N, Langen KJ, Holy R et al (2012) Assessment of treatment response in patients with glioblastoma using O-(2-18F-fluoroethyl)-L-tyrosine PET in comparison to MRI. *J Nucl Med* 53:1048–1057
55. Prat R, Galeano I, Lucas A et al (2010) Relative value of magnetic resonance spectroscopy, magnetic resonance perfusion, and 2-(18F) fluoro-2-deoxy-D-glucose positron emission tomography for detection of recurrence or grade increase in gliomas. *J Clin Neurosci* 17: 50–53
56. Shin KE, Ahn KJ, Choi HS et al (2014) DCE and DSC MR perfusion imaging in the differentiation of recurrent tumour from treatment-related changes in patients with glioma. *Clin Radiol* 69: e264–e272
57. Xu JL, Li YL, Lian JM et al (2010) Distinction between postoperative recurrent glioma and radiation injury using MR diffusion tensor imaging. *Neuroradiology* 52:1193–1199
58. Xu JL, Shi DP, Dou S, Li YL, Yan F (2011) Distinction between postoperative recurrent glioma and delayed radiation injury using MR perfusion weighted imaging. *J Med Imag Radiat Oncol* 55: 587–594
59. Zeng QS, Li CF, Liu H, Zhen JH, Feng DC (2007) Distinction between recurrent glioma and radiation injury using Magnetic resonance spectroscopy in combination with diffusion-weighted imaging. *Int J Radiat Oncol Biol Phys* 68:151–158
60. Server A, Kulle B, Gadmar ØB, Josefsen R, Kumar T, Nakstad PH (2011) Measurements of diagnostic examination performance using quantitative apparent diffusion coefficient and proton MR spectroscopic imaging in the preoperative evaluation of tumor grade in cerebral gliomas. *Eur J Radiol* 80:462–470
61. Matsusue E, Fink JR, Rockhill JK, Ogawa T, Maravilla KR (2010) Distinction between glioma progression and post-radiation change by combined physiologic MR imaging. *Neuroradiology* 52:297–306
62. Nasser M, Gahramanov S, Netto JP et al (2014) Evaluation of pseudo-progression in patients with glioblastoma multiforme using dynamic magnetic resonance imaging with ferumoxytol calls RANO criteria into question. *Neuro-Oncology* 16:1146–1154