

University of Groningen

Genetic analysis of intracapillary glomerular lipoprotein deposits in aging mice

Noordmans, Gerda A.; Huang, Yuan; Savage, Holly; van Dijk, Marcory C. R. F.; Schaart, Gert; Weerman, Marius A. van den Bergh; Heeringa, Peter; Hillebrands, Jan-Luuk; Korstanje, Ron; van Goor, Harry

Published in:
PLoS ONE

DOI:
[10.1371/journal.pone.0111308](https://doi.org/10.1371/journal.pone.0111308)

IMPORTANT NOTE: You are advised to consult the publisher's version (publisher's PDF) if you wish to cite from it. Please check the document version below.

Document Version
Publisher's PDF, also known as Version of record

Publication date:
2014

[Link to publication in University of Groningen/UMCG research database](#)

Citation for published version (APA):

Noordmans, G. A., Huang, Y., Savage, H., van Dijk, M. C. R. F., Schaart, G., Weerman, M. A. V. D. B., Heeringa, P., Hillebrands, J-L., Korstanje, R., & van Goor, H. (2014). Genetic analysis of intracapillary glomerular lipoprotein deposits in aging mice. *PLoS ONE*, 9(10), [e111308].
<https://doi.org/10.1371/journal.pone.0111308>

Copyright

Other than for strictly personal use, it is not permitted to download or to forward/distribute the text or part of it without the consent of the author(s) and/or copyright holder(s), unless the work is under an open content license (like Creative Commons).

The publication may also be distributed here under the terms of Article 25fa of the Dutch Copyright Act, indicated by the "Taverne" license. More information can be found on the University of Groningen website: <https://www.rug.nl/library/open-access/self-archiving-pure/taverne-amendment>.

Take-down policy

If you believe that this document breaches copyright please contact us providing details, and we will remove access to the work immediately and investigate your claim.

Downloaded from the University of Groningen/UMCG research database (Pure): <http://www.rug.nl/research/portal>. For technical reasons the number of authors shown on this cover page is limited to 10 maximum.



Genetic Analysis of Intracapillary Glomerular Lipoprotein Deposits in Aging Mice

Gerda A. Noordmans^{1*}, Yuan Huang¹, Holly Savage², Marcory C. R. F. van Dijk¹, Gert Schaart⁴, Marius A. van den Bergh Weerman³, Peter Heeringa¹, Jan-Luuk Hillebrands¹, Ron Korstanje², Harry van Goor¹

1 Department of Pathology and Medical Biology, University of Groningen, University Medical Center Groningen, Groningen, The Netherlands, **2** The Jackson Laboratory, Bar Harbor, Maine, United States of America, **3** Department of Pathology, Amsterdam Medical Center, Amsterdam, The Netherlands, **4** Department of Human Movement Sciences, NUTRIM, Maastricht University Medical Centre, Maastricht, The Netherlands

Abstract

Background: Renal aging is characterized by functional and structural changes like decreased glomerular filtration rate, and glomerular, tubular and interstitial damage. To gain insight in pathways involved in renal aging, we studied aged mouse strains and used genetic analysis to identify genes associated with aging phenotypes.

Methods: Upon morphological screening in kidneys from 20-month-old mice from 26 inbred strains we noted intracapillary PAS-positive deposits. The severity of these deposits was quantified by scoring of a total of 50 glomeruli per section (grade 0–4). Electron microscopy and immunohistochemical staining for apoE, apoB, apoA-IV and perilipin-2 was performed to further characterize the lesions. To identify loci associated with these PAS-positive intracapillary glomerular deposits, we performed haplotype association mapping.

Results: Six out of 26 mouse strains showed glomerular PAS-positive deposits. The severity of these deposits varied: NOD(0.97), NZW(0.41), NON(0.30), B10(0.21), C3 H(0.9) and C57BR(0.7). The intracapillary deposits were strongly positive for apoE and weakly positive for apoB and apoA-IV. Haplotype association mapping showed a strong association with a 30-Kb haplotype block on Chr 1 within the *Esrrg* gene. We investigated 1 Mb on each site of this region, which includes the genes *Spata17*, *Gpatch2*, *Esrrg*, *Ush2a* and *Kctd3*.

Conclusions: By analyzing 26 aged mouse strains we found that some strains developed an intracapillary PAS and apoE-positive lesion and identified a small haplotype block on Chr 1 within the *Esrrg* gene to be associated with these lipoprotein deposits. The region spanning this haplotype block contains the genes *Spata17*, *Gpatch2*, *Esrrg*, *Ush2a* and *Kctd3*, which are all highly expressed in the kidney. *Esrrg* might be involved in the evolvement of these glomerular deposits by influencing lipid metabolism and possibly immune responses.

Citation: Noordmans GA, Huang Y, Savage H, van Dijk MCRF, Schaart G, et al. (2014) Genetic Analysis of Intracapillary Glomerular Lipoprotein Deposits in Aging Mice. PLoS ONE 9(10): e111308. doi:10.1371/journal.pone.0111308

Editor: Jaap A. Joles, University Medical Center Utrecht, Netherlands

Received: March 3, 2014; **Accepted:** September 30, 2014; **Published:** October 29, 2014

Copyright: © 2014 Noordmans et al. This is an open-access article distributed under the terms of the Creative Commons Attribution License, which permits unrestricted use, distribution, and reproduction in any medium, provided the original author and source are credited.

Funding: This work was funded by the University of Groningen Graduate School of Medical Sciences (GAN), GM076468 from the NIGMS (RK), AG038070 from NIA (RK), and the National Cancer Institute Cancer Core grant (CA034196) to The Jackson Laboratory. The funders had no role in study design, data collection and analysis, decision to publish, or preparation of the manuscript.

Competing Interests: The authors have declared that no competing interests exist.

* Email: g.a.noordmans@umcg.nl

Introduction

Aging is characterized by a gradual loss of normally functioning cell mass and requisite cell functions. Age-related decline in renal function and structure predicts shorter lifespan. Physiological aging and/or stress-induced premature senescence of the kidney sets off a process leading to renal cellular senescence and increased risk for chronic kidney disease. Gender, ethnicity and comorbidities play an important role in the rate of renal decline. Although renal aging is considered a physiological phenomenon, it affects organ homeostasis as well as responses to acute and chronic injury. Decreased regeneration capacity makes aging individuals more vulnerable to superimposed stress factors and end-stage renal failure [1,2]. Focusing on the senescence of the glomerulus there is an increasing number of small sclerotic glomeruli and a

compensatory increase in the size of functional glomeruli with age [3]. Understanding age related renal damage may provide tools for preventive and therapeutic means.

Experimental mouse models showed that both sex and genetic background are associated with the progression of renal damage. These phenotypic and genotypic differences are important to define causal factors involved in the progression of damage. Using mice for studying the genetics of aging is ideal since they have a relatively short lifespan and they share 99% of their genes with humans [4,5]. With large numbers of mouse inbred strains, haplotype association mapping (HAM) can be performed utilizing high-density single-nucleotide polymorphisms (SNP) data from the inbred mice to identify chromosomal haplotypes associated with phenotypic traits of interest [6].

The Nathan Shock Center at The Jackson Laboratory studies genetically diverse inbred mouse strains over time to better characterize aging. Upon screening of the kidneys of these mice we identified the presence of glomerular intracapillary deposits in a minority of strains at old age. In the present study we therefore specifically quantified and characterized these typical glomerular morphological changes in 20-month-old male mice from 26 inbred strains. To localize candidate chromosomal regions associated with these changes we used haplotype association mapping.

Materials and Methods

Ethics Statement

All experiments were approved by The Jackson Laboratory's Animal Care and Use Committee.

Mice and Tissue Collection

This study is part of a comprehensive aging study carried out by The Nathan Shock Center at The Jackson Laboratory. Age-related phenotypes were measured every six months and made available on the Mouse Phenome Database (www.jax.org/phenome). Kidneys were collected at 6, 12 and 20 months for histopathological and molecular evaluation [7].

Groups of 30 males from different inbred strains were housed in a climate-controlled facility with a 12L:12D light-dark cycle and provided free access to food and water throughout the experiment. After weaning, mice were maintained on a chow diet (Lab diet 5K52, PMI Nutritional International, Bentwood, Mo). Ten males from each strain were sacrificed at 6, 12, and 20 months of age and both kidneys were collected. The left kidney was snap frozen in liquid nitrogen and stored at -80°C while the right kidney was fixed in Bouin's followed by embedding in paraffin.

Histological staining and scoring

For morphological evaluation periodic acid-Schiff (PAS) staining was performed on 3 μm paraffin sections. Additional sections were used to exclude deposition of amyloid (Congo Red), fibrin (Martius Scarlet and Blue) or diabetes-related accumulation of non-specific proteins (Jones Methenamine silver stain).

Glomeruli from 20-month-old male mice from 26 inbred strains were screened on a PAS staining. Each animal was evaluated for the presence of glomerular intracapillary deposits. Deposits from the affected mice were evaluated semiquantitative by giving a grade for the presence of deposits on a scale of one to four: 1, < 25% of the glomerulus; 2, 25–50%; 3, 51–75%; 4, >75% of the glomerulus contains deposits. A total of 50 glomeruli per section was evaluated.

Electron microscopy

Electron microscopy was performed to study the lesion at an ultrastructural level. Since kidney tissue was not fixed specifically for electron microscopy, dissected paraffin material was processed for electron microscopy. After fixation in 1% osmiumtetroxide in toluene, the tissue samples were embedded in epoxyresin LX-112. LM sections were stained with toluidine blue. EM sections were stained with tannic acid, uranyl acetate and lead citrate and examined using a Philips CM10 transmission electron microscope (FEI). Images were acquired using a digital transmission EM camera (Morada 10–12, Soft Imaging System, RvC, Soest, NL) using the software Research Assistant (RvC, Soest, NL).

Immunohistochemistry

Immunohistochemical staining for apoE, B and A-IV was performed on 3 μm paraffin sections to evaluate the accumulation

of lipoproteins in the glomerular deposits. Paraffin sections were deparaffinized and antigen retrieval was performed by placing the sections in Tris/HCl buffer at 37°C overnight (apoE and apoA-IV). Following a wash in PBS for 5 minutes, endogenous peroxidase was blocked in PBS, containing 0.03% H_2O_2 for 30 minutes at room temperature. After washing for 5 minutes in PBS the sections were incubated in appropriate dilutions of rabbit anti-mouse polyclonal antibodies directed to apoA-IV apoE and apoB [8]. After another wash in PBS, the goat anti-rabbit antibody was applied for 30 minutes at room temperature in a dilution of 1:100 in 1% BSA/PBS, containing 1% normal mouse serum. After washing with PBS for 5 minutes a rabbit anti-goat antibody was applied. Peroxidase activity was developed in diaminobenzidine + H_2O_2 for 10 minutes at room temperature. Counterstaining was performed using haematoxylin.

Immunohistochemical staining for perilipin-2 was performed on 3 μm paraffin sections to evaluate the presence of this protein marker of lipid droplets. After deparaffinization in xylene, sections were rehydrated and thereafter boiled for 5 minutes in 0.01 M Sodium Citrate Buffer, pH 6.0 for antigen unmasking. After cooling down, sections were incubated for 5 minutes in 3% hydrogen peroxide followed by a permeabilization step for 10 min in 0.1%BSA, 1% Triton X-100 in TBS. Sections were blocked for 1 hour at RT with 5% normal goat serum (NGS) in 0.05% Tween 20/TBS. The primary polyclonal guinea pig-antibody directed to PLIN2 (Progen Biotechnik GmbH; Heidelberg; Germany) was diluted 1:100 in 5% NGS, 0.05% Tween20/TBS and incubated overnight at 4°C . Slides were washed one time for 5 min in 0.05% Tween20/TBS and two times for 5 min in TBS. Secondary antibody incubation for 60 minutes at RT with a horseradish conjugated goat anti-guinea pig antibody (DAKO, Glostrup, Denmark) diluted in 5% NGS, 0.05% Tween20/TBS. After a second wash procedure slides were stained for 10 minutes with DAB (Envision, DAKO), washed for 1 minute with water. Nuclei were counterstained with Mayers Haematoxylin.

Haplotype Association Mapping

Association mapping for the glomerular intracapillary deposits was performed using the Efficient Mixed Models Association (<http://mouse.cs.ucla.edu/emma>), which uses a linear mixed model algorithm to control for population structure and genetic relatedness [9]. We used the strain mean as phenotype input and carried out the analysis using a panel of 623,124 SNPs from the Mouse Diversity Genotyping Array, a high-density mouse genotyping array that captures the known genetic variation present in the laboratory mouse [10]. Non-informative SNPs (i.e. SNPs that were not polymorphic between the strains used in our study) were removed from this data set, which resulted in a total of 274,648 informative SNPs. Each SNP was evaluated individually and a P-value was recorded as the strength of the genotype-phenotype association. All P-values were transformed using $-\log_{10}$ (P-value) in the scan plot (score).

Genome sequences within the candidate regions were compared between the different strains based on their haplotype distribution using the Sanger institute Mouse Genomes database.

Real-time PCR of five associated genes

RNA was isolated from kidney samples using the Trizol method. Samples were diluted and 2 μg was used for cDNA synthesis using the QuantiTect RT kit (Qiagen). mRNA levels were determined in kidney, using a primer set designed by Primerdesign Ltd (Southampton, UK) for *Spata17* (forward: 5'-TTAGCCTACCCTGACCCTTC-3', reverse: 5'-CAAGCAAC-TGGA CAGAGA AAT-3'), *Gpatch2* (forward: 5'-TGGATTTC-

CTGAAACTGGAGAA-3', reverse: 5'-CGGGTGGTGAACAT-TGTAGG-3'), *Esrrg* (forward: 5'-GATCTATGCCATGCCTG ACC-3', reverse: 5'-TCCAATGATAACC ACCAACTCTC-3'), *Ush2a* (forward: 5'-CCCTCC AACTGCTGATT TCC-3', reverse: 5'-CTGAAGGTGCTGGCATTGAA-3'), and *Kctd3* (forward: 5'-CAAGAAAAGGTCAGCAGAGGAT-3', reverse: 5'-GAGGATGCCAGATAG GGAAC-3'). RT-PCR was performed using the 7900 HT Sequence Detection System (Applied Biosystems, Inc., Foster City, CA, USA) using SYBR green. mRNA levels were expressed relative to those of the beta-2 microglobulin gene (*B2 m*).

Statistics

Quantitative data are given as mean \pm standard deviation (SD) or as mean \pm standard error (SE). The Student *t*-test was used to analyze the expression differences. Linear regression was used to test for correlation. A P-value of less than 0.05 was considered statistically significant.

Results

Histology

Morphological evaluation was performed on a PAS staining for all the 20-month-old male mice of 26 inbred strains. We noted a glomerular phenotype in 6 strains (NOD, NZW, NON, B10, C3 H and C57BR), characterized by PAS-positive intracapillary deposits in the glomeruli (Figure 1B). These deposits were negative for Congo Red, MSB and MZ staining, thereby excluding amyloid, fibrin or diabetes related deposits respectively (data not shown). The severity of the deposits varied between the mouse strains: NOD.B10 (mean: $0.97 \pm$ SD 1.4), NZW (0.41 ± 0.47), NON (0.30 ± 0.55), B10 (0.21 ± 0.48), C3 H (0.09 ± 0.19) and C57BR (0.07 ± 0.24) and the severity between mice within one strain varied as well (Figure 2). The strains that contained deposits at an age of 20 months were also evaluated at 12 months to study the association of these deposits with aging. From the 12-month-old male mice, only NON (0.33 ± 0.6) and NOD (0.08 ± 0.2) showed PAS-positive deposits. At 6 months of age NON showed a glomerular deposit score of mean 0.11 ± 0.2 , depicting the age associated increase in glomerular deposits.

Characterization of the glomerular deposits

Electron microscopy of a 20-month-old mouse with glomerular deposits shows the presence of optically lucent areas in the capillary lumina suggestive of lipid vacuoles (Figure 3). Thickening of the basement membrane, characteristic for diabetes, was not seen. Immunohistochemical staining showed that the intracapillary deposits were strongly positive for apoE (mainly LDL, VLDL) (Figure 1E) and weakly positive for apoB (mainly LDL, VLDL) (Figure 1H) and apoA-IV (HDL) (Figure 1K). Frozen material was not available from these mice, therefore an Oil red O staining for neutral lipids could not be performed. However, the perilipin-2 staining, which is a protein coating lipid droplets, shows positive staining of the glomerular deposits (Figure 4).

Haplotype association mapping

A panel of 623,124 SNPs was used for the haplotype association mapping. After removing the non-informative SNPs, analysis was carried out with a total of 274,648 SNPs. For each SNP the association between genotype and the presence or absence of the glomerular intracapillary deposit phenotype was analyzed individually and a P-value was recorded as the strength of the genotype-phenotype association. We focused on associations with a P-value of less than 10^{-6} . Figure 5A summarizes the genome-

wide HAM results for glomerular intracapillary deposits in males at 20 months of age. The only peak above the threshold of $P < 10^{-6}$ was seen on chromosome 1. The analysis identified a small 30-Kb haplotype block of six SNPs (between rs48848476 and rs46020199) within the *Esrrg* gene with a P-value of 9.59×10^{-8} , which is different between strains with glomerular deposits and without glomerular deposits. The HAM analysis data have been submitted to the Mouse Phenotype Database at The Jackson Laboratory (<http://phenome.jax.org/>). To be conservative, we investigated the region spanning 1 Mb on each site of this region. According to the Ensembl Genome Browser (NCBI m37 assembly), Spermatogenesis associated 17 (*Spata17*), G patch domain containing 2 (*Gpatch2*), Estrogen related receptor gamma (*Esrrg*), Usher syndrome 2a (*Ush2a*), and Potassium channel tetramerisation domain containing 3 (*Kctd3*) are found within this 2 Mb region (Figure 5B). Comparing genome sequences using the Sanger Institute Mouse Genome database showed no sequence differences in the coding regions of these genes between the strains with and without glomerular deposits (www.sanger.ac.uk/resources/mouse/genomes/).

Expression of associated genes

Performing real-time PCR for *Spata17*, *Gpatch2*, *Esrrg*, *Ush2a* and *Kctd3* on kidney RNA from several strains with and without glomerular deposits showed a high expression of all genes in the kidney, but no significant difference in expression levels between strains with and without deposits (Figure 6).

Discussion

In the present study we found intracapillary glomerular deposits in 6 out of the 26 mouse strains at 20 months of age. These deposits are age-associated since they were absent or less extensive in mice of 12 and 6 months of age. EM and immunohistochemistry indicated that the deposits contain lipoproteins, suggestive of LDL and VLDL accumulation. Using genetic analysis, this study identified a small 30-Kb haplotype block on Chr 1 of six SNPs within the *Esrrg* gene that is associated with the age-related lipoprotein deposits. To be conservative, we investigated the region spanning 1 Mb on each site of this region, which includes the genes *Spata17*, *Gpatch2*, *Esrrg*, *Ush2a* and *Kctd3*.

The glomerular deposits seen in our mice are in the intracapillary lumina of the glomerulus. Several renal glomerular diseases show abnormal lipid depositions, the human disorder lipoprotein glomerulopathy (LPG) also shows intracapillary glomerular deposits. LPG is a rare disease typically seen in patients in East Asia, but also in Caucasians in Europe and the United States. LPG is characterized by proteinuria, occlusion of glomerular capillaries by lipoprotein-containing material and elevated serum apolipoprotein E levels. If left untreated LPG progresses to end-stage renal disease [11–14]. Recently a study into patients with the apoE Kyoto mutation was published in which fenofibrate treatment could induce remission of the disease. The existence of asymptomatic carriers suggested that other genetic and epigenetic factors are involved in the pathogenesis of LPG [15]. In our affected mouse strains, we showed that depositions contain lipoproteins. However, by searching the phenome database (www.jax.org/phenome) we could not find a consistent increase in ACR or non-HDL levels for the affected strains compared to the strains without deposits. Diabetic nephropathy with nodular glomerular lesions was excluded since we did not observe expansion of the mesangium on the PAS staining or thickening of the glomerular basement membrane by EM and the deposits did not show a specific Jones MZ stain for diabetes.

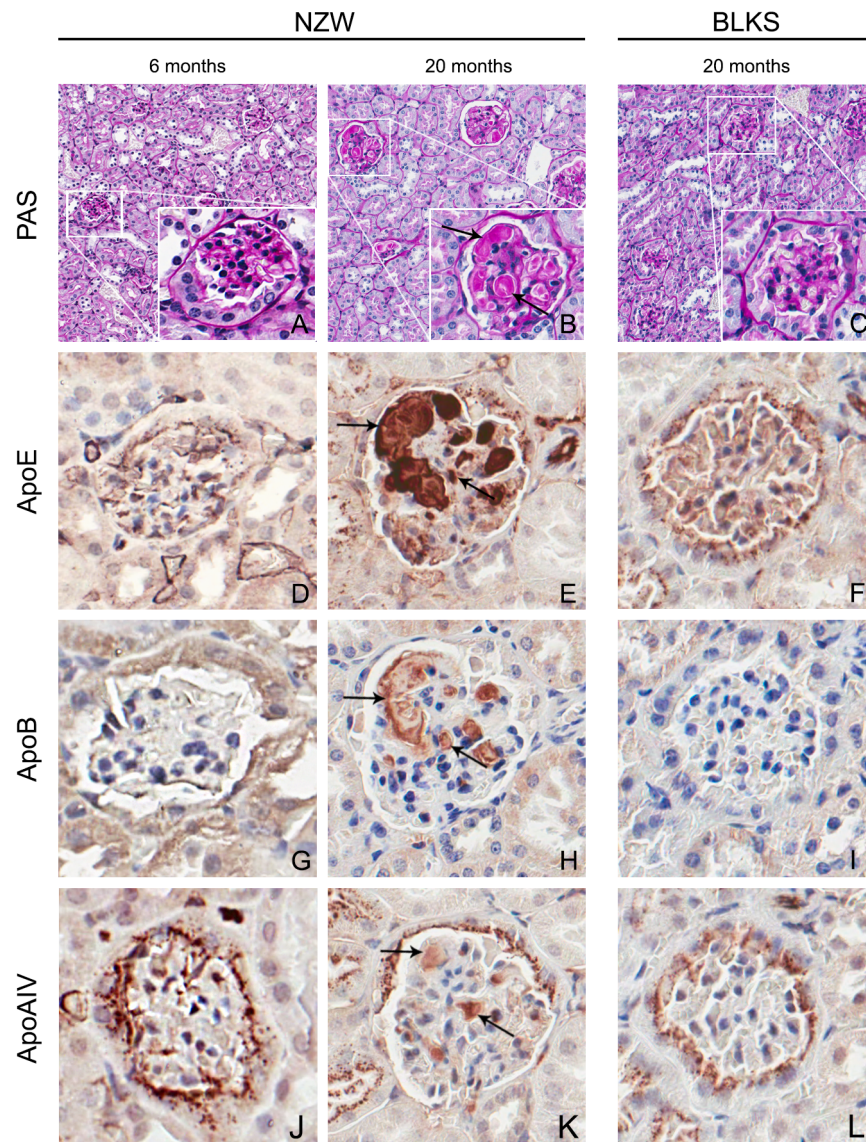

Figure 1. Intracapillary glomerular deposits. Representative example of an unaffected NZW 6-month-old, an affected NZW 20-month-old and an unaffected C57BLKS 20-month-old male mouse using PAS (A–C), apoE (D–F), apoB (G–I), and apoA-IV (J–L) stainings. Deposits are seen in the glomerular capillary lumina (arrows). Immunohistochemistry staining shows that these deposits are strongly positive for apoE (E, arrows) compared to the younger NZW mouse (D) and a mouse of a strain negative for glomerular deposits (C57BLKS) (I). The deposits are weakly positive for apoB (H, arrows) and apoA-IV (K, arrows) compared to the 6-month old NZW mouse (G, J) and C57BLKS control (I, L).
doi:10.1371/journal.pone.0111308.g001

In line with our results, Watanabe et al describe glomerular deposits in a strain of 3 months old NON mice similar to the deposits seen in our aged mice [16]. However, lymphoid follicle-like structures around renal arterioles and tubular dilatation were found in that particular study and absent in our affected strains.

Other mouse models in which lipoprotein glomerulopathies are described include virus-mediated transduction of the apoE Sendai mutation in apoE-deficient mice and aged apoE-deficient mice. A contrasting study claims that the latter mice do not develop histological changes identical to those seen in human lipoprotein glomerulopathy [17–19]. Another mouse model with NON and NOD.B10 mice was performed to distinguish gene expression changes due to diabetes compared to changes due to proteinuria. Interestingly, in this study NON mice presented with lipoprotein glomerulopathy. Performing a micro-array analysis, up-regulation of genes involved in lipid processing and immune related response

were found between the NON mice with deposits and without deposits [20]. Sustained inflammation as a predisposing factor for lipoprotein glomerulopathy was proposed in chronic autoimmune GVHD in FcR γ -deficient mice [21]. Although several glomerular deposit lesions are thought to resemble human LPG, the morphological difference can be made by performing EM and lipid stains [19,22]. Since the kidneys of our cohort were not ideally fixated for EM analysis and lipid stainings it is hard to elucidate if these lipoprotein deposits are similar to those seen in human LPG. However, more interesting in our study is the possible etiologic role of apoE. The lipids and apoE abnormalities seen in our affected mouse strains are increasing with age. Lipids are known to play a role in glomerulosclerosis [8,23,24] and apoE abnormalities seem to have a genetic or epigenetic factor in several renal diseases[25–28].

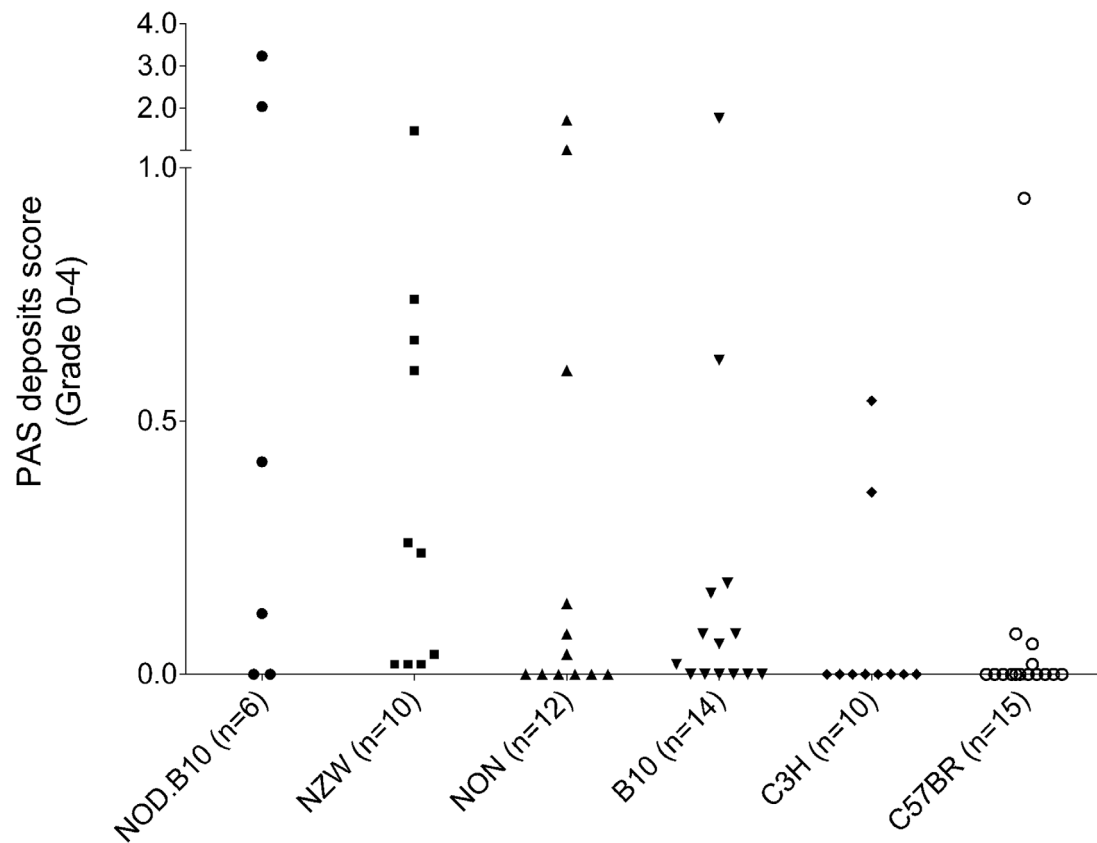

Figure 2. Severity of the deposits. Scoring of the severity of the deposits in 20-month-old male mice of the six affected strains: B10 (n = 14), C57BR (n = 15), NOD.B10 (n = 6), NZW (n = 10), C3 H (n = 10) and NON (n = 12). The score represents the mean percentage of the total of 50 glomeruli affected (grade 0–4).
doi:10.1371/journal.pone.0111308.g002

To find the genomic location associated with this phenotype we performed haplotype association mapping (HAM). HAM can be used to find an association between haplotype blocks and a specific phenotype by using large numbers of mouse inbred strains. Previously published data on the currently used cohort reports on

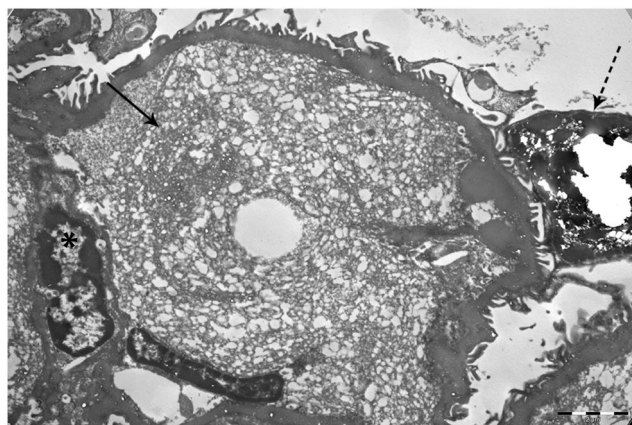

Figure 3. Characterization of the glomerular deposits. Elektron microscopy of an affected glomerulus of a 20-month-old NOD.B10 mouse shows filling of the intracapillary lumina with optically lucent areas, suggestive of lipid vacuoles. Intracapillary lumina (closed arrow), nucleus (*) and podocyte (dashed arrow).
doi:10.1371/journal.pone.0111308.g003

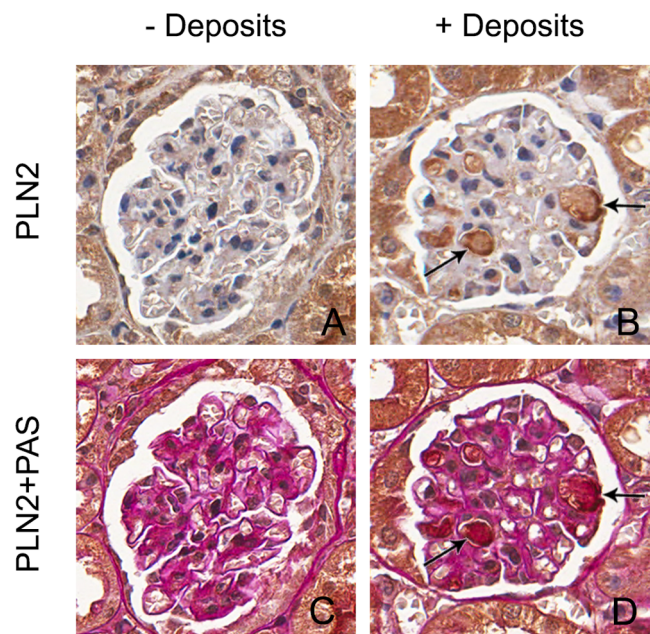

Figure 4. Glomerular deposits express a lipid droplet surface protein. Glomeruli with intracapillary deposits show positive staining for a protein that binds to the surface of lipid droplets, perilipin-2 (B, D) in contrast to glomeruli without deposits, which are negative (A, C).
doi:10.1371/journal.pone.0111308.g004

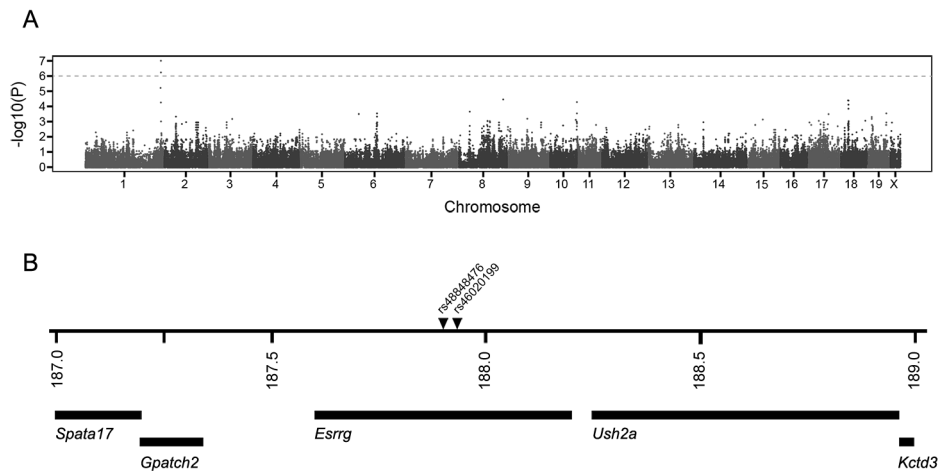

Figure 5. Genome wide HAM results. Genome-wide scan for intracapillary glomerular deposits. A peak reaching the significant threshold of $P < 10^{-6}$ is seen on Chr 1 (A). The haplotype block of six SNPs between rs48848476 and rs46020199 is associated with glomerular deposits. The region spanning 1 Mb on each site from this area includes the genes *Spata17*, *Gpatch2*, *Esrrg*, *Ush2a*, and *Kctd3* (B). doi:10.1371/journal.pone.0111308.g005

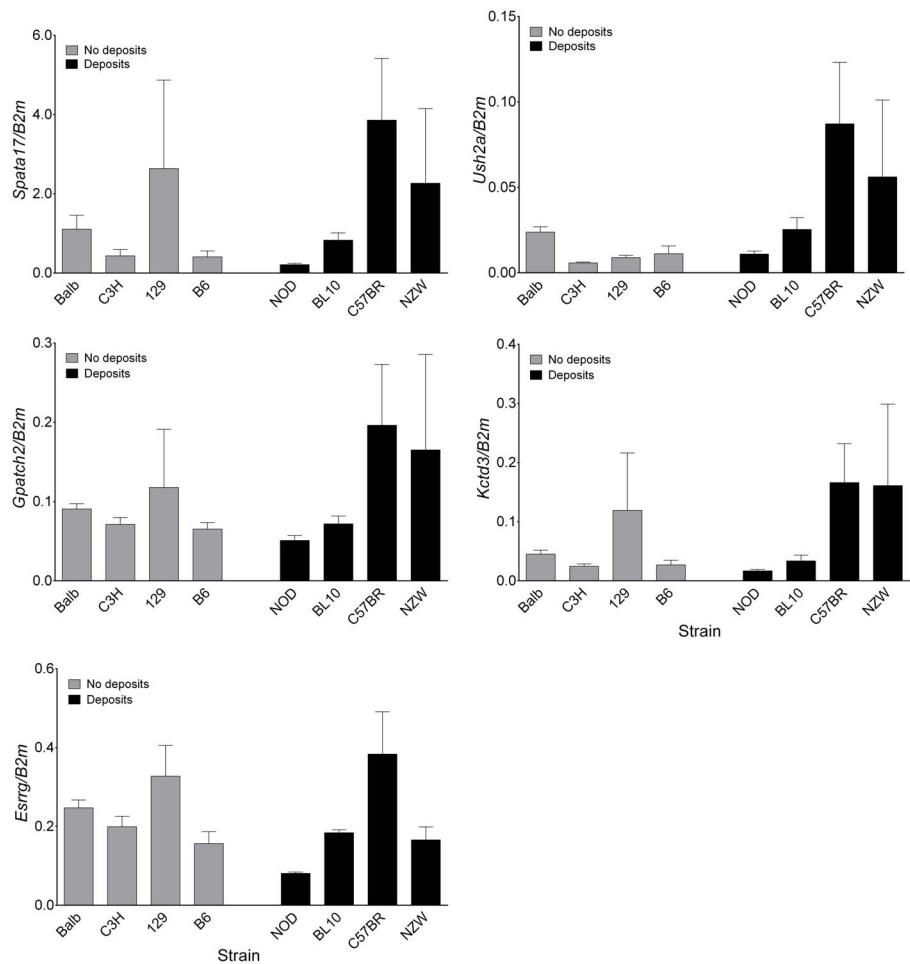

Figure 6. Expression levels of the five associated genes. Rt-PCR for *Spata17*, *Gpatch2*, *Esrrg*, *Ush2a*, and *Kctd3* ($n = 3-5$). The results represent the mean \pm SE. Comparing all animals (regardless of strain) with and without deposits using a t-test showed no significant difference for any of the genes. doi:10.1371/journal.pone.0111308.g006

genes involved in the age-related susceptibility for albuminuria and mesangial matrix expansion and indicated *Nalcn* as an important player in osmoregulation [29–31]. Performing haplotype association mapping we found a significant association between the intracapillary glomerular deposits and a 30-Kb haplotype block on Chr 1 within the *Esrrg* gene. The region spanning 1 Mb on each side of this haplotype block contains the genes *Spata17*, *Gpatch2*, *Esrrg*, *Ush2a* and *Kctd3*. Estrogen-related receptor gamma (*Esrrg*) is expressed in tissues with high metabolic activity like the heart and kidney and coupled to circadian clocks and metabolism [32,33]. It is considered an orphan nuclear receptor since an endogenous ligand is still unknown. *Esrrg* KO mice have cardiomyopathy, a cardiac conduction defect and kidney and urinary tract anomalies and die perinatally [34,35]. This nuclear receptor is an important regulator of mitochondrial biogenesis and lipid transport and metabolism [36,37]. Hepatic gene expression of *Esrrg* was upregulated 2.4-fold in a study on candidate genes that affect lipid and lipoprotein metabolism in response to fenofibrate treatment, interestingly the same treatment induced remission of lipoprotein glomerulopathy in patients with the apoE Kyoto mutation [15,37].

In an NZW-derived strain, similar loci (i.e. on Chr1 and *Esrrg*) were found to be associated with cGVHD susceptibility and increased CD4⁺ T cell intrinsic activation by decreased mitochondrial mass and alteration of mitochondrial function [38]. As a regulator of metabolism, *Esrrg* was proposed as an important player in regulating immune functions and autoimmunity.

Many of the former studies on glomerular deposits in mice suggest a role of the immune system in causing the evolution of deposits. Since aging is known to be associated with changes in the immune response, the glomerular deposits might be caused by age-related immune system changes, managed through metabolic changes by *Esrrg*.

The role of the other four associated genes in kidney function or lipid metabolism is unknown. KCTD3 is an uncharacterized member of the potassium channel tetramerization-domain containing protein family, widely expressed in brain, liver, heart and kidney. Recently it was shown that KCTD3 interacts with hyperpolarization-activated cyclic nucleotide-gated channel subunit 3 (HCN3) in mouse brain [39]. HCN3 is also expressed in the kidney, suggesting that KCTD3-HCN3 complexes may exist in the kidney [40]. It is also likely that KCTD3 function may extend beyond the regulation of HCN3. G patch domain containing 2 (*Gpatch2*) was shown to be overexpressed in a great majority of breast cancer cases, probably regulating a broad range of cellular

functions [41]. Spermatogenesis associated 17 (*Spata17*) is a testis expressed gene involved in spermatogenesis and the gene *USH2A* encodes for usherin, a basement membrane protein. *USH2A* mutation can cause Usher syndrome that results in hearing loss and retinitis pigmentosa.

In our study, we did not find a coding difference or a difference in expression of *Spata17*, *Gpatch2*, *Esrrg*, *Ush2a* and *Kctd3* between strains with and without glomerular deposits.

A possible explanation for that is that we used whole kidney tissue, while the differences might only be present in glomeruli or circulating T cells. Since there is a large variation between the strains positive for glomerular deposits, we looked at each strain individually showing a borderline significant negative correlation between the level of *Esrrg* and the number of deposits ($P = 0.07$) (data not shown). This indicates that a reduced *Esrrg* expression increases the deposit formation. Furthermore, from overexpression experiments in cell lines it is known that e.g. *Esrrg* message and protein levels are not tightly correlated, suggesting an important role for posttranscriptional regulation [38]. Therefore, it might be possible to find a difference in expression of target genes of *Esrrg*, very likely using different cofactors to dictate its function [36,42–44].

In conclusion, we describe intracapillary glomerular deposits strongly positive for apoE in several aged male mouse strains. Performing haplotype association mapping we revealed a significant association between this phenotype and a 30-Kb haplotype block on Chr 1 within the *Esrrg* gene. The 2 Mb region spanning this haplotype block includes the genes *Spata17*, *Gpatch2*, *Esrrg*, *Ush2a* and *Kctd3*. Although we did not find a coding or expression difference between the strains, Estrogen-related receptor gamma is known to be involved in lipid transport and metabolism, and possibly in regulating immune functions. The exact mechanism of the evolution of glomerular intracapillary deposits in aged mice needs to be elucidated.

Acknowledgments

The authors would like to thank Marian Bulthuis for her technical support and Prof M. Hesselink from the University of Maastricht for his advice on perilipin.

Author Contributions

Conceived and designed the experiments: HG GAN. Performed the experiments: GAN HS YH GS. Analyzed the data: YH HS MCRFD MABW JLH RK HG GAN. Contributed reagents/materials/analysis tools: RK HG JLH MABW PH GS. Wrote the paper: PH JLH RK HG MCRFD GAN.

References

- Percy CJ, Power D, Gobe GC (2008) Renal ageing: Changes in the cellular mechanism of energy metabolism and oxidant handling. *Nephrology* (Carlton) 13: 147–152.
- Schmitt R, Cantley LG (2008) The impact of aging on kidney repair. *Am J Physiol Renal Physiol* 294: F1265–72.
- Glasscock RJ, Rule AD. (2012) The implications of anatomical and functional changes of the aging kidney: With an emphasis on the glomeruli. *Kidney Int.*
- Boguski MS (2002) Comparative genomics: The mouse that roared. *Nature* 420: 515–516.
- Yuan R, Peters LL, Paigen B (2011) Mice as a mammalian model for research on the genetics of aging. *ILAR J* 52: 4–15.
- Tsaih SW, Korstanje R (2009) Haplotype association mapping in mice. *Methods Mol Biol* 573: 213–222.
- Yuan R, Tsaih SW, Petkova SB, Marin de Evsikova C, Xing S, et al. (2009) Aging in inbred strains of mice: Study design and interim report on median lifespans and circulating IGF1 levels. *Aging Cell* 8: 277–287.
- van Goor H, van der Horst ML, Atmosoerodjo J, Joles JA, van Tol A, et al. (1993) Renal apolipoproteins in nephrotic rats. *Am J Pathol* 142: 1804–1812.
- Kang HM, Zaiten NA, Wade CM, Kirby A, Heckerman D, et al. (2008) Efficient control of population structure in model organism association mapping. *Genetics* 178: 1709–1723.
- Yang H, Ding Y, Hutchins LN, Szatkiewicz J, Bell TA, et al. (2009) A customized and versatile high-density genotyping array for the mouse. *Nat Methods* 6: 663–666.
- Tsimihodimos V, Elisaf M (2011) Lipoprotein glomerulopathy. *Curr Opin Lipidol* 22: 262–269.
- Watanabe Y, Ozaki I, Yoshida F, Fukatsu A, Itoh Y, et al. (1989) A case of nephrotic syndrome with glomerular lipoprotein deposition with capillary ballooning and mesangiolysis. *Nephron* 51: 265–270.
- Saito T, Matsunaga A, Oikawa S (2006) Impact of lipoprotein glomerulopathy on the relationship between lipids and renal diseases. *Am J Kidney Dis* 47: 199–211.
- Saito T, Sato H, Kudo K, Oikawa S, Shibata T, et al. (1989) Lipoprotein glomerulopathy: Glomerular lipoprotein thrombi in a patient with hyperlipoproteinemia. *Am J Kidney Dis* 13: 148–153.
- Hu Z, Huang S, Wu Y, Liu Y, Liu X, et al. (2014) Hereditary features, treatment, and prognosis of the lipoprotein glomerulopathy in patients with the APOE kyoto mutation. *Kidney Int* 85: 416–424.

16. Watanabe Y, Itoh Y, Yoshida F, Koh N, Tamai H, et al. (1991) Unique glomerular lesion with spontaneous lipid deposition in glomerular capillary lumina in the NON strain of mice. *Nephron* 58: 210–218.
17. Ishigaki Y, Oikawa S, Suzuki T, Usui S, Magoori K, et al. (2000) Virus-mediated transduction of apolipoprotein E (ApoE)-sendai develops lipoprotein glomerulopathy in ApoE-deficient mice. *J Biol Chem* 275: 31269–31273.
18. Wen M, Segerer S, Dantas M, Brown PA, Hudkins KL, et al. (2002) Renal injury in apolipoprotein E-deficient mice. *Lab Invest* 82: 999–1006.
19. Ishimura A, Watanabe M, Nakashima H, Ito K, Miyake K, et al. (2009) Lipoprotein glomerulopathy induced by ApoE-sendai is different from glomerular lesions in aged apoE-deficient mice. *Clin Exp Nephrol* 13: 430–437.
20. Wilson KH, McIndoe RA, Eckenrode S, Morel L, Agarwal A, et al. (2005) Alterations of renal phenotype and gene expression profiles due to protein overload in NOD-related mouse strains. *BMC Nephrol* 6: 17.
21. Kanamaru Y, Nakao A, Shirato I, Okumura K, Ogawa H, et al. (2002) Chronic graft-versus-host autoimmune disease in fc receptor gamma chain-deficient mice results in lipoprotein glomerulopathy. *J Am Soc Nephrol* 13: 1527–1533.
22. Mochizuki S, Moriya T, Naganuma H, Narasaka T, Ueno Y, et al. (2001) Significance of fat stains in serial sections from epon-embedded tissue samples for electron microscopy in renal diseases. *Clin Exp Nephrol* 5: 240–245.
23. Keane WF, Kasiske BL, O'Donnell MP (1988) Lipids and progressive glomerulosclerosis. A model analogous to atherosclerosis. *Am J Nephrol* 8: 261–271.
24. Moorhead JF (1991) Lipids and progressive kidney disease. *Kidney Int Suppl* 31: S35–40.
25. Yorioka N, Nishida Y, Oda H, Watanabe T, Yamakido M (1999) Apolipoprotein E polymorphism in IgA nephropathy. *Nephron* 83: 246–249.
26. Mooyaart AL, Valk EJ, van Es LA, Bruijn JA, de Heer E, et al. (2011) Genetic associations in diabetic nephropathy: A meta-analysis. *Diabetologia* 54: 544–553.
27. Ellis D, Orchard TJ, Lombardozzi S, Yunis EJ, McCauley J, et al. (1995) Atypical hyperlipidemia and nephropathy associated with apolipoprotein E homozygosity. *J Am Soc Nephrol* 6: 1170–1177.
28. Eto M, Saito M, Okada M, Kume Y, Kawasaki F, et al. (2002) Apolipoprotein E genetic polymorphism, remnant lipoproteins, and nephropathy in type 2 diabetic patients. *Am J Kidney Dis* 40: 243–251.
29. Tsaih SW, Pezzolesi MG, Yuan R, Warram JH, Krolewski AS, et al. (2010) Genetic analysis of albuminuria in aging mice and concordance with loci for human diabetic nephropathy found in a genome-wide association scan. *Kidney Int* 77: 201–210.
30. Noordmans GA, Caputo CR, Huang Y, Sheehan SM, Bulthuis M, et al. (2013) Genetic analysis of mesangial matrix expansion in aging mice and identification of Far2 as a candidate gene. *J Am Soc Nephrol*.
31. Sinke AP, Caputo C, Tsaih SW, Yuan R, Ren D, et al. (2011) Genetic analysis of mouse strains with variable serum sodium concentrations identifies the nalcn sodium channel as a novel player in osmoregulation. *Physiol Genomics* 43: 265–270.
32. Giguere V (2008) Transcriptional control of energy homeostasis by the estrogen-related receptors. *Endocr Rev* 29: 677–696.
33. Bookout AL, Jeong Y, Downes M, Yu RT, Evans RM, et al. (2006) Anatomical profiling of nuclear receptor expression reveals a hierarchical transcriptional network. *Cell* 126: 789–799.
34. Alaynick WA, Kondo RP, Xie W, He W, Dufour CR, et al. (2007) ERRgamma directs and maintains the transition to oxidative metabolism in the postnatal heart. *Cell Metab* 6: 13–24.
35. Berry R, Harewood L, Pei L, Fisher M, Brownstein D, et al. (2011) Esrrg functions in early branch generation of the ureteric bud and is essential for normal development of the renal papilla. *Hum Mol Genet* 20: 917–926.
36. Kim DK, Kim JR, Koh M, Kim YD, Lee JM, et al. (2011) Estrogen-related receptor gamma (ERRgamma) is a novel transcriptional regulator of phosphatidic acid phosphatase, LIPIN1, and inhibits hepatic insulin signaling. *J Biol Chem* 286: 38035–38042.
37. Sanoudou D, Duka A, Drosatos K, Hayes KC, Zannis VI (2010) Role of esrrg in the fibrin-mediated regulation of lipid metabolism genes in human ApoA-I transgenic mice. *Pharmacogenomics J* 10: 165–179.
38. Perry DJ, Yin Y, Telarico T, Baker HV, Dozmorov I, et al. (2012) Murine lupus susceptibility locus Sle1c2 mediates CD4+ T cell activation and maps to estrogen-related receptor gamma. *J Immunol* 189: 793–803.
39. Cao-Ehlker X, Zong X, Hammelmann V, Gruner C, Fenske S, et al. (2013) Up-regulation of hyperpolarization-activated cyclic nucleotide-gated channel 3 (HCN3) by specific interaction with K+ channel tetramerization domain-containing protein 3 (KCTD3). *J Biol Chem* 288: 7580–7589.
40. Hurtado R, Bub G, Herzlinger D (2010) The pelvis-kidney junction contains HCN3, a hyperpolarization-activated cation channel that triggers ureter peristalsis. *Kidney Int* 77: 500–508.
41. Lin ML, Fukukawa C, Park JH, Naito K, Kijima K, et al. (2009) Involvement of G-patch domain containing 2 overexpression in breast carcinogenesis. *Cancer Sci* 100: 1443–1450.
42. Misra J, Chanda D, Kim DK, Cho SR, Koo SH, et al. (2014) Orphan nuclear receptor errgamma induces C-reactive protein gene expression through induction of ER-bound bzip transmembrane transcription factor CREBH. *PLoS One* 9: e86342.
43. Misra J, Kim DK, Choi W, Koo SH, Lee CH, et al. (2013) Transcriptional cross talk between orphan nuclear receptor ERRgamma and transmembrane transcription factor ATF6alpha coordinates endoplasmic reticulum stress response. *Nucleic Acids Res* 41: 6960–6974.
44. Kim DK, Ryu D, Koh M, Lee MW, Lim D, et al. (2012) Orphan nuclear receptor estrogen-related receptor gamma (ERRgamma) is key regulator of hepatic gluconeogenesis. *J Biol Chem* 287: 21628–21639.