

University of Groningen

F-18-FDG PET as a Routine Posttreatment Surveillance Tool in Oral and Oropharyngeal Squamous Cell Carcinoma

Krabbe, Christiaan A.; Pruim, Jan; Dijkstra, Pieter U.; Balink, Hans; van der Laan, Bernard F.; de Visscher, Jan G.; Roodenburg, Jan L.

Published in:
Journal of Nuclear Medicine

DOI:
[10.2967/jnumed.109.065300](https://doi.org/10.2967/jnumed.109.065300)

IMPORTANT NOTE: You are advised to consult the publisher's version (publisher's PDF) if you wish to cite from it. Please check the document version below.

Document Version
Publisher's PDF, also known as Version of record

Publication date:
2009

[Link to publication in University of Groningen/UMCG research database](#)

Citation for published version (APA):

Krabbe, C. A., Pruim, J., Dijkstra, P. U., Balink, H., van der Laan, B. F., de Visscher, J. G., & Roodenburg, J. L. (2009). F-18-FDG PET as a Routine Posttreatment Surveillance Tool in Oral and Oropharyngeal Squamous Cell Carcinoma: A Prospective Study. *Journal of Nuclear Medicine*, 50(12), 1940-1947.
<https://doi.org/10.2967/jnumed.109.065300>

Copyright

Other than for strictly personal use, it is not permitted to download or to forward/distribute the text or part of it without the consent of the author(s) and/or copyright holder(s), unless the work is under an open content license (like Creative Commons).

The publication may also be distributed here under the terms of Article 25fa of the Dutch Copyright Act, indicated by the "Taverne" license. More information can be found on the University of Groningen website: <https://www.rug.nl/library/open-access/self-archiving-pure/taverne-amendment>.

Take-down policy

If you believe that this document breaches copyright please contact us providing details, and we will remove access to the work immediately and investigate your claim.

Downloaded from the University of Groningen/UMCG research database (Pure): <http://www.rug.nl/research/portal>. For technical reasons the number of authors shown on this cover page is limited to 10 maximum.

¹⁸F-FDG PET as a Routine Posttreatment Surveillance Tool in Oral and Oropharyngeal Squamous Cell Carcinoma: A Prospective Study

Christiaan A. Krabbe¹, Jan Pruim², Pieter U. Dijkstra^{1,3,4}, Hans Balink⁵, Bernard F. van der Laan⁶, Jan G. de Visscher⁷, and Jan L. Roodenburg¹

¹Department of Oral and Maxillofacial Surgery, University Medical Center Groningen, Groningen, The Netherlands; ²Department of Nuclear Medicine and Molecular Imaging, University Medical Center Groningen, Groningen, The Netherlands; ³Center for Rehabilitation, University Medical Center, Groningen, Groningen, The Netherlands; ⁴School for Health Research, University Medical Center, Groningen, Groningen, The Netherlands; ⁵Department of Nuclear Medicine, Medical Center Leeuwarden, Leeuwarden, The Netherlands; ⁶Department Otorhinolaryngology, University Medical Center Groningen, Groningen, The Netherlands; and ⁷Department of Oral and Maxillofacial Surgery, Medical Center Leeuwarden, Leeuwarden, The Netherlands

The purpose of this study was to evaluate the role and timing of serial ¹⁸F-FDG PET scans as routine surveillance for detecting early locoregional recurrence, distant metastases, and second primary tumors in patients treated for advanced squamous cell carcinoma (SCC) in the oral cavity or oropharynx during the first year after completion of their curative treatment. **Methods:** Forty-eight consecutive patients with SCC in the oral cavity or oropharynx were included after completing their initial therapy with curative intent. Prospective follow-up of the participants was 2-fold: regular follow-up (history and physical examination) and serial ¹⁸F-FDG PET scans. Patients underwent standard follow-up and ¹⁸F-FDG PET at 3, 6, 9, and 12 mo after initial treatment. Findings were validated by histopathology or 18 mo of clinical follow-up and imaging after initial treatment. **Results:** Incidence of recurrences and second primary tumors was 27% and 10%, respectively. ¹⁸F-FDG PET was significantly ($P = 0.035$) more often in agreement with the gold standard than was regular follow-up. ¹⁸F-FDG PET showed a sensitivity, specificity, positive predictive value, and negative predictive value of 100%, 43%, 51%, and 100%, respectively. For regular follow-up, these values were 0%, 60%, 0%, and 50%, respectively. ¹⁸F-FDG PET accounted for a change in diagnostics or treatment in 63% of the patients and regular follow-up in 25% of the patients. Sensitivity and specificity of ¹⁸F-FDG PET were both irrespective of timing of ¹⁸F-FDG PET. For the 3- and 6-mo posttherapy results combined, ¹⁸F-FDG PET detected malignancy in 16 of the 18 patients. **Conclusion:** ¹⁸F-FDG PET is a suitable routine posttreatment surveillance tool in oral and oropharyngeal SCC patients and detects malignancy before clinical suggestion by the regular follow-up arises. The best timing of a systematic ¹⁸F-FDG PET scan is between 3 and 6 mo after treatment.

Key Words: positron emission tomography; squamous cell carcinoma; head and neck cancer; fluorodeoxyglucose; recurrence

J Nucl Med 2009; 50:1940–1947

DOI: 10.2967/jnumed.109.065300

Despite aggressive combined-modality treatment regimens with curative intent (surgery or radiotherapy or chemotherapy), the locoregional recurrence rate in advanced head and neck squamous cell carcinoma (HNSCC) remains high, up to 45% of the patients (1). Most recurrences occur within the first 2 y after treatment (2). The initial stage of the tumor has been shown to affect the recurrence rate, with stages III and IV having an increased recurrence risk as compared with stages I and II (3). Distant metastases are less frequently occurring, but nevertheless they are reported in approximately 5%–10% of the HNSCC patients. Oropharyngeal squamous cell carcinoma (SCC) more regularly gives rise to distant metastases than SCC from the oral cavity (4). In addition, the risk of a new primary cancer developing in these patients is significantly increased and increases with time (5,6).

In the cases for which tumor recurrence is identified, it is often beyond the stage of salvation. Curative salvage treatment of recurrences and treatment of second primary tumors are possible only if lesions are small and the salvage treatment that is needed is not limited by the earlier performed therapy. Early recognition of recurrent disease and second primary tumors during thorough follow up may allow early salvage treatment and may potentially confer a survival advantage (7).

Effective posttreatment surveillance of HNSCC recurrence is a diagnostic challenge. Postoperative and post-

Received Apr. 26, 2009; revision accepted Aug. 17, 2009.

For correspondence or reprints contact: Christiaan A. Krabbe, Department of Oral and Maxillofacial Surgery, University Medical Center Groningen, P.O. Box 30.001, 9700 RB Groningen, The Netherlands.

E-mail: c.a.krabbe@kchir.umcg.nl

COPYRIGHT © 2009 by the Society of Nuclear Medicine, Inc.

radiation changes in the normal tissues may obscure the early detection of recurrence, when conventional follow-up approaches such as clinical assessment, CT, MRI, and endoscopic examination are applied. ^{18}F -FDG PET offers a tool that enables the early detection of HNSCC recurrences. ^{18}F -FDG PET can distinguish recurrent HNSCC from posttreatment changes and is more effective in detecting recurrent tumors than physical examination, CT, or MRI (8–13). However, in most of these studies, the objective was to assess the ability of ^{18}F -FDG PET to visualize a recurrence that was clinically already highly suspected.

^{18}F -FDG PET as a sequential diagnostic tool, independent of whether recurrence is suggested, has been investigated to limited extent. Most of the studies available evaluated the ability of ^{18}F -FDG PET to assess the response of the primary tumor and nodal metastases to radiotherapy or chemotherapy within 2 mo after therapy (14–18). The impact of ^{18}F -FDG PET on subsequent management may be different when searching for cancer recurrence rather than for tumor response. Currently, no consensus exists regarding interval and frequency of PET scans for surveillance of recurrence in HNSCC in subclinical patients after treatment.

The purpose of this study was to evaluate the role and timing of ^{18}F -FDG PET scans as a routine surveillance tool for detecting early tumor recurrence, distant metastases, and second primary tumors in patients treated for advanced SCC in the oral cavity or oropharynx after completion of their curative treatment.

MATERIALS AND METHODS

Patients

This prospective study was conducted at the University Medical Center Groningen and the Medical Center Leeuwarden, The Netherlands. Consecutive patients who had been treated curatively for an advanced (stage III and IV) SCC of the oral cavity or oropharynx were included after completion of their treatment (T0). The patients had to complete a follow-up of at least 18 mo after T0. Not eligible for inclusion were patients treated with palliative intent or without control of disease after treatment.

The study was conducted according to the Dutch Medical Research Involving Human Subjects Act, after approval by the Institutional Review Boards of the participating hospitals. All patients gave written informed consent to participate in the study.

Follow-up Protocol

The study was set up as a nonrandomized paired design. Patients served as their own control (i.e., comparison of PET screening [test] vs. results of regular follow-up [control]). After the patient completed initial therapy, the follow-up of the participant was 2-fold: regular follow-up and serial ^{18}F -FDG PET.

The regular follow-up consisted of history and physical examination at 3-mo intervals at the outpatient department (OPD). The examination included inspection or palpation of all anatomic subsites of the head and neck and an examination of internal structures. Earlier visits to the OPD than scheduled, because of patients' complaints, were considered as a part of the

regular follow-up. The outcome of regular follow-up was considered positive on the basis of symptoms or physical signs suggestive of a recurrence or second primary tumor during clinical examination. The clinician had to note if recurrence was suggested. During this assessment, the clinician was unaware of the outcome of the current ^{18}F -FDG PET results.

Besides this regular follow-up, all patients underwent serial ^{18}F -FDG PET investigations at set times (3, 6, 9, and 12 mo) after the completion of initial therapy. ^{18}F -FDG PET was planned on the same day as regular follow-up visits to the OPD.

In the case of negative results of the regular follow-up and serial ^{18}F -FDG PET, no action was planned and a standard follow-up protocol was continued. The study finished 18 mo after T0, leaving a 6-mo observation time after the last PET study.

When local and regional recurrences, distant metastasis, or a second primary tumor were suggested by either regular follow-up or ^{18}F -FDG PET, specific additional diagnostics were performed for confirmation, such as CT, endoscopy, biopsy, cytology, or ultrasound. For any suggestion outside the head and neck area, the patient was referred to the evaluation consultant of the relevant specialty. If a recurrence or a second primary tumor was confirmed by the additional diagnostics, patients were scheduled for palliative or curative therapy.

The outcome of either biopsy or additional diagnostic procedures was the gold standard to compare with positive results of regular follow-up or a ^{18}F -FDG PET scan.

^{18}F -FDG PET Acquisition and Interpretation

All patients had to fast for at least 5 h before undergoing ^{18}F -FDG PET. ^{18}F -FDG was administered intravenously (4–5 MBq/kg). After an uptake period of 90 min, PET emission data were acquired from halfway up the femur to the skull base. Two devices were used: an ECAT EXACT HR + scanner (Siemens CTI), which acquires 63 planes over 15.5 cm, and a Biograph 6 PET/CT scanner (Siemens), which acquires 81 planes over 16.2 cm. The measured resolution of both systems is 4–5 mm in full width at half maximum transaxially in the center of the field of view. On both systems, attenuation-corrected images were obtained, either from low-dose CT data or from a $^{68}\text{Ge}/^{68}\text{Ga}$ ring source. CT images were used for attenuation correction only.

Two nuclear medicine physicians, both experienced in PET, visually evaluated all PET images independently. They were unaware of the findings of the current regular follow-up.

In the case of a second, third, or fourth scan, the nuclear medicine physicians had access to all available clinical data at the time of previous scans, including the results of the previous regular follow-up and of morphologic imaging but not of the regular follow-up at the time of the current scan. The level of confidence in image interpretation was graded using a 5-point grading system (0, definitely no tumor; 1, probably no tumor; 2, equivocal; 3, probably tumor; and 4, definite tumor). On a case record form, the results of each scan were divided into 3 regions: primary, neck, and distant. In the final analysis, grades 2, 3, and 4 were considered positive. In the case of discrepancies, consensus was aimed for. If no consensus could be reached, a third independent nuclear medicine physician made the final assessment.

Impact of PET on Patient Management

If a recurrence or second primary tumor was suggested by regular follow-up or ^{18}F -FDG PET, or both, a new diagnostic strategy was applied to the patient. The extent to which ^{18}F -FDG

PET and regular follow-up led to changes in management was compared. If the recurrence or second primary could be confirmed within the study period, the change in management was considered to have been appropriate; otherwise, it was considered to have been superfluous.

The number of detected recurrences or second primary tumors by ^{18}F -FDG PET and the regular follow-up were compared and treatment strategies were assessed.

Statistics

A sample size of 40 patients was initially planned. It was estimated that 40% of the patients would have recurrences or second primary tumors. Assuming that ^{18}F -FDG PET had a sensitivity of 80% or 90%, the corresponding 95% confidence intervals would be 57%–93% or 71%–99%, respectively. Drop-out was estimated at 20% of all included patients; consequently, 48 patients were required.

Sensitivity, specificity, and negative and positive predictive value of ^{18}F -FDG PET and regular follow-up were calculated on the basis of comparison with the gold standard or with a minimal 6-mo relapse-free time after PET 4 (which refers to PET performed at 12 mo after therapy) with no evidence of malignancy.

Calculations were performed at patient level and scan level for each of the 3 regions separately. The diagnostic value of ^{18}F -FDG PET was compared with that of regular follow-up. At the patient level, comparison was performed by means of the McNemar test. Confidence intervals (95%) of the difference in outcomes were calculated using confidence interval analysis. Proportional observer agreement and Cohen κ were calculated between the nuclear medicine physicians.

RESULTS

Patient Characteristics

Between February 2006 and May 2007, 48 patients were enrolled in the study. All patients (32 men, 16 women) were available for data analysis. Their mean age was 59.9 ± 9.7 y. Tumor characteristics and treatment modalities are listed in Table 1. A reconstruction was performed in 21 patients: split-thickness skin grafts, 8; free radial forearm flaps, 7; free fibula flaps, 5; and pectoralis major flap, 1.

Locoregional recurrences, distant metastases, or a second primary tumor after a median follow-up of 7.2 mo (interquartile range, 4.8–13.2) developed in 18 patients (Table 2). During the study, 16 patients died after a median period of 1.6 y (interquartile range, 0.7–1.9 y) after treatment; 15 deaths were due to malignancy, and 1 was due to cardiac arrest.

^{18}F -FDG PET Findings

Patient Level. Serial ^{18}F -FDG PET identified all recurrences, distant metastases, or second primary tumors that occurred within the observation period of 18 mo. The regular follow-up detected none at the particular time point yet (Table 2). ^{18}F -FDG PET results were false-positive in 19 patients on 1 or more occasions. Regular follow-up results were false-positive in 12 patients. In 5 of these patients, ^{18}F -FDG PET results were also false-positive. The difference between ^{18}F -FDG PET and regular follow-up is significant ($P = 0.035$). Table 3 summarizes the diagnostic

TABLE 1. Tumor and Treatment Characteristics of Study Population

Characteristic	n
Primary tumor site	
Oral cavity	34
Oropharynx	14
T classification	
T1	3
T2	17
T3	11
T4	17
N classification	
N0	11
N1	13
N2a	2
N2b	13
N2c	9
Stage	
III	16
IV	32
Therapy	
Surgery	5
Radiotherapy	5
Surgery and radiotherapy	33
Chemoradiation	5

properties of ^{18}F -FDG PET and regular follow-up. In 10 of 18 patients with a true-positive PET result, diagnostic modalities were capable of confirming the disease directly. In 8 patients, it took at least 3 mo to confirm the diagnosis (Table 2; Fig. 1).

Scan Level. In the follow-up period of the study population, 156 scans were performed. All 48 patients underwent a PET scan 3 mo after treatment, 40 patients after 6 mo, 35 patients after 9 mo, and 33 patients after 12 mo.

In Table 4, the diagnostic properties of the serial ^{18}F -FDG PET scans are shown. Overall, ^{18}F -FDG PET showed a high sensitivity and a high negative predictive value. Because of substantial false-positive results, specificity and positive predictive value were considerably lower. Between different anatomic sites (head, neck, and distant), no significant differences were found.

The 35 ^{18}F -FDG PET scans that were rated false-positive showed a false-positive hot spot at 38 anatomic sites, 20 of which were local, 6 were regional, 6 were distant, 2 were both local and distant, and 1 was both regional and distant. In addition to these 35 false-positive scans, 1 patient underwent 2 scans, with a true-positive spot in the oropharynx but also a false-positive result for the lung due to an encapsulated fungal infection. Consequently, thirty-seven ^{18}F -FDG PET scans showed 40 false-positive results. In 24 of the 40 (60%) false-positive results, clear (nonmalignant) anatomic substrates, of which the nuclear physicians were not aware at the time of their analysis because clinical data was masked and CT data were not used, were present (Table 5). Correcting for this effect improved specificity and positive predictive value greatly, as shown in Table 4 (data given in parentheses). In 9

TABLE 2. Characteristics of Recurrences, Distant Metastases, and Second Primary Tumors That Developed in Study Population After Treatment

Patient no.	Original tumor site	TN stage	Initial therapy	Malignancy after treatment	Site of malignancy	¹⁸ F-FDG PET detection*	Confirmation diagnosis†	Interval between ¹⁸ F-FDG PET and confirmation‡	Treatment
1	OC	T4N2c	CR	Recurrence	Local	1	Histopathology	Direct	Salvage surgery
2	OC	T4N0	SR	Recurrence	Local	1	Histopathology	Direct	Palliative
3	OP	T4N2c	CR	Recurrence	Local	1	Histopathology	Direct	Palliative radiation
4	OP	T2N2b	R	Recurrence	Local	1	Histopathology	Direct	PDT
5	OC	T3N2b	SR	Recurrence	Local, pelvic bone	1	Histopathology, MRI	Direct	Palliative
6	OP	T3N0	SR	Recurrence	Local	1, 2, 4	Histopathology	9	Palliative
7	OC	T2N2b	SR	Recurrence	Local, neck	1, 2	Histopathology, USFNAC	3	Palliative
8	OC	T1N2b	SR	Recurrence	Neck	1, 2	USFNAC	3	Salvage surgery/radiation
9	OP	T4N2b	SR	Recurrence	Local, neck, lung	1	CT	Direct	Palliative
10	OP	T4N2c	CR	Recurrence	Local, neck, lung	1	CT	Direct	Palliative
11	OC	T4N2c	SR	Recurrence	Local, lung, kidney	1, 2, 3, 4	CT, USFNAC	9	Palliative
12	OP	T2N2c	R	Recurrence	Lung/esophagus	2, 3, 4	Histopathology, CT	18	Palliative
13	OC	T4N1	CR	Recurrence	Lung	1	CT	Direct	Palliative
14	OC	T4N0	SR	Second PMT	Esophagus	1, 2	Histopathology	3	Palliative
15	OC	T4N2c	SR	Second PMT	Lung T4N0	3	Histopathology	Direct	Lobectomy
16	OC	T4N0	SR	Second PMT	Lung T3N0	2, 3	Histopathology	3	Lobectomy
17	OC	T3N1	SR	Second PMT	Lung T1N0	4	Histopathology	Direct	Lobectomy
18	OC	T3N0	SR	Second PMT	Lung T1N0	1, 2	Histopathology	3	Lobectomy

*PET 1, 2, 3, and 4 refer to PET performed at 3, 6, 9, and 12 mo after therapy, respectively.

†Diagnosis of recurrence or second primary tumor was based on histopathology, or if histopathology was not available, on clinical follow-up and imaging.

‡Time of diagnosis confirmation in months after first suggestion by PET return. For patient 6, PET 3 was cancelled because of rehabilitation after lobectomy, and for patient 11, PET 4 also detected carcinoma of kidney.

OC = oral cavity; CR = chemoradiation; SR = combination of surgery and radiotherapy; OP = oropharynx; R = radiotherapy; PDT = photodynamic therapy; USFNAC = ultrasound-guided fine-needle aspiration cytology; PMT = primary tumor.

patients, the false-positive results had resolved on the next ¹⁸F-FDG PET scans. For the remaining false-positive scan results, the false-positive hot spots were present on 2 scans minimally. Three patients showed false-positive hot spots in all 4 scans (Fig. 2), 2 of which were located locoregionally and 1 in the lung.

Proportional observer agreement for detecting malignancy was 0.88, and Cohen κ was 0.75. Per anatomic site, agreement and Cohen κ were 0.87 and 0.65, 0.92 and 0.56, and 0.90 and 0.69, respectively, for the primary site, neck, and distant sites.

Impact of ¹⁸F-FDG PET. At the patient level, ¹⁸F-FDG PET induced changes in diagnostic procedures or treatment in 63% of the patients, whereas regular follow-up did in 25%. However, the change by ¹⁸F-FDG PET or regular follow-up led in 40% and 100% to superfluous diagnostic procedures, respectively—that is, procedures that were performed because of a false-positive result.

In all 18 patients with recurrences or second primary tumors, additional diagnostic procedures for confirmation were initiated by ¹⁸F-FDG PET; the regular follow-up initiated none. Seven of the 18 patients (39%) received

a curative salvage treatment. Three of these 7 patients died (mean \pm SD, 9.5 \pm 2.4 mo) after salvage treatment, because of recurrences; 4 are still alive, without signs of malignancy. The other 11 patients received palliative treatment (Table 2).

In 2 patients, ¹⁸F-FDG PET led to overtreatment: in 1 patient, lung cancer was suggested by ¹⁸F-FDG PET and was confirmed by CT. This patient underwent a lobectomy, but histopathology showed an encapsulated fungal infection. The other patient underwent a neck dissection because of a wrong localization of a local recurrence by ¹⁸F-FDG PET.

Timing of ¹⁸F-FDG PET Scans. Table 6 shows ¹⁸F-FDG PET performances at each time (3, 6, 9, and 12 mo after treatment). Diagnostic properties did not show significant differences among the scans. In 14 of the 18 patients (78%) with disease detected by serial ¹⁸F-FDG PET, the disease was recognized on the 3-mo posttreatment scan. Eight were confirmed by additional diagnostic procedures at that time, and 6 patients needed 1 or more diagnostic procedures after PET scans and additional diagnostic procedures to confirm the diagnosis. ¹⁸F-FDG PET 3 and 6 mo after therapy detected malignancy in 16 of the 18 patients, including all

TABLE 3. ^{18}F -FDG PET and Regular Follow-up Performances at Patient Level

Modality	TP	FN	TN	FP	Sensitivity	Specificity	PPV	NPV	Accuracy
^{18}F -FDG PET	18*	—	13	17	100% [†]	43%	51% [†]	100% [†]	65% [†]
Regular follow-up	—	18	18	12	0%	60%	—	50%	38%

*In 2 patients, ^{18}F -FDG PET showed both true- and false-positive results.

[†]Significant difference between ^{18}F -FDG PET and regular follow-up using 95% confidence interval analysis.

TP = true-positive; FN = false-negative; TN = true-negative; FP = false-positive; PPV = positive predictive value; NPV = negative predictive value.

recurrences. ^{18}F -FDG PET results 9 and 12 mo after treatment were in most patients a confirmation of malignancy detected by previously performed PET scans.

DISCUSSION

There is a high risk that recurrences, distant metastases, and second primary tumors will develop in patients treated for advanced HNSCC of the oral cavity and oropharynx and will compromise their survival. In the current study, a recurrence rate (local, regional, and distant) of 27% (13 patients) was shown. In 5 patients (10%), a second primary tumor developed. Early identification may allow early treatment with curative intent and may potentially confer a survival advantage (7). We could prove, because of the paired design of the current study, that ^{18}F -FDG PET detects malignancy before clinical suggestion by the regular follow-up occurs during the 1-y follow-up of patients treated for SCC of the oral cavity or oropharynx. Moreover, none of the recurrences and simultaneous second primary tumors was detected by the regular follow-up, and all were detected by ^{18}F -FDG PET.

Currently, there is no consensus regarding the interval and frequency of ^{18}F -FDG PET scans in the follow-up of HNSCC patients. There were several reasons why we chose to perform the first ^{18}F -FDG PET study at 3 mo after treatment. ^{18}F -FDG PET performed within 10 wk after radiation or chemoradiation has been associated with high rates of false-negative findings due to a time period of decreased ^{18}F -FDG uptake after chemoradiation, despite the ongoing presence of viable tumor cells (19). False-positive findings, which are attributed to nonspecific mucosal changes due to chemoradiation, are also associated with ^{18}F -FDG PET performed too early after treatment

(20). In addition, the efficacy of chemoradiotherapy (the tumor-kill phenomenon) cannot be fully assessed for at least 8–10 wk after completing chemoradiation. When ^{18}F -FDG PET is performed within 2 mo after treatment, the indication is to evaluate the response to chemoradiation rather than search for recurrences. Moreover, locoregional recurrences, after combined therapeutic modalities including conservative surgery, usually occur later. ^{18}F -FDG PET performed as a sequential investigation 4 mo after treatment, independent of whether recurrence is suggested, showed high accuracy (12,14,21,22). However, recurrences could also be apparent clinically or radiographically at the time of PET. Performing the first sequential PET study at 3 mo after treatment resulted in a high sensitivity and detection rate before other clinical indications were apparent. Similarly, the negative predictive value of ^{18}F -FDG PET was high, in accordance with other studies in which ^{18}F -FDG PET was performed at 12 wk or more after therapy, encouraging an early onset of reconstruction if indicated in case of negative scan findings (23,24).

Few systematic prospective studies have been conducted in which the use of repeated routine posttreatment ^{18}F -FDG PET in a heterogeneous group of HNSCC patients was tested (14,21,25). Because of the study design of repeating scans (every 3 mo), we were able to investigate efficacy and optimum timing of posttreatment ^{18}F -FDG PET scans. Sensitivity and specificity of ^{18}F -FDG PET were not dependent on timing in the 3- to 12-mo posttreatment surveillance (Table 6). ^{18}F -FDG PET at 3 mo detected all recurrences except 1 (Table 2) and induced the greatest change in nonsuperfluous diagnostic strategy. PET 1 and 2 detected malignancy in 16 of the 18 patients and thus, ^{18}F -FDG PET performed at 3–6 mo after therapy, in accordance

FIGURE 1. Transaxial ^{18}F -FDG PET/CT images of recurrence with contralateral cervical metastasis. (A) A 3-mo posttreatment ^{18}F -FDG PET image suggestive of local recurrence, not confirmed by physical examination, biopsy, and ultrasound. (B) A 6-mo posttreatment ^{18}F -FDG PET image showing increased ^{18}F -FDG uptake and additional contralateral ^{18}F -FDG focus, confirmed by CT.

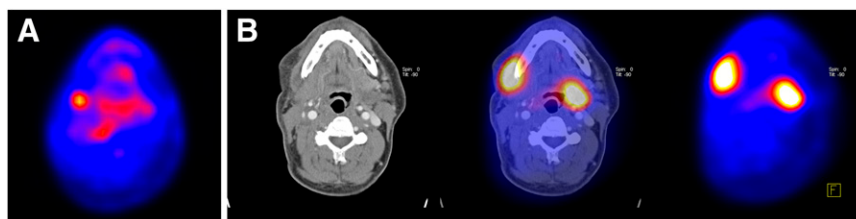

TABLE 4. Accuracy of 156 Serial ^{18}F -FDG PET Scans in Detecting Persistent, Recurrent, or Metastatic HNSCC Overall and at Different Anatomic Sites

Area	TP	FN	TN	FP	Sensitivity	Specificity	PPV	NPV	Accuracy
All regions	30 (50)	1	90	35 (15)	97% (98%)	72% (86%)	46% (77%)	99% (99%)	77% (90%)
Head	16 (32)	—	118	22 (6)	100% (100%)	84% (95%)	42% (84%)	100% (100%)	86% (96%)
Neck	7 (8)	—	142	7 (6)	100% (100%)	95% (96%)	50% (57%)	100% (100%)	96% (96%)
Distant	16 (23)	1	128	11 (4)	94% (96%)	92% (97%)	60% (85%)	99% (99%)	92% (97%)

In parentheses are false-positive results with known pathologic substrates other than malignancy, such as mucositis or fractures, that were counted as true-positive.

TP = true-positive; FN = false-negative; TN = true-negative; FP = false-positive; PPV = positive predictive value; NPV = negative predictive value.

with the findings of a retrospective study by Lee et al. (26), was the best timing for imaging after treatment. In 2 studies, systematic ^{18}F -FDG PET/CT showed a high accuracy at 12 mo after treatment (27,28). However, the authors suggested a higher impact of ^{18}F -FDG PET at 6 mo after treatment, because the ^{18}F -FDG PET at 12 mo after treatment had significantly less impact than did earlier performed ^{18}F -FDG PET motivated by clinical suspicion (27). Their suggestion was indeed proven by our results. Another study performed routinely ^{18}F -FDG PET/CT about 12 mo after therapy, but with a large SD (positive PET/CT and negative PET/CT results, 10.7 ± 4.7 and 12.3 ± 4.1 mo, respectively) (28).

What is unclear is whether a follow-up ^{18}F -FDG PET scan after a previous systematic ^{18}F -FDG PET scan is indicated and which time interval has to be used. A retrospective study on timing of ^{18}F -FDG PET suggested that locoregional recurrences are unlikely for at least 1 y after initial negative ^{18}F -FDG PET scans (26). Although the impact of a second ^{18}F -FDG PET scan would be significantly less than that of the first systematic ^{18}F -FDG PET scan, it might be appropriate to perform a second PET scan 1 y after the first systematic ^{18}F -FDG PET scan, knowing that in our study 3 second primary

tumors and 1 recurrence not detected by the first ^{18}F -FDG PET scan would have been detected at that time point.

A limitation of ^{18}F -FDG PET was its low specificity and positive predictive value. For reasons of screening, a high false-positive risk is more easily accepted as long as sensitivity approaches 100% and false-positive results do not increase the risk of patient morbidity. ^{18}F -FDG PET seems to fulfill these criteria in the current study. Many false-positive scans were related to distinct pathologic lesions other than SCC (Table 5) and in fact were recognized by clinical assessment or other imaging techniques (but were unavailable to the nuclear physician because of the design of the study). However, discrimination between ^{18}F -FDG uptake caused by SCC or by other pathologic lesions is impossible for nuclear medicine physicians unaware of clinical information, and malignancy will be suspected first until proven otherwise. Paradoxically, patients treated for advanced SCC are at high risk for high ^{18}F -FDG uptake both by SCC and by nonneoplastic causes such as mucositis and osteoradionecrosis. In this respect, PET/CT could reduce false-positive results, as it allows direct correlation of ^{18}F -FDG uptake with anatomic structures. PET/CT improves the ability to localize lesions, decreasing the risk of sampling errors (28–30). Moreover, anatomic imaging is required to determine which anatomic structures are involved and to recognize crucial tumor characteristics such as perineural spread, which is related to a poor prognosis and may alter treatment strategies (31). Because of the use of 2 different PET cameras in this study, anatomic information was ignored at first to get a uniform analysis of the study population. Otherwise, a bias could not be excluded because of possible differences in performances between PET/CT and PET fused with separate CT or MRI.

High focal ^{18}F -FDG uptake without a correlating anatomic substrate raises a diagnostic dilemma. In 8 of the 18 patients with true pathologic ^{18}F -FDG uptake, conventional work-up was not able to confirm the ^{18}F -FDG PET findings until 3–12 mo later (Table 2; Fig. 1). In contrast, there were also patients with persistent unexplained ^{18}F -FDG uptake in subsequent scans that was never confirmed (Fig. 2). Therefore, positive ^{18}F -FDG PET scans have to be confirmed by at least 1 other diagnostic procedure to prevent overtreatment. Unfortunately, this compromises the intent

TABLE 5. Forty False-Positive Results in 37 Scans with Known or Unknown Anatomic Substrate

Anatomic substrate	n
Locoregional	
Mucositis	8
Osteoradionecrotic tissue	2
Second-stage-surgery endosseous implants	3
Warthin tumor	1
Lost endosseous implant with infection	1
Abscess	1
Ulcer maxillary tuberosity	1
Unknown anatomic substrate	12
Distant	
Pneumonia + costal fracture	2
Clavicular fracture and costal fracture	1
Osteoporotic fracture T8–12	1
Encapsulated fungal infection, lung	2
Infiltration residue	1
Unknown anatomic substrate, lung	3
Unknown anatomic substrate, hilus	1

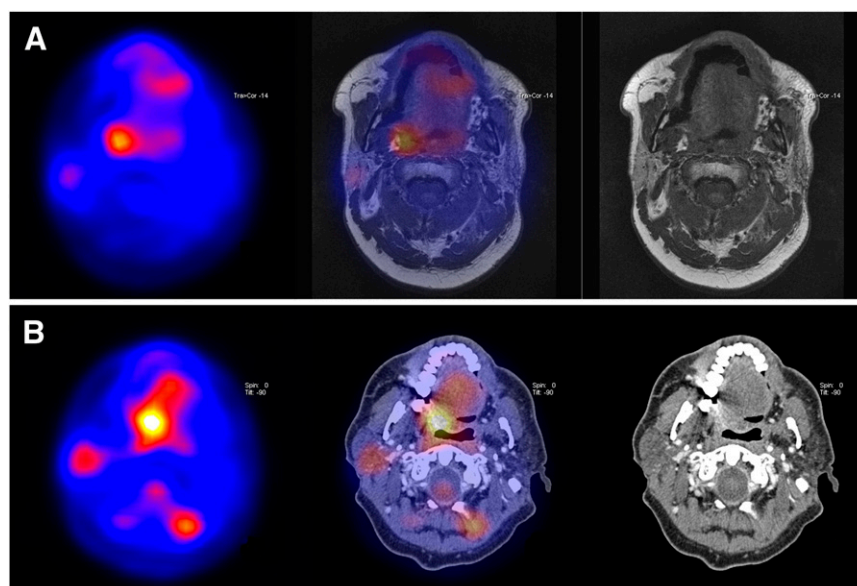

FIGURE 2. Transaxial ^{18}F -FDG PET images demonstrated false-positive focus present during all 4 scans in first year after treatment, without confirmation by MRI, CT, and follow-up. Here are shown 3-mo (A) and 12-mo (B) post-treatment images.

to detect recurrences as early as possible. To minimize false-positive results in routine patient care, we recommend the following: nuclear medicine physicians should be informed in detail about clinical history and additional pathology. If there is no explanation for the positive result by clinical assessment, other imaging techniques should be performed. If no anatomic substrate has been found, frequent follow-up and repeated PET after 3 mo are recommended. Figure 3 shows a flow diagram. On the basis of our results, if repeated ^{18}F -FDG PET showed clearly less or no ^{18}F -FDG uptake, a false-positive result for the previous PET study is highly likely. However, if the ^{18}F -FDG uptake was unchanged or increased, discrimination by ^{18}F -FDG PET between true- and false-positive is impossible and morphologic imaging or biopsy is required.

The early detection of recurrent disease or second primary tumors may lead to an improved outcome (32,33). However,

despite the early detection, the success rate of salvage treatment in the current study was low; only 7 (15%) patients underwent salvage therapy because of serial ^{18}F -FDG PET, of which 4 (8%) remained free of malignancy. It is not surprising that only a small percentage of the participants could be salvaged, because only a small percentage of patients treated for advanced HNSCC who have a recurrence can be expected to be cured (34). Because the rate of recurrence is highest in advanced HNSCC, these patients were included to study PET effectiveness. To provide data on the impact of systematic ^{18}F -FDG PET on survival, further studies that include patients with lower-staged HNSCC are needed.

CONCLUSION

The current study showed that ^{18}F -FDG PET is significantly more sensitive than regular follow-up for routine

TABLE 6. Performance of ^{18}F -FDG PET Scans 3, 6, 9, and 12 Months After Curative Treatment

Index	PET 1 (n = 48)	PET 2 (n = 40)	PET 3 (n = 35)	PET 4 (n = 33)
True-positives	14	8	4	4
False-positives	9 [4]*	9 [6]*	10 [7]*	7 [3]*
False-negatives	1	—	—	—
True-negatives	24	23	21	22
Sensitivity	93%	100%	100%	100%
Specificity	73%	72%	68%	76%
PPV	61%	47%	29%	36%
NPV	96%	100%	100%	100%
Accuracy	79%	78%	71%	79%
Change in diagnostic strategy	20/48 (42%)	13/40 (33%)	9/35 (26%)	8/33 (24%)
Superfluous change	7/20 (35%)	6/13 (46%)	7/9 (78%)	4/8 (50%)
Newly detected malignancy	14	2	1	1
Confirmation at time of PET	8	4	2	3
Curative treatment	2	2	2	1
Alive without malignancy	2	0	1	1

*Numbers in brackets are false-positives with known anatomic substrate, nonmalignant.

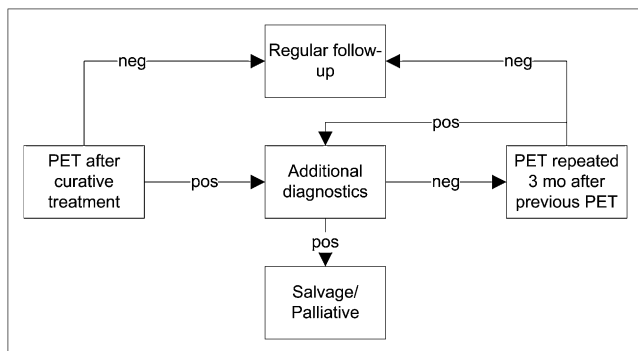

FIGURE 3. Flow diagram of ^{18}F -FDG PET in HNSCC after treatment. Diagnostic strategy should be revised after twice-repeated ^{18}F -FDG PET to prevent infinite ^{18}F -FDG PET follow-up. neg = negative; pos = positive.

surveillance of oral and oropharyngeal SCC patients treated with curative intent. ^{18}F -FDG PET detected all malignancy before clinical suggestions by the regular follow-up existed. In 7 patients (15%), early PET diagnosis led to treatment with curative intent. The impact is highest for 3- and 6-mo posttreatment PET. Therefore, we recommend 1 systematic ^{18}F -FDG PET 3–6 mo after treatment.

ACKNOWLEDGMENTS

We give a special thanks to Dr. Adrienne Brouwers and Arjan Vissink for their kind support. We acknowledge the University Medical Center Groningen Stimuleringsgelden for funding this study.

REFERENCES

- Ang KK, Trotti A, Brown BW, et al. Randomized trial addressing risk features and time factors of surgery plus radiotherapy in advanced head-and-neck cancer. *Int J Radiat Oncol Biol Phys*. 2001;51:571–578.
- Leemans CR, Tiwari R, Nauta JJ, van der Waal I, Snow GB. Recurrence at the primary site in head and neck cancer and the significance of neck lymph node metastases as a prognostic factor. *Cancer*. 1994;73:187–190.
- Hong WK, Bromer RH, Amato DA, et al. Patterns of relapse in locally advanced head and neck cancer patients who achieved complete remission after combined modality therapy. *Cancer*. 1985;56:1242–1245.
- Leon X, Quer M, Orus C, Prado Venegas M, Lopez M. Distant metastases in head and neck cancer patients who achieved loco-regional control. *Head Neck*. 2000;22:680–686.
- Soderholm AL, Pukkala E, Lindqvist C, Teppo L. Risk of new primary cancer in patients with oropharyngeal cancer. *Br J Cancer*. 1994;69:784–787.
- Tepperman BS, Fitzpatrick PJ. Second respiratory and upper digestive tract cancers after oral cancer. *Lancet*. 1981;2:547–549.
- Wong LY, Wei WI, Lam LK, Yuen AP. Salvage of recurrent head and neck squamous cell carcinoma after primary curative surgery. *Head Neck*. 2003;25:953–959.
- Rege S, Maass A, Chaiken L, et al. Use of positron emission tomography with fluorodeoxyglucose in patients with extracranial head and neck cancers. *Cancer*. 1994;73:3047–3058.
- Stokkel MP, Terhaard CH, Hordijk GJ, van Rijk PP. The detection of local recurrent head and neck cancer with fluorine-18 fluorodeoxyglucose dual-head positron emission tomography. *Eur J Nucl Med*. 1999;26:767–773.
- Lapela M, Eigtved A, Jyrkkio S, et al. Experience in qualitative and quantitative FDG PET in follow-up of patients with suspected recurrence from head and neck cancer. *Eur J Cancer*. 2000;36:858–867.

- Terhaard CH, Bongers V, van Rijk PP, Hordijk GJ. F-18-fluoro-deoxy-glucose positron-emission tomography scanning in detection of local recurrence after radiotherapy for laryngeal/pharyngeal cancer. *Head Neck*. 2001;23:933–941.
- Kao CH, Shiau YC, Shen YY, Yen RF. Detection of recurrent or persistent nasopharyngeal carcinomas after radiotherapy with technetium-99m methoxy-isobutylisonitrile single photon emission computed tomography and computed tomography: comparison with 18-fluoro-2-deoxyglucose positron emission tomography. *Cancer*. 2002;94:1981–1986.
- Kubota K, Yokoyama J, Yamaguchi K, et al. FDG-PET delayed imaging for the detection of head and neck cancer recurrence after radio-chemotherapy: comparison with MRI/CT. *Eur J Nucl Med Mol Imaging*. 2004;31:590–595.
- Greven KM, Williams DW III, Keyes JW Jr, et al. Positron emission tomography of patients with head and neck carcinoma before and after high dose irradiation. *Cancer*. 1994;74:1355–1359.
- Kitagawa Y, Nishizawa S, Sano K, et al. Prospective comparison of ^{18}F -FDG PET with conventional imaging modalities (MRI, CT, and ^{67}Ga scintigraphy) in assessment of combined intraarterial chemotherapy and radiotherapy for head and neck carcinoma. *J Nucl Med*. 2003;44:198–206.
- Rogers JW, Greven KM, McGuirt WF, et al. Can post-RT neck dissection be omitted for patients with head-and-neck cancer who have a negative PET scan after definitive radiation therapy? *Int J Radiat Oncol Biol Phys*. 2004;58:694–697.
- Kim SY, Lee SW, Nam SY, et al. The feasibility of ^{18}F -FDG PET scans 1 month after completing radiotherapy of squamous cell carcinoma of the head and neck. *J Nucl Med*. 2007;48:373–378.
- Enomoto K, Inohara H, Higuchi I, et al. Prognostic value of FDG-PET in patients with oropharyngeal carcinoma treated with concurrent chemoradiotherapy. *Mol Imaging Biol*. 2009;10:224–229.
- Isles MG, McConkey C, Mehanna HM. A systematic review and meta-analysis of the role of positron emission tomography in the follow up of head and neck squamous cell carcinoma following radiotherapy or chemoradiotherapy. *Clin Otolaryngol*. 2008;33:210–222.
- Dornfeld K, Hopkins S, Simmons J, et al. Posttreatment FDG-PET uptake in the supraglottic and glottic larynx correlates with decreased quality of life after chemoradiotherapy. *Int J Radiat Oncol Biol Phys*. 2008;71:386–392.
- Greven KM, Williams DW III, McGuirt WF Sr, et al. Serial positron emission tomography scans following radiation therapy of patients with head and neck cancer. *Head Neck*. 2001;23:942–946.
- Kunkel M, Forster GJ, Reichert TE, et al. Detection of recurrent oral squamous cell carcinoma by [^{18}F]-2-fluorodeoxyglucose-positron emission tomography: implications for prognosis and patient management. *Cancer*. 2003;98:2257–2265.
- Porceddu SV, Jarmolowski E, Hicks RJ, et al. Utility of positron emission tomography for the detection of disease in residual neck nodes after (chemo) radiotherapy in head and neck cancer. *Head Neck*. 2005;27:175–181.
- Yao M, Smith RB, Graham MM, et al. The role of FDG PET in management of neck metastasis from head-and-neck cancer after definitive radiation treatment. *Int J Radiat Oncol Biol Phys*. 2005;63:991–999.
- Lowe VJ, Boyd JH, Dunphy FR, et al. Surveillance for recurrent head and neck cancer using positron emission tomography. *J Clin Oncol*. 2000;18:651–658.
- Lee JC, Kim JS, Lee JH, et al. F-18 FDG-PET as a routine surveillance tool for the detection of recurrent head and neck squamous cell carcinoma. *Oral Oncol*. 2007;43:686–692.
- Perie S, Hugentobler A, Susini B, et al. Impact of FDG-PET to detect recurrence of head and neck squamous cell carcinoma. *Otolaryngol Head Neck Surg*. 2007;137:647–653.
- Abgral R, Querellou S, Potard G, et al. Does ^{18}F -FDG PET/CT improve the detection of posttreatment recurrence of head and neck squamous cell carcinoma in patients negative for disease on clinical follow-up? *J Nucl Med*. 2009;50:24–29.
- Branstetter BF, Blodgett TM, Zimmer LA, et al. Head and neck malignancy: is PET/CT more accurate than PET or CT alone? *Radiology*. 2005;235:580–586.
- Schoder H, Yeung HW, Gonen M, Kraus D, Larson SM. Head and neck cancer: clinical usefulness and accuracy of PET/CT image fusion. *Radiology*. 2004;231:65–72.
- Yousem DM, Gad K, Tufano RP. Resectability issues with head and neck cancer. *Am J Neuroradiol*. 2006;27:2024–2036.
- Goodwin WJ Jr. Salvage surgery for patients with recurrent squamous cell carcinoma of the upper aerodigestive tract: when do the ends justify the means? *Laryngoscope*. 2000;110(3 pt 2, suppl 93):1–18.
- Kim AJ, Suh JD, Sercarz JA, et al. Salvage surgery with free flap reconstruction: factors affecting outcome after treatment of recurrent head and neck squamous carcinoma. *Laryngoscope*. 2007;117:1019–1023.
- Gleich LL, Ryzenman J, Gluckman JL, Wilson KM, Barrett WL, Redmond KP. Recurrent advanced (T3 or T4) head and neck squamous cell carcinoma: is salvage possible? *Arch Otolaryngol Head Neck Surg*. 2004;130:35–38.